Fake-news-free evidence-based communication for proper vein-lymphatic disease management

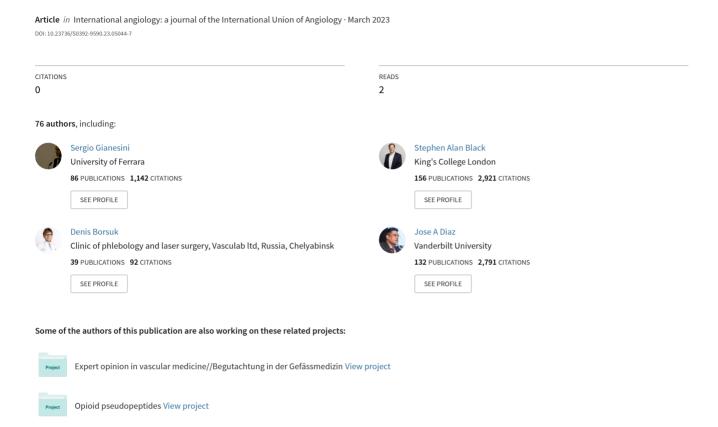

systematically, either printed or electronic) of the Article for any purpose. It is not permitted to distribute the electronic copy of the article through online internet and/or intranet file sharing systems, electronic mailing or any other means which may allow access one file and print only one copy of this Article. It is not permitted to make additional copies (either sporadically frame or use framing techniques to endose any trademark, logo, or other j No additional reproduction is authorized. It is permitted for personal use to download and save only The creation of derivative works from the Article is not ublisher may post on the Article. It is not permitted to f to the Article. The use of all or any part of the Article for any Commercial Use is not permitted.

© 2023 EDIZIONI MINERVA MEDICA Online version at https://www.minervamedica.it

International Angiology 2023 Mar 17 DOI: 10.23736/S0392-9590.23.05044-7

REVIEW

Fake-news-free evidence-based communication for proper vein-lymphatic disease management

Sergio GIANESINI 1 *, Yung-Wei CHI 2, Chantal AGÜERO 3, Deena ALQEDRAH 4, Miguel AMORE 5, Mohammad BARBATI 6, Adriana BATURONE 7, Stephen BLACK 8, Denis BORSUK 9, Oscar BOTTINI 10, Joseph CAPRINI 11, Marylin CHAMO 12, Meena CHERIAN 13, Larisa CHERNUKA 14, Marianne DE MAESENEER 15, Josè DIAZ 16, Mark J. GARCIA 17, Kathleen GIBSON 18, Monika GLOVICZKI 19, Peter GLOVICZKI 20, Veronika GOLOVINA 21, Elena GORANOVA 22, Lorena GRILLO 23, Adam GWOZDZ 24, Tobias HIRSCH 25, Emad HUSSEIN 26, Ernesto INTRIAGO 27, Houman JALAIE 6, Aleksandra JAWORUCKA-KACZOROWSKA 28, Ravul JINDAL 29, Matthieu JOSNIN 30, Neil M. KHILNANI 31, Dong-Ik KIM 32, Alejandro LATORRE 33, Zaza LAZARASHVILI 34, Byung-Boong LEE 35, Luis LEON 36, Ngoh C. LIEW 37, Kirill LOBASTOV 21, Fedor LURIE 38, Annalisa MAGHETTI 39, Erica MENEGATTI 1, Kasuo MIYAKE 40, Makoto MO 41, Sriram NARAYANAN 42, Diana NEUHARDT 43, Felizitas PANNIER 44, Alfredo PREGO 45, Eberhard RABE 44, Joseph RAFFETTO 46, Pauline RAYMOND-MARTIMBEAU 47, Laura REDMAN 48, Lourdes REINA-GUTIERREZ 49, Rodrigo RIAL 50, Stanley ROCKSON 51, Marco ROMANELLI 52, Fabricio R. SANTIAGO 53, Raquel A. SANTIAGO 53, Nuttawut SERMSATHANASAWADI 54, Evgeny SHAYDAKOV 55, Carlos SIMKIN 56, Joel SOUSA 57, Julianne STOUGHTON 46, Andrzej SZUBA 58, Wassila TAHA 59, Jorge ULLOA 60, Tomasz URBANEK 61, Marco VITALE 62, Marc VUYLSTEKE 63, Jinsong WANG 64, Janaina WEINGARTNER 65, Spencer WILSON 66, Takashi YAMAKI 67, Yeejia NG 42, Igor ZOLOTUKHIN 21, Armando MANSILHA 57

¹Department of Translational Medicine, University of Ferrara, Ferrara, Italy; ²University of California Davis, Sacramento, CA, USA; ³Panamerican Society of Phlebology and Lymphology, Asunción, Paraguay; ⁴Dubai Health Authority-University of Sharjah, Dubai, United Arab Emirates; 5University of Buenos Aires, Buenos Aires, Argentina; 6RWTH University Hospital of Aachen, Aachen, Germany; 7University Hospital of Guadalajara, Guadalajara, Spain; 8Guy's & St Thomas' NHS Foundation Trust, London, UK; Clinic of Phlebology and Laser Surgery (Vasculab LLC), Chelyabinsk, Russia; ¹⁰German Hospital, Buenos Aires, Argentina; ¹¹NorthShore University, Chicago, IL, USA; ¹²Guatemala Society of Phlebology, Guatemala City, Guatemala; ¹³Geneva Foundation for Medical Education and Research, Geneve, Switzerland; ¹⁴O.O. Shalimov National Institute of Surgery and Transplantology, Kiev, Ukraine; ¹⁵Erasmus Medical Center, Rotterdam, the Netherlands: ¹⁶Vanderbilt University, Nashville, TN, USA: ¹⁷Endovascular Consultants, Wilmington, NC, USA: ¹⁸Lake Washington Vascular Surgeons, Seattle, WA, USA; ¹⁹Vascular Science & Art, Scottsdale, AZ, USA; ²⁰Mayo Clinic, Rochester, MN, USA; ²¹Pirogov Russian National Research Medical University, Moscow, Russia; ²²Alexandrovska University Medical Center, Sofia, Bulgaria; ²³UCIMED University of Medical Sciences, San José, Costa Rica; ²⁴Imperial College of London, London, UK; ²⁵Vein Competency Center, Halle, Germany; ²⁶Ain Shams University, Cairo, Egypt; ²⁷University Espíritu Santo, Guayaquil, Ecuador; ²⁸Jaworuccy Medical Center, Gorzów Wlkp, Poland; ²⁹Punjab University, Chandigarh, India; ³⁰French Society of Phlebology, Paris, France; ³¹Weill Cornell Medicine, New York Presbiterian Hospital, New York, NY, USA; 32Sungkyunkwan University, Seoul, South Korea; 33Bucaramanga University, Bucaramanga, Colombia; 34Chapdize Cardiovascular Center, Tbilisi, Georgia; 35George Washington University, Washington, USA; ³⁶University of Arizona, Phoenix, AZ, USA; ³⁷University Putra Malaysia, Selangor, Malaysia; ³⁸Jobst Vascular Institute, Toledo, OH, USA; ³⁹Italian Association of Dietology and Clinical Nutrition, Bologna, Italy; ⁴⁰Hiroshi Miyake Study Center, São Paulo, Brazil; 41 Yokohama City University, Yokohama, Japan; 42 The Harley Street Heart and Vascular Center, Singapore, Singapore; 43Comprehensive Integrated Care Center, Phoenix, AZ, USA; 44Private Practitioner, Bonn, Germany; ⁴⁵University of Montevideo, Montevideo, Uruguay; ⁴⁶Harvard University, Boston, MA, USA; ⁴⁷Canadian Society of Phlebology, Montreal, Canada; 48Christiaan Barnard Memorial Hospital, Cape Town, South Africa; 49Red Cross Hospital, Madrid, Spain; 50 University Hospital HM Madrid-Torrelodones, Madrid, Spain; 51 Stanford University, Stanford, CA, USA;

GIANESINI

FAKE-NEWS-FREE PHLEBOLOGY COMMUNICATION

⁵²University of Pisa, Pisa, Italy; ⁵³Federal University of Goias, Goias, Brazil; ⁵⁴Mahidol University, Bangkok, Thailand; ⁵⁵Peter State University, St Petesbourg, Russia; ⁵⁶Latin America Venous Forum, Buenos Aires, Argentina; ⁵⁷University of Porto, Porto, Portugal; ⁵⁸Medical University of Wroclaw, Wroclaw, Poland; ⁵⁹Egypt Africa Venous Lymphatic Association, Cairo, Egypt; ⁶⁰Los Andes University, Bogotá, Colombia; ⁶¹Medical University of Silesia, Katowice, Poland; ⁶²University of Parma, Parma, Italy; ⁶³Sint-Andries Ziekenhuis Tielt, Tielt, Belgium; ⁶⁴Provincial People's Hospital of Guangdong, Guangdong, China; ⁶⁵Hospital Nossa Senhora das Graças, Curitiba, Brazil; ⁶⁶University of Boston, Boston, MA, USA; ⁶⁷Women's Medical University Adachi Medical Center of Tokyo, Tokyo, Japan

*Corresponding author: Sergio Gianesini, University of Ferrara, via Porta a Mare 11, 45100 Rovigo, Italy. E-mail: gnssrg@unife.it

ABSTRACT

Published scientific evidence demonstrate the current spread of healthcare misinformation in the most popular social networks and unofficial communication channels. Up to 40% of the medical websites were identified reporting inappropriate information, moreover being shared more than 450,000 times in a 5-year-time frame. The phenomenon is particularly spread in infective diseases medicine, oncology and cardiovascular medicine. The present document is the result of a scientific and educational endeavor by a worldwide group of top experts who selected and analyzed the major issues and related evidence-based facts on vein and lymphatic management. A section of this work is entirely dedicated to the patients and therefore written in layman terms, with the aim of improving public vein-lymphatic awareness. The part dedicated to the medical professionals includes a revision of the current literature, summing up the statements that are fully evidence-based in venous and lymphatic disease management, and suggesting future lines of research to fulfill the still unmet needs. The document has been written following an intense digital interaction among dedicated working groups, leading to an institutional project presentation during the Universal Expo in Dubai, in the occasion of the v-WINter 2022 meeting.

(Cite this article as: Gianesini S, Chi YW, Agüero C, Alqedrah D, Amore M, Barbati M, et al. Fake-news-free evidence-based communication for proper vein-lymphatic disease management. Int Angiol 2023 Mar 17. DOI: 10.23736/S0392-9590.23.05044-7)

Key words: Disinformation; Saphenous vein; Lymphedema.

Project rationale and aim

Modern world communication is characterized by the ease of access to information made possible by the digitalization and in particular by the social networks use. More than 3.5 billion of people are present in such networks and a significant part of them is getting information mainly from these online tools rather than from the official sources (https://www.statista.com/topics/1164/social-networks/, https://www.pewresearch.org/journalism/fact-sheet/social-media-and-news-fact-sheet/). More than 40% of medical websites have been spotted to promote potential fake-news, shared more than 450.000 times in a 5 year-time frame. The World Economic Forum has considered misinformation as one of the most significant is

sues facing the world since 2013 (http://reports.weforum. org/outlook-14/): an issue that affects both the elderly³ and the new generation, so much to leading to evidence-based data publications officially calling experts and scientific societies for counteraction.⁴ The present document is the answer to such call from a worldwide group of experts in vein-lymphatic disease by means of a dedicated scientific and educational project developed on the occasion of the Universal Expo in Dubai, during the v-WINter 2022 meeting. Key Opinion Leaders from 83 countries and 71 vascular scientific societies and institutions were recruited.

Cardiovascular disease has been reported among the first three medical fields affected by fake news, together with infectious disease medicine and oncology.⁵ The difficulty of COVID-19 pandemic has represented an oppor-

This document is protected by international copyright laws. No additional reproduction is authorized. It is permitted for personal use to download and save only one file and print only one copy of this Article. It is not permitted to distribute the electronic copy of the article through online internet and/or intranet file sharing systems, electronic mailing or any other means which may allow access or systematically, either printed or electronic of the Article for any purpose. It is not permitted to distribute the electronic copy of the article through online internet and/or intranet file sharing systems, electronic mailing or any purpose. It is not permitted to distribute the electronic copy of the article through online internet permitted. The production of reprints for personal or commercial use is not permitted. It is not permitted to remove, rame or use framing techniques The creation of derivative works from the Article is not the Article. It is not permitted to to the Article. The use of all or any part of the Article for any Commercial Use is not permitted. overlay, obscure, block, or

tunity to highlight the urgency of counteracting what is now defined as an "infodemic" of inappropriate healthcare information.⁶ Phlebo-lymphology field is heavily "contaminated" by inappropriate medical indication and commercials promoting not evidence-based treatments, device, garments and substances use. Considering the same fields include extremely common diseases such as chronic venous disease and lymphedema, as well as potentially lethal conditions such as venous thrombo-embolism, proper education and information on such topics is of paramount importance.⁷ Main aim of the herein delivered project is the report of what is supported by evidence vs. what is a potential false claim or a still empirical finding in need of further scientific confirmation in the venous-lymphatic practice. The document includes parts dedicated to health professionals, together with layman's term contributions for public vein-lymphatic awareness increase.

Methodology

Twelve working groups were created including top experts from all continents, with balanced geographical and gender equality representation. Each working group was assigned to a specific domain of vein and lymphatic medicine. Each working group also included a new generation representative who worked with the top experts in the literature search and in the document drafting.

The new generation representative, assisted by the top experts of her/his domain, presented the preliminary findings to a global audience of 7023 attendees, in hybrid format, during the v-WINter DUBAI 10th international interuniversity meeting in Phlebology, Lymphology & Aesthetics, on the institutional occasion of the Universal Expo (World Fair). The domains topics were identified prior to the congress, by Delphi methodology, involving the 71 scientific societies members who were asked what are considered to be the most important aspects to be discussed for proper evidence-based vein-lymphatic practice. Once the 70% agreement was reached, the topics were further investigated by means of the literature search performed by the related working groups. A dedicated online platform was created to allow both experts and public from all around the world to report vein-lymphatic topics potentially affected by significant misinformation circulation. Criteria for search and selection of the quoted references were:

- English language;
- indexed journals publications;
- no restrictions on the number of subjects enrolled in the study.

PubMed, Embase, Cinhal and the Cochrane were used as scientific sources. In case of data coming from not indexed and/or from non-English journals, they were included only if considered of paramount value for the specific topic analysis. Priority was given to meta-analysis and systematic reviews of the 2012-2022 time-frame. Other study designs were included if considered of significant importance. The authors selected the most important references per topic. In case of disagreement a majority vote was taken by the same authors to choose the most relevant papers to be included in the document. References not ranking among the top ones are reported however in dedicated lists so to guide interested readers into a deeper reading. Authors also pointed out eventually perceived biases found in the analyzed literature, together with needed future research lines. A section dedicated to public vein-lymphatic awareness was included in all the domains, summing up in a layman's term the main message of all the topics of every domain. Another section highlights possible valuable future research lines on topics still in need of proper evidence-based support. References considered worthy to be read, but not of primary value, were included in lists made available online in the open access webpage dedicated to the project. A meta-analysis of all the data related to the many topics assessed by this literature revision is out of the project scope, therefore its content is to be considered as a birdeye view provided by a large panel of top experts coming from all continents, with geographical and gender equality. It is the hope of the authors this massive global work can serve as a basis for specifically addressed research lines focusing on unmet needs eventually highlighted by the present literature search. In any way, the herein reported analysis is intended to alter the value of current guidelines, which represent the result of a systematic revision of the literature. At the same time, the related considerations are not presented as a substitute for the advice of a physician or other knowledgeable health care professionals or providers.

Content

The document domains are reported herein, together with the involved international key opinion leaders and the new generation representatives, specifying the continent of origin, in respect of geographical global representation. Every domain includes up to 11 topics related to that specific phlebo-lymphology area. At the end of every domain, the leaflet reporting the public vein-lymphatic awareness evidence-based statements is reported.

GIANESINI FAKE-NEWS-FREE PHLEBOLOGY COMMUNICATION

The scientific content developed by the authors and the related educational messages developed also thanks to the help of non-health professionals representatives for layman's term use effectiveness verification are reported in the domains of this document. A digital sum up has also been made available online in a dedicated open access platform (https://vwinfoundation.com/fake-newsfree-project/) were health professionals and public can still submit eventually encountered potential vein-lymphatic misinformation, in order to submit it to the intercontinental key opinion leaders involved in this project. To the best of our knowledge, this document represents the only available attempt to combine evidence-based data literature analysis and public health awareness promotion on vein-lymphatic topics. The results of this international teamwork, also involving institutions, could pave the way for a synergistic multi-specialty and intersociety reach out for appropriate vein-lymphatic global

1. Vein-lymphatic disease burden

1. Lower limb chronic venous disease and lymphatic disease burden

Query used for the literature search

((varicose vein[MeSH Terms]) OR (lymphedema[MeSH Terms])) AND (prevalence[MeSH Terms])

Main findings

Lower limb CVD prevalence worldwide is high and variably reported, ranging from 1% to 73% of women and from 2% to 56% of men.8 Racial factors influence the disease manifestation. African-American race affected by CVD demonstrated more advanced stages at a younger age compared with the Caucasian counterpart.9 The prevalence of CEAP class C2 disease has been reported highest in Western Europe and lowest in the Middle East and Africa. CVD prevalence has been found higher in female gender, but contradictory outcomes have been published based also on the assessed disease stage, with male gender potentially presenting even higher prevalence of milder CVD.8, 10 Significant methodology differences across the epidemiology studies lead to the need of further proper investigations to assess the real burden of the disease around the globe. Further research studies should also address the coexistence of vein and lymphatic drainage impairment. Health and non-health professionals must be aware that a lymphedema condition can, independently or not, coexist with a vein drainage issue. Indeed, lymphedema remains a hidden epidemic and scientific as well as public health attention should be addressed to both the primary and secondary causes of it, including cancer, trauma and iatrogenic related etiology Prevalence data show how almost 40% of the affected population might be undertreated: the increase in the related awareness and proper management is of paramount importance considering also the possible morbidity and mortality associated with lymphatic complications, such as cellulitis.¹¹

Analyzed literature possible biases

- Methodology and study population life-style heterogeneity in vein-lymphatic epidemiology assessment.
- Lack of epidemiology studies in lower limb primary and secondary lymphedema, in particular with proper assessment of the possibly concomitant vein component.

Suggested next research lines

- Multiracial vein and/or lymphatic disease burden assessment.
- Coexisting vein-lymphatic lower limb drainage impairment burden.

Related statement in layman's term for public vein-lymphatic awareness

More than 50% of the adults can present leg vein and/or lymphatic issues.

Suggested pertinent extra readings

- a) Rockson SG. Advances in Lymphedema. Circ Res 2021;128:2003-16.
- b) Nicolaides AN, Labropoulos N. Burden and Suffering in Chronic Venous Disease. Adv Ther 2019;36(Suppl 1):1-4.
- c) Davies A. The Seriousness of Chronic Venous Disease: A Review of Real-World Evidence. Adv Ther 2019;36:S5-12.
- d) Dua A, Desai SS, Heller JA. The Impact of Race on Advanced Chronic Venous Insufficiency. Ann Vasc Surg 2016;34:152-6.
- e) Robertson L, Lee AJ, Evans CJ, Boghossian S, Allan PL, Ruckley CV, *et al.* Incidence of chronic venous disease in the Edinburgh Vein Study. J Vasc Surg Venous Lymphat Disord 2013;1:59-67.

2. Venous and lymphatic swelling

Query used for the literature search

swelling AND (lower limb)

GIANESINI FAKE-NEWS-FREE PHLEBOLOGY COMMUNICATION

Main findings

The interconnection between venous and lymphatic systems has been clearly described decades ago.¹² Nevertheless, the mutual interdependence between veins and lymphatics function keeps on being not properly considered by the medical community. Vein drainage depends on lymphatic one and vice-versa. While one can compensate the other, in case of malfunctioning both of them can overload each other, as in the conditions of chronic venous hypertension and lymphedema. The two systems are inseparable and conjunctly involved in edema and swelling development: indeed, Starling principle has been revised taking into consideration the active lymphatic role in the capillary filtration process. 13 Lower limb swelling is an extremely common condition characterized by interstitial fluids accumulation, affecting both healthy subjects and vein-lymphatic patients. A proper knowledge of its pathophysiology is pivotal for proper care. Whenever dealing with a venous edema, the eventual lymphatic component should be assessed as well. and vice-versa. The approach must include a detailed history and sonographic assessment, including hemodynamic evaluation, in the field of venous and lymphatic insufficiency. Characterizing the fluidity of the edema is important as well in its potential to suggest an early vs. late stage of lymphatic involvement, even if not being sufficient to come to a final diagnosis. Lipedema must be taken into consideration in the swelling differential diagnosis, in order to prescribe an adequate treatment strategy.¹⁴ Special attention should be paid in the detection of eventual drugs use leading to iatrogenic edema and worsening of the vein and/or lymphatic drainage. Lower limb swelling diagnostic work-up must always take into consideration systemic conditions leading to a lymphatic overload that might influence also the venous functionality, and viceversa.15

Analyzed literature possible biases

Lack of objective measures and tools to clearly differentiate between lymphatic and vein functionality impairment.

Suggested next research lines

Investigations assessing the grade of venous and lymphatic impairment reciprocal correlation.

Related statement in layman's term for public vein-lymphatic awareness

In swollen legs both vein and lymphatic drainage must be properly assessed.

Suggested pertinent extra readings

- a) Raffetto JD, Khalil RA. Mechanisms of Lower Extremity Vein Dysfunction in Chronic Venous Disease and Implications in Management of Varicose Veins. Vessel Plus 2021;5:36.
- b) Ortega MA, Fraile-Martínez O, García-Montero C, Álvarez-Mon MA, Chaowen C, Ruiz-Grande F, *et al.* Understanding Chronic Venous Disease: A Critical Overview of Its Pathophysiology and Medical Management. J Clin Med 2021:10:3239.
- c) Rasmussen JC, Aldrich MB, Tan IC, Darne C, Zhu B, O'Donnell TF Jr, *et al.* Lymphatic transport in patients with chronic venous insufficiency and venous leg ulcers following sequential pneumatic compression. J Vasc Surg Venous Lymphat Disord 2016;4:9-17.

3. Venous and lymphatic disease coexistence prevalence

Query used for the literature search

((lymphedema) AND (venous)) AND (prevalence)

Main findings

Lower limb venous function impairment has been identified among the most common causes of lymphedema. Dean et al. reported more than 40% of lymphedema cases associated to venous hypertension.¹⁶ Indeed, phlebolymphedema has been considered the most frequent cause of lymphedema in the western world. The progressively elongated life span of the population leads to an increase in the prevalence of cardiac pump failure, as well as in the use of medications that might aggravate the same lymphatic drainage. Obesity is a risk factor for both vein and lymphatic drainage impairment and it can represent per se a cause of venous and lymphatic failure, even in absence of vessel compromission. Moreover, obesity represents a potential obstruction to the drainage, therefore its management is of paramount importance in both chronic venous disease and lymphedema cases.¹⁷ Preliminary data show how venous surgery can jeopardize the lymphatic integrity and evidence is missing on which therapeutic approach is best in terms of lymphatic function preservation. A condition of edema could then persist after the restoration of the normal vein flow, paradoxically following the same vein intervention. 18 On the contrary, data showed the possibility of a restoration of the lymphatic function following the vein drainage restoration, therefore demonstrating the need of a better understanding of the relationship between these two connected vascular systems.¹⁹ All the above considerations, together with the lack of usually reported objective

93

GIANESINI

FAKE-NEWS-FREE PHLEBOLOGY COMMUNICATION

vein and lymphatic functionality outcomes, make the real prevalence of vein and lymphatic dysfunction coexistence not possible to be currently assessed, but at the same time fundamental to be taken into consideration.

Analyzed literature possible biases

Lack of objective outcome measures differentiating vein and lymphatic disorders.

Suggested next research lines

Real world data on phlebo-lymphedema prevalence and incidence.

Related statement in layman's term for public vein-lymphatic awareness

Venous issues are among the main causes of lymphatic impairment.

Suggested pertinent extra readings

a) Dessalvi S, Villa G, Campisi CC, Boccardo F. Decreasing and preventing lymphatic-injury-related complications in patients undergoing venous surgery: A new diagnostic and therapeutic protocol. Lymphology 2018:51:57-65.

4. C1 prevalence and clinical meaning

Query used for the literature search

(chronic venous disease) AND (prevalence)

Main findings

Leg telangiectasias and reticular veins are a cosmetic complaint affecting more than 40% of the population, whose management is offered broadly around the world. Non-Hispanic whites and women have been reported to be more frequently affected. Telangiectasias, also known as spider veins, are defined as <1 mm dilated blood vessels on the surface of the skin. Reticular veins are <3 mm vessels located deeper in the skin. The related issue can be only cosmetic or also pathological, as potentially associated with symptoms such as pain, burning or itching. Possible risk factors for their appearance are family history, pregnancy, trauma, obesity and hormonal factors.²⁰ Considering more than 25% of the patients presenting telangiectasia are also affected by a deeper reflux leading to the venous hypertension, a proper history and diagnostic work-up is of paramount importance before whatever aesthetic management.²¹ International guidelines are missing homogenous and solid indications identifying the best diagnostic and treatment protocol, an issue associated also with the lack of comparative studies addressed to homogenous populations and related outcome measures.⁷ It is important to point out that visible veins do not always indicate a severe functional disease and viceversa. Therefore, also apparently merely aesthetic vein concerns must be managed by experts in venous and lymphatic disease.²²

Analyzed literature possible biases

Lack of homogeneous study population and standardized assessment.

Suggested next research lines

- Head to head comparison among the different techniques in homogenous study populations.
- Correlation between aesthetic vein issues and underlying hemodynamics.

Related statement in layman's term for public vein-lymphatic awareness

Aesthetic treatment of leg veins must always be preceded by a careful assessment also of the deeper veins by a specialist.

Suggested pertinent extra readings

a) Evans CJ, Fowkes FG, Ruckley CV, Lee AJ. Prevalence of varicose veins and chronic venous insufficiency in men and women in the general population: Edinburgh Vein Study. J Epidemiol Community Health 1999;53:149-53.

5. C6 burden

Query used for the literature search

(venous ulcer) AND burden

Main findings

Venous insufficiency is the most frequent cause of skin ulceration, accounting for approximately 70% of the cases. Its prevalence is over 1% of the population, reaching up to 2% in the over 80 yo patients. Recurrence risk remains high and above 60%.²³ These data show the significant burden venous ulceration represents, also for the health-economic cost associated with the disease. Recent data showed also the frequent association of venous leg ulcer with deep venous reflux, reporting the related extra-burden of the disease.²⁴ With the COVID-19 pandemic, further issues have been brought by the disease management in a lockdown and sedentary time, moreover characterized by the endothelial inflammation consequences associated with the same COVID infection. Proper patient educa-

GIANESINI

FAKE-NEWS-FREE PHLEBOLOGY COMMUNICATION

tion and self-management demonstrated their relevance in this challenging time. A recent cost-effectiveness analysis confirmed a cost over 1% of the annual national budget dedicated to this disease, with the biggest expense coming from the nursing visits: other data suggesting the importance of proper wound care and self-management development.²⁵ Preliminary data suggest that African-American patients tend to present with advanced disease stages and at a younger age, but further investigations are needed to determine the real burden of venous ulceration in different national and social contexts.⁹

Analyzed literature possible biases

Only not complicated ulcers have been usually included in the literature dedicated to wound care.

Suggested next research lines

Multinational registry creation for woundacare clinical and cost efficacy assessment.

Related statement in layman's term for public vein-lymphatic awareness

Venous ulceration affects more than 1% of the population and it must be promptly and properly assessed by a vascular expert.

Suggested pertinent extra readings

- a) Ortega MA, Fraile-Martínez O, García-Montero C, Álvarez-Mon MA, Chaowen C, Ruiz-Grande F, *et al.* Understanding Chronic Venous Disease: A Critical Overview of Its Pathophysiology and Medical Management. J Clin Med 2021:10:3239.
- b) Ren SY, Liu YS, Zhu GJ, Liu M, Shi SH, Ren XD, *et al.* Strategies and challenges in the treatment of chronic venous leg ulcers. World J Clin Cases 2020;8:5070-85.

6. Venous thromboembolism as leading cause of preventable death

Query used for the literature search

((varicose vein[MeSH Terms]) OR (lymphedema[MeSH Terms])) AND (prevalence[MeSH Terms])

Main findings

Currently, VTE incidence reported 115 cases per 100,000 and it is considered the third most frequent acute cardiovascular syndrome with rising incidence rates. While mortality may be decreased by the optimization of the diagnostic and therapeutic protocols, a possible incidence increase is to be expected following the elonga-

tion of the life span and the related negative influence of comorbidities representing a risk factor: obesity, cancer, heart failure, for example.²⁶ According to a recent review, cancer coexistence is associated with the highest VTE related death, therefore particular attention must be paid in this kind of patients management.²⁷ COVID pandemic brought an increased risk of thrombosis, for which prognostic factors have been identified in an age older than 60 years, in hypertension, in diabetes and in a D-Dimer values above 3.17 µg/mL.²⁸ The issue of VTE management in the elderly has been recently stressed by Yoo, pointing out the need of reducing the risk of bleeding by thrombolytic therapy, while counteracting a potentially lethal condition as the same VTE.29 A call to action in increasing public health awareness on the VTE topic as leading cause of preventable death was done already back in 2015 by Lancet journal: such call remains extremely actual and needed.30

Analyzed literature possible biases

Different ultrasound venous scanning and thrombosis assessment protocols.

Suggested next research lines

- VTE detection in under-covered geographical areas.
- VTE risk proper stratification in different races.

Related statement in layman's term for public vein-lymphatic

A clot in a leg vein (*thrombosis*) represents a leading cause of preventable death.

Suggested pertinent extra readings

- a) Barco S, Mahmoudpour SH, Valerio L, Klok FA, Münzel T, Middeldorp S, *et al.* Trends in mortality related to pulmonary embolism in the European Region, 2000-15: analysis of vital registration data from the WHO Mortality Database. Lancet Resp Med 2020;8:277-87.
- b) Monreal M, Agnelli G, Chuang LH, Cohen AT, Gumbs PD, Bauersachs R, *et al.* Deep Vein Thrombosis in Europe-Health-Related Quality of Life and Mortality. Clin Appl Thromb Hemost 2019;25:1076029619883946.
- c) Yoo HH. Thrombolysis in Pulmonary Embolism: Octagenarians Deserve More Attention! Arq Bras Cardiol 2022;118:75-6.

7. Age related thrombotic risk

Query used for the literature search

(age) AND (thrombosis)

cover.

COPYRIGHT[©] 2023 EDIZIONI MINERVA MEDICA

GIANESINI

FAKE-NEWS-FREE PHLEBOLOGY COMMUNICATION

Main findings

Venous thromboembolism prevalence has been reported to vary nearly 90 fold from <15 to >80 years old.31 The phenomenon is in line with the pro-inflammatory and pro-thrombotic phenotype expression changes found in the red cells, platelets and on the endothelium of the aging population.³² Indeed, VTE incidence is extremely rare in the young (<1 per 10,000 per year) but it increases up to ~1% per year in the over 60 vo. Between 25-30 years old, VTE is reported in about 1 per 10.000 patients, while at 85 years old it is found in 8 per 1000 subjects. The life-time risk of VTE at age 90 years old was demonstrated to be 15%. Therefore, aging is a major risk factor for VTE: a concept of particular importance considering the constantly increasing lifespan of the population. Immobilization has been identified among the main factors increasing the thrombotic risk in the elderly. Proper action should be taken to stimulate proper physical activity in the aging population.³³ COVID related thrombotic risk has also shown an age difference. with the over 65 yo presenting hypercoagulable states and excessive systemic inflammation compared to the younger population.34

Analyzed literature possible biases

Different comorbidities not excluded from the study populations, therefore potentially altering the assessed patients coagulability.

Suggested next research lines

Age related thrombotic risk calculation in homogenous study populations, excluding confounding factors such as comorbidities.

Related statement in layman's term for public vein-lymphatic awareness

Venous thrombosis risk increases rapidly with the age.

Suggested pertinent extra readings

- a) Eichinger S, Kyrle PA. Sex, age and venous thrombosis-Are men and women indeed from different planets? Eur J Intern Med 2021;84:16-7.
- b) Barco S, Klok FA, Mahé I, Marchena PJ, Ballaz A, Rubio CM, et al.; RIETE Investigators. Impact of sex, age, and risk factors for venous thromboembolism on the initial presentation of first isolated symptomatic acute deep vein thrombosis. Thromb Res 2019;173:166-71.
- c) Cushman M. Epidemiology and risk factors for venous thrombosis. Semin Hematol 2007;44:62-9.

8. Post-thrombotic syndrome burden

Query used for the literature search

(post-thrombotic syndrome) AND ((burden) OR (prevalence) OR (incidence))

Main findings

Around 25% of patients affected by a first episode of deep venous thrombosis develop a post-thrombotic syndrome in the following 2 years.³⁵ The same post-thrombotic syndrome diagnosis is not univocal in the different centers around the world, therefore even the incidence and related burden has been reported in a heterogenous way in the scientific literature, reaching up to 60% of individuals previously affected by a deep venous thrombosis. Up to 10% of thrombotic patients are expected to develop skin ulceration in the following 2 years. The risk of symptoms and signs related to post-thrombotic syndrome has been reported along many years following the first thrombotic episode, highlighting the need of a constant patient care, together with proper public health awareness development. Risk factors for post-thrombotic syndrome development have been identified in proximal vs. distal thrombosis, obesity, persistent D-dimer elevation, contralateral limb deep venous thrombosis, recurrent thrombosis, severe valvular incompetence, advancing age and varicose veins. Nevertheless, making an objective assessment of post-thrombotic syndrome risk factors and burden is particularly challenging since there is no global standardization and agreement in the definition and in the severity scoring.³⁶ Post-thrombotic syndrome demonstrated to be an extremely expensive complication of deep venous thrombosis in several countries, contributing to more than 80% of the cost associated with the same thrombosis. Therefore, post-thrombotic syndrome prevention becomes mandatory for both patient proper management and for health-cost control.³⁷

Analyzed literature possible biases

Lack of globally agreed post-thrombotic syndrome definition and scoring with consequent heterogeneity in burden assessment.

Suggested next research lines

Global consensus on post-thrombotic syndrome definition and scoring.

Related statement in layman's term for public vein-lymphatic awareness

More than 50% of patients experiencing a leg thrombosis (clot) might develop complications in the following years.

to the Article.

COPYRIGHT[©] 2023 EDIZIONI MINERVA MEDICA

GIANESINI

FAKE-NEWS-FREE PHLEBOLOGY COMMUNICATION

Suggested pertinent extra readings

a) Chopard R, Albertsen IE, Piazza G. Diagnosis and Treatment of Lower Extremity Venous Thromboembolism: A Review. JAMA 2020;324:1765-76.

9. Venous thrombosis recurrence

Ouerv used for the literature search

((venous thrombosis) AND (recurrence)) AND ((incidence) OR (prevalence))

Main findings

Venous thrombo-embolism recurrence has been reported to be over 30% after 10 years from the completion of the anticoagulation therapy. Up to 4% of these cases are fatal.38 A distinction between provoked and unprovoked venous thrombo-embolism has been done also in terms of recurrence risk, with the first one occurring approximately in 3% of cases at 5 years versus up to 30% in the latter case. Several clinical prediction models are available for assessing the venous thrombo-embolism recurrence risk following an unprovoked event: for example, HERDOO2 score, Vienna prediction model, the DASH score, the Leiden Thrombosis Recurrence Risk Prediction model. While several biomarkers are currently investigated for venous thrombo-embolism recurrence prediction, up to our knowledge, none has been validated yet.³⁹ A recent publication showed how, in under 50 yo, family venous thrombo-embolism history represents a major risk for recurrence, independently by the gender.⁴⁰ Further risk factors for venous thrombo-embolism recurrence have been identified in antiphosholipid syndrome and active cancer. Venous thrombo-embolism associated with estrogen-containing contraceptives has a low risk of recurrence after hormonal therapy cessation.⁴¹ The distinction between post-thrombotic syndrome and recurrent venous thromboembolism might be challenging due to overlapping sign and symptoms, together with a lack of diagnostic standards: further investigations on the specific characterization and identification of these two linked conditions are needed.

Analyzed literature possible biases

Lack of proper distinction between post-thrombotic syndrome and venous thrombosis recurrence.

Suggested next research lines

Validation of a globally accepted venous thrombosis clinical and instrumental follow-up protocol.

Related statement in layman's term for public vein-lymphatic

More than 1/4 thrombosis cases recur at 10 years from the first event.

Suggested pertinent extra readings

a) Martinez C, Cohen AT, Bamber L, Rietbrock S. Epidemiology of first and recurrent venous thromboembolism: a population-based cohort study in patients without active cancer. Thromb Haemost 2014;112:255-63.

10. Venous thrombosis genetic predisposition

Query used for the literature search

inherited thrombophilia

Main findings

Last decades have been characterized by a significant increase in the knowledge of inherited thrombophilia. Inherited hypercoagulable states can be divided into 5 main categories:

- 1. qualitative or quantitative deficit of anti-coagulation (for example, antithrombin, protein C, protein S deficiency).
- 2. Increased activity of coagulation factors (for example, Activated protein C resistance and factor V Leiden, Prothrombin gene mutation (G20210A)).
 - 3. Hyperhomocysteinemia.
 - 4. Fibrinolytic system deficit.
 - 5. Altered platelet function.42

In the general population, the prevalence of inherited hypercoagulation is reported to be 1 in 2500-5000 subjects and it increases to more than 10% in patients with a past history of thrombosis.43

Due the multitude of variables, the real prevalence is yet to be identified. A large registry evaluation reported at least 7% of the population presenting inherited thrombophilia. Interestingly, in this population no difference was reported between provoked and unprovoked thrombosis. The most frequently encountered thrombophilia in the registry was Factor V Leiden (26%) followed by antiphospholipid antibodies (20%) and prothrombin gene mutation (18%).44 Sparse investigations dealt with the ethnical differences on inherited thrombophilia distribution. Further studies should be addressed to this topic. In general, testing should be considered in subjects belonging to families with a significant <50 years-old unprovoked VTE history. Testing should not be performed in case of clearly provoked events and in case of no changes in the anticoagulation strategies associated with the test result (Figure 1).⁴⁵

GIANESINI

FAKE-NEWS-FREE PHLEBOLOGY COMMUNICATION

in Venous-lymphatic Veritas consensus document

Leg venous and lymphatic alterations represent pathological conditions highly present in the population and often underdiagnosed and inadequately managed. Fake information is too easily found in the communication media. The present document includes up to 11 validated statements per each and everyone of the 12 main domains related to venous & lymphatic disease. This document is the result of an international consensus developed by 71 scientific societies and institutions, by more than 150 top experts, from 83 countries. Related scientific references and educational content are available in depth, in multiple languages and for both health professionals and population at the following website:

www.vwinfoundation.com/fake-news-free-project/

A full scientific manuscript is published in International Angiology Journal

VEIN-LYMPHATIC DISEASE BURDEN

- 1. More than 50% of the adults can present leg vein and/or lymphatic issues.
- 2. In swollen legs both vein and lymphatic drainage must be properly assessed.
- 3. Venous issues are among the main causes of lymphatic impairment
- A esthetic treatment of leg veins must always be preceded by a careful assessment of the deeper veins by a specialist.
- 5. Venous ulceration affects more than 1% of the population and it must be promptly and properly assessed by a vascular expert.
- 6. A clot in a leg vein (thrombosis) represents a leading cause of preventable death.
- 7. Venous thrombosis risk increases rapidly with the age.
- 8. More than 50% of patients experiencing a leg thrombosis might develop complications in the following years.
- 9. More than 1/4 thrombosis cases recur at 10 years from the first event.
- 10. Up to 7% of the population presents genetic predisposition to thrombosis

NO FAKE NEWS in Veins & Lymphatic



Figure 1.—Public vein-lymphatic awareness evidence-based statements in layman's terms regarding venous-lymphatic disease burden.

Analyzed literature possible biases

Possible selection bias in study populations including heterogeneous environmental risk factors.

Suggested next research lines

Multi-ethnicity inherited thrombophilia analysis.

Related statement in layman's term for public vein-lymphatic awareness

Up to 7% of the population presents genetic predisposition to thrombosis.

Suggested pertinent extra readings

a) Ortega MA, Fraile-Martínez O, García-Montero C. Understanding Chronic Venous Disease: A Critical Overview of Its Pathophysiology and Medical Management. J Clin Med 2021;10:3239.

- b) Connors JM. Thrombophilia Testing and Venous Thrombosis. N Engl J Med 2017;377:1177-87.
- c) Baglin T, Gray E, Greaves M, Hunt BJ, Keeling D, Machin S, *et al.*; British Committee for Standards in Haematology. Clinical guidelines for testing for heritable thrombophilia. Br J Haematol 2010;149:209-20.
- d) Buchanan GS, Rodgers GM, Branch DW. The inherited thrombophilias: genetics, epidemiology, and laboratory evaluation. Best Pract Res Clin Obst Gynecol 2003;138:128-34.
- e) Seligsohn U, Lubetsky A. Genetic susceptibility to venous thrombosis. N Engl J Med 2001;344:1222-31.
- f) Maessen-Visch MB, Hamulyak K, Tazelaar DJ, Crombag NH, Neumann HA. The prevalence of factor V Leiden mutation in patients with leg ulcers and venous insufficiency. Arch Dermatol 1999;135:41-4.

2. Venous diagnostics

1. Leg and pelvic venous scanning protocol

Query used for the literature search

(("varicose veins" [MeSH Terms]) OR ("venous insufficiency" [MeSH Terms])) AND ("ultrasonography" [MeSH Terms])

Main findings

Venous ultrasound scanning is the pillar of phlebology diagnostic, yet it presents the challenge of being operatordependent. In order to limit inter-observer variability and to maximize objective data production, validated scanning protocols for both lower limb and pelvic venous system must be followed. Similarities and controversies can be found in the papers and guidelines describing such protocols, for which global scientific synergy should be dedicated to the description of an internationally validated standardized lower limb and pelvic venous ultrasound assessment. This should include validated quantification of obstruction, specification of the effects of lying vs. semirecumbent patient position during iliac stenosis hemodynamic assessment, follow-up timing and proper nomenclature use.7 Venous reflux assessment should always be done in a standing or at least reverse Trendelenburg position in order to avoid underestimation of the same valvular incompetence. The assessed leg should be not-weight bearing in order to avoid muscle pump function activation and consequent systolic push on the venous system. Taking into consideration the time of the day and the season of the year is important for possible vessel caliber variation due to physical overload and temperature impact on the venous

to the Article.

COPYRIGHT[©] 2023 EDIZIONI MINERVA MEDICA

FAKE-NEWS-FREE PHLEBOLOGY COMMUNICATION

tone.46 Hormonal variation might influence the venous hemodynamics as well.⁴⁷ In case of pelvic reflux suspect, a detailed scanning of the inferior vena cava, left renal vein, iliac veins, ovarian veins, trans and peri-uterine veins and the tributaries of the internal iliac veins should be performed.⁴⁸ IVUS demonstrated to be essential in iliac vein assessment for iliac vein stenting, therefore its use should always be considered in the suspect of a hemodynamically significant iliac stenosis potentially eligible to treatment.⁴⁹

Analyzed literature possible biases

GIANESINI

- · Circadian, hormonal, seasonal hemodynamic variations influencing the scanning outcome.
- Lack of head-to-head comparison among different ultrasound scanning protocols.

Suggested next research lines

Validation of lower limb and pelvic international homogeneous scanning protocols.

Related statement in layman's term for public vein-lymphatic

Echo-Doppler for lower limb venous disease detection must be performed with the patient in standing position. Pelvic sources of the disease must be excluded. IVUS (IVUS) should always be taken into consideration for possibly treatable conditions.

Suggested pertinent extra readings

- a) Guideline developed in collaboration with the American College of Radiology: Society of Pediatric Radiology: Society of Radiologists in Ultrasound. AIUM practice guideline for the performance of peripheral venous ultrasound examinations. J Ultrasound Med 2015;34:1-95.
- b) Khilnani NM. Duplex ultrasound evaluation of patients with chronic venous disease of the lower extremities. AJR Am J Roentgenol 2014;202:633-42.
- c) Ganeshan A, Upponi S, Hon LO, Uthappa MC, Warakaulle DR, Uberoi R. Chronic pelvic pain due to pelvic congestion syndrome: the role of diagnostic and interventional radiology. Cardiovasc Intervent Radiol 2007:30:1105-11.
- d) Paschos GK, FitzGerald GA. Circadian clocks and vascular function. Circ Res 2010;106:833-41.

2. Venous reflux ultrasound appropriate detection

Query used for the literature search

((ultrasound) AND (venous)) AND (lower limb) AND (re-

Main findings

Lower limb venous ultrasound report quality and appropriateness varies significantly among the different national and international centers. Properly validated venous scanning protocols should be adopted worldwide for the sake of both patient valuable evaluation and scientific data comparison. Venous reflux threshold is set at 0.5 sec for the saphenous and its tributaries system, while it is at 1 sec for the femoral and popliteal axis. Reports should avoid only qualitative color imaging, rather favoring quantitative spectral analysis.⁵⁰ Perforating veins are considered incompetent whenever exhibiting an outward diastolic flow lasting more than 0.35 sec. Nevertheless, a careful assessment should include the perforator net flow direction considering data showing a low sensitivity of the outward diastolic flow only assessment.51 More than one single maneuver should be adopted to elicit the flow considering a significantly different flow could be generated.⁵² This is particularly evident at the sapheno-femoral junction, where the sample volume should be positioned at the femoral side of the terminal valve, evoking the flow by means of both Valsalva and compression/relaxation maneuvers in order to avoid false positive results.53

Analyzed literature possible biases

Not globally standardized assessment points and flow elicitation maneuvers for lower limb venous reflux detection.

Suggested next research lines

Validation of a standardized and reproducible global protocol for lower limb venous reflux assessment.

Related statement in layman's term for public vein-lymphatic awareness

Lower limb venous echo-Doppler report must include the deep, saphenous and superficial system findings.

Suggested pertinent extra readings

- a) Chen CW, Tseng YH, Wong MY, Lin YH, Yang TY, Hsu YC, et al. Using Non-Contrast MRA to Discriminate between Obstructive and Nonobstructive Venous Diseases of the Legs. Diagnostics (Basel) 2021;11:1392.
- b) Vitale C, D'Abate F, Froio A. Needs of standardisation in reporting a venous lower limb ultrasound exam for the assessment of varicose veins. Phlebology 2021:36:665-7.
- c) Srisuwan T, Inmutto N, Kattipathanapong T, Rerkasem A, Rerkasem K, et al. Ultrasound Use in Diagnosis and Management of Venous Leg Ulcer. Int J Low Extrem Wounds 2020;19:305-14.

d) Marston WA, Brabham VW, Mendes R, Berndt D, Weiner M, Keagy B. The importance of deep venous reflux velocity as a determinant of outcome in patients with combined superficial and deep venous reflux treated with endovenous saphenous ablation. J Vasc Surg 2008;48:400-5; discussion 405-6.

3. Venous ultrasound reflux findings indicating treatment

Query used for the literature search

((venous ultrasound) AND (indication to treatment)) AND (lower limb)

Main findings

GIANESINI

The absolute 0.5 and 1 sec reflux must always be integrated in the whole leg hemodynamics evaluation. The mere presentation of a flash reflux evoked in just a segment of the vessel is not sufficient to indicate pathology.⁵⁰ The presence of a saphenous laminar low velocity retrograde flow draining into a re-entry perforating vein is not per se a reflux indicating pathology and therefore treatment.⁵⁴ Indeed, the presence of a venous reflux did not show a change in venous disease progression in the Edinburgh Study.55 The data show the importance of combining hemodynamic and clinical data before giving indication to treatment. Up to the knowledge of the authors, solid data on the indication to treatment are missing for the deep venous obstruction and/or reflux. The threshold of 50% stenosis has not yet been proved by significant evidence. A detailed IVUS assessment should be performed before eventual stenting in order also to minimize eventual complications related to the same procedure. The treatment should be proposed only in highly specialized centers after careful evaluation of the clinical impact of the hemodynamic disturbance.⁵⁰ In the context of pelvic venous disorders, the combination of hemodynamic and clinical parameters is of great importance as well. Pelvic vein dilation can not be considered per se indication to treatment as its incidental finding was detected in 47% of healthy subjects.56

Analyzed literature possible biases

- Lack of case-control comparison in venous stenting.
- Lack of hemodynamic biosignaling characterization.

Suggested next research lines

- Globally validated objective parameters to indicate treatment for deep venous obstruction and reflux.
 - Mechanotransduction investigations.

Related statement in layman's term for public vein-lymphatic awareness

FAKE-NEWS-FREE PHLEBOLOGY COMMUNICATION

The identification of a venous reflux or dilation at the ultrasound is not enough for indicating a treatment.

Suggested pertinent extra readings

- a) Schleimer K, Barbati ME, Grommes J, Hoeft K, Toonder IM, Wittens CHA, *et al.* Update on diagnosis and treatment strategies in patients with post-thrombotic syndrome due to chronic venous obstruction and role of endovenous recanalization. J Vasc Surg Venous Lymphat Disord 2019;7:592-600.
- b) Teter KA, Maldonado TM, Adelman MA. A systematic review of venous aneurysms by anatomic location. J Vasc Surg Venous Lymphat Disord 2018;6:408-13.
- c) Lopez AJ. Female Pelvic Vein Embolization: Indications, Techniques, and Outcomes. Cardiovasc Intervent Radiol 2015;38:806-20.

4. Venous ultrasound for superficial venous thrombosis

Query used for the literature search

(("venous thrombosis" [MeSH Terms]) AND ("lower extremity" [MeSH Terms])) AND ("ultrasonography" [MeSH Terms])

Main findings

Lower limb superficial venous thrombosis is a condition requiring awareness and management improvement. Few international guidelines are addressing the condition and no globally validated management protocol is currently available up to the knowledge of the authors. A concomitant contralateral superficial venous thrombosis has been reported in up to 25% of cases.7 The deep venous thrombosis risk is increased in superficial venous thrombosis patients, particularly in case of cancer, previous superficial venous thrombosis not related to chronic venous disease, age>75vo, personal history of deep venous thrombosis. A concurrent deep venous thrombosis has been reported in up to 53% of SVT cases.⁵⁷ The data suggest the importance of a full leg bilateral ultrasound scanning, including both the superficial and deep venous system.58 A recent publication pointed out the need of proper validated guidelines in superficial venous thrombosis ultrasound assessment, including the importance of routinely image the proximal 3 cm of the great saphenous vein, of assessing the eventual superficial venous thrombosis in districts of focal symptoms and of documenting the thrombus length and distance from confluences with the deep venous system.⁵⁹ Robust

GIANESINI

FAKE-NEWS-FREE PHLEBOLOGY COMMUNICATION

data on the proper ultrasound follow-up timing are missing, therefore the authors suggest to adapt the protocol to the individual subject thrombotic risk, performing a scanning only in case its outcome is going to change the therapeutic plan.

Analyzed literature possible biases

Lack of homogenous international ultrasound protocols in superficial venous thrombosis detection.

Suggested next research lines

Comparison of different scanning protocols for superficial venous thrombosis detection.

Related statement in layman's term for public vein-lymphatic awareness

Superficial venous thrombosis identification at the ultrasound must always include both limbs and both the deep and superficial systems.

Suggested pertinent extra readings

- a) Roddy S. Superficial venous thrombosis and compression ultrasound imaging. J Vasc Surg 2012;56:1178.
- b) Décousus H, Bertoletti L, Frappé P, *et al.* Recent findings in the epidemiology, diagnosis and treatment of superficial-vein thrombosis. Thromb Res 2011;127 Suppl 3:S81-5.

5. Venous ultrasound for deep venous thrombosis

Query used for the literature search

(((deep venous) AND (thrombosis)) AND (ultrasound)) AND (protocol)

Main findings

Ultrasound scanning for deep venous thrombosis detection must always be integrated by a proper clinical risk score, for example Wells score, and lab evaluation. In case of unlikely clinical risk, a negative D-dimer can safely exclude deep venous thrombosis. Ultrasound scanning should be performed in case of likely clinical probability or in case of unlikely clinical probability but with a positive D-dimer and in all patients in which probability was not assessed. Up to the authors knowledge there is no globally validated ultrasound protocol for ultrasound deep venous thrombosis detection. Limiting the scanning above the knee might leave a significant risk of distal thrombosis and embolization, therefore a full leg scanning, including peroneal and posterior tibial veins, is suggested by the authors. Right and left common fem-

oral vein spectral analysis should be included to assess symmetry. Compression ultrasound maneuver should be performed every 2 cm in order to avoid false negative.60 Special focus should be dedicated to symptomatic areas to exclude superficial venous thrombosis and/or other etiologies. 61 In case of distal deep venous thrombosis, serial imaging can be performed in carefully evaluated patients. A venous ultrasound scanning should be performed at 1 week or before if symptomatic, in order to assess possible extension.⁶² Calf deep venous thrombosis scanning specificity has been reported to be over 97%, yet the sensitivity was found to be around 56%. Therefore, proper care in the follow-up of the serial scanning is fundamental. 63 In case of ilio-caval extension suspect, an ilio-caval ultrasound, computed tomography or magnetic resonance should be taken into consideration. Whatever diagnostic assessment should be scheduled if leading to a possible change in the patient management.

Analyzed literature possible biases

Surveillance timing heterogeneity in the different reports.

Suggested next research lines

Validation of a global protocol for deep venous thrombosis ultrasound scanning.

Related statement in layman's term for public vein-lymphatic awareness

Ultrasound scanning for deep venous thrombosis detection must include a specialist visit and it should cover all the leg with assessments every 2 cm.

Suggested pertinent extra readings

- a) Kearon C, de Wit K, Parpia S. Diagnosis of deep vein thrombosis with D-dimer adjusted to clinical probability: prospective diagnostic management study. BMJ 2022;376:e067378.
- b) Zhang S, Chu W, Wang H, Liang Y, Fan Y, Liu H, *et al.* Evaluation of stability of deep venous thrombosis of the lower extremities using Doppler ultrasound. J Int Med Res 2020;48:300060520942098.
- c) Naringrekar H, Sun J, Ko C, Rodgers SK. It's Not All Deep Vein Thrombosis: Sonography of the Painful Lower Extremity With Multimodality Correlation. J Ultrasound Med 2019;38:1075-89.
- d) J Ultrasound Med 2019;38:1075-89. Zuker-Herman R, Ayalon Dangur I, *et al.* Comparison between two-point and three-point compression ultrasound for the diagnosis of deep vein thrombosis. J Thromb Thrombolysis 2018;45:99-105.

cover.

COPYRIGHT[©] 2023 EDIZIONI MINERVA MEDICA

GIANESINI FAKE-NEWS-FREE PHLEBOLOGY COMMUNICATION

6. Venous flow phasicity in ultrasound thrombosis de-

Query used for the literature search

(("venous" [Title/Abstract])) AND ("phasicity" [Title/Abstract1)

Main findings

A physiological phasicity exists among the ilio-femoral vein tract and the cardiac and respiratory motion. Venous thrombosis obstruction in between the cardio-respiratory pump and ilio-femoral tract can lead to a loss of this phasicity, which is considered a sign of possible thrombotic occlusion. In order to avoid false negative, it is mandatory to remind the presence of this phasicity can not exclude a thrombosis: for example, a collateral circulation could maintain the phasicity despite the thrombosis. An increase in the phasicity can be also the sign of a progressive recanalization of the previously obstructed vein tract and/or the consequence of a recently developed collateral circulation bypassing the thrombotic obstacle.⁶⁴ In this sense, the femoral way has been defined as a "window" to the pathology of the thorax, abdomen and pelvis. Waveform alterations at the femoral vein spectral analysis might indicate the need of cardiac, respiratory, abdominal and pelvic further investigations.65 At the same time, the alteration of such waveform is not always pathological: respiratory phases can interact with the cardiac pattern and modify the femoral vein flow phasicity, even up to its disappearance. 66 In fact, direct observation of eventual correlations between atrial pressure and femoral vein flow characteristics demonstrated that the use of pulsatile Doppler ultrasonography in the common femoral vein is not reliable for diagnosing increases of the same atrium pressure. In conclusion, assessing carefully the femoral vein hemodynamics is of fundamental importance to suspect occlusion, obstructions, thorax and abdominal alterations, yet an integrated diagnostic approach is necessary before coming to the final diagnosis.⁶⁷

Analyzed literature possible biases

Lack of standardization in respiratory act/Valsalva ampli-

Suggested next research lines

Identification of eventual correlations between phasicity restoration and vein tract recanalization.

Related statement in layman's term for public vein-lymphatic awareness

At the ultrasound, venous flow phasicity with the respiratory act can not exclude thrombosis. Ask your specialist for more information.

Suggested pertinent extra readings

- a) Denault AY, Aldred MP, Hammoud A, Zeng YH, Beaubien-Souligny W, Couture EJ, et al. Doppler interrogation of the femoral vein in the critically ill patient: The fastest potential acoustic window to diagnose right ventricular dysfunction? Crit Care Explor 2020;2:10.
- b) Necas M. Duplex ultrasound in the assessment of lower extremity venous insufficiency. Austral J Ultras Med 2010:13:37-45.
- c) Selis JE, Kadakia S. Venous Doppler sonography of the extremities: a window to pathology of the thorax, abdomen, and pelvis. AJR Am J Roentgenol 2009:193:1446-51.
- d) Cozcolluela MR, Sarría L, Sanz L, Martinez-Berganza MT, de Vera JM, Bernal A, et al. Correlation of central venous pressure with Doppler waveform of the common femoral veins. J Ultrasound Med 2000;19:587-92.

7. Significance of venous cyclic flow in cardiovascular disease management

Query used for the literature search

Pulsatile venous flow

Main findings

Right heart pump failure leads to a venous dilation with transmission of the pressure wave also in the femoral district. A small amount of phasic retrograde flow in the common femoral vein can be considered physiological and it has been found in around 20% of healthy subjects.⁶⁸ Nevertheless, a pulsatile common femoral vein flow demonstrated correlations with right-sided heart failure, even if with a low sensitivity.⁶⁹ This data suggest the finding of such pulsatile flow must lead to a diagnostic suspect in the valuable sonographer, yet femoral vein scanning can not be considered as screening tool for right-sided heart failure.66 High retrograde velocity peak recordings resulted to correlate with the degree of tricuspid regurgitation observed on echocardiography, yet an integrated patient investigation must be performed before coming to the final diagnosis.⁷⁰ The presence of pulsatile lower limb venous Doppler flow should alert the sonographer that a pathologic cardiac condition may be the culprit, especially in patients who have no such prior diagnosis.

Analyzed literature possible biases

Possible confounding between respiratory and heart induced hemodynamic impact.

GIANESINI FAKE-NEWS-FREE PHLEBOLOGY COMMUNICATION

Suggested next research lines

Evaluation of heart failure degree correlation with femoral vein hemodynamics synchronized with the respiratory function.

Related statement in layman's term for public vein-lymphatic awareness

At the ultrasound, venous cyclic flow is not always a sign of cardiac disease, but proper clinical evaluation of the single case is mandatory.

Suggested pertinent extra readings

a) Li X, Feng Y, Liu Y, Zhang F. Varicose Veins of the Lower Extremity Secondary to Tricuspid Regurgitation. Ann Vasc Surg 2019;60:477.e1-477.e6.

8. Ultrasound follow-up protocol after first deep venous thrombosis

Query used for the literature search

((ultrasound) AND (follow-up)) AND (venous thrombosis)

Main findings

Clinical thrombotic risk individual assessment is of paramount importance both in the general clinical patient management and in the ultrasound surveillance strategy definition. Apart the globally accepted indication of not repeating the scanning if its result is not going to change the therapeutic management, internationally validated algorithms defining the ultrasound surveillance timeline are missing and a significant risk of under/over scanning exams is present, together with the related healthcare organizational and economic burden. Compression ultrasonography negative predictive value is over 97% indicating the need of repeated compression ultrasound testing within one week for a limited number of cases. Over 20% of patients develops a post-thrombotic syndrome and/or a thrombosis recurrence at one year. Proper risk stratification and related ultrasound surveillance timeline planning should be customized to the specific patient scenario.71 Follow-up ultrasound assessment should be carefully planned in particular in patients with isolated calf vein thrombosis not undergoing anticoagulation and patients with recurrent signs and symptoms.⁷² Diagnostic management of deep venous thrombosis surveillance in patients already affected by a previous episode might be complicated by the possible persistent abnormal D-dimer levels, residual obstruction and high clinical risk predictors. Age-adjusted D-dimer compared to a fix cut-off value demonstrated to add reliability to the thrombo-embolic episode eventual identification.⁷³ Further difficulties in the best surveillance protocol definition have now been introduced by Covid pandemic which demonstrated to be associated with an increased deep venous thrombosis incidence. The need of ultrasound re-assessment has now to take this aspect into consideration as well.⁷⁴

Analyzed literature possible biases

Heterogenous study population and outcome measures in the evaluated surveillance protocols.

Suggested next research lines

Head-to-head comparison of different surveillance proto-

Related statement in layman's term for public vein-lymphatic awareness

After a deep venous thrombosis event, a surveillance timeline should be tailored to the specific case.

Suggested pertinent extra readings

a) Arabi YM, Burns KEA, Al-Hameed F, Alsolamy S, Almaani M, Mandourah Y, *et al.* Surveillance or no surveillance for deep venous thrombosis and outcomes of critically ill patients: A study protocol and statistical analysis plan. Medicine (Baltimore) 2018;97:e12258.

9. Intravenous ultrasound (IVUS) role in ilio-femoral venous stenting

Query used for the literature search

(("Stents/standards" [Mesh] OR "Stents/therapeutic use" [Mesh])) AND "Ultrasonography, Interventional" [Mesh]

Main findings

A recent literature review reported iliac vein compression in 24% of the asymptomatic population. Iliac vein compression has been also identified in up to 5% of the venous disease patients and in up to 49% of thrombosis cases.75 IVUS demonstrated a superior sensitivity compared to venography in the assessment of treatable ilio-femoral vein stenosis, therefore becoming the gold standard for the characterization of this condition.⁷⁶ IVUS anatomical stenosis detection showed a correlation with the stenotic pressure gradient variation.⁷⁷ Yet, a detailed history and clinical evaluation of the specific patient case must be done before indicating a related iliac vein procedure. IVUS is also providing the benefit of a qualitative detailed identification of the post-thrombotic wall residual damage, such as fibrosis, mural thickening, spurs, and trabeculations. This feature is of paramount importance in the diagnostic work-up and This document is protected by international copyright laws. No additional reproduction is authorized. It is permitted for personal use to download and save only one file and print only one copy of this Article. It is not permitted to distribute the electronic copy of the article through online internet and/or intranet file sharing systems, electronic mailing or any other means which may allow access to the Article for any Commercial Use is not permitted. The creation of derivative works from the Article is not permitted. The production of reprints for personal or commercial use is not permitted. The creation of derivative works from the Article is not permitted. use framing techniques the Article. It is not permitted post on The use of all or any part of the Article for any Commercial Use is not permitted. 3y, obscure, block, or change any copyright notices or terms of use which the Pu

related treatment strategy identification, considering that the stenosis degree can not be taken into consideration alone as absolute value. Therefore, IVUS is an essential tool for guiding the procedure and the same treatment indication. 78 Before providing guidelines with high grade recommendations for IVUS use, further investigations including randomized comparative trials, are needed.

Analyzed literature possible biases

Interobserver variability analysis is needed.

Suggested next research lines

Mid- and long-term venous stenting patency improvement following IVUS use.

Related statement in layman's term for public vein-lymphatic awareness

IVUS can be extremely beneficial in iliac vein stenosis investigation and treatment planning.

Suggested pertinent extra readings

- a) Chen ZH, Huang Y, Wang LP, Peng MY, Li C, Huang W. Preliminary study of hemodynamics of iliac venous compression syndrome using magnetic resonance imaging. J Vasc Surg Venous Lymphat Disord 2022:10:131-8.e3.
- b) Montminy ML, Thomasson JD, Tanaka GJ, Lamanilao LM, Crim W, Raju S. A comparison between IVUS and venography in identifying key parameters essential for iliac vein stenting. J Vasc Surg Venous Lymphat Disord 2019;7:801-7.
- c) Sang HF, Li JH, Du XL, Li WD, Lei FR, Yu XB, *et al.* Diagnosis and endovascular treatment of iliac venous compression syndrome. Phlebology 2019;34:40-51.
- d) Gagne PJ, Gasparis A, Black S, Thorpe P, Passman M, Vedantham S, *et al.* Analysis of threshold stenosis by multiplanar venogram and IVUS examination for predicting clinical improvement after iliofemoral vein stenting in the VIDIO trial. J Vasc Surg Venous Lymphat Disord 2018;6:48-56.

10. Ultrasound scanning protocol for lower limb lymphedema or lipedema

Query used for the literature search

(lymphedema OR lipedema) AND ultrasound AND (lower limb)

Main findings

Ultrasound scanning of the lower limb lymphatic and fat tissue is feasible and potentially of great clinical importance in lymphedema or lipedema patient management. Nevertheless, up to the authors knowledge, a validated protocol for ultrasound lower limb lymphedema and/or lipedema characterization has not yet been globally acquired. This is in line with the gaps already identified in the lymphedema guidelines field.⁷⁹ Potential ultrasound features have been reported for both lymphedema and lipedema. Lymphedema seems to be associated with increased skin thickness and dermal hypoechogenicity, particularly in the distal lower extremity, compared to lipedema or controls. Lipedema may be associated with increased thickness and hypoechogenicity of the subcutaneous fat. A cutoff value for ultrasound diagnosis of lipedema using thickness of the dermis and subcutaneous tissues has been recently published. In particular, the pre-tibial region showed good accuracy.80, 81 These findings are preliminary and large investigations are needed to confirm them. An ultrasound



2. VENOUS-LYMPHATIC DIAGNOSTICS

Assessment of leg veins & lymphatic eventual impairment requires a deep knowledge of the topic. A detailed clinical evaluation must be followed by appropriate investigations. An extremely common exam

is the ultrasound scanning: it presents great values in the diagnostic process, but it is also operator-dependent, thus making the expertise of the involved health-professional crucial.

The 10 below listed indications are supported by scientific evidence available for free, together with further educational material, at the herein reported website.

www.vwinfoundation.com/fake-news-free-project/

VENOUS-LYMPHATIC DIAGNOSTICS

- Echo-Doppler for lower limb venous disease detection must be performed
 with the patient in standing position. Pelvic sources of the disease must be
 excluded. Intravascular Ultrasound (IVUS) should always be taken into
 consideration for possibly treatable conditions.
- Lower limb venous echo-Doppler report must include the deep, saphenous and superficial system findings.
- The identification of a venous reflux or dilation at the ultrasound is not enough for indicating a treatment.
- Superficial venous thrombosis identification at the ultrasound must always include both limbs and both the deep and superficial systems.
- Ultrasound scanning for deep venous thrombosis detection must include a specialist visit and it should cover all the leg with assessments every 2 cm.
- At the ultrasound, venous flow phasicity with the respiratory act can not exclude thrombosis. Ask your specialist for more information.
- At the ultrasound, venous cyclic flow is not always a sign of cardiac disease, but proper clinical evaluation of the single case is mandatory.
- After a deep venous thrombosis event, a surveillance timeline should be tailored to the specific case.
- Intravenous ultrasound (IVUS) can be extremely beneficial in iliac vein stenosis investigation and treatment planning.
- A leg ultrasound for venous drainage assessment should always include also an assessment of the eventually coexisting lymphedema and/or lipedema.

Figure 2.—Public vein-lymphatic awareness evidence-based statements in layman's terms regarding venous reflux appropriate detection by ultrasound.

GIANESINI FAKE-NEWS-FREE PHLEBOLOGY COMMUNICATION

identification of different lymphedema stages has been proposed for the upper limb.82 Similar data collection are encouraged in the lower limb lymphedema and lipedema patients. A recent review pointed out the potential role of ultrasound elastography in moderate-to-advanced lymphedema, specifying further studies are needed for early detection (Figure 2).83

Analyzed literature possible biases

Heterogenous or not specified lymphedema and lipedema stages in the assessed studies populations.

Suggested next research lines

Ultrasound characterization of the different lymphedema and lipedema stages.

Related statement in layman's term for public vein-lymphatic

A leg ultrasound for venous drainage assessment should always also include an assessment of the eventually coexisting lymphedema and/or lipedema.

Suggested pertinent extra readings

- a) Gasparis AP, Kim PS, Dean SM, Khilnani NM, Labropoulos N. Diagnostic approach to lower limb edema. Phlebology 2020;35:650-5.
- b) Suehiro K, Morikage N, Ueda K, Samura M, Takeuchi Y, Nagase T, et al. Venous hemodynamics assessed with air plethysmography in legs with lymphedema. Vasc Med 2018;23:139-42.
- c) Jensen MR, Simonsen L, Karlsmark T, Bülow J. Lymphoedema of the lower extremities--background, pathophysiology and diagnostic considerations. Clin Physiol Funct Imaging 2010;30:389-98.

3. Superficial venous procedures

1. Indications to superficial venous treatment

Query used for the literature search

(((indication) AND (lower limb)) AND (chronic venous disease)) AND (treatment)

Main findings

or systematical to the Article. T

Proper indication to lower limb superficial venous reflux treatment is of paramount importance to avoid overtreatment as well as undertreatment, for both intentional and unintentional clinical malpractice.84 Venous reflux represents a risk factor for chronic venous disease development. Yet no significant difference in advanced CEAP clinical class presentation was reported in the groups with and without reflux at the 13 years follow-up in the Edinburgh Study.55 Therefore, anatomical reflux recurrence must not be the only outcome parameter and venous reflux presence cannot be considered as the only factor leading to treatment indication. This is clearly evident in the comparison between thermal tumescent and ultrasound guided foam sclerotherapy treatments: while the anatomical recurrence rate performance is in favor of a thermal tumescent approach, patient reported outcomes, morbidity and potentially cost-effectiveness might be in favor of ultrasound guided foam sclerotherapy.85 The concept of "appropriateness" is pivotal in this context. A valuable 2020 publication reported appropriateness in the thermal tumescent ablation of the saphenous and of the incompetent tributaries whenever associated with chronic venous disease symptoms. To the contrary, the ablation of a not refluxing anterior accessory saphenous vein during an incompetent great saphenous vein treatment has been considered rarely appropriate. In general, asymptomatic patients should not be treated. Perforating veins should be treated only if in a symptomatic patient in advanced stages of the disease.⁵⁰ Saphenous sparing demonstrated to be a reliable alternative, potentially with a reduction in the reflux recurrence rate, but properly collected data are needed to lead to a strong recommendation.86

Analyzed literature possible biases

Main focus on anatomical reflux recurrence.

Suggested next research lines

- Focus on quality of life, patients reported outcomes, cost-effectiveness.
 - Indication to treatment in asymptomatic patients.

Related statement in layman's term for public vein-lymphatic awareness

Documented vein signs, symptoms and reflux must be present to indicate a superficial venous procedure.

Suggested pertinent extra readings

- a) De Maeseneer MG, Kakkos SK, Aherne T, Baekgaard N, Black S, Blomgren L, et al. Editor's Choice - European Society for Vascular Surgery (ESVS) 2022 Clinical Practice Guidelines on the Management of Chronic Venous Disease of the Lower Limbs. Eur J Vasc Endovasc Surg 2022;63:184-267.
- b) Gianesini S, Obi A, Onida S, Baccellieri D, Bissacco D, Borsuk D, et al. Global guidelines trends and controversies in lower limb venous and lymphatic disease: Nar-

GIANESINI FAKE-NEWS-FREE PHLEBOLOGY COMMUNICATION

rative literature revision and experts' opinions following the vWINter international meeting in Phlebology, Lymphology & Aesthetics, 23-25 January 2019. Phlebology 2019;34(1 Suppl):4-66.

- c) Chen C, Cai Y, Long X, Fan X, Yuan D, Yang Y, et al. Age is not a barrier to good outcomes following ambulatory high ligation and stripping for varicose veins: A prospective cohort study. Medicine (Baltimore) 2019;98(:e18085.
- d) van der Velden SK, van den Bos RR, Pichot O, Nijsten T, De Maeseneer M. Towards an individualized management strategy for patients with chronic venous disease: Results of a Delphi consensus. Phlebology 2018:33:492-9.

2. Surgical and thermal tumescent techniques for great saphenous vein reflux treatment

Query used for the literature search

(great saphenous vein) AND (treatment)

Main findings

International guidelines generally agree in indicating thermal tumescent techniques for great saphenous vein reflux treatment over traditional surgical stripping or other devices. Nevertheless, these conclusions are mainly following the evidence regarding the anatomical recurrence rate and mini-invasive performance, rather than taking into consideration also quality of life, patient reported outcomes and cost-efficacy.7A recent review showed the overlapping anatomical outcome in the comparison of stripping vs. thermal tumescent. Interestingly, these last ones were not superior and potentially significantly inferior to ultrasound guided foam sclerotherapy in terms of generic quality of life. Future recommendations are encouraged to take into consideration several factors apart just the reflux reappearance, such as patients' values and preferences, anatomic considerations and surgical expertise.87 The Cochrane 2021 analysis on the specific treatment of the great saphenous vein pointed out that the conclusions are limited by the small number of data for the different head to head comparisons and the lack of homogeneity in outcome measures. All modalities showed overlapping technical success. No differences were reported in reflux recurrence, except for a possible long-term benefit of radiofrequency ablation compared to laser or stripping.88 The importance of not relying just on vein caliber has been recently demonstrated by the analysis of the correlation between vein diameters, clinical severity and quality of life. Vein caliber is a poor predictor of health-related quality of life, therefore it should not be used as single parameter to indicate eventual venous intervention. ⁸⁹ Age over 65 demonstrated not to be a barrier for the good vein procedure outcome in terms of CEAP class, Venous Clinical Severity Score and Patient Reported Outcome scores. ⁹⁰

Analyzed literature possible biases

Lack of homogeneous hemodynamic data collection and similar outcome measures.

Suggested next research lines

Mid-long term homogenous outcome measures in homogenous hemodynamic study populations.

Related statement in layman's term for public vein-lymphatic awareness

No significant difference in reflux reappearance risk is reported following surgical rather than endovenous thermal ablation of the great saphenous vein. No device has a whole performance better than the others.

Suggested pertinent extra readings

- a) Giannopoulos S, Rodriguez L, Chau M, Rodrigues D, Labropoulos N, Aziz F, *et al.* A Systematic Review About Outcomes of Percutaneous Treatment Modalities for Pathologic Saphenous And Perforating Veins. J Vasc Surg Venous Lymphat Disord 2022;10:1172-83.e5.
- b) Cosín Sales O. Ultrasound-guided interventional radiology procedures on veins. Radiologia (Engl Ed) 2022;64:89-99.
- c) Bellmunt-Montoya S, Escribano JM, Pantoja Bustillos PE, Tello-Díaz C, Martinez-Zapata MJ. CHIVA method for the treatment of chronic venous insufficiency. Cochrane Database Syst Rev 2021 Sep 30;9(9):CD009648.
- d) Gianesini S, Occhionorelli S, Menegatti E, Malagoni AM, Tessari M, Zamboni P. Femoral vein valve incompetence as a risk factor for junctional recurrence. Phlebology 2018;33:206-12.

3. Surgical and thermal tumescent techniques for small saphenous vein reflux treatment

Query used for the literature search

(small saphenous vein) AND (treatment)

Main findings

The small saphenous vein incompetence accounts for around 15% of varicose veins cases. Its treatment requires proper hemodynamic and anatomic knowledge, considering also its proximity with neural structures.⁹¹ Last Cochrane revision on the topic reported a better recurrence

the Article.

COPYRIGHT[©] 2023 EDIZIONI MINERVA MEDICA

GIANESINI

FAKE-NEWS-FREE PHLEBOLOGY COMMUNICATION

rate following endovenous laser ablation rather than traditional surgery, while uncertain evidence was found in the comparison between ultrasound guided foam sclerotherapy and surgery. 92 Endovenous thermal ablation by both laser and radiofrequency showed potential usefulness also in redo cases, with no impact of age, gender, CEAP class, laterality, device, Body Mass Index, or vein diameter on the final outcome.93 Preliminary data demonstrated safety and efficacy of a hybrid technique combining intra-operative intraluminal foam sclerotherapy injection and surgery.94 Further investigations and properly designed comparative trials are needed in the small saphenous vein incompetence field. Such studies should include a longer than 5 years follow-up, together with multiple outcome measures, among which pain, quality of life and cost effectiveness.

Analyzed literature possible biases

Lack of homogeneity in anatomical and hemodynamic small saphenous vein characteristics.

Suggested next research lines

Longer than 5 y f up comparative trials involving homogeneous population.

Related statement in layman's term for public vein-lymphatic

Preliminary data suggest endovenous thermal ablation of the small saphenous vein leads to a smaller percentage of reflux reappearance compared to surgical ablation.

Suggested pertinent extra readings

- a) Whiteley MS. Current Best Practice in the Management of Varicose Veins. Clin Cosmet Investig Dermatol 2022;6:567-83.
- b) Giannopoulos S, Rodriguez L, Chau M, Rodrigues D, Labropoulos N, Aziz F, et al. A Systematic Review About Outcomes of Percutaneous Treatment Modalities for Pathologic Saphenous And Perforating Veins. J Vasc Surg Venous Lymphat Disord 2022;10:1172-83.e5.
- c) Benfor B, Peden EK. A systematic review of management of superficial venous reflux in the setting of deep venous obstruction. J Vasc Surg Venous Lymphat Disord 2022:S2213-333X(22)00003-8.
- d) Kheirelseid EAH, Crowe G, Sehgal R, Liakopoulos D, Bela H, Mulkern E, et al. Systematic review and meta-analysis of randomized controlled trials evaluating long-term outcomes of endovenous management of lower extremity varicose veins. J Vasc Surg Venous Lymphat Disord 2018 Mar;6(2):256-270.

4. Catheters injecting sclerotherapy anatomical and clinical performance

Query used for the literature search

((mechanochemical) OR (catheter)) AND (sclerotherapy)

Main findings

A Cochrane revision on the topic confirmed endovenous laser and radiofrequency ablation as the most performing therapeutic options for saphenous vein reflux treatment.88 Mechanical Occlusion Chemically Assisted ablation (MOCA) indicates the use of a specific catheter (Clarivein) endowed with endothelial cutting elements: the term MOCA should not be used to indicate procedures performed by other devices always aimed to cut the endothelial lining (for example, Flebogrif) but with different specifics and scientific literature support. MOCA seems to be promising, but further evidence on the effectiveness, reinterventions, costs and health-related quality of life are needed.95 A 2022 network meta-analysis showed the lowest risk of procedural failure at 6 weeks follow-up following cvanoacrylate ablation, while in the long followup, CHIVA saphenous sparing option and traditional surgery demonstrated the best recurrence-free performance. Mechano-chemical ablation was included in the search, but it resulted to be not competitive against surgery or endovenous laser/radiofrequency.96 A dedicated randomized comparative trial showed a significantly better reflux recurrence rate following the use of endovenous laser ablation vs. MOCA, yet no significant differences in Venous Clinical Severity score and Aberdeen Varicose Veins Questionnaire.97 A 2021 revision on Flebogrif reported just 3 studies with a maximum of 12 months follow-up and a moderate methodology quality. The same revision recommended properly conducted data collection and head-to-head comparison before recommending the use of the device.98 In 2020, a meta-analysis dedicated to catheter directed sclerotherapy (without endothelial cutting elements), showed better ablation rates compared to direct injection sclerotherapy. Yet more data are needed to allow inclusion of this technical solution in the large revisions dedicated to the topic.99

Analyzed literature possible biases

Lack of homogeneity in the study populations hemodynamics and short f up.

Suggested next research lines

Flebogrif longer than 12 months head to head comparison with Clarivein.

overlay, obscure,

cover.

to the Article.

COPYRIGHT[©] 2023 EDIZIONI MINERVA MEDICA

GIANESINI

Related statement in layman's term for public vein-lymphatic

Catheters injecting sclerotherapy while incising the saphenous vein demonstrated to be safe (Clarivein, Flebogrif) and inferior to thermal ablation in venous reflux reappearance, but not inferior in some clinical outcomes (Clarivein).

Suggested pertinent extra readings

- a) Cosín Sales O. Ultrasound-guided interventional radiology procedures on veins. Radiologia (Engl Ed) 2022;64:89-99.
- b) Whing J, Nandhra S, Nesbitt C, Stansby G. Interventions for great saphenous vein incompetence. Cochrane Database Syst Rev 2021;8(8):CD005624.

5. Steam ablation clinical and anatomical performance

Query used for the literature search

((steam) AND (vein))

Main findings

In 2014 a randomized comparative trial demonstrated not inferiority of endovenous steam ablation versus endovenous laser ablation in reflux recurrence. Aberdeen Varicose Vein Questionnaire, EQ-5DTM and EQ-VAS improved similarly in the two groups. It must be noted that the comparison had a follow-up of just 1 year. 100 A more recent publication confirmed the satisfactory performance of steam ablation in patient's symptoms and venous hemodynamics, but always with a 1 year follow-up only. 101 Up to our knowledge literature reporting longer than 1 year follow-up was reported only in languages different from English. A Dutch publication reported a 5 year follow-up and a Norwegian one a comparative trial against stripping. 102, 103 Properly collected long term data are needed before including steam ablation in related guidelines with high recommendation grade.88

Analyzed literature possible biases

Short follow-up data and not English literature for longer follow-up.

Suggested next research lines

Longer than 5 years follow-up comparative data.

Related statement in layman's term for public vein-lymphatic awareness

Ablation of the great saphenous vein by steam is safe but more scientific data are needed before recommending it in place of laser or radiofrequency treatment.

Suggested pertinent extra readings

a) Whiteley MS. Glue, steam and Clarivein--Best practice techniques and evidence. Phlebology 2015;30(2 Suppl):24-8.

FAKE-NEWS-FREE PHLEBOLOGY COMMUNICATION

b) Thomis S, Verbrugghe P, Milleret R, Verbeken E, Fourneau I, Herijgers P. Steam ablation versus radiofrequency and laser ablation: an in vivo histological comparative trial. Eur J Vasc Endovasc Surg 2013;46:378-82.

6. Glue ablation clinical and anatomical performance

Query used for the literature search

(glue) and (vein)

Main findings

A 2021 meta-analysis reported no statistical difference in closure rates between cyanoacrylate ablation and endovenous thermal ablation by laser or radiofrequency. Symptoms were controlled similarly by the different techniques. Cyanoacrylate group showed less ecchymosis than radiofrequency and a significantly lower incidence ecchymosis, phlebitis and paresthesia compared to endovenous laser.¹⁰⁴ It must be specified data at 5 years follow-up are related only to a specific glue (Venaseal), following the randomized trial in comparison with radiofrequency ablation. 105 In a 2020 network metaanalysis, at 6 months follow-up. Venaseal demonstrated to be competitive against traditional surgery, laser, radiofrequency and MOCA in terms of anatomical recurrence, post-operative pain and adverse events. 106 Cost-effectiveness resulted not competitive compared to laser and radiofrequency ablation according to the United Kingdom health system analysis. 95 Venaseal demonstrated safety and efficacy also in ulcer patients reflux treatment, with potential benefit compared to saphenous reflux suppression by radiofrequency.¹⁰⁷ It must be clearly stated to the patient that the procedure leads to the deposition of a foreign body and that more than 2% of cases might developed related complications. 108

Analyzed literature possible biases

Heterogenous study populations among different types of glue.

Suggested next research lines

Head-to-head comparison of different glue types in clinical, hemodynamic and patient reported outcomes.

Related statement in layman's term for public vein-lymphatic awareness

Ablation of the great saphenous vein by glue has a clinical result not inferior to radiofrequency (Venaseal) at 5 years

GIANESINI FAKE-NEWS-FREE PHLEBOLOGY COMMUNICATION

and not inferior to laser at 2 years (Venablock). The patient must be informed the glue will remain as foreign body. Different glues have different scientific validation and this must be clearly stated.

Suggested pertinent extra readings

- a) O'Banion LA, Reynolds KB, Kochubey M, Cutler B, Tefera EA, Dirks R, *et al.* A comparison of cyanoacrylate glue and radiofrequency ablation techniques in the treatment of superficial venous reflux in CEAP 6 patients. J Vasc Surg Venous Lymphat Disord 2021;9:1215-21.
- b) Chan SSJ, Chan YC, Walsh SR, Chong TT, Choke ETC, Tiwari A, *et al.* Endovenous cyanoacrylate ablation for chronic venous insufficiency and varicose veins among Asians. Ann Acad Med Singap 2021;50:241-9.
- c) Dimech AP, Cassar K. Efficacy of Cyanoacrylate Glue Ablation of Primary Truncal Varicose Veins Compared to Existing Endovenous Techniques: A Systematic Review of the Literature. Surg J (N Y) 2020;6:e77-e86.
- d) Hartmann K. Endovenous (minimally invasive) procedures for treatment of varicose veins: The gentle and effective alternative to high ligation and stripping operations. Hautarzt 2020;71(Suppl 2):67-73.
- e) Parsi K, Roberts S, Kang M, Benson S, Baker L, Berman I, *et al.* Cyanoacrylate closure for peripheral veins: Consensus document of the Australasian College of Phlebology. Phlebology 2020;35:153-75.
- f) Radak D, Djukic N, Neskovic M. Cyanoacrylate Embolization: A Novelty in the Field of Varicose Veins Surgery. Ann Vasc Surg 2019;55:285-91.
- g) Epstein D, Onida S, Bootun R, Ortega-Ortega M, Davies AH. Cost-Effectiveness of Current and Emerging Treatments of Varicose Veins. Value Health 2018;21:911-20.
- h) Bissacco D, Stegher S, Calliari FM, Viani MP. Saphenous vein ablation with a new cyanoacrylate glue device: a systematic review on 1000 cases. Minim Invasive Ther Allied Technol 2019;28:6-14.

7. Saphenous sparing

Query used for the literature search

((spahenous sparing) OR (chiva)) OR (asval)

Main findings

Lower limb chronic venous disease can be treated by different procedural approaches. A fundamental distinction must be made between different techniques and strategies. While the technique indicates the selected therapeutic instruments, the strategy refers to the hemodynamic plan designed to restore a physiological venous drainage. Ablative strategy is aimed to remove the vein affected by the reflux, while saphenous sparing approaches are aimed to convert the reflux in an anti-inflammatory flow by closing the leaking points of the system (so called "CHIVA")109 or by ablating only the incompetent tributaries (so called "ASVAL").110 A Cochrane reported that CHIVA may make little or no difference compared to traditional surgery and endovenous thermal ablation, yet the conclusions reported also the need to increase the dedicated research as the evidence so far is of low certainty.86 A recent meta-analysis supported CHIVA as it seemed to have superior clinical benefits on long-term efficacy for treating varicose veins. 111 A significant literature is also in support of ASVAL, but properly randomized trials are needed before releasing a high grade recommendation.¹¹⁰ Endovenous laser and radiofrequency demonstrated to be safe and effective in the short term follow-up for segmental great saphenous vein treatment aimed to suppress the reflux without ablating all the refluxing vessel. 112 Significant expertise in hemodynamics and proper patient selection is mandatory before performing saphenous sparing procedures.113

Analyzed literature possible biases

Heterogeneous study populations in terms of hemodynamics patterns.

Suggested next research lines

Multi-center randomized comparative trials testing saphenous sparing *vs.* thermal tumescent in homogeneous populations.

Related statement in layman's term for public vein-lymphatic awareness

In expert hands, procedures not eliminating the saphenous vein can be a valid alternative to procedures aimed to remove the saphenous trunk.

Suggested pertinent extra readings

- a) Alozai T, Huizing E, Schreve MA, Mooij MC, van Vlijmen CJ, Wisselink W, *et al.* A systematic review and meta-analysis of treatment modalities for anterior accessory saphenous vein insufficiency. Phlebology 2022;37:165-79.
- b) González Cañas E, Florit López S, Vilagut RV, Guevara-Noriega KA, Santos Espí M, Rios J, *et al.* A randomized controlled noninferiority trial comparing radiofrequency with stripping and conservative hemodynamic cure for venous insufficiency technique for insufficiency

GIANESINI FAKE-NEWS-FREE PHLEBOLOGY COMMUNICATION

of the great saphenous vein. J Vasc Surg Venous Lymphat Disord 2021;9:101-2.

- c) Parés JO, Juan J, Tellez R, Mata A, Moreno C, Quer FX, *et al.* Varicose vein surgery: stripping versus the CHIVA method: a randomized controlled trial. Ann Surg 2010;251:624-31.
- d) Carandina S, Mari C, De Palma M, Marcellino MG, Cisno C, Legnaro A, *et al.* Varicose vein stripping *vs.* haemodynamic correction (CHIVA): a long term randomised trial. Eur J Vasc Endovasc Surg 2008;35:230-7.
- e) Zamboni P, Cisno C, Marchetti F, Mazza P, Fogato L, Carandina S, *et al.* Minimally invasive surgical management of primary venous ulcers *vs.* compression treatment: a randomized clinical trial. Eur J Vasc Endovasc Surg 2003:25:313-8.

8. Superficial venous disease periprocedural thrombotic risk management

Query used for the literature search

((thrombosis) AND (varicose veins)) AND (procedure)

Main findings

The thrombotic risk associated with varicose veins procedures has been reported to be low after endovenous thermal ablation (<2%). Nevertheless, limited data are available on non-thermal non-tumescent devices use and thrombotic complications have been documented in more than 6% of cases. 114 At the same time, caution in such risk management was previously requested by data showing up to 16% of thrombosis following endovenous thermal ablation. 115 Properly assessing the thrombotic risk of both the patient and of the procedure is of paramount importance. Unfortunately, data allowing proper scoring of the different thrombotic risk along the several chronic venous disease stages are still missing, as well as for the specific risk stratification of the different procedural options. An extended course of thromboprophylaxis demonstrated to reduce the risk of developing deep venous thrombosis compared to a short course. However, the available data did not stratify on the patients thrombotic risk. 116 Endothermal Heat Induced Thrombosis incidence has been documented in very rare cases (0.11%) for EHIT type 3, 0.013% for EHIT type 4, 0.063% for other thrombosis), 117 leading to questioning the real necessity of routine post-operative ultrasound surveillance. 118 In conclusion, until larger randomized comparative trials won't be published on the topic, maximum care in not underestimating the thrombotic risk of superficial venous procedures must be paid, focusing on properly assessing the risk of both the patient and of the procedure in an individualized way.

Analyzed literature possible biases

Different outcome measures (clinical, ultrasound, lab) for thrombosis detection.

Suggested next research lines

Multi-center head-to-head thromboprophylaxis schemes comparison, with homogeneous thrombosis detection outcome measures.

Related statement in layman's term for public vein-lymphatic awareness

All venous procedures bring a small but potentially significant thrombo-embolic risk: individual risk and related prophylaxis must be performed by an expert physician.

Suggested pertinent extra readings

- a) Boyle E, Reid J, O'Donnell M, Harkin D, Badger S. Thromboprophylaxis for varicose vein procedures A national survey. Phlebology 2019;34:598-603.
- b) Sweetland S, Green J, Liu B, Berrington de González A, Canonico M, Reeves G, *et al.* Duration and magnitude of the postoperative risk of venous thromboembolism in middle aged women: prospective cohort study. BMJ 2009;339:b4583.

9. Superficial venous disease periprocedural graduated compression indication

Query used for the literature search

(((stockings) AND (graduated compression)) AND (venous)) AND (procedure)

Main findings

Graduated compression use after lower limb veins procedures is generally considered a fundamental practice. Yet, literature and related guidelines recommendations have shown a tendency toward heterogeneity and uncertainty regarding the real benefit brought by the same compression in this context. In 2019 a joint societies document focused on the use of compression as best practice, leaving to the physicians the individual case benefit evaluation. This document delivered a 2C recommendation for compression use after surgical or endothermal saphenous ablation. 119 Interestingly, a couple of years later, another group gave a IA indication to compression after stripping and/or extensive phlebectomies and just stated that compression should be considered following sclerotherapy or thermal saphenous ablation.¹²⁰ Up to our knowledge, the literature assessing the eventual benefit of compression after a procedure has not yet produced a significant amount of data is document is protected by international copyright laws. No additional reproduction is authorized. It is permitted for personal use to download and save only one file and print only one copy of this Article. It is not permitted to distribute the electronic copy of the article through online internet and/or intranet file sharing systems, electronic mailing or any other means which may allow access The production of reprints for personal or commercial use is not permitted. It is not permitted to remove, The creation of derivative works from the Article is not blisher may post on the Article. It is not permitted to f The use of all or any part of the Article for any Commercial Use is not permitted.

the Article.

Vol. 42 - No. 2

coming from clinically and hemodynamically and demographically homogeneous populations, undergoing always comparable procedures, therefore a proper meta-analysis is not yet feasible.121 Moreover, it should be noted that compression aim is not just thromboprophylaxis, therefore also its impact on recovery time, quality of life, edema and hematoma control should be taken into consideration, together with several other aspects, among which the costeffectiveness. 122 Expert physicians should always assess the single case benefit and the related risk/benefit ratio, knowing that compression demonstrated its high safety profile, as long as prescribed by expert professionals.

Analyzed literature possible biases

Lack of homogenous data collection in terms of outcome measures, procedure type and intensity (for example segmental vs. extensive ablation).

Suggested next research lines

Multicenter randomized comparative trials assessing objective clinical and patient reported outcomes after a vein procedure with/without compression.

Related statement in layman's term for public vein-lymphatic

Right after a venous procedure, certified graduated compression stockings can be beneficial, as long as prescribed by an expert health professional.

Suggested pertinent extra readings

- a) Tan MKH, Salim S, Onida S, Davies AH. Postsclerotherapy compression: A systematic review. J Vasc Surg Venous Lymphat Disord 2021;9:264-74.
- b) Shalhoub J, Lawton R, Hudson J, Baker C, Bradbury A, Dhillon K, et al. Graduated compression stockings as adjuvant to pharmaco-thromboprophylaxis in elective surgical patients (GAPS study): randomised controlled trial. BMJ 2020;369:m1309.
- c) Suna K, Herrmann E, Kröger K, Schmandra T, Müller E, Hanisch E, et al. Graduated compression stockings in the prevention of postoperative pulmonary embolism. A propensity-matched retrospective case-control study of 24,273 patients. Ann Med Surg 2020;56:203-10.

10. Superficial venous disease procedures complications incidence & management

Query used for the literature search

((complications) AND (superficial venous)) AND (procedure)

Main findings

Both superficial venous surgery and endovenous procedures demonstrated to be safe and associated with a low rate of complications, as long as performed by expert professionals.

All the interventions share the following possible side effects: allergy to the eventual anesthetic/ablation drug, infection, bleeding, nerve and lymphatic damage, arterio-venous-lymphatic fistula, thrombosis, pain, skin ulceration/ burn, bruises, hematoma, catheter/fiber fracture and migration. The use of glue can lead to granuloma and to foreign body migration. Informing patients about the foreign body nature of the glue assisted ablation is mandatory.88 Catheters used for mechano-chemical ablation can get stuck into the vein, forcing to a retrograde inversion stripping. 123 In the short term, postprocedural pain has been reported to be potentially lower following non-thermal non-tumescent. These last ones showed also lower rates of ecchymo-

3. VENOUS PROCEDURES

Industrialized countries population is presenting constantly increasing mean age, sedentarism and tendency to obesity. These facts parallel the equally constantly increasing demand for leg chronic venous disease interventional treatment. Different techniques can be used:



111

surgery, endovenous thermal ablation (Laser, Radiofrequency, endovenous non thermal ablation (glue, foam-assisted non-thermal ablation), sclerotherapy (described in an entirely dedicated section of this document). Two main strategies can be applied: ablation of the diseased vein or restoration of a normal flow by closure of selective diseased vein segments. Evidence-based facts on the topic are reported below, with insights available at www.vwinfoundation.com/fake-news-free-project/

SUPERFICIAL VENOUS PROCEDURES

- Documented vein signs, symptoms & reflux must be present to indicate a superficial venous procedure.
- No significant difference in reflux reappearance risk is reported following surgical rather than endovenous thermal ablation of the great saphenous vein. No device has a whole performance better than the others.
- Preliminary data suggest endovenous thermal ablation of the small saphenous vein
- leads to a smaller percentage of reflux reappearance compared to surgical ablation. Catheters injecting sclerotherapy while incising the saphenous vein demonstrated to be safe (Clarivein®, Flebogrif®) and inferior to thermal ablation in venous reflux reappearance, but not inferior in some clinical outcomes (Clarivein®).
- Ablation of the great saphenous vein by steam is safe but more scientific data are needed before recommending it in place of laser or radiofrequency treatment.
- Ablation of the great saphenous vein by glue has a clinical result not inferior to radiofrequency (Venaseal®) at 5 years and not inferior to laser at 2 years (Venablock®). The patient must be informed the glue will remain as foreign body. Different glues have different scientific validation and this must be clearly stated
- In expert hands, procedures not eliminating the saphenous vein can be a valid
- alternative to procedures aimed to remove the saphenous trunk All venous procedures bring a small but potentially significant thrombo-embolic risk: individual risk and related prophylaxis must be performed by an expert
- Right after a venous procedure, certified graduated compression stockings can be beneficial, as long as prescribed by an expert health professional.

 Superficial venous disease procedures are safe, yet significant complications can
- happen, therefore only expert physicians should be involved in their management

Figure 3.—Public vein-lymphatic awareness evidence-based statements in layman's terms regarding superficial venous procedures.

INTERNATIONAL ANGIOLOGY

GIANESINI

FAKE-NEWS-FREE PHLEBOLOGY COMMUNICATION

sis, while no difference was identified in paresthesia, skin pigmentation and thrombosis. 124 The reported thrombotic complications of endovenous heat induced thrombosis and deep venous thrombosis associated with thermal tumescent techniques are low (<2%). A dedicated review recently suggested non-thermal non-tumescent approaches might lead to a higher thrombotic complication rate (up to 6%). 114 Nevertheless, properly powered trials with long follow-up observation are needed on the topic (Figure 3).

Analyzed literature possible biases

Lack of head-to-head safety profile comparison among different techniques in homogeneous study population.

Suggested next research lines

Real world data on venous procedure complications.

Related statement in layman's term for public vein-lymphatic awareness

Superficial venous disease procedures are safe, yet significant complications can happen, therefore only expert physicians should be involved in their management.

Suggested pertinent extra readings

- a) Eysenbach LM, Koo KSH, Monroe EJ, Reis J, Perkins JA, Shivaram GM. Migration of n-BCA glue as a complication of venous malformation treatment in children. Radiol Case Rep 2021;16:3526-33.
- b) Parsi K, Kang M, Yang A, *et al.* Granuloma formation following cyanoacrylate glue injection in peripheral veins and arteriovenous malformation. Phlebology 2020;35:115-23.
- c) Lun Y, Shen S, Wu X, *et al.* Laser fiber migration into the pelvic cavity: A rare complication of endovenous laser ablation. Phlebology 2015;30:641-3.
- d) Dexter D, Kabnick L, Berland T, *et al.* Complications of endovenous lasers. Phlebology 2012;27 Suppl 1:40-5.

4. Deep venous and malformations

1. Deep venous pathophysiology

Query used for the literature search

((deep venous) AND (pathophysiology)) AND (lower limb)

Main findings

Lower limb deep venous insufficiency can be caused by flow obstruction and/or by valve incompetence. In the first case, an intraluminal thrombosis or external compression (tumor, anatomic variants, aneurysms, etc) can be identified as cause of deep reflux. This latter can also be the consequence of the vein drainage volume overload by central causes (heart failure, for example) and/or of the valve structure compromission by previous insults (thrombotic inflammation, scarring and adhesions). Patients affected by an active or healed leg venous ulcer showed an ilio-caval obstruction in up to 37% of cases. Risk factors independently associated with a >80% obstruction are female gender, previous deep venous thrombosis and deep reflux. 125 Prompt identification and proper management of deep venous thrombosis is of paramount importance to decrease the post-thrombotic syndrome risk, which is expected in 20% to 50% of patients, with 5% to 10% developing the most advanced stage, including ulceration. Principal risk factors for post-thrombotic syndrome are extensive thrombosis, recurrent insilateral events, persistent leg symptoms for more than 1 month after the diagnosis, obesity, and advanced age.³⁶ In the population affected by superficial venous reflux, a deep reflux has been reported up to 40% of cases and mainly associated with obesity. Gender predominance has been reported in a heterogenous way in the literature. 126 The main localization of deep reflux in patients with primary superficial venous insufficiency is in the common femoral vein and it is of short duration: a possible explanation of the benefit of superficial reflux abolition on deep venous incompetence restoration.127

Analyzed literature possible biases

Methodology and study population heterogeneity in epidemiology assessment.

Suggested next research lines

- Multiracial deep venous disease burden assessment.
- Obesity induced deep venous hypertension management.

Related statement in layman's term for public vein-lymphatic awareness

Not only the superficial venous system must be assessed: deep veins of the leg can present a reflux because of spontaneous or post-thrombotic or post-trauma valve damage and/or vein obstruction.

Suggested pertinent extra readings

a) Luo P, Xu J, Cheng S, Xu K, Xu K, Jing W, Zhang F, *et al.* Large-scale genetic correlation scanning and causal association between deep vein thrombosis and human blood metabolites. Sci Rep 2022;12:7888.

GIANESINI FAKE-NEWS-FREE PHLEBOLOGY COMMUNICATION

- b) Benfor B, Peden EK. A systematic review of management of superficial venous reflux in the setting of deep venous obstruction. J Vasc Surg Venous Lymphat Disord 2022 Jan 20:S2213-333X(22)00003-8
- c) Navarrete S, Solar C, Tapia R, Pereira J, Fuentes E, Palomo I. Pathophysiology of deep vein thrombosis. Clin Exp Med 2022. [Epub ahead of print].
- d) Radaideh Q, Patel NM, Shammas NW. Iliac vein compression: epidemiology, diagnosis and treatment. Vasc Health Risk Manag 2019;15:115-22.
- e) Bradbury A, Evans CJ, Allan P, Lee AJ, Ruckley CV, Fowkes FG. The relationship between lower limb symptoms and superficial and deep venous reflux on duplex ultrasonography: The Edinburgh Vein Study. J Vasc Surg 2000;32:921-31.

2. Superficial venous insufficiency role in deep venous disease

Query used for the literature search

(((superficial) AND (deep)) AND (reflux)) AND (abolition))

Main findings

Great and small saphenous system reflux suppression demonstrated to be safe and potentially effective also in eventually coexisting deep venous reflux management. 128 A recent analysis reported successful deep reflux suppression in about a third of patients, particularly in case of segmental rather than axial deep drainage compromission. 129 Popliteal or femoral reflux velocities lower than 10 cm/sec have been found to be associated with a more pronounced improvement in both the venous filling index and the venous clinical severity score following superficial venous reflux treatment. 130 It must be noted that cases affected by deep venous reflux presented a significant rate of complications following superficial venous ablation in a dedicated publication, therefore proper patient selection must be performed before indicating the treatment.¹³¹ Preliminary evidence suggests that superficial venous reflux ablation is safe also in case of concurrent deep venous obstruction, eventually combined with resolution of the same drainage impediment. Nevertheless, additional investigations are needed to confirm safety and efficacy of superficial venous reflux suppression in relieving signs and symptoms associated with the deep venous obstruction. 132

Analyzed literature possible biases

- Heterogeneity in the study populations.
- Short follow-up assessment.

Suggested next research lines

- Deep venous treatment timing after/before superficial venous reflux suppression.
- Potential mechanisms for the development of venous insufficiency and deep venous disease due to hypoxia and apoptosis of the vein wall.

Related statement in layman's term for public vein-lymphatic awareness

Patients with superficial venous insufficiency and deep venous reflux might be candidate for superficial venous treatment, yet an expert evaluation of the specific case is needed.

Suggested pertinent extra readings

- a) Köksoy C, Bahçecioğlu İB, Çetinkaya ÖA, Akkoca M. Iliocaval outflow obstruction in patients with venous ulcers in a small comparison study between patients with primary varicose veins and chronic deep vein disease. J Vasc Surg Venous Lymphat Disord 2021;9:703-11.
- b) Hong KP, Kim DK. The Effect of Saphenous Vein Ablation on Combined Segmental Popliteal Vein Reflux. Korean J Thorac Cardiovasc Surg 2018;51(5):338-43.
- c) Hirmerova J, Seidlerova J, Subrt I. Deep vein thrombosis and/or pulmonary embolism concurrent with superficial vein thrombosis of the legs: cross-sectional single center study of prevalence and risk factors. Int Angiol 2013;32(4):410-6.
- d) MacKenzie RK, Allan PL, Ruckley CV, Bradbury AW. The effect of long saphenous vein stripping on deep venous reflux. Eur J Vasc Endovasc Surg 2004;28:104-7.

3. Iliac venous stenosis proper management

Query used for the literature search

(iliac vein) AND (stenosis)

Main findings

Iliac vein tract is the principal route of venous drainage from the lower limbs. Yet, a globally accepted definition of "hemodynamically significant iliac vein stenosis" is still missing and investigations focused on direct pressure measurements remain inconclusive. Up to 66% of the general population may have an asymptomatic nonthrombotic iliac vein lesion, therefore proper indication to treatment is of paramount importance to avoid under/over treatment. Asymptomatic patients without severe signs of venous hypertension should not be treated invasively. Only cases showing a life-affecting condition should be addressed to the stenosis dilation and eventual stenting. 133

GIANESINI FAKE-NEWS-FREE PHLEBOLOGY COMMUNICATION

A detailed diagnostic work up should be performed by dedicated centers, including clinical evaluation, duplex ultrasonography, computed tomography and/or magnetic resonance venography. Intraoperatively use of IVUS demonstrated superiority in relation to venography. IVUS determines the degree of stenosis detecting the presence and characteristics of intraluminal obstructions, of the wall and of eventual residual thrombus fragments. It also determines the segment to position the stent at best, based also on the inflow and outflow. Venography demonstrated to underestimate the obstruction degree in approximately 30% of cases, failing to identify greater than 50% stenosis in 25% of patients. 134 Venous occlusion plethysmography have been proposed as a possible tool for quantifying the iliac stenosis impact and the possible stenting benefit, but preliminary data are not supporting its use. 135 Once the indication to treatment is given, the main option is endovenous by angioplasty and eventual stenting. Significant data are missing in the head-to-head comparison between angioplasty and stenting, but angioplasty alone is usually not considered sufficient to overcome the elastic recoil of the stenosis. Open surgery procedures did not show outcomes leading to high recommendation grades in the guidelines and must be performed, if and whenever necessary, only in highly specialized centers, taking into consideration that up to 40% complication rate has been reported. Conservative management by graduated compression and adapted physical exercise should always be taken into consideration. Whatever treatment strategy is indicated, close follow-up is part of the management plan. 120

Analyzed literature possible biases

- Lack of homogeneous stenosis definition.
- Lack of objective outcome measures to compare the results.

Suggested next research lines

- Chronic venous obstruction management in obese patients before severe weight reduction attempt.
- Head-to-head appropriate conservative versus invasive chronic venous obstruction management.

Related statement in layman's term for public vein-lymphatic awareness

A narrowing of the iliac vein is present in more than 50% of the population: a caliber reduction alone is not an indication to treatment *per se*. Only specialized centers should treat iliac vein stenosis and only after careful evaluation of the risk and benefit.

Suggested pertinent extra readings

- a) Saleem T, Raju S. An overview of in-stent restenosis in iliofemoral venous stents. J Vasc Surg Venous Lymphat Disord 2022;10:492-503.e2.
- b) Rossi FH, Rodrigues TO, Izukawa NM, *et al.* Best practices in diagnosis and treatment of chronic iliac vein obstruction. J Vasc Bras 2020;19:e20190134.
- c) Kutsenko O, McColgan Y, Salazar G. Iliac Vein Stenosis: Is the Data Strong Enough for Stenting in the Young Pelvic Venous Disorders (PeVD) Population? Tech Vasc Interv Radiol 2021;24:100733.
- d) Saleem T, Raju S. Comparison of IVUS and multidimensional contrast imaging modalities for characterization of chronic occlusive iliofemoral venous disease: A systematic review. J Vasc Surg Venous Lymphat Disord 2021;9:1545-56.e2.

4. Ilio-femoral venous stenting indications

Query used for the literature search

((iliac vein) AND (stenting)) AND (indication)

Main findings

Often iliac vein stenosis studies are not reporting a detailed hemodynamic characterization and they are often including patients previously affected by deep venous thrombosis. Moreover, the assessment is usually done just in the supine position, potentially altering the stenosis degree.

The obstruction must be evaluated into clinical context in order to provide proper indication to stenting. 136 Advanced chronic venous disease signs and symptoms must be documented before indicating the treatment, avoiding procedures just for anatomical stenosis finding. In the clinical scenario, also pelvic venous disorder manifestations must be taken into account as possible indication to treatment. Among such symptoms, chronic pelvic pain, perineal heaviness, urinary urgency, postcoital pain, and vulvar or superficial non-saphenous veins varicosities must be included. In this context, iliac vein treatment can be taken into consideration together with ovarian vein embolization and/ or direct embolization of the perineal varicosities. A paucity of evidence-based data has been produced so far, therefore further investigations are needed before providing high grade recommendations. A 6 months follow-up double-blind randomized clinical trial compared medical treatment (aminaphtone, 20-30 mmHg graduated compression stockings and bandaging) vs. iliac vein stenting in 207 severe chronic venous disease patients, reporting superiority of the intervention in pain, venous clinical se-

to the Article.

COPYRIGHT[©] 2023 EDIZIONI MINERVA MEDICA

GIANESINI

FAKE-NEWS-FREE PHLEBOLOGY COMMUNICATION

verity score and quality of life. Further studies including properly developed pharmacological, graduated compression and exercise protocols head-to-head comparison with stenting are needed, in particular with a mid-long term follow-up.133 Rizvi et al. reported a 98.6% of stent patency at two years in non-thrombotic iliac vein lesions. 137 Yet, in the 12 months follow-up, complications have been reported in up to 39% of cases, therefore pointing out the need of further proper investigations on the topic and of only dedicated centers management for this kind of procedure. 138

Analyzed literature possible biases

Heterogenous study populations in short follow-up analy-

Suggested next research lines

- Iliac vein stenosis stenting indication with/without
- Qualitative and quantitative assessment of the vein inflow.

Related statement in layman's term for public vein-lymphatic

Ilio-femoral venous stenting for obstruction must be performed after specialist careful evaluation and only in patients affected by severe compromission.

Suggested pertinent extra readings

- a) Taha MAH, Busuttil A, Bootun R, Thabet BAH, Badawy AEH, Hassan HA, et al. A clinical guide to deep venous stenting for chronic iliofemoral venous obstruction. J Vasc Surg Venous Lymphat Disord 2022:10:258-66.e1.
- b) Kutsenko O, McColgan Y, Salazar G. Iliac Vein Stenosis: Is the Data Strong Enough for Stenting in the Young Pelvic Venous Disorders (PeVD) Population? Tech Vasc Interv Radiol 2021;24:100733.
- c) Rodrigues LDS, Bertanha M, El Dib R. Association between deep vein thrombosis and stent patency in symptomatic iliac vein compression syndrome: Systematic review and meta-analysis. J Vasc Surg Venous Lymphat Disord 2021;9:275-84.
- d) Hansrani V, Moughal S, Elmetwally A. A review into the management of May-Thurner syndrome in adolescents. J Vasc Surg Venous Lymphat Disord 2020;8:1104-10.

5. Deep venous reflux management

Query used for the literature search

(deep venous) AND (reflux)

Main findings

Deep venous reflux definition is not globally agreed in the scientific community. In the same way, the reflux extent and hemodynamic impairment to make it considered significant have not yet been univocally characterized. Confounding factors such as the different definitions of "segmental" reflux and the frequent coexistence of superficial venous reflux make this task challenging. Deep reflux extended all the way to the knee and calf demonstrated to be associated with a severe compromission of the lower limb drainage, independently by the eventual superficial venous reflux coexistence. A system to classify deep venous reflux severity not based just on the anatomical location is needed. 139 Several options have been proposed for deep venous reflux management, among which ligation of deep veins, transposition, transplantation, primary valve repair, autogenous and artificial valve substitutes. The reflux primary or secondary etiology, patient's specific preference and the surgical skills determine the technical choice that, whatever it is, so far and up to our knowledge, produced heterogeneous results, with a limited number of treated cases and not significantly long follow-up. Along the years many attempts to use a biologic or artificial valve has been reported, nevertheless the outcome remains underpowered in number of treated cases and followed up for a short time. 140 In this context proper conservative measures remain of pivotal importance for deep venous reflux. Among these, graduated compression, whenever appropriately prescribed, demonstrated objective benefit in venous hypertensions reduction. 141 Further investigations are needed to identify the most effective protocol in deep venous reflux management.

Analyzed literature possible biases

Few data regarding isolated deep reflux and without previous thrombosis.

Suggested next research lines

Head-to-head comparison among different deep venous reflux approaches, with properly powered study population and long follow-up.

Related statement in layman's term for public vein-lymphatic awareness

Deep venous reflux can be managed by proper elastic compression and, eventually, by superficial reflux treatment. Deep venous reflux surgical treatment is to be performed only in highly specialized centers and it is still in need of strong scientific validation.

GIANESINI

FAKE-NEWS-FREE PHLEBOLOGY COMMUNICATION

Suggested pertinent extra readings

- a) Nakayama M. The Incidence, Clinical Importance and Management of Incompetent Gastrocnemius Vein. Ann Vasc Dis 2016;9:35-41.
- b) Labropoulos N, Tassiopoulos AK, Kang SS Mansour MA, Littooy FN, Baker WH. Prevalence of deep venous reflux in patients with primary superficial vein incompetence. J Vasc Surg 2000;32:663-8.
- c) Mayberry JC, Moneta GL, DeFrang RD, Porter JM. The influence of elastic compression stockings on deep venous hemodynamics. J Vasc Surg 1991;13:91-9.
- d) Cornwall JV, Doré CJ, Lewis JD. Graduated compression and its relation to venous refilling time. Br Med J (Clin Res Ed) 1987;295:1087-90.

6. Popliteal vein aneurysm management

Query used for the literature search

(popliteal vein) AND (aneurysm)

Main findings

A not univocal definition of popliteal vein aneurysm is present in the literature according to our search. Generally, it is indicated as a persistent isolated vein dilation starting from 1.5 times the normal diameter. Popliteal vein aneurysm is the most common vein dilation of the lower extremity deep venous system and it generally manifests itself by pain, palpable mass, venous hypertension signs and symptoms, thrombo-embolic complications and rupture. Surgery remains the treatment of choice whenever symptomatic. If asymptomatic but saccular, the surgical indication persists because of the thrombo- embolic potential risk. If fusiform, larger than 2 cm aneurysm must be taken into consideration for intervention. Up to our knowledge, no significant large studies confirmed the cutoff diameter for indication to treatment. The most used technical option is tangential aneurismectomy with lateral venorraphy. Other possible technical solutions are resection with end-to-end anastomosis or resection with vein/ PTFE interposition. No endovascular options have been documented properly up to our search. Ultimately, the technical choice must follow the single case evaluation.¹⁴² A debate remains open in the scientific community regarding the eventual need of inferior vena cava filter temporary insertion in case of ilio-femoral venous thrombosis and if the patient is not fit for surgery or systemic anticoagulation. 143 Globally validated anticoagulation protocols are missing and must be tailored to the single case. Peri-procedural anticoagulation for up to 12 months followed by low

dose aspirin, graduated and intermittent compression use have been proposed, but proper evidence-based validation is needed on the topic. 144 Further data collection is needed before providing high recommendation on this condition management: considering up to 50% of popliteal vein aneurysm have been associated with thrombo-embolic complications, the identification of proper treatment strategy has priority.

Analyzed literature possible biases

Not more than 300 cases reported in the literature up to our search.

Suggested next research lines

Popliteal vein aneurysm thromboprophylaxis regimen.

Related statement in layman's term for public vein-lymphatic awareness

Popliteal vein dilation must be carefully evaluated by a specialist for surgical treatment or lifelong anticoagulation or conservative follow-up.

Suggested pertinent extra readings

- a) Norimatsu T, Aramoto H. Surgical repair for popliteal venous aneurysm causing severe or recurrent pulmonary throm-boembolism: three case reports. Ann Vasc Dis 2015;8:56-8.
- b) Lutz HJ, Sacuiu RD, Savolainen H. Surgical therapy of an asymptomatic primary popliteal venous aneurysm. Ann Vasc Surg 2012;26:729.e7-9.
- c) van der Voort EA, De Maeseneer MG. A giant aneurysm of the popliteal vein. Vasa 2012;41:229-32.

7. Venous malformations diagnostic and treatment protocol

Query used for the literature search

(("Vascular Malformations/diagnostic imaging" [Mesh] OR "Vascular Malformations/surgery" [Mesh] OR "Vascular Malformations/therapy" [Mesh])) AND "Lower Extremity" [Mesh]

Main findings

Venous malformation is the most common type of congenital vascular malformation with an incidence of 1 to 2 in 10,000 and a prevalence of 1%. Venous malformations are composed of ectatic venous channels found in the head, neck, limbs, and trunk and are thought to be sporadic in most cases. 145, 146 X-rays can image calcified phleboliths and the degree of dystrophic calcification,

April 2023

GIANESINI

FAKE-NEWS-FREE PHLEBOLOGY COMMUNICATION

which can be useful in suggesting the presence of venous malformations, as it has been shown that over 1/3 of them have bony changes.¹⁴⁷ Duplex is a useful, non-invasive imaging technique and should be used as the first modality whenever investigating the presence of a vascular malformations, especially for superficial lesions or those in the extremities.¹⁴⁸ Contrast-enhanced magnetic resonance imaging and magnetic resonance angiography are the preferred modalities for pre-procedure diagnosis and interventional planning as well as post-procedure evaluation. Conventional magnetic resonance imaging has 100% sensitivity and 24% to 33% specificity in differentiating vascular from non-vascular malformations. 149 There may be instances when it is prudent to delay intervention in favor of observation, or to avoid intervention if there are no significant symptoms and risks. In such cases, associated complications, such as pain or anemia caused by bleeding, should be treated. Patients with venous malformations in the extremities should be given compression therapy to minimize symptoms like swelling and thrombophlebitis forcing venous blood from the same malformation into the deep venous system.¹⁵⁰ Surgical intervention was traditionally considered to be the initial form of treatment if the lesion could be completely resected and had minimal anatomic and functional consequences. However, sclerotherapy is now the established gold standard. 151

Analyzed literature possible biases

Lack of homogeneity in severity staging.

Suggested next research lines

Venous malformation surveillance timeline best protocol identification.

Related statement in layman's term for public vein-lymphatic awareness

Venous malformations are often underdiagnosed and require expert evaluation, together with at least ultrasound and, potentially, magnetic resonance assessment.

Suggested pertinent extra readings

- a) Markovic JN, Shortell CK. Venous malformations. J Cardiovasc Surg 2021;62:456-66.
- b) Hage AN, Treatment of Venous Malformations: The Data, Where We Are, and How It Is Done. Tech Vasc Interv Radiol 2018;21:45-54.
- c) Clemens RK, Baumann F, Husmann M, Meier TO, Thalhammer C, MacCallum G, et al. Percutaneous sclero-

therapy for spongiform venous malformations - analysis of patient-evaluated outcome and satisfaction. Vasa 2017;46:477-83.

8. Artero-venous malformations diagnostic and treatment protocol

Query used for the literature search

(("Arteriovenous Malformations/diagnostic imaging" [Mesh] OR "Arteriovenous Malformations/drug therapy" [Mesh] OR "Arteriovenous Malformations/radiotherapy" [Mesh] OR "Arteriovenous Malformations/surgery" [Mesh] OR "Arteriovenous Malformations/therapy" [Mesh])) AND "Lower Extremity" [Mesh]

Main findings

AVM represent a rare condition, and they are the least common type of congenital vascular malformations. They can be classified in low-flow, high-flow, and mixed AVMs. High-flow AVMs represent 10% of lower-limb AVMs. The most common place to find them is the cranium, followed by the extremities and finally in the trunk. 152 An early aggressive approach to all AVMs is warranted to reduce, if not prevent, the immediate risk of bleeding as well as the long-term risks of cardiac failure and gangrene. Clinically, it is difficult to select the optimal treatment to enhance long-term success. Surgical excision offers the best opportunity for "cure." However, diffuse excision of infiltrating AVMs of the extratruncular form can be associated with significant morbidity as well as with failure of attempted cure. 153 Incomplete removal of the AVM is a frequent result of attempts to avoid the high morbidity associated with total excision. 154 Minimally invasive embolization techniques are alternative therapeutic options. The goal of any AVM embolization is to eliminate the AVM nidus. A combination of approaches to deliver embolic agents using transarterial, direct puncture, or retrograde transvenous embolization may be required.¹⁵⁵ The most commonly used embolic agents have been ethanol and n-butyl cyanoacrylate. Additionally, various types of coils, and/or contour particles such as ivalon were used in various combinations, simultaneously or in stages, depending upon the location, severity, and extent of the AVM. Another commonly used agent in AVM treatment is the slowly polymerizing agent Onvx. 156

Analyzed literature possible biases

Heterogenous hemodynamic impact of the artero-venous malformations assessed in the different studies.

FAKE-NEWS-FREE PHLEBOLOGY COMMUNICATION

Suggested next research lines

GIANESINI

Artero-venous malformations best imaging options iden-

Related statement in layman's term for public vein-lymphatic awareness

An arterial component inside a venous malformation should always be excluded before designing the treatment strategy.

Suggested pertinent extra readings

- a) Ornelas-Flores MC, Rojas-Revna GA, Hinojosa-Gutiérrez CG, Leo SG. Endovascular management of a complex high-flow lower limb arteriovenous malformation: Case report and literature review. Cir Cir 2021;89(S1):14-9.
- b) Maharaj MM, Biju R, Khashram M, Hussain Z. Delayed Fragmentation and Distal Embolization of Retained Microcatheter Causing Lower Limb Ischemia: Case Report and Review of the Literature. World Neurosurg 2020;140:369-73.
- c) Gao X, Guo J, Tong Z, Guo L, Zhang J, Gu Y. Successful Treatment of Acquired Arteriovenous Fistulas after Iliac Vein Thrombosis. Ann Vasc Surg 2020;62:499.e15-.e20.
- d) Parin L, Madhu G, Anil T, Sonali B. Anesthetic Management of a Patient with Cowden Syndrome and Review of Anesthetic Concerns. J Clin Anesth 2017;38:173-4.
- e) Slama R, Long B, Kovfman A. The emergency medicine approach to abdominal vascular graft complications. Am J Emerg Med 2016;34:2014-7.

9. Marginal vein treatment strategies

Query used for the literature search

(("Klippel-Trenaunay-Weber Syndrome/drug ther-[Mesh] OR "Klippel-Trenaunay-Weber Syndrome/surgery" [Mesh] OR "Klippel-Trenaunay-Weber Syndrome/therapy"[Mesh])) OR ("Umbilical Veins/ surgery" [Mesh] OR "Umbilical Veins/therapy" [Mesh])

Main findings

cover.

A MV is an abnormal superficial draining vein of the lower limb, localized on the lateral aspect of the extremity. This vein is a remnant of primitive embryonic vessels and may exist alone or with anomalies of the deep veins. 157 MV can be detected by ultrasound. During the scan it is important to note the structure of the deep venous system and the hemodynamics within, as this will determine the therapeutic options that would be offered. If the deep veins are not patent or hypoplastic, the MV maybe the only drainage for the

lower limb and hence treating the MV can be detrimental to the limb. Cases of venous gangrene following treatment of MV have been reported in such patients. 158 Treatment of a MV depends on the condition of the deep veins and the extent and symptomatic complaints of the patient. In cases of adults without symptoms, compression stockings are sometimes recommended. MVs are located superficially and involve large perforator veins to the deep veins that make successful treatment of the marginal vein increasingly challenging. Sclerotherapy alone may result in extension of the thrombosis to the deep venous system. Laser therapy may result in skin scar and painful thrombophlebitis in superficial marginal veins. Stripping is risky because of excessive bleeding, hematomas and coexisting vascular anomalies, especially lymphedema. In the past, surgical resection including clear exposure of the veins and ligation of large perforators was recommended. 159 Due to its extremely superficial location beneath the skin, the endovascular obliteration using the laser or radiofrequency is seldom technically applicable. Foam sclerotherapy performed by expert physicians can be a valuable first treatment attempt. 160

Analyzed literature possible biases

Lack of head to head comparison among different techniques for marginal vein treatment.

Suggested next research lines

Best technique for marginal vein treatment.

Related statement in layman's term for public vein-lymphatic awareness

A pre-operative careful evaluation is mandatory before treatment of veins along the lateral side of the leg since they could represent a venous malformation.

Suggested pertinent extra readings

- a) Fereydooni A, Nassiri N. Evaluation and management of the lateral marginal vein in Klippel-Trénaunay and other PIK3CA-related overgrowth syndromes. Journal of vascular surgery Venous and lymphatic disorders 2020;8:482-93.
- b) John PR. Klippel-Trenaunay Syndrome. Tech Vasc Interv Radiol 2019;22:100634.

10. Conservative management for vascular malformations

Query used for the literature search

(("Vascular Malformations/drug therapy" [Mesh] OR "Vascular Malformations/prevention and control" [Mesh] is authorized. It is permitted for personal use to download and save only one file and print only one copy of this Article. It is not permitted to make additional copies (either sporadically permitted to distribute the electronic copy of the article through online internet and/or intranet file sharing systems, electronic mailing or any other means which may allow access permitted. The creation of derivative works from the Article is not permitted. The production of reprints for personal or commercial use is not permitted. It is not permitted to remove, Ь from the Article is not It is not permitted to f It is not permitted the Article. post on t may terms of use which the Publisher No additional reproduction is authorized. the Article for any Commercial Use is not permitted. is document is protected by international copyright laws. No additional reproduction is systematically, either printed or electronic) of the Article for any purpose. It is not copyright notices or overlay, obscure, the Article.

OR "Vascular Malformations/radiotherapy" [Mesh] OR 'Vascular Malformations/surgery' [Mesh] OR "Vascular Malformations/therapy"[Mesh])) AND "Lower Extremity"[Mesh]

Main findings

The best opportunity for improved quality-of-life for patients with arterio-venous malformations is early diagnosis and management using a combination of conservative, endovascular, and surgical treatments provided by a multidisciplinary team. A multidisciplinary team (specialists from vascular, plastic, otolaryngologic, orthopedic, or pediatric surgery, radiology, dermatology and hematology) is necessary to properly diagnose and coordinate care among disciplines when dealing with these complex cases. 161, 162 Only patients who are symptomatic or have complications of their vascular mal-



4. DEEP VENOUS & MALFORMATIONS

The deep venous system is the main road for the blood to go back to the heart. This section focuses on the pathological change of drainage direction (reflux) and eventual obstruction of the leg deep venous system. A possible cause of obstruction is the formation of a clot (thrombus); an entire separate section is dedicated to the topic.

The below reported statements include also useful information on possible venous dilation (aneurysm) and malformation of the deep venous system. Insights on all these topics are available here:

www.vwinfoundation.com/fake-news-free-project/

DEEP VENOUS

- Not only the superficial venous system must be assessed: deep veins of the leg can present a reflux because of spontaneous or post-thrombotic or post-trauma valve damage and/or vein obstruction.
- Patients with superficial venous insufficiency and deep venous reflux might be candidate for superficial venous treatment, yet an expert evaluation of the specific case is needed. A narrowing of the iliac vein is present in more than 50% of the population: a caliber
- reduction alone is not an indication to treatment per se. Only specialized centers should treat iliac vein stenosis and only after careful evaluation of the risk and benefit.

 Ilio-femoral venous stenting for obstruction must be performed after specialist careful evaluation and only in patients affected by severe compromission.
- Deep venous reflux can be managed by proper elastic compression and, eventually, by superficial reflux treatment. Deep venous reflux surgical treatment is to be performed
- only in highly specialized centers and it's still in need of strong scientific validation. Popliteal vein dilation must be carefully evaluated by a specialist for surgical treatment or lifelong anticoagulation or conservative follow up
- Venous malformations are often underdiagnosed and require expert evaluation, together with at least ultrasound and, potentially, magnetic resonance assessment
- An arterial component inside a venous malformation should always be excluded before designing the treatment strategy.

 A pre-operative careful evaluation is mandatory before treatment of veins along the
- lateral side of the leg since they could represent a venous malformation.
- Conservative treatment, mainly by compression, is to be taken into consideration for most asymptomatic lower limb venous malformations, together with a follow up by experts in the specific malformations field.

Figure 4.—Public vein-lymphatic awareness evidence-based statements in layman's terms regarding deep venous disease and vascular malfor-

formation are considered candidates for therapeutic intervention, given the potential for additional morbidity related to any intervention. Conservative management can be a short- or long-term treatment strategy based on the patient's symptoms, risks to the limb, and functional imitations and includes extremity compression, medications, physical therapy, and ongoing clinical monitoring. Compression therapy is frequently used as a first-line therapy for low-flow vascular malformations for the alleviation of symptoms. The available evidence suggests that compression therapy may reduce intravascular coagulation, improve symptoms and appearance, diminish oedema, and protect against minor trauma (Figure 4) 163, 164

Analyzed literature possible biases

Lack of homogeneity in the assessed study populations.

Suggested next research lines

- Effectiveness of compression therapy in the treatment of congenital vascular malformations.
- Compression dosing and type for venous malformations.

Related statement in layman's term for public vein-lymphatic awareness

Conservative treatment, mainly by compression, is to be taken into consideration for most asymptomatic lower limb venous malformations, together with a follow-up by experts in the specific malformations field.

Suggested pertinent extra readings

- a) Ornelas-Flores MC, Rojas-Reyna GA, Hinojosa-Gutiérrez CG, Leo SG. Endovascular management of a complex high-flow lower limb arteriovenous malformation: Case report and literature review. Cir Cir 2021;89(S1):14-9.
- b) Gao X, Guo J, Tong Z, Guo L, Zhang J, Gu Y. Successful Treatment of Acquired Arteriovenous Fistulas after Iliac Vein Thrombosis. Ann Vasc Surg 2020;62:499.e15-. e20.
- c) Qiu J, Zhou W, Zhou W, Xiong J. Bilateral Persistent Sciatic Artery: Literature Review and Case Report Followup for More than Five Years. Ann Vasc Surg 2017;41:282. e5-.e10.
- d) Parin L, Madhu G, Anil T, Sonali B. Anesthetic Management of a Patient with Cowden Syndrome and Review of Anesthetic Concerns. J Clin Anesth 2017;38:173-4.

FAKE-NEWS-FREE PHLEBOLOGY COMMUNICATION

5. Pelvic venous disorders

1. Pelvic venous reflux role in pelvic pain pathophysiology

Query used for the literature search

(pelvic pain) AND (venous)

Main findings

GIANESINI

Pelvic venous reflux has been reported as possible cause of pelvic pain in up 30% of women. At the same time, venous reflux can be present in asymptomatic patients manifesting itself with an heterogenous spectrum of signs and symptoms. The relationship between pelvic venous reflux and pain perception is complex in its pathophysiology description and still to be fully understood. Vein dilation per se is not enough to lead to both the symptoms and the diagnosis of pelvic venous disorder. 165 Incompetent and dilated ovarian veins can be found in almost 50% of asymptomatic women.⁵⁶ Venous hypertension and the related inflammation can be partially compensated by the perineal leaking points, downloading the pressure on the lower limb varicose veins. 166 The hormonal status can influence the symptomatology that usually resolve after menopause: a finding that indirectly could suggest the same hormones role in vein dilation. Indeed, estrogen leads to nitric oxide secretion, resulting in increased dilatation and vein wall deterioration. Data show that estrogen levels can affect nociceptive sensitivity. 167 Another indirect sign of pelvic venous reflux role on pain development can be found in preliminary data showing how a drug able to act on the venous tone demonstrated to decrease pelvic pain and blood pooling.¹⁶⁸ Further investigations are needed to fully understand the intricate pathophysiology connecting pelvic vein reflux and pelvic pain.

Analyzed literature possible biases

Lack of objective measurement in pelvic pain measurement.

Suggested next research lines

Correlation between pelvic pain and pelvic vein drainage impairment.

Related statement in layman's term for public vein-lymphatic awareness

Pain in the lower abdomen and/or back can be caused by a pelvic venous reflux requiring proper expert assessment, including by a vascular specialist.

Suggested pertinent extra readings

overlay, obscure, block, or

cover.

a) Szaflarski D, Sosner E, French TD, Sayegh S, Lamba R, Katz DS, et al. Evaluating the frequency and severity of ovarian venous congestion on adult computed tomography. Abdom Radiol 2019;44:259-63.

- b) Mahmoud O, Vikatmaa P, Aho P, Halmesmäki K, Albäck A, Rahkola-Soisalo P, et al. Efficacy of endovascular treatment for pelvic congestion syndrome. J Vasc Surg Venous Lymphat Disord 2016;4:355-70.
- c) Borghi C, Dell'Atti L. Pelvic congestion syndrome: the current state of the literature. Arch Gynecol Obstet 2016;293:291-301.
- d) Phillips D, Deipolyi AR, Hesketh RL, Midia M, Oklu R. Pelvic congestion syndrome: etiology of pain, diagnosis, and clinical management. J Vasc Interv Radiol 2014;25:725-33.

2. Public awareness in pelvic venous reflux

Query used for the literature search

(pelvic congestions syndrome) OR (pelvic venous disorder)) AND (awareness)

Main findings

Pelvic venous disorders represent a controversial topic in which vascular and gynecology scientific societies still have to properly co-work for best public health awareness orientation. The readability and reliability of the available information for the patient remains suboptimal, hampering appropriate care. A call to action to improve the quantity and quality of online information on the topic and the engagement of the health professionals in reaching out to the public for increasing related health awareness has been recently published.¹⁶⁹ The issue is significant considering around 20% of the gynecologic consultations are due to chronic pelvic pain, and only 40% of them are addressed to the specialist.¹⁷⁰ At the same time, special focus must be used in avoiding under as well as overtreatment of the patients, who must be addressed only to properly trained centers. 171 In UK the incidence of pelvic pain has been reported to be superior to the one of asthma and back pain: improving its management, also by raising awareness on the possible pelvic venous disorder cause, is of paramount importance. 172

Analyzed literature possible biases

Lack of multi-racial public pelvic venous awareness data.

Suggested next research lines

Real world data on pelvic venous awareness data.

Related statement in layman's term for public vein-lymphatic awareness

Pelvic venous disorder is among the main cause of pelvic pain. Increasing awareness about it among the public is crucial.

FAKE-NEWS-FREE PHLEBOLOGY COMMUNICATION

GIANESINI

Suggested pertinent extra readings

- a) Aldhafery BF. What family physicians should know about interventional radiology? J Family Community Med 2020;27:85-90.
- b) Champaneria R, Shah L, Moss J, Gupta JK, Birch J. Middleton LJ, et al. The relationship between pelvic vein incompetence and chronic pelvic pain in women: systematic reviews of diagnosis and treatment effectiveness. Health Technol Assess 2016;20:1-108.

3. Pelvic venous disorders symptomatology

Ouerv used for the literature search

(symptoms) AND ((pelvic venous disorder) OR (pelvic congestion syndrome))

Main findings

Pelvic venous disorder symptomatology has been focused on chronic, dull, unilateral or bilateral pain lasting for at least 6 months. Nevertheless, the symptoms associated with this condition can be extremely variable and frequently absent, therefore making the symptomatology correlation with the hemodynamic impact extremely challenging. 173 Pain can be exacerbated by prolonged standing and by factors increasing abdominal pressure like lifting, constipation and pregnancy. Intercourse can also trigger pelvic venous disorder pain, particularly in younger age according to recent literature. 174 Pain usually worsens during the day and in the first menstruation days and it can present itself in atypical localizations, such as the abdomen, lower back, hips or legs. Other manifestations of pelvic venous disorder may also include headache, dysmenorrhea, rectal discomfort, swollen vulva, vaginal discharge, persistent genital arousal and aspecific gastrointestinal symptoms. A depression of the mood has also been described, together with the role of neurotransmitters related to varicose veins dilation (substance P and neurokinins) that are considered involved in psychological status determination. 165, 175 Pelvic venous disorder symptomatology can clearly affect the quality of life and disease specific tools to assess its objective impact are needed.

Analyzed literature possible biases

Heterogeneous assessment methodologies for pelvic pain evaluation.

Suggested next research lines

overlay, obscure, block, or

to the Article.

Validation of a disease specific pain score and correlation with the hemodynamic impact of pelvic venous reflux.

Related statement in layman's term for public vein-lymphatic

The following symptoms could be associated with a pelvic venous disorder: chronic pelvic pain for more than 6 months, flank pain, pain during sexual intercourse, alterations during the menstrual cycle, difficult/painful urination. Pelvic venous disorder can be also asymptomatic.

Suggested pertinent extra readings

- a) Barge TF, Uberoi R. Symptomatic pelvic venous insufficiency: a review of the current controversies in pathophysiology, diagnosis, and management. Clin Radiol 2022;77:409-17.
- b) Leonardi M, Armour M, Gibbons T, Cave A, As-Sanie S, Condous G, et al. Surgical interventions for the management of chronic pelvic pain in women. Cochrane Database Syst Rev 2021 Dec 20;12(12):CD008212.
- c) Ganeshan A, Upponi S, Hon LQ, Uthappa MC, Warakaulle DR, Uberoi R. Chronic pelvic pain due to pelvic congestion syndrome: the role of diagnostic and interventional radiology. Cardiovasc Intervent Radiol 2007;30:1105-11.

4. Pelvic venous disorders signs

Query used for the literature search

(symptoms) AND ((pelvic venous disorder) OR (pelvic congestion syndrome))

Main findings

As per the symptomatology, pelvic venous disorders signs are extremely variable in their presentation. Due to the many abdominal, pelvic and lower limb anatomical connections, pelvic vein dilation/reflux/inflammation can lead to signs manifesting themselves in different regions, such as vulval swelling, vaginal discharge, abnormal vaginal bleeding, perineal and/or lower limb varices and/or edema, hemorrhoids, hematuria. 165 Vulvar varices prevalence in pelvic venous disorders patients has been reported in up to 40% of cases.¹⁷⁶ A detailed investigation of the possible pelvic leaking points must always be included in a lower limb scanning for chronic venous disease in order to avoid undertreatment of main reflux sources. Recent literature also postulated the possible pelvic venous disorder role in venous leg ulceration as well as in infertility. 177, 178 A careful clinical assessment of the patient, including not only the pelvic region, is mandatory for an appropriate diagnostic work up of the pelvic venous disorder condition.

121

GIANESINI

FAKE-NEWS-FREE PHLEBOLOGY COMMUNICATION

Analyzed literature possible biases

Heterogeneous study populations with potential comorbidities leading to aspecific signs.

Suggested next research lines

Investigation of eventual correlation between pelvic reflux/stasis severity and clinical signs development.

Related statement in layman's term for public vein-lymphatic awareness

Pelvic venous disorder can manifest itself by dilated veins in the genital and/or lower limb region, as well as by vaginal swelling and/or discharge, menstrual cycle alteration, blood in the urine, hemorrhoids.

Suggested pertinent extra readings

- a) Barge TF, Uberoi R. Symptomatic pelvic venous insufficiency: a review of th current controversies in pathophysiology, diagnosis, and management. Clin Radiol 2022;77:409-17.
- b) Khilnani NM, Winokur RS, Scherer KL, Meissner MH. Clinical Presentation and Evaluation of Pelvic Venous Disorders in Women. Tech Vasc Interv Radiol 2021;24:100730.
- c) Szymanski J, Jakiel G, Slabuszewska-Jozwiak A. Pelvic venous insufficiency an often-forgotten cause of chronic pelvic pain. Ginekol Pol 2020;91:704-8.
- d) Mathur M, Scoutt LM. Nongynecologic Causes of Pelvic Pain: Ultrasound First. Obstet Gynecol Clin North Am 2019;46:733-53.
- e) Almeida GR, Silvinato A, Simões R, Buzzini RF, Bernardo WM. Pelvic congestion syndrome treatment with pelvic varicose veins embolization. Rev Assoc Med Bras (1992) 2019;65:518-23.

5. Pelvic venous disorders risk factors

Query used for the literature search

(risk factors) AND ((pelvic venous disorder) OR (pelvic congestion syndrome))

Main findings

Pelvic venous disorder risk factors reported in the literature include more than three pregnancies, pelvic venous anatomy alteration, history of pelvic pain, increased oestrogens levels, polycystic ovary syndrome, prolapsed uterus, previous pelvic surgery, prolonged standing and conditions increasing abdominal pressure such as lifting. ¹⁷⁹ Lower limb chronic venous insufficiency is not rarely associated with pelvic venous disorder, yet, up to the authors knowledge,

no significant literature has identified an eventually related statistically significant risk factor role.¹⁸⁰ Differently from the leg district, preliminary data suggest a lower BMI can represent a risk factor for pelvic venous disorder.¹⁸¹ The identification of family history of pelvic pain as risk factor suggests a genetic and/or ethnic predisposition could be present, yet more solid evidence-based data are needed on the topic. Mutations of FOXC2, TIE2, NOTCH3, type 2 transforming growth factor-β and thrombomodulin genes have been considered potentially involved in pelvic reflux development.¹⁷⁹

Analyzed literature possible biases

Lack of large homogeneous data collections allowing a confirmation of the possible risk factors.

Suggested next research lines

Multi-center studies investigating possible risk factors excluding possible confounding comorbidities.

Related statement in layman's term for public vein-lymphatic awareness

More than three pregnancies, prolonged standing and abdominal efforts can increase the risk of pelvic venous disorders. A genetic predisposition might be involved but more research is needed on the topic.

Suggested pertinent extra readings

- a) Kim AS, Greyling LA, Davis LS. Vulvar Varicosities: A Review. Dermatol Surg 2017;43:351-6.
- b) Champaneria R, Shah L, Moss J, Gupta JK, Birch J, Middleton LJ, *et al.* The relationship between pelvic vein incompetence and chronic pelvic pain in women: systematic reviews of diagnosis and treatment effectiveness. Health Technol Assess 2016;20:1-108.
- c) Mahmoud O, Vikatmaa P, Aho P, Halmesmäki K, Albäck A, Rahkola-Soisalo P, *et al.* Efficacy of endovascular treatment for pelvic congestion syndrome. J Vasc Surg Venous Lymphat Disord 2016;4:355-70.

6. Pelvic venous disorders diagnostic protocol

Query used for the literature search

(diagnosis) AND ((pelvic venous disorder) OR (pelvic congestion syndrome))

Main findings

A univocal diagnosis of pelvic venous disorder is challenging due to the blurred clinical scenario and the still to be properly investigated correlation with the instru-

April 2023

GIANESINI

FAKE-NEWS-FREE PHLEBOLOGY COMMUNICATION

mental diagnostics findings. While the detection of the pelvic reflux and/or vein dilation is easily obtainable, its direct correlation with the signs and symptoms can be uncertain. The differential diagnosis must include gastroenterology, obgyn, musculoskleletal, neurological, psychological and urological conditions. An attempt to systematize the clinical scenario and the related diagnostic work up has been recently made by the Symptoms-Varices-Pathophysiology classification.¹⁷³ After a careful history and clinical evaluation, ultrasound remains the first fundamental diagnostic approach to the patient. This must include a transabdominal assessment in various body positions, including reverse-Trendelemburg to facilitate reflux evocation. Transvaginal and transperineal scanning should be included in the case evaluation, favoring also the eventual detection of other possible gynaecological causes and of lower limb venous drainage involvement, respectively.¹⁸² Vein dilation detection has been considered a positive predicting factor in the past, yet, almost 50% of asymptomatic patients can present significantly enlarged vessels.⁵⁶ Computed tomography and magnetic resonance assessment are of paramount importance to better define the pelvic drainage compromission, yet they remain based on mainly caliber parameters whose cut off values still lack proper validation.¹⁸³ While diagnostic laparoscopic is still largely used, it should be remembered that up to 90% of pelvic venous disorders can be missed by this approach. 180 Venography remains the gold standard for final pelvic venous disorder diagnosis. Since it is an invasive procedure, it should be reserved after properly planned diagnostic work up as per the above description and in case of interventional therapy intent.¹⁸⁴

Analyzed literature possible biases

Lack of head-to-head comparison among different diagnostic protocols.

Suggested next research lines

- Head-to-head comparison among different diagnostic protocols.
 - Protocols for pelvic venous thrombosis identification.

Related statement in layman's term for public vein-lymphatic awareness

Pelvic venous disorder diagnosis requires a detailed history and clinical evaluation, followed by expert ultrasound scanning of the abdominal and pelvic region, together with the lower limbs. Magnetic resonance and/or computed tomography might be helpful. Venography is an invasive

test and must be performed only after proper risk/benefit evaluation.

Suggested pertinent extra readings

- a) Roditi G, Wieben O, Prince MR, Hecht EM. MR Angiography Series: Abdominal and Pelvic MR Angiography. Radiographics 2022;42:E94-E95.
- b) Barge TF, Uberoi R. Symptomatic pelvic venous insufficiency: a review of the current controversies in pathophysiology, diagnosis, and management. Clin Radiol 2022;77:409-17.
- c) Kolber MK, Cui Z, Chen CK, *et al.* Nutcracker syndrome: diagnosis and therapy. Cardiovasc Diagn Ther 2021;11:1140-9.
- d) Arnaoutoglou C, Variawa RS, Zarogoulidis P, *et al.* Advances of Laparoscopy for the Diagnosis of Pelvic Congestion Syndrome. Medicina (Kaunas) 2021;57:1041.

7. Pelvic venous disorders indication to treatment

Query used for the literature search

(treatment) AND ((pelvic venous disorder) OR (pelvic congestion syndrome))

Main findings

Pelvic venous disorder indication to treatment requires an accurate evaluation of each single specific case, in order to avoid under or overtreatment. Conservative measures have been reported in the form of proper life habits, venous active drugs (micronized purified flavonoid fraction) and graduated compression. Yet, long term data are missing, therefore making this topic worthy to be further investigated. No stable significant results have been reported by hormonal therapy. Surgical approaches for pelvic vein ablation demonstrated to be not competitive against endovascular strategies, yet specific treatment protocols have not been validated at a global level up to the knowledge of the authors. Indeed, technical and strategical notes on the procedure varies quite significantly in the literature, not demonstrating a clear advantage of one over the other. including for the comparison among embolic agents such as sclerosants, coils and plugs. 185 Also the post-procedural clinical improvement has been reported heterogeneously, ranging from 47% to 100% of cases. 186 Preliminary data suggest successful treatment can decrease infertility, nevertheless very few cases have been investigated and more research is needed.¹⁷⁸ In case of hemodynamically and clinically significant iliac vein stenosis coexistence, removal of the obstruction is suggested together with embolization of the refluxing pelvic veins, otherwise the risk

123

FAKE-NEWS-FREE PHLEBOLOGY COMMUNICATION

of clinical unsuccess is higher than 80%.¹⁸⁷ Left renal vein stenting in the context of nutcracker syndrome and pelvic venous disorders has demonstrated some preliminary benefit, but the published data are sparce and weak: considering the procedural risk, an extremely careful evaluation should be performed before giving this indication.¹⁸⁸

Analyzed literature possible biases

Lack of objective outcome measures.

Suggested next research lines

GIANESINI

Head-to-head comparison among the different treatment protocols.

Related statement in layman's term for public vein-lymphatic awareness

Indication to treatment must be preceded by a venography performed in a high expertise medical center and can not be based just on venous dilation finding.

Suggested pertinent extra readings

- a) Barge TF, Uberoi R. Symptomatic pelvic venous insufficiency: a review of the current controversies in pathophysiology, diagnosis, and management. Clin Radiol 2022;77:409-17.
- b) Cosín Sales O. Ultrasound-guided interventional radiology procedures on veins. Radiologia (Engl Ed) 2022;64:89-99.
- c) Bałabuszek K, Toborek M, Pietura R. Comprehensive overview of the venous disorder known as pelvic congestion syndrome. Ann Med 2022;54:22-36.
- d) Leonardi M, Armour M, Gibbons T, *et al.* Surgical interventions for the management of chronic pelvic pain in women. Cochrane Database Syst Rev 2021 Dec 20;12:CD008212.

8. Pelvic venous disorders treatment procedural complications management

Query used for the literature search

(treatment complications) AND ((pelvic venous disorder) OR (pelvic congestion syndrome))

Main findings

Pelvic venous disorders conservative management performed by compression and venous active drugs is generally safe and includes the mild complications already reported in this document chapter dedicated to graduated stockings and pharmacology use. Hormonal therapy addressed to induce a hypoestrogenic state is generally safe and it includes the possible complications associated with the use of gonadotropin-releasing hormone agonists combined oral contraceptives, progestins: among these, weight gain and fluid retention could work against the venous drainage improvement. 189 Ligation of incompetent ovarian veins and bilateral salpingo-oophorectomy and hysterectomy are clearly invasive procedures whose complications can become significant, among which in particular bleeding, infection, ureter/ bladder damage, ovary failure. 190 Mini-invasive endovascular procedures are to be preferred whenever an intervention is indicated. Among the major complications reported following these procedures there are coils migration and protrusion. In such case, both retrieval by snare technique and conservative approaches were documented. Minor complications are related to the traditional venography approach (access site hematoma, contrast extravasation). 191 Up to 20% of cases present a post-embolization syndrome characterized by pelvic pain, hyperthermia and tenderness around the embolized vein. Up to our knowledge, no mortality or major incident was reported, nevertheless maximum care must be paid in these procedures performance and only specialized centers should manage these procedures. 165

Analyzed literature possible biases

Lack of real-world data.

Suggested next research lines

International registry on pelvic venous disorder treatment complications.

Related statement in layman's term for public vein-lymphatic awareness

Embolization of pelvic veins by coils and sclerotherapy is a safe, but severe complications can happen. Only expert Centers must perform these procedures.

- a) Joh M, Grewal S, Gupta R. Ovarian Vein Embolization: How and When Should It Be Done? Tech Vasc Interv Radiol 2021;24:100732.
- b) Tiralongo F, Distefano G, Palermo M, *et al.* Liquid and Solid Embolic Agents in Gonadal Veins. J Clin Med 2021;10:1596.
- c) Bendek B, Afuape N, Banks E, Desai NA. Comprehensive review of pelvic congestion syndrome: causes, symptoms, treatment options. Curr Opin Obstet Gynecol 2020;32:237-42.
- d) Taskin O, Sahin L, Gavrilov SG, Lazarashvili Z. Medical treatment of pelvic congestion syndrome. Phlebolymphology 2016;23:146-51.

GIANESINI FAKE-NEWS-FREE PHLEBOLOGY COMMUNICATION

9. Renal vein compression management

Query used for the literature search

(nutcracker syndrome)

Main findings

Nutracker Syndrome is a condition arising from an aortomesenteric angle compressing the left renal vein or, more rarely, from a retroaortic left renal vein compressed against the vertebral column. Circumaortic or duplicated left renal vein have also been reported in simultaneously anterior and posterior compression syndromes. Other causes of left renal vein compression have been identified in association with lymphadenopathy or malignancy, pregnancy, lordosis, weight loss and intestinal malrotation. Its diagnosis includes a variety of heterogenous signs and symptoms, therefore the exact prevalence remains undetermined. Typical manifestation includes hematuria, proteinuria and flank or pelvic pain. 192 Ultrasound scanning followed by computed tomography and/or magnetic resonance imaging can provide useful findings, while catheter venography and pressure measurement are usually necessary for the diagnosis. Univocal ultrasound criteria are still missing. In the same way, left renal vein caliber and aorto-mesenteric angle values variations have been reported in the literature, yet with a sensitivity and specificity never superior to 91% up to our knowledge. IVUS can be of value in the completion of the diagnosis, as well as a cystoscopy assessing the eventual hematuria. 193 Conservative approach, eventually by angiotensin converting enzyme inhibitors in case of orthostatic proteinuria, should be first taken into consideration in pediatric nutcracker syndrome patients in whom the growth is usually associated with a spontaneous resolution.¹⁹⁴ Renal vein transposition remains the gold standard treatment for symptomatic patients. Laparoscopic or robot-assisted procedures have been reported, yet the percentage of re-stenosis has been reported to be over 65%. In case of need, auto-transplantation remains a valid option, despite the technically associated more possible complications. Stent placement has also been proposed in small series. Migration has been already reported in 6.7% cases, confirming the need of relying always only on specialized centers and of producing more data on the topic.195

Analyzed literature possible biases

overlay, obscure, block, or

to the Article.

Lack of correlation between clinical and hemodynamic findings with possible heterogenous study populations.

Suggested next research lines

Long term head-to-head comparison among the different treatment options.

Related statement in layman's term for public vein-lymphatic awareness

Left flank or pelvic pain and blood in the urine can be caused by an anatomical compression of the left renal vein (Nutcracker Syndrome): the management of the condition require a highly specialized center.

Suggested pertinent extra readings

- a) Miró I, Serrano A, Pérez-Ardavín J, March JA, Polo A, Conca MÁ, et al. Eighteen years of experience with pediatric nutcracker syndrome: the importance of the conservative approach. J Pediatr Urol 2020;16:218.e1-6.
- b) Wu Z, Zheng X, He Y, Fang X, Li D, Tian L, et al. Stent migration after endovascular stenting in patients with nutcracker syndrome. J Vasc Surg Venous Lymphat Disord 2016;4:193-9.
- c) Hannick JH, Blais AS, Kim JK, Traubici J, Shiff M, Book R, et al. Prevalence, Doppler ultrasound findings, and clinical implications of the nutcracker phenomenon in pediatric varicoceles. Urology2019;128:78-83.

10. Pelvic venous disorders follow-up

Query used for the literature search

(follow up) AND ((pelvic venous disorder) OR (pelvic congestion syndrome))

Main findings

Pelvic venous disorder recurrence incidence is biased by the lack of objective outcome measures and standardized treatment protocols. 165 A recent clinic case report pointed out the possible pelvic venous disorder recurrence in anatomical districts not previously treated, such as the median sacral vein, pointing out how, as per the lower limb. reflux reappearance can involve previously treated vessels as well as connected networks. 196 Up to our search, validated follow-up protocols following pelvic venous disorders treatment are missing. Post-procedural symptoms resolution might require months. 197 Proper clinical and ultrasound re-assessment timing should be identified, taking into consideration the single cases specifics (Figure 5).

Analyzed literature possible biases

Lack of objective outcomes allowing validation of specific follow-up protocols.

cover.

COPYRIGHT[©] 2023 EDIZIONI MINERVA MEDICA

GIANESINI

FAKE-NEWS-FREE PHLEBOLOGY COMMUNICATION

5. PELVIC VENOUS DISORDERS

Like for the varicocele in the male gender, the female can be affected by venous reflux in the pelvic region. The phenomenon he can asymptomatic or associated with a significant symptomatology.

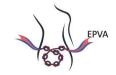

The condition is extremely frequent, yet too often underdiagnosed and/or managed inadequately. Awareness of this condition is mandatory for both health professionals and public. Detailed information based on scientific data are available here: www.vwinfoundation.com/fake-news-free-project/

PELVIC VENOUS DISORDERS

- Pain in the lower abdomen and/or back can be caused by a pelvic venous reflux requiring proper expert assessment, including by a vascular specialist.
- 2 Pelvic venous disorder is among the main cause of pelvic pain. Increasing awareness about it among the public is crucial.
- The following symptoms could be associated with a pelvic venous disorder: chronic pelvic pain for more than 6 months, flank pain, pain during sexual intercourse, alterations during the menstrual cycle, difficult/painful urination Pelvic venous disorder can be also asymptomatic.
- Pelvic venous disorder can manifest itself by dilated veins in the genital and/or lower limb region, as well as by vaginal swelling and/or discharge, menstrual cycle alteration, blood in the urine, hemorrhoids,
- More than 3 pregnancies, prolonged standing and abdominal efforts can increase the risk of pelvic venous disorders. A genetic predisposition might be involved but more research is needed on the topic.
- Pelvic venous disorder diagnosis requires a detailed history and clinical evaluation, followed by expert ultrasound scanning of the abdominal and pelvic region, together with the lower limbs. Magnetic Resonance and/or Computed Tomography might be helpful. Venography is an invasive test and must be performed only after proper risk/benefit evaluation.
- Indication to treatment must be preceded by a venography performed in a high expertise medical center and can not be based just on venous dilation finding.
- Embolization of pelvic veins by coils and sclerotherapy is a safe but severe complications can happen. Only expert Centers must perform these procedures.
- Left flank or pelvic pain and blood in the urine can be caused by an anatomical compression of the left renal vein (Nutcracker syndrome): the management of the condition require a highly specialized center.
- Pelvic symptoms improvement can require some months after the treatment. A specialist must reassess along time the condition

Figure 5.—Public vein-lymphatic awareness evidence-based statements in layman's terms regarding pelvic venous disorders.

Suggested next research lines

Mid- and long-term post procedural follow-up aimed to identify the best timing for patient re-assessment.

Related statement in layman's term for public vein-lymphatic

Pelvic symptoms improvement can require some months after the treatment. A specialist must reassess along time the condition.

Suggested pertinent extra readings

- a) Maratto S, Khilnani NM, Winokur RS. Clinical Presentation, Patient Assessment, Anatomy, Pathophysiology, and Imaging of Pelvic Venous Disease. Semin Intervent Radiol 2021;38:233-8.
- b) Senechal Q, Echegut P, Bravetti M, Florin M, Jarboui L, Bouaboua M, et al. Endovascular Treatment of Pelvic

Congestion Syndrome: Visual Analog Scale Follow-Up. Front Cardiovasc Med 2021 Nov 17:8:751178.

6. Venous thrombosis

1. Proper venous thrombotic risk assessment

Query used for the literature search

((("venous thrombosis" OR "venous thromboembolism" OR "VTE") AND ("risk assessment model") AND ("meta-analysis" OR "review"))

Main findings

Venous thromboembolism events cause substantial morbidity, mortality, and long-term sequelae, but can be prevented with the judicious use of mechanical and pharmacological prophylaxis. For patient groups with elevated baseline thrombo-embolic risk, including surgery patients. hospitalized patients, and patients with cancer, clinicians should perform individualized risk assessments using models that have been validated within the patient population of interest. 198 Individualized risk assessment is key to targeting patient groups most likely to benefit from pharmacological prophylaxis while minimizing the risk of bleeding side effects. Patient risk scores should be used as clinical decision tools to determine appropriate evidencebased levels of VTE prophylaxis.¹⁹⁹ There are many known risk factors for venous thrombo-embolism, including age, obesity, immobility, personal and family history (including second and third-degree relatives), inherited disorders of coagulation, cancer, trauma, sepsis, and surgical operations, and this list continues to grow as further risk factors are discovered. The more risk factors that a patient has, the higher their overall risk and the greater the need for pharmacological prophylaxis. High quality evidence supports the use of 7-10 days of prophylaxis for patients at high risk, and 30 days of prophylaxis for patients determined to be at very high risk.²⁰⁰ The Caprini, Geneva, IMPROVE, Kucher, and Padua risk assessment models have been externally validated for the prediction of venous thrombo-embolism in various medical populations, while the Khorana score is commonly used in patients with cancer. 199, 201 The Caprini Risk Score has been validated in well over 100 publications among multiple surgical and medical populations. The score has several advantages over other risk scores. The score is more comprehensive and specifically queries family history, which has been proven to be a major risk factor. The high sensitivity and negative predictive value of the Caprini makes it the ideal tool to determine which patients are at low risk

April 2023

FAKE-NEWS-FREE PHLEBOLOGY COMMUNICATION

and can safely avoid thromboprophylaxis during a hospitalization or after surgery. It has also been implemented as part of hospital prophylaxis protocols that successfully reduced rates of venous thromboembolism.²⁰⁰

Analyzed literature possible biases

Heterogeneous clinical vs. lab thrombosis detection outcome measure in the different studies.

Suggested next research lines

GIANESINI

- Risk assessment in non-hospitalized patients without cancer.
- Risk assessment in outpatients undergoing minor procedures.

Related statement in layman's term for public vein-lymphatic awareness

Venous thromboembolism is a blood clot of the veins of the legs (deep venous thrombosis), or lungs (pulmonary embolism). Patients should be informed about their risk factors.

Suggested pertinent extra readings

- a) Autar R. Evidence for the prevention of venous thromboembolism. British journal of nursing 2006;15:980-6.
- b) Barbar S, Prandoni P. Scoring systems for estimating risk of venous thromboembolism in hospitalized medical patients. InSeminars in thrombosis and hemostasis 2017;43:460-8.
- c) Cohen AT, Alikhan R, Arcelus JI, Bergmann JF, Haas S. Merli GJ. Spyropoulos AC. Tapson VF. Turpie AG. Assessment of venous thromboembolism risk and the benefits of thromboprophylaxis in medical patients. Thrombosis and Haemostasis 2005;94:750-9.
- d) Cronin M, Dengler N, Krauss ES, Segal A, Wei N, Daly M, et al. Completion of the updated Caprini risk assessment model (2013 version). Clinical and Applied Thrombosis/Hemostasis 2019:25:1076029619838052.

2. Venous thrombosis diagnostic work-up

Query used for the literature search

(("venous thrombosis" OR "venous thromboembolism" OR "VTE") AND ("diagnosis" OR "workup") AND ("meta-analysis" OR "systematic review"))

Main findings

cover.

For patients with clinically suspected VTE but with no past or family history of VTE, the rate of thrombo-embolism diagnosis is just 20%. Therefore, diagnostic work-up must balance

the importance of ruling out this highly morbid condition and minimize excessive diagnostic investigations for low-risk patients. The symptoms with the highest predictive value for lower extremity deep venous thrombosis are swelling, cramping, or discomfort in the thigh or calf. Other common symptoms include warmth (calor), erythema (rubor), a palpable cord, and visibly bulging leg veins.²⁰² Symptoms for pulmonary embolism are less specific, but include tachypnea, tachycardia, shortness of breath, chest pain, and hemoptysis. 203 Clinicians should rely on validated clinical decision tools, such as the Wells (thrombosis and embolism) and Geneva (embolism) Scores, that evaluate patient symptoms and physical examination findings to determine pre-test probability. In patients with low pre-test probability of venous thrombo-embolism, age-adjusted D-dimer is a highly sensitive test to rule out a diagnosis, but it lacks specificity to confirm diagnosis.²⁰⁴ The exceptions to this rule are hospitalized patients and patients with a history of thrombosis or embolism, in whom the Wells and Geneva scores have not been validated for predicting venous thrombo-embolism. Therefore, these patients should undergo duplex imaging to rule out deep venous thrombosis when suspected.²⁰⁵ In patients with intermediate-to-high pre-test probability of deep venous thrombosis or elevated D-dimer, compression ultrasonography of the extremity is the preferred diagnostic test, as it is both sensitive and highly specific. However, venography remains the gold standard for deep venous thrombosis diagnosis and is much more accurate in patients without deep venous thrombosis symptoms. For patients with intermediate-to-high pre-test probability of pulmonary embolism or elevated D-dimer, computed tomography pulmonary angiography and ventilation-perfusion scans are the diagnostic approaches of choice. In cancer patients with suspected deep venous thrombosis, compression ultrasonography is the first-line diagnostic modality.²⁰²

Analyzed literature possible biases

Many risk scores specifically exclude patients with a personal history of venous thromboembolism from consideration.

Suggested next research lines

Future research should consider the most sensitive tools to rule out recurrent venous thrombo-embolism among hospitalized patients and patients with prior events.

Related statement in layman's term for public vein-lymphatic awareness

Symptoms of a deep venous thrombosis in the arms or legs include pain, swelling, redness, tenderness, fever, bulging veins, and skin discoloration. Symptoms of a pulmonary

GIANESINI FAKE-NEWS-FREE PHLEBOLOGY COMMUNICATION

embolism include chest pain, fast heart rate, coughing up blood, and shortness of breath.

Suggested pertinent extra readings

- a) Di Minno MN, Calcaterra I, Papa A, Lupoli R, Di Minno A, Maniscalco M, *et al.* Diagnostic accuracy of D-Dimer testing for recurrent venous thromboembolism: A systematic review with meta-analysis.: VTE recurrence and D-dimer. Eur J Intern Med 2021;89:39-47.
- b) Wang Q, Yuan L, Ding X, Zhou Z. Prediction and Diagnosis of Venous Thromboembolism Using Artificial Intelligence Approaches: A Systematic Review and Meta-Analysis. Clin Appl Thromb Hemost 2021;27:10760296211021162.
- c) Stals MA, Takada T, Kraaijpoel N, van Es N, Büller HR, Courtney DM, *et al.* Safety and Efficiency of Diagnostic Strategies for Ruling Out Pulmonary Embolism in Clinically Relevant Patient Subgroups. Ann Intern Med 2022;175:244-55.
- d) Silveira PC, Ip IK, Goldhaber SZ, Piazza G, Benson CB, Khorasani R. Performance of Wells score for deep vein thrombosis in the inpatient setting. JAMA Intern Med 2015;175:1112-7.

3. Thrombotic risk management in obese and chronic venous disease patients

Query used for the literature search

(("venous thrombosis" OR "venous thromboembolism" OR "VTE") AND ("obesity" OR "varicose" OR "chronic venous disease" OR "CVD") AND ("risk") AND ("meta analysis" OR "Systematic Review")

Main findings

Patients with obesity (defined as a BMI of ≥30 kg/m²) are at significantly higher risk of venous thrombo-embolism compared to patients at a normal weight, and this risk increases linearly with increased BMI.²⁰⁶ Women may also be at risk at a BMI of \geq 25 kg/m², and are at much higher risk if they are taking oral contraceptive pills.²⁰⁰ Physiologic changes in obese patients, including impaired venous return, the inflammatory effects of adipose tissue, and vessel wall alterations, have all been shown to influence the formation of deep venous thrombosis.²⁰⁷ Obesity can also be associated with obstructive sleep apnea, another independent risk factor for venous thrombo-embolism. Obesity is also a risk factor for venous thrombo-embolism recurrence. Somewhat surprisingly, obesity does appear to be protective against mortality in patients who do suffer a pulmonary embolism, although this relationship has not been fully explained.²⁰⁰ Patients with chronic venous disease, including varicose veins, spider telangiectasias, and reticular veins, have up to 7 times the risk of venous thromboembolism. The associated valvular incompetence, venous hypertension, inflammatory changes, and vein wall alterations influence venous thrombo-embolism formation *via* all three factors of Virchow's triad.²⁰⁰ For hospitalized patients with obesity or venous insufficiency, individualized risk assessment should guide risk stratification and prophylaxis approaches. Research has focused on identifying optimal prophylaxis strategies in obese patients; however, no clearly superior approaches have yet been identified in this patient group. Weight-based dosing of prophylactic unfractionated heparin does not appear to increase bleeding risk in obese patients and is associated with increases in factor Xa levels, but has not been shown to decrease VTE events.²⁰⁸

Analyzed literature possible biases

Because there is no consensus approach for "weight-based" dosing among obese patients, there is significant heterogeneity between studies comparing weight-based to standard prophylactic dosing.

Suggested next research lines

Optimal prophylaxis strategies in patients with obesity.

Related statement in layman's term for public vein-lymphatic awareness

Patients who are obese or who have varicose veins are at increased risk of blood clots.

Suggested pertinent extra readings

- a) Giorgi-Pierfranceschi M, López-Núñez JJ, Monreal M, *et al.* Morbid obesity and mortality in patients with VTE: findings from real-life clinical practice. Chest 2020 Jun 1;157(6):1617-25.
- b) Chang SL, Huang YL, Lee MC, Hu S, Hsiao YC, Chang SW, *et al.* Association of varicose veins with incident venous thromboembolism and peripheral artery disease. JAMA 2018;319:807-17.
- c) Cushman M, O'Meara ES, Heckbert SR, *et al.* Body size measures, hemostatic and inflammatory markers and risk of venous thrombosis: The Longitudinal Investigation of Thromboembolism Etiology. Thrombosis Res 2016 Aug 1;144:127-32.

4. Proper use of genetic testing for venous thromboembolism

Query used for the literature search

("venous thrombosis" OR "venous thromboembolism" OR "VTE") AND ("genetic" OR "inherited thrombo-

to the Article.

COPYRIGHT[©] 2023 EDIZIONI MINERVA MEDICA

GIANESINI

FAKE-NEWS-FREE PHLEBOLOGY COMMUNICATION

philia") AND ("testing" OR "diagnosis" OR "risk") AND ("meta analysis" OR "Systematic Review")

Main findings

There are many inherited genetic risk factors for VTE, including non-O blood type (the most common inherited risk factor for VTE), protein C and S deficiency, factor V Leiden, antithrombin deficiency, prothrombin G20210A, and methylentetrahydrofolate reductase (MTHFR). These inherited risk factors increase VTE risk at any age, but commonly present with VTE in patients younger than 40 vears old.²⁰⁹ Screening for inherited thrombophilia is controversial, and may only be performed for specific at-risk groups when it is likely to change management. There is no replacement for a thorough personal and family history and physical exam to evaluate patient risk and determine the need for screening. Current expert recommendations include genetic testing after unprovoked VTE in patients younger than 50, VTE in pregnant patients/hormone therapy, and VTE in patients with a positive FH. In these patient groups, patients who test positive can be counseled about preventing VTE recurrence by avoiding further risk factors such as oral contraceptives or smoking and using prophylaxis in high-risk events such as surgery. 43, 210 Screening may also be performed in patients with a history of multiple pregnancy loss due to the strong association with inherited thrombophilias, and in patients with thrombosis in unusual locations (e.g. cerebral venous sinus thrombosis, porto-mesenteric venous thrombosis).²¹¹ Genetic testing should be considered for young women with a positive family history of VTE prior to oral contraceptive use. 209, 210

Physicians should be aware that direct oral anticoagulants (DOAC) use can affect functional assays like deficiency of natural anticoagulants. DOACs typically need to be held for 4-5 half lives to prevent interference with thrombophilia assays. Although data are limited, DOACs appear to be safe and effective in treating VTE for patients with inherited thrombophilias.⁴³

Analyzed literature possible biases

There is an inherent publication bias favoring studies that find a significant association between specific genes or variants and VTE. The use of meta-analyses to determine the most significant inherited risk factors mitigates, but does not eliminate, this bias.

Suggested next research lines

Inherited factors weakly associated with recurrent VTE. Because most guidelines recommend testing for inherited thrombophilia after unprovoked VTE, it would be important to know which thrombophilias are most associated with recurrence. There is a need for further evidence to support the use of DOACs in the management of thrombophilias.

Related statement in layman's term for public vein-lymphatic awareness

Genetic testing may be suggested in a first episode of unprovoked thrombosis for patients under 50 years old, thrombosis with the only risk factor of hormonal therapy or pregnancy, and recurrent VTE if it will affect the further clinical decision on treatment and prophylaxis.

Suggested pertinent extra readings

- a) Zhang Y, Zhang Z, Shu S, Niu W, Xie W, Wan J, et al. The genetics of venous thromboembolism: a systematic review of thrombophilia families. J Thromb Thrombolysis 2021:51:359-69.
- b) Lindström S, Brody JA, Turman C, Germain M, Bartz TM, Smith EN, et al. A large-scale exome array analysis of venous thromboembolism. Genet Epidemiol 2019;43:449-57.
- c) Lindström S, Wang L, Smith EN, et al. Genomic and transcriptomic association studies identify 16 novel susceptibility loci for venous thromboembolism. Blood 2019;134:1645-57.
- d) De Stefano V, Rossi E. Testing for inherited thrombophilia and consequences for antithrombotic prophylaxis in patients with venous thromboembolism and their relatives. Thrombosis Haemost 2013;110:697-705.

5. Cancer related venous thrombosis management

Query used for the literature search

("venous thrombosis" OR "venous thromboembolism" OR "VTE") AND ("cancer" OR "malignancy") AND ("management" OR "treatment") AND ("meta-analysis" OR "systematic Review")

Main findings

Patients with cancer are at high risk of developing VTE as well as a higher risk of VTE recurrence and should be evaluated with validated risk assessment tools to determine the need for prophylaxis. In particular, VTE risk is much higher in patients with pancreatic, stomach, brain, lung, and ovarian cancer. Chemotherapy and hormonal therapy also independently increase VTE risk. Hospitalized patients with cancer should still undergo individualized risk screening with validated tools such as the Caprini

GIANESINI FAKE-NEWS-FREE PHLEBOLOGY COMMUNICATION

and Padua assessments to determine the utility of thromboprophylaxis.²¹²

For patients that develop VTE, current guidelines recommend initial management with low molecular weight heparin (LMWH), although recently published guidelines also endorse the use of DOACs.²¹³ Both DOACs and LMWH are recommended for short-term (3-6 months) and long-term (over 6 months) VTE management. The most recent update to the CHEST guidelines favors DO-ACs over LMWH for acute VTE in cancer patients for both initiation and treatment phases.²¹⁴ Randomized clinical trial data in cancer patients show that DOACs have lower rates of recurrent VTE than LMWH, but may have a slightly higher rate of clinically significant bleeding events. In particular, edoxaban and rivaroxaban may increase the risk of gastrointestinal bleed in luminal malignancies. Evidence clearly favors the use of oral anticoagulants or LMWH over warfarin for VTE treatment in cancer patients.²¹³ See section 6.9 for further detail on the use of DOACs. One area of controversy is screening for occult cancer in patients with unprovoked VTE, an association first noted by Trousseau in the 1860s. A number of studies have found that aggressive screening strategies were not associated with improved outcomes in patients with unprovoked VTE. Based on subgroup analyses, however, it has been suggested that aggressive screening with abdomino-pelvic ultrasound or PET/CT may benefit patients with unprovoked VTE and three of the following risk factors: male, age >70, chronic lung disease, anemia, thrombocytosis, previous VTE, and recent surgery.²¹⁵ There is some evidence for early diagnosis that does not affect outcomes.

Analyzed literature possible biases

- Many large studies comparing DOACs and LMWH or vitamin K antagonists include less of high-risk cancer patients, which could affect outcomes.
- Rather big amount of pancreatic cancer patients was included in the trials comparing DOACs and LMWH.

Suggested next research lines

Differences between various DOACs for the optimal treatment of VTE in cancer patients.

Related statement in layman's term for public vein-lymphatic awareness

Venous thrombosis is common in cancer patients, and must be treated with anticoagulation. A specialist should discuss options for anticoagulation.

Suggested pertinent extra readings

- a) Moik F, Colling M, Mahé I, Jara-Palomares L, Pabinger I, Ay C. Extended anticoagulation treatment for cancer-associated thrombosis-Rates of recurrence and bleeding beyond 6 months: A systematic review. J Thromb Haemost 2022;20:619-34.
- b) Brandão GMS, Malgor RD, Vieceli T, , Cândido RCF, Inácio JFS, Rodrigues CG, *et al.* A network metaanalysis of direct factor Xa inhibitors for the treatment of cancer-associated venous thromboembolism. Vascular 2022;30(1):130-45.
- c) Stevens SM, Woller SC, Kreuziger LB, ounameaux H, Doerschug K, Geersing GJ, *et al.* Antithrombotic therapy for VTE disease: second update of the CHEST guideline and expert panel report. Chest 2021;160:e545-608.
- d) Lyman GH, Carrier M, Ay C, Di Nisio M, Hicks LK, Khorana AA, *et al.* American Society of Hematology 2021 guidelines for management of venous thromboembolism: prevention and treatment in patients with cancer. Blood Adv 2021;5:927-74.

6. Proper treatment of superficial venous thrombosis

Query used for the literature search

("superficial venous thrombosis" OR "superficial thrombophlebitis") AND ("treatment") AND ("meta analysis" OR "Systematic Review" OR "guidelines")

Main findings

Superficial venous thrombosis can propagate into the deep venous system and lead to DVT or PE. Patients with a diagnosis of superficial thrombosis should undergo duplex ultrasonography to rule out deep venous thrombosis. This initial ultrasound can also delineate the length of the thrombosis, determine its proximity to the deep venous system, and evaluate venous incompetence for future treatment.^{213, 216} Treatments for superficial venous thrombosis are varied, and are aimed at preventing propagation of thrombus and reducing symptoms. In the first three months after diagnosis, rates of VTE range from 1.5% to 6.2%.²¹³ Randomized clinical trial data support the use of fondaparinux for 45 days for treatment of superficial venous thrombosis of > 5 cm in length. This trial only included patients with SVT \geq 3 cm from the deep venous junction. This approach has been associated with a rate of DVT and PE of 1.4 per 100 patient-years versus 10.5 per 100 patient-years for no therapy.²¹⁷ In patients with SVT closer ≤3 cm from the deep venous junction, therapeutic anticoagulation is recommended to prevent propagation.²¹³

GIANESINI

FAKE-NEWS-FREE PHLEBOLOGY COMMUNICATION

Other commonly accepted treatment modalities include low molecular weight heparins, DOACs (rivaroxaban), non-steroid anti-inflammatory drugs (for short-segment superficial thrombosis), surgical ligation of the greater saphenous vein (for proximal lower extremity superficial venous thrombosis), and symptomatic treatment with compression, and mobilization. Treatment with rivaroxaban 10 mg for 45 days is non-inferior to fondaparinux 2.5 mg and can be suggested as alternative for patients who want to avoid injections.²¹⁷ However, evidence to support other interventions is limited and of lower quality. Symptomatic management with NSAIDs or compression is unlikely to prevent DVT or PE. Surgical ligation and compression prevent progression and VTE relative to compression alone,^{217, 218} but is associated with the highest risk of PE. For superficial venous thrombosis near the deep venous junction, or in patients at high risk of DVT, longer courses of anticoagulation can be considered. Further studies are needed to determine the optimal treatment modality and duration of therapy.²¹³

Analyzed literature possible biases

Studies of surgical treatments, LMWH, and DOACs often do not consider all relevant clinical endpoints, such as long-term rates of VTE.

Suggested next research lines

Role of DOACs, LMWH, and non-steroid anti-inflammatory drugs for treatment of superficial venous thrombosis. Efficacy and safety of endovenous thermal ablation in superficial venous thrombosis in the view of symptomatic relief and VTE rates.

Related statement in layman's term for public vein-lymphatic awareness

Superficial venous thrombosis brings the risk of deep venous thrombosis and pulmonary embolism.

Suggested pertinent extra readings

- a) Beyer-Westendorf J. Controversies in venous thromboembolism: to treat or not to treat superficial vein thrombosis. Hematology 2014, the American Society of Hematology Education Program Book 2017;2017:223-30.
- b) Kearon C, Akl EA, Comerota AJ, Blaivas A, Jimenez D, Bounameaux H, *et al.* Antithrombotic Therapy for VTE Disease: Antithrombotic Therapy and Prevention of Thrombosis, 9th ed: American College of Chest Physicians Evidence-Based Clinical Practice Guidelines. Chest 2012;141(Suppl):e419S-94S.

c) Sullivan V, Denk PM, Sonnad SS, Eagleton MJ, Wakefield TW. Ligation versus anticoagulation: treatment of above-knee superficial thrombophlebitis not involving the deep venous system. J Am Coll Surg 2001;193:556-62.

7. Acute ilio-femoral thrombosis management

Query used for the literature search

("ilio-femoral venous thrombosis" OR "proximal DVT" OR "ilio-femoral thrombosis" "femoral thrombosis") AND ("management" OR "treatment") AND ("meta analysis" OR "systematic Review" OR "guidelines")

Main findings

Iliofemoral DVT, which refers to DVT in the common femoral veins, iliac veins, and inferior vena cava, is associated with high rates of PTS and complications such as venous ulcers. Iliofemoral DVT is diagnosed using ultrasonography or computed tomography/magnetic resonance venography. Anticoagulation for a minimum of three months is the standard of care for patients with iliofemoral DVT.²¹⁹ In recent years, PCDT has emerged as a major treatment modality for ilio-femoral DVT. Three randomized trials (CAVA, CAVENT, and ATTRACT) in patients with lower extremity DVT have helped establish the clinical benefits of PCDT. These studies did not show a decrease in rates of PTS among patients with lower extremity DVT compared to anticoagulation alone. However, subgroup analyses established that PCDT significantly reduces early DVT symptoms and the severity of PTS in patients with iliofemoral DVT.²²⁰ Long-term follow-up data also suggested a decrease in the incidence of PTS among patients with iliofemoral DVT (RR 0.82, 95% CI 0.71 to 0.94). PCDT also resulted in greater rates of total clot lysis.²²¹ There may be a slight increase in bleeding complications with PCDT compared to anticoagulation, so strict criteria should be used to determine patients most likely to benefit from this intervention. Ideal candidates for therapy are younger than 65 with good mobility and low bleeding risk. Patients who undergo PCDT still require anticoagulant therapy to prevent DVT recurrence. 220 More large randomized controlled trials are needed to determine the benefit of catheter-directed thrombolysis in iliofemoral DVT.^{221, 222} In recent years, DOACs have become mainstays of DVT therapy because of their efficacy at preventing recurrence and improved safety profile. Because many trials of PCDT occurred before DOACs were in widespread use, PCDT may not compare as favorably to DOACs as to LMWH and vitamin K inhibitors. Endovascular or open surgical thrombectomy is standard of care for phlegmasia cerulea

131

GIANESINI

FAKE-NEWS-FREE PHLEBOLOGY COMMUNICATION

dolens, a condition characterized by limb-threatening venous occlusion.²²⁰

Analyzed literature possible biases

Lack of long-term clinical and quality of life data in studies comparing anticoagulation and catheter-directed thrombolysis. Few large, randomized trials. Many trials comparing catheter directed thrombolysis to warfarin or LMWH, but few comparing to DOACs (lower bleeding and PTS risk).

Suggested next research lines

Randomized controlled trials to determine which subsets of patients derive the most benefit from catheter-directed thrombolysis. Trials comparing catheter-directed thrombolysis to DOACs.

Related statement in layman's term for public vein-lymphatic awareness

Special venous catheters can be used by qualified experts to treat specific cases of thrombosis. Guidelines vary among countries and require careful specialist evaluation of the risks and benefits.

Suggested pertinent extra readings

- a) Brenner B, Hull R, Arya R, Beyer-Westendorf J, Douketis J, Elalamy I, *et al.* Evaluation of unmet clinical needs in prophylaxis and treatment of venous thromboembolism in high-risk patient groups: cancer and critically ill. Thromb J 2019;17:6.
- b) Kearon C, Akl EA, Ornelas J, Blaivas A, Jimenez D, Bounameaux H, *et al.* Antithrombotic therapy for VTE disease: CHEST guideline and expert panel report. Chest 2016;149:315-52.

8. Pharmaco-mechanical thrombolysis indications and complications management

Query used for the literature search

("pharmaco-mechanical thrombolysis" OR "pharmacom-echanical thrombolysis") OR ("deep venous thrombosis" AND "thrombolysis") AND ("meta analysis" OR "systematic review" OR "guidelines")

Main findings

Catheter-directed thrombolysis may be used alongside endovascular techniques to remove thrombus, such as mechanical thrombectomy, catheter aspiration, balloon maceration, balloon venoplasty, or stenting. This combined approach is known as PMT.²²¹ Like CDT, PMT is most

commonly used in patients with acute (<14 days since thrombus formation), iliofemoral DVT, good functional status, and low bleeding risk.²²³ The best available evidence to support this approach comes from the ATTRACT trial. This trial included 692 patients with acute, proximal DVT and randomized them to either PMT or anticoagulation alone. PMT did not reduce post-thrombotic syndrome but reduced the severity of PTS; in subgroup analyses of iliofemoral DVT patients, PMT also improved venousspecific quality of life.²²¹ However, meta-analyses have indicated that PMT may slightly reduce rates of post-thrombotic syndrome relative to anticoagulation alone. There was also a small but significant increased risk of bleeding associated with the procedure in the ATTRACT trial (1.7%) PCDT vs. 0.3% standard therapy; P=0.049). PCDT also did not significantly reduce recurrent VTE (12.5% PCDT vs. 8.5% standard therapy; P=0.087).²¹³ Both PMT and CDT are associated with increased rates of complete clot lysis compared to standard anticoagulation, although this has not translated to a reduced risk of PE.²²¹ There are no significant differences between PMT and CDT in rates of PTS, VTE recurrence, or bleeding events. However, metaanalyses have suggested that PMT is more effective than CDT at reducing severity of PTS, and the clot lysis time and length of hospital stay are also shorter for PMT. High quality evidence is still lacking to support PMT over catheter-directed thrombolysis alone.²²³

Analyzed literature possible biases

Few studies comparing CDT to PMT, and even fewer comparing to DOACs.

Suggested next research lines

- Randomized controlled trials comparing CDT to PMT and comparing PMT/CDT to DOACs.
- Need for more research on cutting edge interventional devices for PMT, which have replaced those used in the ATTRACT trial.

Related statement in layman's term for public vein-lymphatic awareness

Pharmaco-mechanical thrombolysis is clot treatment and removal through a catheter. This treatment is safe in expert hands after proper consideration of the risks and benefits. A careful specialist evaluation must be performed to avoid treatment when not appropriate.

Suggested pertinent extra readings

• a) Goldhaber SZ, Magnuson EA, Chinnakondepalli KM, Cohen DJ, Vedantham S. Catheter-directed throm-

GIANESINI FAKE-NEWS-FREE PHLEBOLOGY COMMUNICATION

bolysis for deep vein thrombosis: 2021 update. Vasc Med 2021;26:662-9.

- b) Mazzolai L, Ageno W, Alatri A, Bauersachs R, Becattini C, Brodmann M, *et al.* Second consensus document on diagnosis and management of acute deep vein thrombosis: updated document elaborated by the ESC Working Group on aorta and peripheral vascular diseases and the ESC Working Group on pulmonary circulation and right ventricular function. Eur J Prev Cardiol 2022;29:1248-63.
- c) Kahn SR, Julian JA, Kearon C, Gu CS, Cohen DJ, Magnuson EA, *et al.* Quality of life after pharmacomechanical catheter-directed thrombolysis for proximal deep venous thrombosis. J Vasc Surg Venous Lymphat Disord 2020:8:8-23.
- d) Comerota AJ. Pharmacologic and Pharmacomechanical Thrombolysis for Acute Deep Vein Thrombosis: Focus on ATTRACT CME. Methodist DeBakey Cardiovascular Journal 2018;14:219.

9. Anticoagulation therapy indication and contraindication

Query used for the literature search

("venous thrombosis" OR "venous thromboembolism" OR "VTE" OR "DVT") AND ("anticoagulation" OR "anti-coagulation") AND (indication OR contraindication) AND ("meta analysis" OR "systematic review" OR "guidelines").

Main findings

Patients with VTE may be anticoagulated with warfarin (vitamin K antagonist), unfractionated heparin, low molecular weight heparin (LMWH), fondaparinux, or direct oral anticoagulants (DOACs). All patients starting anticoagulation should undergo assessment of their complete blood count (CBC), renal and liver function tests, INR, and PTT.²²⁴ DOACs are generally contraindicated in patients with creatinine clearance below 30-15 mL/min or significant liver disease. DOACs are first line medications for DVT and PE.²¹⁰ Risk factors for bleeding on anticoagulation include advanced age, bleeding history, cancer, renal or liver failure, thrombocytopenia, stroke, diabetes, anemia, antiplatelet therapy, surgery, falls, alcohol abuse, and nonsteroid anti-inflammatory drugs (NSAIDs). Patients with a DVT in the setting of active bleeding can instead receive a retrievable inferior vena cava filter to prevent embolization to the pulmonary arteries.²²⁴ Randomized controlled trials in patients with cancer have clearly demonstrated that low molecular weight heparin (LMWH) is superior to warfarin in this patient population. Similarly, oral factor Xa inhibitors (apixaban, edoxaban, rivaroxaban) have lower risk of recurrent VTE compared to warfarin (RR 0.62) without increased major bleeding events. Notably, edoxaban and rivaroxaban may increase gastrointestinal (GI) bleeding in patients with luminal GI malignancies. Current guidelines for cancer patients recommend treatment by an oral factor Xa inhibitor over LMWH or warfarin, provided the patient is a candidate for anticoagulation and has a creatinine clearance of greater than 30 mL/min. Treatment should continue for at least 6 months. If patients have a recurrent VTE while on anticoagulation, they should either change their dose or change their medication regimen.^{210, 225}Critically ill patients are at high risk of VTE and should be treated with LMWH if they develop VTE, as this has a lower risk of heparin-induced thrombocytopenia. If patients are at risk of bleeding, inferior vena cava filters or unfractionated heparin (given its short half-life) can be considered.²²⁵

Analyzed literature possible biases

Minimal given large number of adequately powered studies of VTE treatment.

Suggested next research lines

Role of factor Xia inhibitors in treatment and prevention of VTE.

Related statement in layman's term for public vein-lymphatic awareness

Before starting anticoagulation (blood thinner) therapy, all patients should have a thorough laboratory workup. Patients with severe kidney disease can use warfarin for anticoagulation. Patients with cancer also need a laboratory workup, and may be eligible for treatment with oral anticoagulants or low molecular weight heparin.

- a) Nisly SA, Mihm AE, Gillette C, Davis KA, Tillett J. Safety of direct oral anticoagulants in patients with mild to moderate cirrhosis: a systematic review and meta-analysis, J Thromb Thrombolysis 2021;52:817-27.
- b) Ortega-Paz L, Galli M, Capodanno D, Franchi F, Rollini F, Bikdeli B, *et al.* Safety and efficacy of different prophylactic anticoagulation dosing regimens in critically and non-critically ill patients with COVID-19: A systematic review and meta-analysis of randomized controlled trials. Eur Heart J Cardiovasc Pharmacother 20212;8:677-86.
- c) Mai V, Guay CA, Perreault L, Bonnet S, Bertoletti L, Lacasse Y, *et al.* Extended anticoagulation for VTE: a systematic review and meta-analysis. Chest 2019;155:1199-216.

logo, or

is document is protected by international copyright laws. No additional reproduction is authorized. It is permitted for personal use to download and save only one file and print only one copy of this Article for any other means which may allow access systematically, either printed or electronic) of the Article for any purpose. It is not permitted to distribute the electronic copy of the article is not nermitted. The production of reprints for personal or commercial use is not permitted. It is not permitted. It is not permitted.

d) Lyman GH, Khorana AA, Kuderer NM, Bohlke K, Lee AY, Arcelus JI, *et al*; American Society of Clinical Oncology Clinical Practice. Venous thromboembolism prophylaxis and treatment in patients with cancer: American Society of Clinical Oncology clinical practice guideline update. J Clin Oncol 2013;31:2189-204.

10. DOACS use in acute venous thrombo-embolism management

Query used for the literature search

("venous thrombosis" OR "venous thromboembolism" OR "VTE" OR "DVT") AND ("DOAC" OR "direct oral anticoagulant" OR "direct-acting oral anticoagulant" OR "direct thrombin inhibitor" OR "factor Xa inhibitor") AND ("treatment" OR "management") AND ("meta-analysis" OR "systematic review" OR "guidelines")

Main findings

DOACs have been shown to have significantly lower rates of major bleeding compared to vitamin K antagonists or LMWH (RR 0.61, 95% CI: 0.45-0.83).213 For patients with unprovoked VTE, extended treatment with DOACs results in VTE recurrence rates comparable to vitamin K antagonists.²¹⁴ Because these agents are dosed orally once a day and do not require laboratory monitoring, they also have the advantage of being easier for patients to manage. Consequently, they are now widely recommended as first line pharmacotherapy for acute DVT and PE.213 Prior to starting DOACs, it is always important to evaluate patient's renal function and to consider possible drug interactions. Patients with unprovoked VTE should be treated with extended DOAC therapy unless bleeding risk is prohibitive. Risk factors for major bleeding on DOACs include age greater than 65, creatinine clearance below 50 mL/min, a history of bleeding, use of antiplatelet therapy, and hemoglobin level less than 100 g/L.²¹⁴ Because of the safety profile and ease of administration, DOACs have helped to usher in a shift towards outpatient treatment of DVT. Guidelines recommend outpatient treatment of DVT with DOACs with the following exceptions: patients at risk of massive PE, massive or recurrent VTE, pregnancy, and lack of access to care and social support.²¹³ Published evidence now favors the safety of outpatient management for patients with low-risk PE as well, provided they meet the above criteria.²¹⁴ Meta-analyses of cancer patients with VTE suggest that DOACs may lead to lower rates of VTE recurrence than LMWH (RR 0.65, 95% CI: 0.42-1.01). Meta analyses differ as to whether DOACs have a similar or slightly higher rate of clinically significant bleeding

6. VENOUS THROMBOSIS

Venous thrombosis is the formation of an obstruction inside the venous system. When it happens into the leg it can create fragments (emboli) travelling to the lungs and potentially leading to death

One in four people around the world dies from conditions related to thrombosis. Correct diagnosis and management is fundamental.

Further info: www.vwinfoundation.com/fake-news-free-project/

VENOUS THROMBOSIS

- Venous thromboembolism is a blood clot of the veins of the legs (deep venous thrombosis), or lungs (pulmonary embolism,). Patients should be informed about their side forces.
- Symptoms of a deep venous thrombosis in the arms or legs include pain, swelling, redness, tenderness, fever, bulging veins, and skin discoloration. Symptoms of a pulmonary embolism include chest pain, fast heart rate, coughing up blood, and shortness of breath
- Patients who are obese or who have varicose veins are at increased risk of blood clots.
 Genetic testing may be suggested in a first episode of unprovoked thrombosis for patients under 50 years old, thrombosis with the only risk factor of hormonal therapy or
- patients under 50 years old, thrombosis with the only risk factor of hormonal therapy or pregnancy, and recurrent VTE if it will affect the further clinical decision on treatment and prophylaxis.
- Venous thrombosis is common in cancer patients, and must be treated with anticoagulation. A specialist should discuss options for anticoagulation.
- Superficial venous thrombosis brings the risk of deep venous thrombosis and pulmonar embolism.
- Special venous catheters can be used by qualified experts to treat specific cases of thrombosis. Guidelines vary among countries and require careful specialist evaluation of the risks and benefits.
- Pharmaco-mechanical thrombolysis is clot treatment and removal through a
 catheter. This treatment is safe in expert hands after proper consideration of the risks and
 benefits. A careful specialist evaluation must be performed to avoid treatment when not
 appropriate.
- Before starting anticoagulation (blood thinner) therapy, all patients should have a thorough laboratory workup. Patients with severe kidney disease can use warfarin for anticoagulation. Patients with cancer also need a laboratory workup, and may be eligible for treatment with oral anticoagulants or low molecular weight heparin.
- Direct oral anticoagulants (DOAC) are the first-line options for most adults for venous thrombo-embolism treatment. Before starting a DOAC, a thorough laboratory workup, including tests for kidney function, should be performed.

Figure 6.—Public vein-lymphatic awareness evidence-based statements in layman's terms regarding venous thrombosis.

than LMWH. Regardless, the risk of bleeding is still significant and cancer patients at risk of bleeding should have a careful consideration of risks and benefits before starting DOAC therapy (Figure 6).²¹²

Analyzed literature possible biases

Minimal due to large number of RCTs and meta-analyses comparing DOACs to other forms of anticoagulation for treatment of VTE.

Suggested next research lines

Clinical trials comparing different DOACs to determine the safest and most effective treatments for VTE.

Related statement in layman's term for public vein-lymphatic awareness

Direct oral anticoagulants (DOAC) are the first-line options for most adults for venous thrombo-embolism treat-

GIANESINI FAKE-NEWS-FREE PHLEBOLOGY COMMUNICATION

ment. Before starting a DOAC, a thorough laboratory workup, including tests for kidney function, should be performed.

Suggested pertinent extra readings

- a) Mazzolai L, Ageno W, Alatri A, Bauersachs R, Becattini C, Brodmann M, *et al.* Second consensus document on diagnosis and management of acute deep vein thrombosis: updated document elaborated by the ESC Working Group on aorta and peripheral vascular diseases and the ESC Working Group on pulmonary circulation and right ventricular function. Eur J Prev Cardiol 2022;29:1248-63.
- b) Ortel TL, Neumann I, Ageno W, Beyth R, Clark NP, Cuker A, *et al.* American Society of Hematology 2020 guidelines for management of venous thromboembolism: treatment of deep vein thrombosis and pulmonary embolism. Blood Adv 2020;4:4693-738.
- c) Diaconu N. 2019 ESC Guidelines for the diagnosis and management of acute pulmonary embolism developed in collaboration with the European Respiratory Society (ERS). Eur Heart J 2020;41:543-603.
- d) Kearon C, Akl EA, Ornelas J, Blaivas A, Jimenez D, Bounameaux H, *et al.* Antithrombotic therapy for VTE disease: CHEST guideline and expert panel report. Chest 2016;149:315-52.

7. Venous ulcer

1. Venous ulcer pathophysiology

Query used for the literature search

("Venous Ulcer" [Mesh] OR "Varicose Ulcer/pathology" [Mesh] OR "Venous Ulcer/physiopathology" [Mesh] OR "Venous Ulcer/physiopathology" [Mesh])

Main findings

Venous ulceration represents the severe ending of a not properly managed lower limb venous hypertension, generated by genetic and/or environmental factors. The hemodynamic impairment can be caused by a vein obstruction and/or reflux whose mechanical force is translated into biochemical inflammatory messages leading to tissue damage. The inflammatory process is associated with alteration of the proteolytic activity and with tissue fibrosis and is usually anticipated by the lipodermatosclerosis condition. The vessel wall and valves integrity loss represent a fundamental pathophysiological aspect in the ulceration process, as particularly evident in case of thrombotic processes. Another fundamental player in venous ulceration is the calf pump function, whose decreased performance has been found to be associ-

ated with the same wound presence.²²⁷ Whatever condition is altering the vessel wall elasticity (capacitance), the venous drainage propulsion (conductivity) and/or the vein patency (resistance) might lead to venous hypertension and related ulceration. Genetic mutations can expose the patient to an easier tissue damage and/or to a more cumbersome reparation. In this context, iron metabolism and metalloproteases balance demonstrated a pivotal role, ²²⁸ Different pathophysiology theories have been proposed along the years, yet missing complete evidence-based validation. Among these, the venous stasis theory proposed the hypoxia role. The arteriovenous fistula hypothesis reports the shunting of oxygen and nutrients as triggering factor. Fibrin cuff and white blood cell trap theory focused on the venous hypertension role in extravasation of fibringen and white blood cell activation, respectively. In conclusion, venous ulcer pathophysiology is still in need of translational medicine investigations to clarify the complex process connecting the venous drainage compromission with the wound generation. ²²⁹

Analyzed literature possible biases

Reflux time as only hemodynamic parameter to quantify the reflux severity.

Suggested next research lines

Correlation between hemodynamic impairment objective parameters and inflammatory markers.

Related statement in layman's term for public vein-lymphatic awareness

Approximately 70% of skin ulcer has a venous origin. 1/5 ulcers have a multi-factorial component that has to be investigated by an expert physician.

Suggested pertinent extra readings

- a) Ortega MA, Fraile-Martínez O, García-Montero C, Álvarez-Mon MA, Chaowen C, Ruiz-Grande F, *et al.* Understanding Chronic Venous Disease: A Critical Overview of Its Pathophysiology and Medical Management. J Clin Med 2021:10:3239.
- b) Nicolaides AN. The Most Severe Stage of Chronic Venous Disease: An Update on the Management of Patients with Venous Leg Ulcers. Advanc Therap 2020;37(Suppl 1):19-24.

2. Venous ulcer proper description

Query used for the literature search

("Varicose Ulcer/classification" [Mesh] OR "Varicose Ulcer/diagnosis" [Mesh])

cover.

COPYRIGHT[©] 2023 EDIZIONI MINERVA MEDICA

GIANESINI FAKE-NEWS-FREE PHLEBOLOGY COMMUNICATION

Main findings

Venous leg ulcers are usually located at the distal part of the leg. A proper description of the lesion must take into account the tissue characteristics, the margin features, the surrounding skin involvement and the possible exudate. Once the site has been identified, the size and shape should be described accurately, taking into consideration also the margin (variable, regular or irregular). The edge can be sloping, tender, everted, punched out.²³⁰ The floor might show necrosis, slough or granulation, while the tissue can be mobile or fixed. The tendency to bleed or not should also be noted. The surrounding skin can present edema, eczema, pigmentation, atrophie blanche and varicosities.²³¹ The exudate must be properly described as well, and it can be serous, thin, watery: it is usually associated with an inflammatory stage. This condition can be also associated with sanguineous characteristics. In case of thick, yellow/green/brown exudate, an infection must be promptly excluded. The amount of exudate can be gathered by the dressing removal observation and it can be none, scant, minimal (wetting less than 25% of the dressing), moderate (25-75% dressing wetting) or large. ²³² The consistency of the same exudate must be noted, together with the odor: two other hints for possible infections. Irregular clinical aspects must immediately lead to the suspect of malignancies. 233

Analyzed literature possible biases

Lack of infected and complicated ulcer inclusion in the majority of published investigations.

Suggested next research lines

Real world woundcare data.

Related statement in layman's term for public vein-lymphatic awareness

Proper assessment of a venous ulcer must report location, size, shape, surrounding area description, type of floor, edge and discharge.

Suggested pertinent extra readings

- a) Hess CT. Venous Ulcer Assessment and Management: Using the Updated CEAP Classification System. Adv Skin Wound Care 2020;33:614-5.
- b) Bonkemeyer Millan S, Gan R, Townsend PE. Venous Ulcers: Diagnosis and Treatment. Am Fam Physician 2019:100:298-305.
- c) Kirsner RS, Vivas AC. Lower-extremity ulcers: diagnosis and management. Br J Dermatol 2015;173:379-90.

3. Venous ulcer diagnosis work-up

Query used for the literature search

(venous ulcer) AND (diagnosis protocol)

Main findings

After detailed history and clinical description of the ulcer, the diagnostic work up must include a venous and arterial echo-color-Doppler, preceded by arterial pulses and anklebrachial index measurement. This last aspect is fundamental considering around 1/5 of ulcer etiologies are artero-venous. Computed tomography and/or magnetic resonance and/or intravascular ultrasound and/or venography can be helpful particularly in case of need of proximal venous obstruction investigation. In this context, also plethysmography can be of help in providing objective measurements of drainage impairment. Wound swabs or biopsy should be always performed in the suspect of infection or proliferation anomalies, respectively. Advanced assessment may include protease activity as prognostic factor for wound healing, yet more data are needed before confirming the real value of this investigation.²³⁴ Chronic non-healing wounds demonstrated an elevated alkaline environment, suggesting a potential use also of the ulcer PH assessment as prognostic factor. In a similar way, ulcer temperature variation has been taken into consideration, yet, as per the PH, further investigations are needed before recommending their inclusion in the diagnostic work up.²³⁵ Mobility and ankle range of motion are important parameters to be taken into consideration in the general assessment of the venous ulcer patients, particularly considering the related correlation with the wound healing. ²³⁶ Considering the impact on the quality of life and the related associated patient depression, psychological evaluation should not be underestimated.237

Analyzed literature possible biases

Lack of head to head comparison among different diagnostic protocols.

Suggested next research lines

Cost effectiveness analysis of the diagnostic options.

Related statement in layman's term for public vein-lymphatic awareness

Proper ulcer diagnosis requires detailed anamnesis, clinical visit, arterial and venous ultrasound scanning, lymphatic function assessment, and ankle-brachial index calculation.

GIANESINI FAKE-NEWS-FREE PHLEBOLOGY COMMUNICATION

Suggested pertinent extra readings

- a) Bernatchez SF, Eysaman-Walker J, Weir D. Venous Leg Ulcers: A Review of Published Assessment and Treatment Algorithms. Adv Wound Care (New Rochelle) 2022;11:28-41.
- b) Hallas S, Nelson A, O'Meara S, Adderley U, Meskell P, Nixon J, *et al.* Development of a core outcome set for venous leg ulceration (CoreVen) research evaluations (protocol). J Tissue Viability 2021;30:317-23.
- c) Srisuwan T, Inmutto N, Kattipathanapong T, Rerkasem A, Rerkasem K. Ultrasound Use in Diagnosis and Management of Venous Leg Ulcer. Int J Low Extrem Wounds 2020;19:305-14.
- d) Pernot CC, Zwiers I, Ten Cate-Hoek AJ, Wittens CH. The need for a timely diagnostic workup for patients with venous leg ulcers. J Wound Care 2018;27:758-63.

4. Antibiotics use in wound healing

Query used for the literature search

(antibiotic) AND (venous ulcer)

Main findings

Venous leg ulcers are often colonized by several bacterial species, potentially switching into virulent infections, slowing down the wound healing and potentially damaging the general status of the patient. Choosing the proper therapy, while avoiding antibiotic overuse is mandatory to optimize the treatment while counteracting the drug resistance development.²³⁸ Antibiotics should be considered in case of local and systemic symptoms and signs of infection, such as pain, erythema, tenderness, temperature increase, chills. Proper culture should guide the targeted therapy. A Cochrane meta-analysis reported how cadexomer iodine. and silver dressings can be useful in this context, yet high grade evidence is missing, together with the related costeffectiveness analysis.²³⁹ A recent investigation focused on the comparison among systemic versus local versus combined systemic and local antibiotic therapy in venous ulcers. The combination of systemic and local showed higher healing velocity, lower recurrence rate, lesser risk of septicemia, lesser need of surgical intervention, shorter stay and better cost-effectiveness. Nevertheless, antibiotic resistance was up to 6 times higher. Further large studies are needed to confirm this finding and lead to high recommendations.²⁴⁰ Indeed, another recent publication demonstrated how the venous leg ulcer healing time is prolonged by each subsequent bacterial strain, independently from the systemic antibiotic use.241

Analyzed literature possible biases

Heterogeneity in investigated ulcer bacterial load.

Suggested next research lines

Multicenter studies on best antibiotic protocols in complicated ulcers.

Related statement in layman's term for public vein-lymphatic awareness

Culturing and systemic antibiotics are indicated only in presence of signs and symptoms of infection. Antimicrobials are not recommended in only contaminated wounds.

Suggested pertinent extra readings

- a) Cwajda-Białasik J, Mościcka P, Jawień A, Szewczyk MT. Microbiological Status of Venous Leg Ulcers and Its Predictors: A Single-Center Cross-Sectional Study. Int J Environ Res Public Health 2021;18:12965.
- b) Di Domenico EG, Farulla I, Prignano G, Gallo MT, Vespaziani M, Cavallo I, *et al.* Biofilm is a Major Virulence Determinant in Bacterial Colonization of Chronic Skin Ulcers Independently from the Multidrug Resistant Phenotype. Int J Mol Sci 2017;18:1077.
- c) Rahim K, Saleha S, Zhu X, Huo L, Basit A, Franco OL. Bacterial Contribution in Chronicity of Wounds. Microb Ecol 2017;73:710-21.
- d) Moore K, Hall V, Paull A, Morris T, Brown S, Mc-Culloch D, *et al.* Surface bacteriology of venous leg ulcers and healing outcome. J Clin Pathol 2010;63:830-4.

5. Biopsy in ulcer management

Query used for the literature search

(biopsy) AND (venous ulcer)

Main findings

Skin biopsies help to find a correct diagnosis in unclear or non-healing cases. Malignancy in chronic ulcers has to be differentiated in primary malignant ulcers because a chronic wound may transform into a malignant tumor. The prevalence of malignancy in chronic leg ulcers in the literature ranges from 2.0% to 2.8% in retrospective analyses and 4% to 10.4% in prospective studies. The two most common types of ulcerating skin tumors are basal cell carcinoma and squamous cell carcinomas. Biopsy may reveal cutaneous leishmaniasis and Pyoderma gangrenosum. Malignant tumors as a cause of chronic leg or foot ulcers are often overlooked. Initial misdiagnoses could lead to a delay in appropriate therapy man-

GIANESINI

FAKE-NEWS-FREE PHLEBOLOGY COMMUNICATION

agement. A biopsy should be performed in the absence of healing tendency after six weeks of treatment.²⁴² An everted edge and excessive granulation have been found to be significantly more frequently associated with malignancies. Non-vascular ulcer cause usually are also associated to a vascular involvement, suggesting the need to perform a skin biopsy in case of suspect, even in the presence of a vascular disease.²⁴³ In properly trained centers, skin biopsy demonstrated to be safe, presenting as main complication a dull pain and a rare risk of bleeding (0.23%).²⁴⁴ Proper standardization and global validation of the biopsy technique is still lacking in the literature.²⁴⁵

Analyzed literature possible biases

Lack of standardization in the biopsy protocols reported in the literature.

Suggested next research lines

Head-to-head comparison among different biopsy protocols.

Related statement in layman's term for public vein-lymphatic awareness

In case of atypical appearance, a biopsy must be performed to exclude malignancy, vasculitis or arterial sclerosis.

Suggested pertinent extra readings

- a) Schneider C, Stratman S, Kirsner RS. Lower Extremity Ulcers. Med Clin North Am 2021;105:663-79.
- b) Alam W, Hasson J, Reed M. Clinical approach to chronic wound management in older adults. J Am Geriatr Soc 2021;69:2327-34.
- c) Toussaint F, Erdmann M, Berking C, Erfurt-Berge C. Malignant Tumors Presenting as Chronic Leg or Foot Ulcers. J Clin Med 2021;10:2251.
- d) Bowers S, Franco E. Chronic Wounds: Evaluation and Management. Am Fam Physician 2020;101:159-66.

6. Compression protocols in venous ulcer patients

Query used for the literature search

(graduated compression) AND (venous ulcer)

Main findings

International guidelines globally recognize the pivotal role of appropriate compression in venous ulcer healing.⁷ A recent Cochrane review reported that bandages or graduated compression stockings are associated with a probable quicker and more effective wound healing.

The potential benefit of their use has been shown also in pain control and disease-specific quality of life. Adverse effects and cost-effectiveness of compression in this setting remain unclear.²⁴⁶ Appropriate compression is also considered fundamental for recurrence management: non-compliance to compression has been associated with up to 70% recurrence rate.²⁴⁷ A recent publication on venous ulcer patients demonstrated the non-inferiority in healing rate, as well as the competitiveness in cost-efficacy, of a specific adjustable compression wrap versus inelastic bandaging.²⁴⁸ The possibility of readjusting the compression dose along time represents a benefit considering the bandaging interface pressure variability.²⁴⁹ Intermittent pneumatic compression was reported to potentially improve wound healing rate compared to no compression, but its alternative role to compression bandages remains unclear.²⁵⁰ Literature demonstrating the best compression modality, timing and dosing is still

Analyzed literature possible biases

Lack of interface pressure measurement in several studies.

Suggested next research lines

Randomized trials comparing bandaging, adjustable compression wraps and intermittent pneumatic compression.

Related statement in layman's term for public vein-lymphatic awareness

Compression is the mainstay of ulcer healing and can be performed by proper bandage, graduated compression stocking and adjustable compression use, following expert prescription and application. In difficult healing cases, intermittent pneumatic compression can provide a valuable option.

- a) Alvarez OM, Markowitz L, Parker R, Wendelken ME. Faster Healing and a Lower Rate of Recurrence of Venous Ulcers Treated With Intermittent Pneumatic Compression: Results of a Randomized Controlled Trial. Eplasty 2020;20:e6.
- b) Mościcka P, Szewczyk MT, Cwajda-Białasik J, Jawień A. The role of compression therapy in the treatment of venous leg ulcers. Adv Clin Exp Med 2019;28:847-52.
- c) De Carvalho MR, Peixoto BU, Silveira IA, Oliveria BG. A Meta-analysis to Compare Four-layer to Short-stretch Compression Bandaging for Venous Leg Ulcer Healing. Ostomy Wound Manage 2018;64:30-7.

trademark, logo, or other

7. Venous reflux suppression best strategy in venous ulcer patients

Query used for the literature search

((venous ulcer) AND (reflux)) AND (therapy) (("Varicose Ulcer"[Mesh]) AND "Varicose Ulcer/surgery"[Mesh])

Main findings

Early endovenous thermal suppression of the venous reflux leading to ulceration demonstrated to be beneficial for a faster healing and associated with a longer post-procedural ulcer-free time. In a 3 year time, early endovenous ablation was reported to be highly likely to be also cost-effective.²⁵¹ Recent data show that simultaneous treatment of incompetent perforating veins at the time of the radiofrequency saphenous ablation improves venous ulcer healing.²⁵² In case of wound healing failure after superficial and perforator reflux treatment, the presence of hemodynamically significant ilio-caval stenosis should be assessed in detail and eventually treated.²⁵³ The use of endovenous cyanoacrylate glue (Venaseal) demonstrated to be safe and effective in saphenous vein ablation and ulcer healing. Further data are needed, in particular in case of infected ulcers, before providing high grades of recommendation in its use in ulcer patients.²⁵⁴ A global survey demonstrated the need of improving wound care management by creating validated and universally applied management protocols, overcoming the limits coming from the different economic and health services resources, including proper public and health-professionals education.²⁵⁵

Analyzed literature possible biases

Heterogeneity in ulcer type inclusion.

Suggested next research lines

Head to head comparison among different reflux suppression techniques.

Related statement in layman's term for public vein-lymphatic

Early restoration of superficial venous reflux is indicated in venous ulcer management.

Suggested pertinent extra readings

- a) Ojha V, Kumar S. Current strategies for endovascular management of varicose veins: An updated review of superficial ablation technologies. Phlebology 2022;37:86-96.
- b) Salim S, Heatley F, Bolton L, Khatri A, Onida S, Davies AH. The management of venous leg ulceration post

the EVRA (early venous reflux ablation) ulcer trial: Management of venous ulceration post EVRA. Phlebology 2021;36:203-8.

- c) Goldschmidt E, Schafer K, Lurie F. A systematic review on the treatment of nonhealing venous ulcers following successful elimination of superficial venous reflux. J Vasc Surg Venous Lymphat Disord 2021;9:1071-6.e1.
- d) Lurie F. Advanced Stages of Chronic Venous Disease: Evolution of Surgical Techniques and Advantages of Associated Medical Treatment. Adv Ther 2020;37(Suppl 1):6-12.

8. Advanced wound dressings evidence-based need in woundcare

Query used for the literature search

(dressing) AND (venous ulcer)

Main findings

A 2018 Cochrane network meta-analysis reviewed 78 randomized comparative trials on the use of advanced dressings for venous ulcer healing. The conclusion states that more research is needed to determine whether particular dressings or topical agents improve the probability of healing of venous leg ulcers. It also focuses on the main outcome parameter of the review being the complete ulcer healing, while other variable should be taken into considerations, such as patient preference, quality of life and cost-effectiveness.²³⁹ A recent review reported a great variation in clinical and cost efficacy of advanced wound care matrices. Four randomized comparative trials showed significant improvement over standard therapy by using bilayer skin substitute, dehydrated human amnion/chorion membrane, extracellular wound matrix and advanced matrix. The inconsistency in the related studies methodology was pointed out, urging more appropriate data collection on the topic.²⁵⁶ From 2014 to 2021, 43 randomized comparative trials investigated the use of topical products for venous ulcer healing. A review grouping their results demonstrated how, despite the many products commercialized, there is no strong evidence to support their use, urging properly conducted studies on the topic.²⁵⁷ The same wound cleansing specifics remain uncertain, with insufficient evidence to support the use of polyhexamethylene biguanide compared with saline solution, aqueous oxygen peroxide compared with sterile water; propyl betaine and polihexanide compared with a saline solution or octenidine dihydrochloride/phenoxyethanol compared with Ringer's solution makes any difference.258

post on the Article. It is not permitted

terms of use which the Publisher may

GIANESINI

FAKE-NEWS-FREE PHLEBOLOGY COMMUNICATION

Analyzed literature possible biases

Lack of properly conducted randomized comparative trials on homogeneous study populations.

Suggested next research lines

Multi-center head-to-head comparisons, including complicated ulcers.

Related statement in layman's term for public vein-lymphatic

Advanced wound dressings might improve ulcer healing process, but no strong evidence is supporting one product over another.

Suggested pertinent extra readings

- a) Verdú-Soriano J, de Cristino-Espinar M, Luna-Morales S, Dios-Guerra C, Caballero-Villarraso J, Moreno-Moreno P, et al. Superiority of a Novel Multifunctional Amorphous Hydrogel Containing Olea europaea Leaf Extract (EHO-85) for the Treatment of Skin Ulcers: A Randomized, Active-Controlled Clinical Trial. J Clin Med 2022:11:1260.
- b) Emmert S, Pantermehl S, Foth A, Waletzko-Hellwig J, Hellwig G, Bader R, et al. Combining Biocompatible and Biodegradable Scaffolds and Cold Atmospheric Plasma for Chronic Wound Regeneration. Int J Mol Sci 2021;22:9199.
- c) Massand S, Lewcun JA, LaRosa CA. Clinical and cost efficacy of advanced wound care matrices in the treatment of venous leg ulcers: a systematic review. J Wound Care 2021;30:553-61.
- d) Holmes SP, Rivera S, Hooper PB, Slaven JE, Que SK. Hydrocolloid dressing versus conventional wound care after dermatologic surgery. JAAD Int 2021;6:37-42.

9. Skin grafting, negative pressure therapy, stem cells

Query used for the literature search

(skin grafting) AND (venous ulcer); (negative pressure) AND (venous ulcer); (stem cells) AND (venous ulcer)

Main findings

cover.

The pivotal initial treatment of venous ulcers includes wound care, debridement, appropriate life-style and compression. In case of delayed healing, after 4-6 weeks, advanced options might be taken into consideration, among which skin grafting, negative pressure therapy and stem cells from adipose tissue or placenta injection. Autologous platelet-rich plasma and other blood derived components

are proposed as well. All these options, while potentially beneficial, are lacking solid scientific data for which their indication is still left to the evaluation of the single case and in need of proper evidence-based validation.²⁵⁹ Skin substitutes showed potentials in reducing mortality and lessen morbidity while improving quality of life. Yet no commercially available products have recent sufficient scientific validation to be recommended, up to the knowledge of the authors.²⁶⁰ Innovative therapeutic options of this kind are still in need of properly conducted randomized comparative trials.²⁶¹ A 2022 review identified just four papers, of which just one randomized comparative trial, investigating the use of adipose derived stem cells in venous ulcer healing. This therapeutic approach may enhance ulcer healing and appears to be safe on initial reports. Nevertheless, more solid publications are needed, including the safety profile, before recommending this wound therapy.²⁶² Also for negative pressure therapy use in venous ulcer healing there is limited rigorous evidence. Mild evidence suggest it can reduce the healing time, yet the result is biased by the very specific lesions type included in the investigations.²⁶³

Analyzed literature possible biases

Specific ulcer types evaluation with limited number of cases.

Suggested next research lines

Large multicenter randomized trial on head-to-head comparison among the different treatments.

Related statement in layman's term for public vein-lymphatic awareness

Skin grafting, Negative Pressure Therapy, Stem cells therapy can be valuable options in specific cases assessed by experts, but more scientific evidence is needed for supporting their use in ulcer healing.

- a) Falanga V, Grada A, Otero-Vinas M, Lin X, Yufit T, Fiore D, et al. Autologous Cultured Bone Marrow-Derived Mesenchymal Stem Cells in a Fibrin Spray to Treat Venous Ulcers: A Randomized Controlled Double-Blind Pilot Study. Surg Technol Int 2022;40:47-54.
- b) Kirsner RS, Zimnitsky D, Robinson M. A prospective, randomized, controlled clinical study on the effectiveness of a single-use negative pressure wound therapy system, compared to traditional negative pressure wound therapy in the treatment of diabetic ulcers of the lower extremities. Wound Repair Regen 2021;29:908-11.

- c) Dong Y, Yang O, Sun X. Comprehensive Analysis of Cell Therapy on Chronic Skin Wound Healing: A Meta-Analysis. Hum Gene Ther 2021;32:787-95.
- d) Cazzell S. A Randomized Controlled Trial Comparing a Human Acellular Dermal Matrix Versus Conventional Care for the Treatment of Venous Leg Ulcers. Wounds 2019;31:68-74.

10. Venous ulcer recurrence management

Query used for the literature search

(recurrence) AND (venous ulcer)

Main findings

trademark, logo, or

Despite the many advancements in the patho-physiology understanding and in the available therapeutic tools, venous ulcer recurrence remains a significant burden, with data reporting around 50% of incidence with 230 days

7. VENOUS ULCER

A leg skin lesion caused by venous disease (ulcer) is far more frequent than what usually thought, involving up to 3% of the population. Proper awareness and management is mandatory, also to avoid complications significantly affecting the quality of life. An effective collaboration between the expert physicians, health-professionals and the same patient is the key to prevention and eventually prompt healing of the lesion. Together with the ten evidence-based statements reported

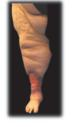

www.vwinfoundation.com/fake-news-free-project/

below, further insight is available here:

VENOUS ULCER

is document is protected by international copyright laws. No additional reproduction is authorized. It is permitted for personal use to download and save only one file and print only one copy of this Article. It is not permitted to distribute the electronic copy of the article through online internet and/or intranet file sharing systems, electronic mailing or any other means which may allow access the Article. The creation of derivative works from the Article is not permitted. The creation of derivative works from the Article is not permitted. The production of reprints for personal or commercial use is not permitted. It is not permitted to remove,

rame or

from the Article is not It is not permitted to f

the Article. It is not permitted

post on t

may

part of the Article for any Commercial Use is not permitted. The cre change any copyright notices or terms of use which the Publisher

block, or

overlay, obscure,

- Approximately 70% of skin ulcer has a venous origin. 1/5 ulcers have a multifactorial component that has to be investigated by an expert physician.
- 2 Proper assessment of a venous ulcer must report location, size, shape, surrounding area description, type of floor, edge & discharge
- Proper ulcer diagnosis requires detailed anamnesis, clinical visit, arterial & venous ultrasound scanning, lymphatic function assessment, and ankle-brachial index calculation.
- Culturing and systemic antibiotics are indicated only in presence of signs and symptoms of infection. Antimicrobials are not recommended in only contaminated
- In case of atypical appearance, a biopsy must be performed to exclude malignancy, vasculitis or arterial sclerosis.
- Compression is the mainstay of ulcer healing and can be performed by proper bandage, graduated compression stocking and adjustable compression use, following expert prescription and application. In difficult healing cases, intermittent pneumatic compression can provide a valuable option
- Early restoration of superficial venous reflux is indicated in venous ulcer management.
- Advanced wound dressings might improve ulcer healing process, but no strong evidence is supporting one product over another.
- Skin grafting, Negative Pressure Therapy, Stem cells therapy can be valuable options in specific cases assessed by experts, but more scientific evidence is needed for supporting their use in ulcer healing.
- Ulcer recurrence remains frequent. Proper compression and management can reduce the risk of ulcer reappearance. A specialist follow up is needed.

Figure 7.—Public vein-lymphatic awareness evidence-based statements in layman's terms regarding venous ulcer.

from healing mean onset.²⁶⁴ The complexity and the multifactorial aspects of the severe venous hypertension require proper management not only before and during the wound healing process, but also and equally in the post-treatment phase, when compression, validated venous active drugs, physical exercise and life-style in general can become of paramount importance.²⁶⁵ Even in case of successful superficial venous reflux suppression, persistent ulceration has been reported from 2.3% at 2 years to 21.1% at 1 year. Repeated refluxing vein ablation led to a successful healing in 50% of cases, while 100% cases were solved by four-layer compression and 90% by compression and ablation of incompetent perforating veins. In case of ulcer recurrence it is fundamental to ascertain the absence of reflux in the superficial/deep/perforator systems. Postthrombotic and/or central obstructions hemodynamic consequences must also be excluded.²⁶⁶ Patient disease awareness and related education have a fundamental role in the everyday practice observation. Yet, further studies are needed to identify the evidence-based real impact of the patient engagement, focusing in particular on the patient reported outcomes and cost-effectiveness measures (Figure 7).²⁶⁷

Analyzed literature possible biases

Lack of patient follow-up in outpatient clinics and adherence to treatment after healing.

Suggested next research lines

Real world data registry.

Related statement in layman's term for public vein-lymphatic awareness

Ulcer recurrence remains frequent. Proper compression and management can reduce the risk of ulcer reappearance. A specialist follow-up is needed.

- a) Rosenburg M, Fagerström C, Tuvesson H, Lindqvist G. Daily life after healing of a venous leg ulcer: A lifeworld phenomenological study. Int J Qual Stud Health Well-being 2022;17:2054080.
- b) Qiu Y, Osadnik CR, Team V, Weller CD. Effects of physical activity as an adjunct treatment on healing outcomes and recurrence of venous leg ulcers: A scoping review. Wound Repair Regen 2022;30:172-85.
- c) Bernatchez SF, Eysaman-Walker J, Weir D. Venous Leg Ulcers: A Review of Published Assessment and Treatment Algorithms. Adv Wound Care (New Rochelle) 2022;11:28-41.

GIANESINI FAKE-NEWS-FREE PHLEBOLOGY COMMUNICATION

- d) Goldschmidt E, Schafer K, Lurie F. A systematic review on the treatment of nonhealing venous ulcers following successful elimination of superficial venous reflux. J Vasc Surg Venous Lymphat Disord 2021;9:1071-6.e1.
- e) Finlayson K, Wu ML, Edwards HE. Identifying risk factors and protective factors for venous leg ulcer recurrence using a theoretical approach: A longitudinal study. Int J Nurs Stud 2015;52:1042-51.

8. Venous active drugs

1. Certified and validated venous active drugs

Query used for the literature search

((venous insufficiency[MeSH Terms]) AND (active drug OR phlebotonic)) NOT (thrombo*[MeSH Terms]) NOT (ischemia)

Main findings

"Quackery" is a term indicating "promotion of products that do not work or have not been proven to work." The large diffusion of dietary supplements has exposed the public to the risk of false claims in terms of the related health benefit associated with different components assumption. Scientific organizations should be the first line of opposition toward such issue, promoting proper research and avoidance of confounding commercials. YAD could be defined as a group of natural or synthetic substances counteracting the inflammation and vessel dilation associated with venous reflux, leading to a potential clinical benefit, in an evidence-based context. Among the natural ones, four main categories can be identified:

- benzopyrones (alpha, such as coumarin and dicumarol, or gamma, also known as "flavonoids", such as miconized purified flavonoid fraction, diosmine, kaempferol, diosmetin, quercetin, rutin, rutosides, hesperidin, oxerutine);
 - glycosaminoglycans (sulodexide);
- saponins (such as escin, also known as horse-chestnut, ruscus, Centella asiatica);
 - other plant extracts:
- anthocyanosides: blueberry extract, protoescigenin, barringtogenol, cryptoescin;
- proanthocyanidins (maritime pine tree extract), grape seed extracts;
 - ginkgo biloba.

The natural or synthetic origin does not implicate differences in safety or efficacy. Among the main synthetic ones there are calcium dobesilate, benzarone and naftazone. The safety profile of these products has been documented as high, with mainly gastro-intestinal side effects. Insomnia, drowsiness and headaches have been reported as well, together with transient agranulocytosis (the latter for calcium dobesilate use). ²⁷⁰ Proper specialist customized prescription is of fundamental importance. Analysis of the available literature and guidelines pointed out the importance of not grouping the different drugs all together in a single recommendation category in order to avoid evidence-based findings "dilution". Indeed, different drugs demonstrated different clinical benefit by means of different scientific works. Also for this reason, a scientifically aware prescription and use must be promoted. ⁷

Analyzed literature possible biases

Lack of correlation between objective haemodynamic and quality of life parameters.

Suggested next research lines

- Evidence based data production on supplements.
- Quality of life and cost-effectiveness in VAD use.

Related statement in layman's term for public vein-lymphatic awareness

An excess of products in the market are claiming activities on the venous-lymphatic system that are not properly scientifically demonstrated. Relying on the available evidence and research as well as expert physicians advise is mandatory.

- a) Mansilha A, Gianesini S, Ulloa JH, Lobastov K, Wang J, Freitag A, *et al.* Pharmacological treatment for chronic venous disease: an umbrella review of systematic reviews. Int Angiol 2022;41:249-57.
- b) De Maeseneer MG, Kakkos SK, Aherne T, Baekgaard N, Black S, Blomgren L, *et al.* European Society for Vascular Surgery (ESVS) 2022 Clinical Practice Guidelines on the Management of Chronic Venous Disease of the Lower Limbs. Eur J Vasc Endovasc Surg 2022;63:184-267.
- c) Pompilio G, Nicolaides A, Kakkos SK, Integlia D. Systematic literature review and network Meta-analysis of sulodexide and other drugs in chronic venous disease. Phlebology. 2021;36:695-709.
- d) Martinez-Zapata MJ, Vernooij RW, Stein AT, Moreno RM, Vargas E, *et al.* Phlebotonics for venous insufficiency. Cochrane Database Syst Rev 2020;11: CD003229.

to the Article.

COPYRIGHT[©] 2023 EDIZIONI MINERVA MEDICA

GIANESINI FAKE-NEWS-FREE PHLEBOLOGY COMMUNICATION

2. MPFF evidence-based use in chronic venous disease management

Query used for the literature search

(micronized purified flavonoid fraction) OR (diosmin [MeSH Terms])

Main findings

MPFF consists of diosmin 90% and 10% of an additional flavonoid fraction (i.e., diosmetin, hesperidin, linarin, isorhoifolin). The micronization is a method to reduce the particles diameter with the aim of improving intestinal absorption. MPFF has been the most investigated VAD currently on the market and it is positioned as the most recommended in several international guidelines.⁷ It shows an anti-inflammatory mechanism of action, including endothelial phenotype expression modification with reduction of capillary permeability and leukocyte adhesion.²⁷⁰ Clinically, MPFF demonstrated its efficacy in chronic venous disease signs and symptoms management in all the disease stages. In particular, it showed control of CVD related pain, heaviness, swelling, functional discomfort, cramps, paresthesia, burning, pruritus, redness, skin changes and edema. Its use was also associated with an improvement in the patient quality of life. Recent data confirmed its potentials also in post-venous procedural pain relief, hematoma and hyperpigmentation reduction, CVD related symptoms improvement. MPFF demonstrated to facilitate healing of venous leg ulcers.²⁷¹ Preliminary data also suggest its potentials in pelvic venous reflux associated symptoms management. 168 The above-mentioned results refer specifically to MPFF use. Further studies are needed to properly compare MPFF versus non-micronized diosmin, as well as the role of eventual prescription variations in terms of dosages and timing. Caution must be used in the comparison of different VAD effects on CVD patients, avoiding grouping different trials with different quality of evidence together. Properly conducted randomized comparative trials and meta-analysis should be taken into consideration before proceeding with guidelines or consensus document recommendations. It must be strongly emphasized that the results of the MPFF studies should not be directly extrapolated to the non-micronized diosmin group which is currently available in many countries in the form of drugs or dietary supplements. The evidence about these molecules (non-micronised diosmin) remains limited.

Analyzed literature possible biases

Lack of correlations between hemodynamic and quality of life outcomes.

Suggested next research lines

Timing and dosage protocols and related clinical and costeffectiveness.

Related statement in layman's term for public vein-lymphatic awareness

Micronized purified flavonoid fraction (MPFF) demonstrated to be potentially beneficial in all chronic venous disease clinical classes, improving several signs and symptoms.

Suggested pertinent extra readings

- a) Gerges SH, Wahdan SA, Elsherbiny DA, El-Demerdash E. Pharmacology of Diosmin, a Citrus Flavone Glycoside: An Updated Review. Eur J Drug Metab Pharmacokinet 2022;47:1-18.
- b) Cazaubon M, Benigni JP, Steinbruch M, Jabbour V, Gouhier-Kodas C. Is There a Difference in the Clinical Efficacy of Diosmin and Micronized Purified Flavonoid Fraction for the Treatment of Chronic Venous Disorders? Review of Available Evidence. Vasc Health Risk Manag 2021;17:591-600.
- c) Lurie F. Advanced Stages of Chronic Venous Disease: Evolution of Surgical Techniques and Advantages of Associated Medical Treatment. Adv Ther 2020;37(Suppl 1):6-12.
- d) Mansilha A. Early Stages of Chronic Venous Disease: Medical Treatment Alone or in Addition to Endovenous Treatments. Adv Ther 2020;37(Suppl 1):13-8.

3. Sulodexide evidence-based use in chronic venous disease management

Query used for the literature search

(sulodexide) AND ((vein) OR (venous))

Main findings

Sulodexide is a drug made by a fast-moving heparin fraction and by a dermatan sulphate fraction. It demonstrated an anti-inflammatory effect providing endothelium protection and permeability regulation, coagulation balance and vasal tone action. Clinical trials demonstrate its potential benefits in peripheral arterial disease, diabetic nephropathy and retinopathy, post-myocardial infarction, recurrent deep venous thrombosis, post-thrombotic syndrome and CVD. A recent review on sulodexide demonstrated its capability to decrease the intensity of pain, cramps, heaviness, oedema, together with a reduction in inflammatory mediators in patients with CVD.²⁷² Another literature revision concluded the drug is at least

GIANESINI FAKE-NEWS-FREE PHLEBOLOGY COMMUNICATION

as effective as pentoxifylline and MPFF in venous ulcer healing. Randomized comparative and head-to-head studies are needed to provide solid recommendations all along the CVD spectrum.²⁷³ Sulodexide demonstrated to reduce the risk of unprovoked venous thromboembolism recurrence, with no increase in bleeding risk. Future studies are needed to assess the value of the drug in the periprocedural thromboprophylaxis context.³⁵ Preliminary data showed the possibility of reducing post-sclerotherapy pigmentation following the use of sulodexide.²⁷⁴ This drug vasculoprotective action was shown also in COVID induced endotheliopathy, leading to a reduced need of hospital admission and oxygen administration. Patients undergoing sulodexide treatment showed no differences in thrombo-embolic events, major bleeding or mortality. 275

Analyzed literature possible biases

Head-to-head studies on sulodexide impact on CVD signs and symptoms.

Suggested next research lines

- Sulodexide features in venous periprocedural thromboprophylaxis.
 - RCT on CVD related signs and symptoms.

Related statement in layman's term for public vein-lymphatic awareness

Sulodexide demonstrated to significantly control chronic venous disease signs and symptoms, to favor venous ulcer healing, to reduce the risk of thrombotic recurrence in specific context, to potentially reduce the impact of COVID-induced inflammation.

Suggested pertinent extra readings

- a) Asiimwe IG, Pushpakom SP, Turner RM, Kolamunnage-Dona R, Jorgensen AL, Pirmohamed M. Cardiovascular drugs and COVID-19 clinical outcomes: a systematic review and meta-analysis of randomized controlled trials. Br J Clin Pharmacol 2022;88:3577-99.
- b) Kitchens BP, Snyder RJ, Cuffy CA. A Literature Review of Pharmacological Agents to Improve Venous Leg Ulcer Healing. Wounds 2020;32:195-207.
- c) Bignamini AA, Matuška J. Sulodexide for the Symptoms and Signs of Chronic Venous Disease: A Systematic Review and Meta-analysis. Adv Ther 2020;37:1013-33.
- d) Gianesini S, Onida S, Obi A, Baccellieri D, Bissacco D, Borsuk D, *et al.* Global guidelines trends and controversies in lower limb venous and lymphatic disease. Phlebology 2019;34:4-66.

• e) Andreozzi GM, Bignamini AA, Davì G, Palareti G, Matuška J, Holý M, *et al.*; SURVET Study Investigators. Sulodexide for the Prevention of Recurrent Venous Thromboembolism: The Sulodexide in Secondary Prevention of Recurrent Deep Vein Thrombosis (SURVET) Study. Circulation 2015;132:1891-7.

4. Ruscus evidence-based use in chronic venous disease management

Query used for the literature search

(ruscus) OR (cyclo 3)

Main findings

Ruscus aculeatus extract contains saponins, flavonoids, sterols, tyramine, cumarine, triterpenes and benzofurane. Ruscus extract can be used alone or in combination with other molecules including the flavonoid HMC and ascorbic acid. Ruscus extract possess venotonic activity related to the direct activation of $\alpha 1$ - and $\alpha 2$ adrenergic receptors located in the smooth muscle cells as well as an indirect effect via the noradrenalin release. In the lab studies an increase of the lymphatic tone was also documented. Among other important proprieties of ruscus extract, the microcirculation protection (including, endothelial cell protection, inhibition of their activation and endothelial layer permeability decrease), as well as inflammation reduction should also be mentioned. As documented in the recent studies the anti-inflammatory and protective effects of ruscus on the capillaries are, at least in part, mediated *via* muscarinic receptors. HMC used in the combined drugs containing ruscus extract potentially lowers the capillary filtration rate and has venoconstrictive properties (additive to ruscus own proprieties).²⁷⁶ According to the systemic review and meta-analysis of 10 RCTs ruscus extract in combination with HMC and vitamin C shows significant efficacy on CVD symptom improvement, including pain, heaviness, fatigue, feeling of swelling, cramps, itching and paresthesia. Regarding objective assessment of leg oedema, ruscus significantly reduced ankle circumference as well as foot volume compared with placebo.²⁷⁷ Ruscus extract + HMC + ascorbic acid was positioned among the drugs with high level of evidence in regard to the CVD symptoms reduction as well as leg swelling decrease. ²⁷⁸ Despite the successful use of ruscus treatment in the patients with various advancing stages of CVD, in the range from C0s to C4, there is lack of high quality evidence on the clinical efficacy of ruscus and ruscus containing drugs in VLU healing.279

Analyzed literature possible biases

- Heterogenicyty of the studies performed with ruscus extract only as well as with ruscus in combination with HMC and vitamin C.
- Limited data compared to MPFF use through all the CVD spectrum.

Suggested next research lines

- · Timing and dosage protocols in early and advanced
- Head-to-head comparison with the most validated

Related statement in layman's term for public vein-lymphatic awareness

Ruscus aculeatus demonstrated to be potentially beneficial in chronic venous disease related symptoms improvement as well as in chronic venous disease oedema treatment. More evidence is needed to position it as the most recommended drug.

Suggested pertinent extra readings

- a) de Almeida Cyrino FZ, Balthazar DS, Sicuro FL, Bouskela E. Effects of venotonic drugs on the microcirculation: Comparison between Ruscus extract and micronized diosmine1. Clin Hemorheol Microcirc 2018;68:371-82.
- b) Carpentier P, Allaert FA, Chudek J, Mosti G. Phlebotonic and compression stocking therapy in venous edema management: an overview of recent advances with a focus on Cyclo 3 Fort® and progressive compression stockings. Womens Health (Lond) 2013;9:325-33.
- c) Jawien A, Bouskela E, Allaert FA, Nicolaïdes AN. The place of Ruscus extract, hesperidin methyl chalcone, and vitamin C in the management of chronic venous disease. Int Angiol 2017;36:31-41.
- d) Rauly-Lestienne I, Heusler P, Cussac D, Lantoine-Adam F, de Almeida Cyrino FZ, Bouskela E. Contribution of muscarinic receptors to in vitro and in vivo effects of Ruscus extract. Microvasc Res 2017;114:1-11.

5. Rutosides evidence-based use in chronic venous disease management

Query used for the literature search

(rutosides) AND ((vein) OR (venous))

Main findings

Article. The use of all or any part of the Article for any Commercial Use is not permitted. The creation of derivative works from the Article is not overlay, obscure, block, or change any copyright notices or terms of use which the Publisher may post on the Article. It is not permitted to for

or systematical to the Article. T

post on the Article. It is not permitted to

Rutosides are derived from horse chestnut whose active component is escin. Escin demonstrated an anti-proteo-

lytic activity on the capillary wall, leading to a fluid leakage counteraction. Its effect demonstrated to reduce pain, heaviness, cramps and swelling sensation. Methodology biases related to the homogeneity of the study population, lack of blinding and different confounders.²⁷³ Rutosides benefit on ulcer healing has recently been questioned by a dedicated revision of the literature.²⁸⁰ Some data suggest a potential short-term benefit of Rutosides in post-thrombotic syndrome symptoms, but a dedicated Cochrane analysis highlighted the need of proper data collection before recommending this drug use in the symptomatology prevention context. The analysis provided no evidence to support the use of rutosides also in the treatment of post-thrombotic syndrome.²⁸¹ A 2020 Cochrane meta-analysis included 28 studies on Rutosides concluding that rutosides probably improve oedema, volume of the leg and pain. Very limited action was demonstrated in ankle perimeter reduction and ulcer healing. Very low evidence support its use for reducing heaviness, cramps, itching, and paraesthesia.282

Analyzed literature possible biases

Lack of homogenous study populations and blind assessment. Several confounders, including BMI.

Suggested next research lines

Properly conducted head-to-head evaluations.

Related statement in layman's term for public vein-lymphatic awareness

Rutosides demonstrated to potentially reduce swelling and pain. Some studies suggest it can reduce symptoms after a deep venous thrombosis, but there is no high-quality evidence suggesting its use for post-thrombotic syndrome prevention.

- a) Pikovsky O, Rabinovich A. Prevention and treatment of the post-thrombotic Syndrome. Thromb Res 2018;164:116-24.
- b) Yildiz CE, Conkbayir C, Huseynov E, Sayin OA, Tok O, Kaynak G, et al. The efficiency of O-(betahydroxyethyl)-rutosides in reducing the incidence of superficial venous insufficiency in patients with calf muscle pump dysfunction. Phlebology 2017;32:179-84.
- c) Belczak SQ, Sincos IR, Campos W, Beserra J, Nering G, Aun R. Veno-active drugs for chronic venous disease: A randomized, double-blind, placebo-controlled paralleldesign trial. Phlebology 2014;29:454-60.

GIANESINI

FAKE-NEWS-FREE PHLEBOLOGY COMMUNICATION

6. Calcium dobesilate evidence-based use in chronic venous disease management

Query used for the literature search

(calcium dobesilate) AND ((vein) OR (venous))

Main findings

Calcium dobesilate (2,5-dihydroxy-benzenesulfonate) is a synthetic drug providing anti-inflammatory, anti-thrombotic and anti-oxidative effects. It reduces capillary hyperpermeability and blood viscosity and it inhibits platelet aggregation. Laboratory data showed an increase in nitric oxide synthase and a decrease in prostaglandin release.²⁸³ Clinically, it demonstrated a potential benefit in the control of edema, swelling, restless leg and pain in CVD patients. Nevertheless, Martinez-Zapata et al. showed no significant improvements using calcium dobesilate compared to placebo in CVD related edema, symptoms, or quality of life.²⁷⁰ A hypothesis has been made by Ciapponi *et al*. on a preferential role of calcium dobesilate in the most advanced stages, but an evidence-based confirmation is still lacking.²⁸⁴ Cases of transient agranulocytosis were reported following the use of calcium dobesilate, but a recent Cochrane revision did not identify a significant risk of it, showing just gastrointestinal events as possible side effects 280

Analyzed literature possible biases

Heterogenous study populations.

Suggested next research lines

- Head to head comparison with other venous active drugs.
- Safety studies needed on the wide populations to estimate the risk of agranulocytosis.

Related statement in layman's term for public vein-lymphatic awareness

Calcium Dobesilate demonstrated to potentially reduce venous incompetence related swelling, edema and pain, but more evidence is needed.

Suggested pertinent extra readings

- a) Martinez-Zapata MJ, Vernooij RW, Simancas-Racines D, Stein AT, Moreno RM, Vargas E, *et al.* Phlebotonics for venous insufficiency. Cochrane Database Syst Rev 2020;11:CD003229.
- b) Rabe E, Ballarini S, Lehr L; Doxium EDX09/01 Study Group. A randomized, double-blind, placebo-controlled, clinical study on the efficacy and safety of calcium

dobesilate in the treatment of chronic venous insufficiency. Phlebology 2016;31:264-74.

- c) Martinez-Zapata MJ, Moreno RM, Gich I, Urrútia G, Bonfill X; Chronic Venous Insufficiency Study Group. A randomized, double-blind multicentre clinical trial comparing the efficacy of calcium dobesilate with placebo in the treatment of chronic venous disease. Eur J Vasc Endovasc Surg 2008;35:358-65.
- d) Ciapponi A, Laffaire E, Roqué M. Calcium dobesilate for chronic venous insufficiency: a systematic review. Angiology 2004:55:147-54.

7. Pentoxifylline evidence-based use in chronic venous disease management

Query used for the literature search

(pentoxiflylline) AND ((vein) OR (venous))

Main findings

Pentoxifylline is a xanthine derivative drug prescribed for arterial claudication, venous ulceration and sever alcoholic hepatitis. Its actions include reduction of blood viscosity by erythrocyte aggregation and fibrinolysis stimulation. It also demonstrated to improve leukocyte deformability and chemotaxis, while inhibiting neutrophil degranulation and endothelial leukocyte adhesion. Pentoxifylline can lower the production of inflammatory cytokines. ²⁸⁵ A recent meta-analysis identified a total of 13 randomized clinical trials reporting how, compared with placebo, pentoxifylline significantly improved the ulcer healing rate (RR=1.59, 95% CI: 1.22 to 2.07, P<0.001) and the improvement rate (RR=2.36, 95% CI: 1.31 to 4.24, P=0.004). Pentoxifylline also shortened mean duration of complete wound healing (P=0.007) and reduced ulcer size (P=0.02). Among the side effects, it increased the incidence of gastrointestinal disturbances (RR=2.29, 95% CI: 1.04 to 5.03, P=0.04).²⁸⁶ In another systematic review assessing pentoxifylline outcomes, sulodexide resulted not inferior to pentoxyfilline.²⁷³ More evidence is needed to provide high-certainty recommendations. Large-scale, welldesigned randomized clinical trials are warranted.

Analyzed literature possible biases

Not complicated ulcers are usually included in the studies.

Suggested next research lines

Large-scale, well-designed randomized clinical trials.

Related statement in layman's term for public vein-lymphatic awareness

Pentoxifylline can be used in venous ulcer management. International guidelines are not univocal in its indication: the drug use must follow proper evaluation of the expert Suggested pertinent extra readings physician.

Suggested pertinent extra readings

- a) Chaitidis N, Kokkinidis DG, Papadopoulou Z, Hasemaki N, Attaran R, Bakoviannis C, et al. Management of Post-thrombotic Syndrome: A Comprehensive Review. Curr Pharm Des 2022:28:550-9.
- b) Bonkemeyer Millan S, Gan R, Townsend PE. Venous Ulcers: Diagnosis and Treatment. Am Fam Physician 2019;100:298-305.
- c) Ahmadi M, Khalili H. Potential benefits of pentoxifylline on wound healing. Expert Rev Clin Pharmacol 2016:9:129-42.
- d) Pascarella L, Shortell CK. Medical management of venous ulcers. Semin Vasc Surg 2015;28:21-8.

8. Topical creams evidence-based use in chronic venous disease management

Query used for the literature search

(topical) AND (vein)

Main findings

rame or use framing techniques

any part of the Article for any Commercial Use is not permitted. The creation of derivative works from the Article is not , or change any copyright notices or terms of use which the Publisher may post on the Article. It is not permitted to f

The use of all or

to the Article.

overlay, obscure,

The market is populated by not properly validated topical products claiming venous and/or lymphatic effects despite the lack of specific evidence-based supporting literature.²⁸⁷ The analysis of the topical products for wound care is reported in the ulcer section of this document. A 2014 review supported the use of topical maritime pine bark extract for venous insufficiency symptoms, yet in the 2020 Cochrane revision no topical products met the criteria for inclusion in the 2020 Cochrane revision on the topic.²⁸² Another 2020 Cochrane revision highlighted the absence of validated topicals for the management of superficial venous thrombosis induced inflammation.²¹⁸

Analyzed literature possible biases

Lack of properly designed studies.

Suggested next research lines

Randomized comparative trial on homogenous population, assessing objective outcomes.

Related statement in layman's term for public vein-lymphatic

Topical cream can bring an empirical benefit in venous and/or lymphatic symptoms/signs management, but the scientific literature is lacking strong evidence. An expert physician indication to the right product is mandatory.

- a) Shaydakov ME, Ting W, Sadek M, Aziz F, Diaz JA, Raffetto JD, et al.; American Venous Forum Research Committee. Review of the current evidence for topical treatment for venous leg ulcers. J Vasc SurgVenous Lymphat Disord 2022:10:241-7.
- b) Woo K, Dowsett C, Costa B, Ebohon S, Woodmansey EJ, Malone M. Efficacy of topical cadexomer iodine treatment in chronic wounds: Systematic review and meta-analysis of comparative clinical trials. Int Wound J 2021;18:586-97.
- c) O'Meara S, Richardson R, Lipsky BA. Topical and systemic antimicrobial therapy for venous leg ulcers. JAMA 2014:25:2534-5.

9. Medical honey evidence-based use in chronic venous disease management

Query used for the literature search

(honey) AND ((vein) OR (ulcer))

Main findings

Honey natural medical properties have been considered valuable in wound healing since the Sumerian times, 2000 years before Christ.²⁸⁸ Honey contains different sugars (fructose, glucose, sucrose and various di and tri-saccharides) and active compounds such as flavonoids, phenolic acid, vitamins, organic acids and enzymes involved in wound healing and anti-oxidant activities. Fibroblasts activity and collagen deposition found to be promoted by honey aminoacids. Its viscosity counteracts the bacteria wound infiltration. Its high sugar content creates an osmotic gradient that stimulates the drainage of the accumulate fluids around the ulcer, while offering an energy source for the cellular components involved in tissue restoration. Moreover, tissue oxygenation is favored by the honey low pH of honey. Honey stimulates the production of hydrogen peroxide resulting in an antimicrobial activity as well as in a release of vascular endothelial growth factor.²⁸⁹ Honey properties can vary significantly based on the different types of it. Identifying the proper product is therefore mandatory. Defining the standards of the validated medical honey is fundamental in order to avoid use of not properly certified products.²⁹⁰ Two trials reported a potential benefit in honey use for venous ulcer healing, but a related Cochrane report pointed out the fragility of the data, requesting further investigations before coming to solid recommendation.²⁹¹ Making a final conclusion on honey role as topical treatment for improving wound

GIANESINI FAKE-NEWS-FREE PHLEBOLOGY COMMUNICATION

healing is challenging because of the heterogenous nature of both products and study populations. Honey seems to favor healing in partial thickness burns more quickly than conventional treatment and infected post-operative wounds. Nevertheless, more studies are needed before a recommendation can be made.

Analyzed literature possible biases

Different types of honey and heterogenous study popula-

Suggested next research lines

- Specific honey types head to head comparison.
- · Well designed and conducted RCT trials on VLU

Related statement in layman's term for public vein-lymphatic

Specific topicals containing medical honey demonstrated to be useful in partial thickness burns and infected postoperative wounds, while no robust evidence support their use in other type of lesions at the current moment.

Suggested pertinent extra readings

- a) Tashkandi H. Honey in wound healing: An updated review. Open Life Sci 2021;16:1091-100.
- b) Prasathkumar M, Sadhasivam S. Chitosan/Hyaluronic acid/Alginate and an assorted polymers loaded with honey, plant, and marine compounds for progressive wound healing-Know-how. Int J Biol Macromol 2021;186:656-85.
- c) Zhang F, Chen Z, Su F, Zhang T. Comparison of topical honey and povidone iodine-based dressings for wound healing: a systematic review and meta-analysis. J Wound Care 2021;30(Sup4):28-36.
- d) Gethin G, Cowman S. Bacteriological changes in sloughy venous leg ulcers treated with manuka honey or hydrogel: an RCT. J Wound Care 2008;17:241-7.

10. Supplement or dietary derived products meaning in chronic venous disease management

Query used for the literature search

("venous insufficiency" [MeSH Terms]) AND (diet OR supplement)

Main findings

cover.

A recent publication demonstrated the urgency of false claims counteraction related to supplements. More than 80% of the function claims included in the analyzed advertisements are not authorized by the European Food Safety Authority, while more than 20% of disease claims are not allowed by United Europe regulation. More than 70% of analyzed substances are illicit in the case of reduction of disease risk claims.²⁹² An alarming 2012 publication already pointed out how only 12% of the available products were certified by an independent scientific agency, therefore exposing the consumers to the risk of not properly validated over-the-counter dietary supplements. The issue is of particular concern considering over 50% of the general population has been reported to use these products.²⁹³ Back in 2006 a revision of the literature pointed out the absence of evidence for the benefit of supplements in the prevention of cardiovascular disease. ²⁹⁴ A more recent revision on the general effect of nutrients with antioxidant properties on chronic ulcer healing reported a potential benefit of Omega-3 fatty acids, magnesium, zinc, vitamins A, C, D, and resveratrol along with probiotics. The benefit is more evident in the cases showing an initial deficiency of the related nutrient. Nevertheless, up to the authors knowledge, no solid evidence-based data support a recommendation on the use of dietary supplements in venous disease patients and further properly conducted investigations are needed.²⁹⁵

Analyzed literature possible biases

- Lack of objective measures in homogeneous study populations.
- In many countries several natural flavonoids are registered under the name of dietary suplements to facilitate the registration proces, with no need of the confirmation of their activity and efficacy in proposed doses and administration.

Suggested next research lines

- Randomized comparative trials on different supplements use, assessing objective outcomes in homogenous study populations.
- Medical societies discussion with the national and international regulatory institutions for proper validation of venous active drugs and counteraction of not eviedncebased claims for supplements and topicals.

Related statement in layman's term for public vein-lymphatic awareness

Up to the knowledge of this experts panel, no supplement or dietary derived has demonstrated to significantly improve venous and or lymphatic function in a significant way.

is document is protected by international copyright laws. No additional reproduction is authorized. It is permitted for personal use to download and save only one file and print only one copy of this Article. It is not permitted to distribute the electronic copy of the article through online internet and/or intranet file sharing systems, electronic mailing or any other means which may allow access The production of reprints for personal or commercial from the Article is not The creation of derivative works part of the Article for any Commercial Use is not permitted. the Article.

Suggested pertinent extra readings

- a) McDaniel JC. Dietary supplement use by older adults with chronic venous leg ulcers. Wound Repair Regen 2020;28:561-72.
- b) Kulprachakarn K, Abkom P, Pongtam O, Ounjaijean S, Thongkham P, Saengyo S, *et al.* Higher Level of Chicken Consumption Associated With Less Severe Venous Disease. Int J Low Extrem Wounds 2017;16:251-4.
- c) Lees JS, Chapman FA, Witham MD, Jardine AG, Mark PB. Vitamin K status, supplementationand vascular disease: a systematic review and meta-analysis. Heart 2019:105:938-45.
- d) Cancio A, Eliason MJ, Mercer J, Tran T, Deuster PA, Stephens MB. Third-party certification of dietary supplements: prevalence and concerns. Mil Med 2012:177:1460-3.

11. Dosing and timing of validated venous active drugs treatments

Query used for the literature search

("venous insufficiency/drug therapy" [MeSH Terms])
AND (dose OR duration)

Main findings

Validated VAD demonstrated significant efficacy in CVD signs and symptoms management. The different mechanism of action of the different VAD makes a uniformed posology and prescription timing impossible. Yet, even for the same drug, evidence-based indications on dose adjustments, for example based on hemodynamics and/ or personal characteristics such as the patient weight, are lacking. At the same time, the duration of the treatment is usually suggested for some months, but without clear specifics, ranging from 1 to 24 months. Preliminary data showed the potential benefit of a dose adjustment of only some drugs. MPFF demonstrated a benefit in doubling the dose in case of pelvic venous disorders. This approach led to a better pain and blood pooling control compared to the single dose approach.²⁹⁶ MPFF dose-dependent effect was reported already back in 1987, but in an article written in French.²⁹⁷ In 1993, Sulodexide in increasing dosages was already successfully associated with an improvement of the venous hypertension related symptoms and signs, including leg oedema.²⁹⁸ No significant benefits were reported in increasing Rutosides dose for CVD treatment.²⁹⁹ Similarly, in a 2004 review, no significant differences were identified in 1000 mg vs. 1500 mg per day of calcium Dobesilate use for CVD management.300 Pentoxifylline showed a benefit in some CVD symptoms and in

8. DRUGS for VENOUS DISEASE

Leg venous and lymphatic drainage impairment is as common as misinformation on related pills and topicals unfortunately is.
False claims can confer properties to substances not validated by scientific data. Evidence-based content is reported below and at this website: www.vwinfoundation.com/fake-news-free-project/

DRUGS FOR VENOUS DISEASE

- An excess of products in the market are claiming activities on the venous-lymphatic system that are not properly scientifically demonstrated. Relying on the available evidence and research as well as expert physicians advise is mandatory.
- Micronized Purified Flavonoid Fraction (MPFF) demonstrated to be potentially beneficial in all chronic venous disease clinical classes, improving several signs and symptoms.
- symptoms.

 3. Sulodexide demonstrated to significantly control chronic venous disease signs and symptoms, to favor venous ulcer healing, to reduce the risk of thrombotic recurrence in symptoms, to reduce the risk of thrombotic recurrence in the result of - specific context, to potentially reduce the impact of COVID-induced inflammation.

 4. Ruscus aculeatus demonstrated to be potentially beneficial in chronic venous disease related symptoms and edema improvement. More evidence is needed to position it as the most recommended drug.
- Rutosides demonstrated to potentially reduce swelling and pain. Some studies suggest it can reduce symptoms after a deep venous thrombosis, but there is no high-quality evidence suggesting its use for post-thrombotic syndrome prevention.
- Calcium Dobesilate demonstrated to potentially reduce venous incompetence related swelling, edema and pain, but more evidence is needed.
- Pentoxifylline can be used in venous ulcer management. International guidelines are not univocal in its indication: the drug use must follow proper evaluation of the expert physician.
- Topical cream can bring an empirical benefit in venous and/or lymphatic symptoms/signs management, but the scientific literature is lacking strong evidence. An expert physician indication to the right product is mandatory.
- Specific topicals containing medical honey demonstrated to be useful in partial
 thickness burns and infected post-operative wounds, while no robust evidence support
 their use in other type of lesions at the current moment.
- Up to the knowledge of this experts panel, no supplement or dietary derived has demonstrated to significantly improve venous and or lymphatic function in a significant way.
- The duration protocol of the above report substances intake must follow the single case prescription of the expert physician, taking into account the drug registration documents.

Figure 8.—Public vein-lymphatic awareness evidence-based statements in layman's terms regarding venous active drugs.

venous wound healing, but with no significant differences between 1000 vs. 1500 mg dosage for ulcer healing.³⁰¹ Further adequately powered trials are needed to assess the eventually needed adjustments of dosing and prescription timing of the different venous active drugs (Figure 8).

Analyzed literature possible biases

Lack of homogenous outcome measure and heterogenous study populations.

Suggested next research lines

Comparison of different dosage and prescription timing regimens.

Related statement in layman's term for public vein-lymphatic awareness

The duration protocol of the above report substances intake must follow the single case prescription of the expert

GIANESINI FAKE-NEWS-FREE PHLEBOLOGY COMMUNICATION

physician, taking into account the drug registration documents

Suggested pertinent extra readings

- a) Kirienko A, Radak D. Clinical acceptability study of once-daily *versus* twice-daily micronized purified flavonoid fraction in patients with symptomatic chronic venous disease: a randomized controlled trial. Int Angiol 2016;35:399-405.
- b) Andreozzi GM, Bignamini AA, Davì G, Palareti G, Matuška J, Holý M, *et al.*; SURVET Study Investigators. Sulodexide for the Prevention of Recurrent Venous Thromboembolism: The Sulodexide in Secondary Prevention of Recurrent Deep Vein Thrombosis (SURVET) Study: A Multicenter, Randomized, Double-Blind, Placebo-Controlled Trial. Circulation 2015;132:1891-7.

9. Graduated compression

1. Compression stockings certification requirements

Query used for the literature search

(compression stockings) AND (classification)

Main findings

Graduated compression stockings represent a pivotal tool for venous-lymphatic disease management. Their prescription requires appropriate knowledge by the health professional indicating them, as well as by the patient who must understand why proper use and compliance is crucial. The prescribers and users must also be extremely careful in not being victims of the many not certified products claiming effects that have not been demonstrated.³⁰² Currently, there are several compression hosiery classification systems. The most common one is the RAL-GZG (the German Institute for Quality Assurance and Certification) which is used for certification. The two remaining ones include the CEN (The European Committee for Standardization) classification and the simplified ICC (International Compression Club) classification. In all classifications a pressure range (in mmHg) exerted by the product at the ankle level assessed has been proposed as a more uniform criterion. 303, 304 The medical compression stocking is considered as a medical device, therefore it must demonstrate specific characteristics, including CE mark or FDA approval in the related countries. The FDA considers compression stockings as a class I device exempt from FDA 510k pre-market notification requirements. An official independent certification institute for graduated compression stockings is missing in USA up to our knowledge (FDA product classification https://www.accessdata.fda.gov).

Wherever present, the certification test includes the safety of the used material and the pressure course. Other supplementary tests investigate possible changes in compression behavior during rest phases as well as the wearout of the product. The certification must assess also the microclimate between the skin and the stocking, as well as the presence of eventual harmful substances and the odor management. The fit of the product is measured to verify the adaptation to the different leg sizes. In case nanomaterials, silver additives, pharmaceutical are used, a higher classification and testing is needed and the product can become class IIa, IIb, III according to the Medical Device Regulation, based also on the associated risk. Increasing awareness on the certification and regulatory aspects is of paramount importance for avoiding ineffective inappropriate products use and to maximize the benefits an appropriate compression demonstrated to bring.

Analyzed literature possible biases

Paucity of performance comparisons among the different certification systems.

Suggested next research lines

Registry on certified vs. not certified products.

Related statement in layman's term for public vein-lymphatic awareness

Compression graduated stocking must be certified, report the exerted pressure in millimetres of mercury and be indicated by an expert health-professional.

- a) Office of the Surgeon General (OSG). Confronting Health Misinformation: The U.S. Surgeon General's Advisory on Building a Healthy Information Environment [Internet]. Washington (DC): US Department of Health and Human Services; 2021.
- b) Knight Nee Shingler SL, Robertson L, Stewart M. Graduated compression stockings for the initial treatment of varicose veins in people without venous ulceration. Cochrane Database Syst Rev 2021;7:CD008819.
- c) Dissemond J, Assenheimer B, Bültemann A, Gerber V, Gretener S, Kohler-von Siebenthal E, *et al.* Compression therapy in patients with venous leg ulcers. J Dtsch Dermatol Ges 2016;14:1072-87.
- d) Anderson I. Optimising concordance with compression hosiery in the community setting. Br J Community Nurs 2015;20:67-72.

GIANESINI

FAKE-NEWS-FREE PHLEBOLOGY COMMUNICATION

2. Compression compliance optimization

Query used for the literature search

(graduated compression) AND (compliance)

Main findings

Graduated compression stockings are a main pillar in lower limb venous and lymphatic disease management, yet the general misconception of their being not easily tolerable by the patient hampers their potential use benefit. The major reasons for lack of patient compliance were identified as related to wrong prescription, including lack of final user education on the topic.305 According to a recent literature revision, less than two thirds of patients affected by chronic venous disease or deep venous thrombosis are compliant to graduated compression. Lower pressure doses were associated with a better compliance, nevertheless proper data collection on compliance assessment is missing.306 A 2020 publication on the topic demonstrated four main themes and nine subthemes related to the reasons for non-compliance with graduated compression stockings for lower limb varicose veins. The lack of proper health and non-health professionals education was confirmed as a main justification of the phenomenon. Sociopsychological factors related to the use of graduated compression stockings were also identified.³⁰⁷ Moreover, training of prescribers was demonstrated to be an important factor in influencing the knowledge, the attitude, and the good practice toward the correct use of graduated elastic compression.³⁰⁸ The involved prescribers should dedicate time and commitment to educate their patients on the topic, considering that a direct association between the knowledge and the patient attitude was demonstrated as well.³⁰⁹

Analyzed literature possible biases

Heterogeneous compliance assessment modalities.

Suggested next research lines

Real world data on compliance measure by homogenous objective parameters.

Related statement in layman's term for public vein-lymphatic awareness

If properly prescribed and applied, compression stockings are highly tolerable. Specific devices can help donning and doffing them.

Suggested pertinent extra readings

a) Knight Nee Shingler SL, Robertson L, Stewart M. Graduated compression stockings for the initial treatment

of varicose veins in people without venous ulceration. Cochrane Database Syst Rev 2021;7:CD008819.

- b) Jin YH, Wang GH, Sun YR, Li Q, Zhao C, Li G, *et al.* A critical appraisal of the methodology and quality of evidence of systematic reviews and meta-analyses of traditional Chinese medical nursing interventions: a systematic review of reviews. BMJ Open 2016;6:e011514.
- c) Wade R, Paton F, Woolacott N. Systematic review of patient preference and adherence to the correct use of graduated compression stockings to prevent deep vein thrombosis in surgical patients. J Adv Nurs 2017;73:336-48.
- d) Craigie S, Tsui JF, Agarwal A, Sandset PM, Guyatt GH, Tikkinen KA. Adherence to mechanical thromboprophylaxis after surgery: A systematic review and meta-analysis. Thromb Res 2015;136:723-6.

3. Compression prescription education requirements

Query used for the literature search

(graduated compression) AND (prescription)

Main findings

Better and repeated recommendations by the practitioner result in an increase in compliance by 33% of patients.³⁰⁹ Nevertheless, it is not clear what professional figure is allowed to prescribe medical stockings, if any.³¹⁰ Despite the risk/benefit ratio in graduated compression stockings use is greatly in favor of the benefit, side effects could be triggered in case of wrong indication. Scientific societies and institutions should clarify the requirements for both prescription and prescribers eventual educational background.

Analyzed literature possible biases

Lack of clarity on national and international certification and regulatory requirements for graduated compression stockings prescription.

Suggested next research lines

Certification and regulatory evaluation on prescription needs for medical graduated compression stockings.

Related statement in layman's term for public vein-lymphatic awareness

An expert health professional must educate the user of graduated compression stocking on why should them use it and how to use them at best.

Suggested pertinent extra readings

a) Bar L, Brandis S, Marks D. Improving Adherence to Wearing Compression Stockings for Chronic Venous

GIANESINI FAKE-NEWS-FREE PHLEBOLOGY COMMUNICATION

Insufficiency and Venous Leg Ulcers: A Scoping Review. Patient Prefer Adherence. 2021;15:2085-102.

- b) Dawson AJ, Akaberi A, Galanaud JP, Morrison DR, Kahn SR, *et al.*; SOX Trial investigators. Patient-reported reasons for and predictors of noncompliance with compression stockings in a randomized trial of stockings to prevent postthrombotic syndrome. Res Pract Thromb Haemost 2019:4:269-77.
- c) Bouman AC, Ten Cate-Hoek AJ, Dirksen CD, Joore MA. Eliciting patients' preferences for elastic compression stocking therapy after deep vein thrombosis: potential for improving compliance. J Thromb Haemost 2016;14:510-7.
- d) Sippel K, Seifert B, Hafner J. Donning devices (foot slips and frames) enable elderly people with severe chronic venous insufficiency to put on compression stockings. Eur J Vasc Endovasc Surg 2015;49:221-9.

4. Compression in healthy subjects

Query used for the literature search

(graduated compression) AND (healthy)

Main findings

Healthy subjects at risk of developing swelling are candidate to graduated compression stockings use. Long standing up workers, pregnant women, long haul travelers are examples of this category.311 An investigation on healthy subjects during 3 hours sitting time demonstrated graduated compression stockings benefit for subjective comfort and increased parasympathetic nerve activity.312 Healthy healthcare workers were assessed while standing, sitting and walking in a standardized way for 30 minutes, reporting a benefit in graduated compression use for edema control. 313 This finding is in line with the reported oxidative stress reduction in standing up workers wearing compression.314 Moreover, intermittent walking wearing compression demonstrated to be associated with edema control and perceived exertion reduction in case of graduated compression stocking use.315 Healthy travelers wearing graduated compression showed edema control, without significant differences in pain and discomfort.316 A recent randomized comparative trial demonstrated how appropriate compression can be beneficial in edema control and subjective perception during pregnancy.317 More homogeneous data collections are needed on the topic, particularly regarding the standardization of the physical activity in which the stocking use is measured, always reporting the real interface pressure measurement.

Analyzed literature possible biases

Heterogeneous data collection in standardized muscle mass activation.

Suggested next research lines

Different compression regimens effect on homogeneous healthy subjects study populations.

Related statement in layman's term for public vein-lymphatic awareness

Specific certified compression stockings demonstrated to be useful for swelling and subjective comfort control also in healthy subjects subjected to more than 30 minutes standing up or sitting conditions and to pregnancy.

Suggested pertinent extra readings

- a) Négyesi J, Hortobágyi T, Hill J, Granacher U, Nagatomi R. Can Compression Garments Reduce the Deleterious Effects of Physical Exercise on Muscle Strength? A Systematic Review and Meta-Analyses. Sports Med 2022;52:2159-75.
- b) Mota GR, Simim MA, Dos Santos IA, Sasaki JE, Marocolo M. Effects of Wearing Compression Stockings on Exercise Performance and Associated Indicators: A Systematic Review. Open Access J Sports Med 2020;11:29-42.

5. Compression indications and specifics through the CEAP C1-C6 spectrum

Query used for the literature search

(graduated compression) AND (venous)

Main findings

Graduated compression stockings use has been suggested in all CEAP clinical classes with different grades of recommendation in the different guidelines.7 A recent Cochrane reported insufficient high-certainty evidence to determine if compression stockings are effective as the sole initial treatment of chronic venous disease and if there is superiority of any product.³¹⁸ Compression stockings are effective in venous ulcer healing and recurrence reduction, as well as in decreasing lipodermatosclerosis induration.³¹⁹ A pressure dose increase is usually recommended for the most advanced disease stages, yet solid evidence on this practice is still missing. 120 The role of compression in preventing venous disease evolution is still debatable, with only limited data in its support.³²⁰ Considering a significant number of graduated compression stocking inappropriate fitting have been reported, proper education logo, or other

permitted.

to the Article. The use of all or any part of the Article for any Commercial Use is not permitted. The creation of derivative works from the Article is not

change any copyright notices or terms of use which the Publisher

overlay, obscure, block,

of healthcare professionals and public is of paramount im-

Analyzed literature possible biases

Lack of interface pressure measurement.

Suggested next research lines

- Compression best dose and type in the different venous-lymphatic disease stages.
- Impact on health-related quality of life and cost-effectiveness.

Related statement in layman's term for public vein-lymphatic

Specific certified compression stockings demonstrated to be beneficial in all the stages of leg venous disease, in venous ulcer recurrence reduction, in lymphatic disorders, in thrombo-embolism and post-thrombotic prevention and management.

Suggested pertinent extra readings

- a) da Silva LF, Porto MS, de Sousa AB, Avena KM. Graduated compression stockings as a prophylactic measure in venous thromboembolism and edema of lower limbs triggered by air travel: a systematic review of clinical trials. J Vasc Bras 2021;20:e20200164.
- b) Mościcka P, Szewczyk MT, Cwajda-Białasik J, Jawień A. The role of compression therapy in the treatment of venous leg ulcers. Adv Clin Exp Med 2019;28:847-52.
- c) Rabe E, Partsch H, Hafner J, Lattimer C, Mosti G, Neumann M, et al. Indications for medical compression stockings in venous and lymphatic disorders: An evidence-based consensus statement. Phlebology 2018;33:163-84.
- d) de Carvalho MR, de Andrade IS, de Abreu AM, Leite Ribeiro AP, Peixoto BU, de Oliveira BG. All about compression: A literature review. J Vasc Nurs 2016:34:47-53.

6. Superficial and deep venous post-procedural compression timing and dosing

Query used for the literature search

(compression) AND (post-procedural)

Main findings

Graduated compression following vein procedures is recommended in an heterogenous way in the different international guidelines, with pressure ranging from 16 to 40 mmHg and a timing ranging from 24 hours to 3 weeks.7 A recent review on graduated compression peri-procedural use in low-risk surgical patients pointed out the need of properly powered studies before delivering high grade recommendations.321 Another review demonstrated the heterogeneity in the outcome measures used in this topic investigations, therefore suggesting larger data collection on specific assessments of not only thrombotic incidence. rather pain and quality of life that demonstrated a potential benefit in compression use. 322 Indeed, the most recent review on the topic reported a better pain control and a faster return to normal activities following the use of postprocedural compression, yet with the confirmed need of larger high-quality studies on the topic. 323 A randomized comparative trial demonstrated a better pain control by the compression group, particularly in case of concomitant phlebectomies, but with no significant difference in quality of life and return to normal activities. It should be noted that both study groups wore compression bandages, introducing a potential bias in the compression analysis. 122 Considering the potential benefits of post-procedural compression and the low associated risk, further studies should be dedicated on the topic, including the currently lacking area of deep venous post-procedural management.

Analyzed literature possible biases

Different outcome measures in heterogeneous procedures and lack of interface pressure measurement.

Suggested next research lines

- · Multicenter RCT on homogeneous outcome measures.
 - · Registry data.

Related statement in layman's term for public vein-lymphatic awareness

- Certified compression stockings can be useful after a procedure on the venous system.
- Only expert health-professionals can recommend specific compression type and duration.

- a) Tan MKH, Salim S, Onida S, Davies AH. Postsclerotherapy compression: A systematic review. J Vasc Surg Venous Lymphat Disord 2021;9:264-74.
- b) Chou JH, Chen SY, Chen YT, Hsieh CH, Huang TW, Tam KW. Optimal duration of compression stocking therapy following endovenous thermal ablation for great saphenous vein insufficiency: A meta-analysis. Int J Surg. 2019;65:113-9.
- c) Lurie F, Lal BK, Antignani PL, Blebea J, Bush R, Caprini J, et al. Compression therapy after invasive treat-

GIANESINI

FAKE-NEWS-FREE PHLEBOLOGY COMMUNICATION

ment of superficial veins of the lower extremities: Clinical practice guidelines of the American Venous Forum, Society for Vascular Surgery, American College of Phlebology, Society for Vascular Medicine, and International Union of Phlebology. J Vasc Surg Venous Lymphat Disord 2019;7:17-28.

d) Wade R, Paton F, Woolacott N. Systematic review of patient preference and adherence to the correct use of graduated compression stockings to prevent deep vein thrombosis in surgical patients. J Adv Nurs 2017;73:336-48.

7. Bandages indication in venous and lymphatic disease management

Query used for the literature search

(bandage) AND ((venous) OR (lymphatic))

Main findings

Up to our knowledge, international guidelines are not indicating superiority of bandaging over graduated compression stockings in venous ulcer or lymphedema setting. No superiority of a bandaging technique over another has been reported either, apart multicomponent vs. single component in venous ulcer treatment.⁷ A recent Cochrane review highlighted the importance of compression in venous ulcer healing, reporting a faster and wider resolution, with potential benefits also in pain control and disease specific quality of life. Yet, not enough data have been identified to conclude on the superiority of a specific compression type, both in terms of clinical and cost-effectiveness aspects.²⁴⁶ Compression is the pillar also of lymphedema management, yet proper knowledge of the available literature leads to consider not only the pressure but also the applied stiffness.³²⁴ Not recent literature pointed out the possible advantages of an initial phase of bandage use followed by stockings application, but more solid data are needed before delivering high grade recommendations on this compression strategy.³²⁵ Training in bandaging is of paramount importance to guarantee proper clinical effects as well as homogenous scientific data collection: a significant interface pressure variability can be caused by inappropriate bandaging technique.326

Analyzed literature possible biases

Lacking of Interface pressure measurement.

Suggested next research lines

Head-to-head comparison between stockings and bandages in homogenous study populations.

Related statement in layman's term for public vein-lymphatic awareness

Bandages with different features can be helpful in customizing a compression therapy on the specific need of the venous-lymphatic patient. Only expert professionals can apply bandages properly and at the desired pressure level.

Suggested pertinent extra readings

- a) Rezende GC, O'Flynn B, O'Mahony C. Smart Compression Therapy Devices for Treatment of Venous Leg Ulcers: A Review. Adv Healthc Mater 2022:22:e2200710.
- b) Tai HQ, Chaen LC, Boey J, Kime S, Rial R, Montero EC, *et al.* A dual pressure indicator, two-layer compression system for treatment of venous leg ulcers: a review. J Wound Care 2021;30(Sup12):S6-S12.
- c) Cardoso LV, De Fátima Guerreiro Godoy M, Czorny RC, De Godoy JM. Using bioelectrical impedance analysis to compare the treatment of edema with the Unna's boot and noncompression in individuals with venous ulcers. J Vascr Nurs 2019;37:58-63.
- d) Chang DW, Masia J, Garza R 3rd, Skoracki R, Neligan PC. Lymphedema: Surgical and Medical Therapy. Plast Reconstr Surg 2016;138(3 Suppl):209S-18S.

8. Adjustable compression role indication in venous and lymphatic disease management

Query used for the literature search

adjustable compression wrap

Main findings

A 2019 review analyzed 16 papers on adjustable compression wraps use for venous ulcer healing. The results demonstrated the related improvement in healing time and quality of life, with a potential significant cost-efficacy.³²⁷ Another more recent investigation confirmed the cost-effectiveness of adjustable compression wraps compared to inelastic bandage, moreover providing a better interface pressure maintenance.²⁴⁸ Adjustable compression wraps demonstrated superiority against inelastic bandages also in chronic venous edema reduction, moreover at an interface pressure of 40 mmHg vs. 60 mmHg applied by bandaging, including in the analysis the initial decongestive treatment phase. 328 A 2021 randomized comparative trial investigated the efficacy of conventional multilayer short-stretch bandaging, and a velcro adjustable compression wrap in lower limb lymphedema patients. The outcomes showed significant improvements in lower limb volume and subcutaneous thickness, as well as in appearance, symptoms and quality of life scores,

GIANESINI

FAKE-NEWS-FREE PHLEBOLOGY COMMUNICATION

therefore positioning the adjustable compression wrap as a valid alternative to bandaging in the active phase of lymphedema treatment.³²⁹ It should be noted further studies are needed before delivering high grade recommendations on the topic and that only a specific brand of adjustable compression brand has been involved in the above mentioned studies, for which the results can not be generalized until other products will be tested in an evidence based manner.

Analyzed literature possible biases

Only one brand used in the reported scientific studies.

Suggested next research lines

RCT involving different adjustable compression wraps.

Related statement in layman's term for public vein-lymphatic awareness

A specific adjustable compression wrap demonstrated clinical and cost effectiveness superiority in ulcer healing and leg venous-lymphatic edema compared to bandaging.

Suggested pertinent extra readings

- a) Balcombe L, Miller C, McGuiness W. Approaches to the application and removal of compression therapy: A literature review. Br J Community Nurs 2017;22(Sup10):S6-14.
- b) Palacios FS, Rathbun SW. Medical Treatment for Postthrombotic Syndrome. Semin Intervent Radiol 2017;34:61-7.
- c) Williams A. A review of the evidence for adjustable compression wrap devices. J Wound Care 2016;25:242-7.

9. Intermittent pneumatic compression indication in venous-lymphatic disease management

Query used for the literature search

intermittent pneumatic compression

Main findings

Intermittent pneumatic compression use for venous ulcer or thromboprophylaxis or lymphedema management is recommended in a heterogeneous way in the different international guidelines with a lack of standardization in the dosage and timing of the related protocols.⁷ A recent randomized comparative trial results suggests intermittent pneumatic compression can be a valuable adjunct to wound healing standard compression treatment, particularly in case of large or painful venouslymphatic ulcers.³³⁰ Nevertheless, significant data sup-

porting the use of intermittent pneumatic compression alone without other forms of compression are still lacking.²⁵⁰ In the thromboprophylaxis context, evidence suggests that adding intermittent pneumatic compression to pharmacological prophylaxis can reduce the incidence of thrombo-embolism, but with a low-certainty evidence.³³¹ A review conducted on lymphedema patients reported low-level evidence showing the benefit of 45-60 minutes at 30-60 mmHg application, yet highlighting the need of proper protocols validations.³³² The controversial topic of intermittent pneumatic compression use in lymphedema was reported also in a recent consensus document highlighting agreement for the adjuvant therapy in the maintenance phase of treatment, but less so in its initial phases.³³³

Analyzed literature possible biases

Lack of protocol standardization and interface pressure measurement.

Suggested next research lines

Different protocols comparison in homogeneous study populations.

Related statement in layman's term for public vein-lymphatic awareness

Intermittent pneumatic compression represents a valuable option in leg venous ulcer, thrombo-embolism prophylaxis and edema management. The timing and dosage is variable and must be indicated by the expert health-professional based on the single specific case.

- a) Bobrek K, Nabavizadeh R, Nabavizadeh B, Master V. How to Care and Minimize the Sequelae of Lower Extremity Lymphedema. Semin Oncol Nurs 2022;38:151270.
- b) Kakkos S, Kirkilesis G, Caprini JA, Nicolaides AN, Stansby G, Reddy DJ, *et al.* Combined intermittent pneumatic leg compression and pharmacological prophylaxis for prevention of venous thromboembolism. Cochrane Database Syst Rev 2022;1:CD005258.
- c) Lobastov K, Sautina E, Alencheva E, Bargandzhiya A, Schastlivtsev I, Barinov V, *et al.* Intermittent Pneumatic Compression in Addition to Standard Prophylaxis of Postoperative Venous Thromboembolism in Extremely Highrisk Patients (IPC SUPER): A Randomized Controlled Trial. Ann Surg 2021;274:63-9.
- d) Aleksandrowicz H, Owczarczyk-Saczonek A, Placek W. Venous Leg Ulcers: Advanced Therapies and New Technologies. Biomedicines 2021;9:1569.

10. Graduated compression safety profile and contraindications

Query used for the literature search

(graduated compression) AND (side effects)

Main findings

production of reprints for personal or commercial use is not permitted. It is not permitted to remove,

rame or use framing techniques

from the Article is not It is not permitted to f

The creation of derivative works

It is not permitted

the Article.

post on t

may

terms of use which the Publisher

part of the Article for any Commercial Use is not permitted.

copyright notices or

any

Б

the Article.

Graduated compression stockings demonstrated to be a main pillar in venous and lymphatic disease management, moreover with a high safety profile. Possible contraindications include severe congestive cardiac failure (NYHA IV). However, reducing moderate oedemas, without shifting larger blood volumes towards the right heart, can be beneficial and achievable by using light medical compression stocking.³³⁴ In a similar way, peripheral arterial disease represents a possible contraindication in its most severe forms, yet, in specifically selected patients, specifically designed compression stockings showed no reduction in microperfusion and an improvement in the perfusion

9. COMPRESSION

Venous and lymphatic return from the leg toward the heart has to overcome the force of gravity. Proper certified compression tools demonstrated to be of potential great help.

Evidence-based statements are reported below and at this website: www.vwinfoundation.com/fake-news-free-project/



COMPRESSION

This document is protected by international copyright laws. No additional reproduction is authorized. It is permitted for personal use to download and save only one file and print only one copy of this Article. It is not permitted to make additional copies (either sporadically, either printed or electronic) of the Article for any purpose. It is not permitted to distribute the electronic copy of the article through online internet and/or intranet file sharing systems, electronic mailing or any other means which may allow access

- Compression graduated stocking must be certified, report the exerted pressure in millimeters of mercury and be indicated by an expert health-professional
- If properly prescribed and applied, compression stockings are highly tolerable. Specific devices can help donning and doffing them.

 An expert health professional must educate the user of graduated compression
- stocking on why should them use it and how to use them at best
- Specific certified compression stockings demonstrated to be useful for swelling and subjective comfort control also in healthy subjects subjected to more than 30 minutes standing up or sitting conditions and to pregnancy
- Specific certified compression stockings demonstrated to be beneficial in all the stages of leg venous disease, in venous ulcer recurrence reduction, in lymphatic disorders, in thrombo-embolism and post-thrombotic prevention and
- Certified compression stockings can be useful after a procedure on the venous system. Only expert health-professionals can recommend specific compression type and duration
- Bandages with different features can be helpful in customizing a compression therapy on the specific need of the venous-lymphatic patient. Only expert professionals can apply bandages properly and at the desired pressure level.
- A specific adjustable compression wrap demonstrated clinical and cost effectiveness superiority in ulcer healing and leg venous-lymphatic edema compared to bandaging.
- Intermittent pneumatic compression represents a valuable option in leg venous ulcer, thrombo-embolism prophylaxis and edema management. The timing and dosage is variable and must be indicated by the expert health-professional based on the single specific case.
- Properly prescribed compression is safe. Possible contraindications are: neuropathy, skin alterations, heart failure, severe limb asymmetry. In peripheral arterial disease compression can be of benefit in specific cases, after careful

Figure 9.—Public vein-lymphatic awareness evidence-based statements in layman's terms regarding graduated compression.

of definite limb locations.³³⁵ There are other local conditions in which stockings may cause damage, among which advanced peripheral neuropathy, fragile tissue paper skin over the bony prominences, severe limb asymmetry, dermatitis and allergic reactions to the fabric.311 This observation highlights the importance of proper health professional and patients education in compression prescription and use, in order to maximize its benefits, reducing its already minimal risks. In the same way, proper interaction among international experts dedicated to the topic is needed to agree not only on the absolute contraindications, but also on the relative ones, that currently remain quite heterogeneous in the different guidelines (Figure 9).336

Analyzed literature possible biases

Lack of registry data.

Suggested next research lines

Real world data.

Related statement in layman's term for public vein-lymphatic awareness

Properly prescribed compression is safe. Possible contraindications are: neuropathy, skin alterations, heart failure. severe limb asymmetry. In peripheral arterial disease compression can be of benefit in specific cases, after careful evaluation.

Suggested pertinent extra readings

- a) Knight Nee Shingler SL, Robertson L, Stewart M. Graduated compression stockings for the initial treatment of varicose veins in people without venous ulceration. Cochrane Database Syst Rev 2021;7:CD008819.
- b) Stücker M, Danneil O, Dörler M, Hoffmann M, Kröger E, Reich-Schupke S. Safety of a compression stocking for patients with chronic venous insufficiency (CVI) and peripheral artery disease (PAD). J Dtsch Dermatol Ges 2020;18:207-13.
- c) Franks P, Barker J, Collier M, Gethin G, Haesler E, Jawien A, et al. Management of patients with venous leg ulcer: challenges and current best practice. J Wound Care 2016;6:1-67.

10. Lymphedema-lipedema

1. Lymphedema pathophysiology

Query used for the literature search

((lymphedema[MeSH Terms]) AND ((pathophysiology [MeSH Terms]) OR (causes[MeSH Terms]))

GIANESINI FAKE-NEWS-FREE PHLEBOLOGY COMMUNICATION

((lipedema[MeSH Terms]) AND ((pathophysiology [MeSH Terms]) OR (causes[MeSH Terms]))

Main findings

Lymphedema is defined as an insufficiency in lymph drainage, due to vessel dysfunction and/or to an impairment in fluid generation, transport and outflow. It is characterized by a progressive accumulation of liquids in the interstititum. Differently from what still too often believed, the liquid is not always protein-rich.³³⁷ Lymphedema can be "primary" if mainly associated with a genetic background, or "secondary" if caused by a specific etiology compromising the lymphatic function (tissue damage, vessel obstruction or lymph nodes compromission.338 Trauma, including surgery and lymphatic tissue dissection, infections and radiations are among the most common causes of secondary lymphedema. Lymphedema can be also the consequence of cardiac pump or renal failure.339 A tight interconnection exists between veins and lymphatics functions, the two of them compensating each other, until an overload point in which the insufficiency of one can destabilize the other. Such condition in known as "phlebo-lymphedema." 17 Experts in the field are currently debating on the correlations between lymphedema and the so called "lipedema," discussing even the same nomenclature. This fat tissue alteration is characterized by symmetrical, disproportional distribution of fat deposited in the lower limbs and/or upper limbs of only women. Capillaries fragility in lipedema is testified by a tendency toward ecchymosis. Vein and lymphatics can be involved along the progression of the disease, configuring a mixed patho-physiology. While the lipedema pathophysiology details remain uncertain, a genetic component has been identified in up to 60% of cases. Fat hyperplasia and hypertrophy has been demonstrated, together with a tissue hypoxia that could explain the associated inflammatory state of these patients. Nevertheless, histopathology of lipedema remains not pathognomonic and further studies are encouraged.340 Lymphedema, phlebo-lymphedema and lipedema are too often underdiagnosed and poorly treated conditions, leading to chronic psycho-physical impairment, requiring expert management. Further research is needed to define the patho-physiology aspects and intersections involved in lymphedema and lipedema development.

Analyzed literature possible biases

Possible mixture of venous, lymphatic and fat components in the pathophysiology investigations.

Suggested next research lines

- Pure lipedema study models without lymphatic involvement.
- Pure venous study models without lymphatic involvement.

Related statement in layman's term for public vein-lymphatic awareness

Lymphedema is a chronic fluids accumulation. Lipedema is an inflammation of the leg fat tissue, possibly associated with lymphedema.

Suggested pertinent extra readings

- a) Westcott GP, Rosen ED. Crosstalk Between Adipose and Lymphatics in Health and Disease. Endocrinology 2022;163:bqab224.
- b) Katzer K, Hill JL, McIver KB, Foster MT. Lipedema and the Potential Role of Estrogen in Excessive Adipose Tissue Accumulation. Int J Mol Sci 2021;22:11720.
- c) Kruppa P, Georgiou I, Biermann N, Prantl L, Klein-Weigel P, Ghods M. Lipedema-Pathogenesis, Diagnosis, and Treatment Options. Dtsch Arztebl Int 2020;117:396-403.
- d) Jiang X, Nicolls MR, Tian W, Rockson SG. Lymphatic Dysfunction, Leukotrienes, and Lymphedema. Annu Rev Physiol 2018;80:49-70.

2. Lymphedema classification and staging

Query used for the literature search

(lymphedema) AND (classification) OR (staging)

Main findings

Different classification and staging systems are available for lymphedema, but there is not a globally recognized single method providing a comprehensive description of the condition.^{7, 341} Moreover, the used terminology can be confounding as not universally adopted.³⁴²

The International Society of Lymphology recognizes a 4 stages system:

- 0) LATENT lymphedema: swelling is not yet evident despite initial alterations in drainage and related symptoms. It can be transitory and persists years before it manifests itself clinically;
- 1) REVERSIBLE EDEMA: accumulation of fluid of high protein content reverted by limb elevation. The edema becomes pitting;
- 2) Not-REVERSIBLE EDEMA: involution toward fibrotic tissue with edema that is not usually resolved by

GIANESINI FAKE-NEWS-FREE PHLEBOLOGY COMMUNICATION

limb elevation. Pitting is evident but can disappear in case of advanced fibrotic involution;

3) ELEFANTIASIS: massive lymphatic compromission and fibrosis, associated with skin changes such as acanthosis.

A single person can present multiple stages at the same time, based on the different involvement of the lower limb parts. As reported by the same International Society of Lymphology, this staging refers just to the physical appearance of the disease, not contemplating the pathogenetic mechanism, the genetic *vs.* environmental compromission grade. An attempt to quantify the severity has been made also by proposing to use the limb volume excess compared to the contralateral limb:

- mild (>5%, <20%);
- moderate (>20%, <40%);
- severe (>40%).

There is not real agreement on these values, as other groups consider "minimal" a variation in between 5% and 10%, while in between 10% and 20% is considered "mild". 343 This staging system is biased by multiple factors influencing the same limb volume (vascular and musculoskeletal) and by the contralateral limb possible lymphatic compromission. A classification advancement should take into consideration also possible complications (skin infections or ulceration) and quantify the impact of the disease on the patient quality of life.

Analyzed literature possible biases

Lack of staging system intra and interobserver validation studies.

Suggested next research lines

Validation of a homogeneous globally recognized lymphedema classification system, including a severity scale and quality of life measures.

Related statement in layman's term for public vein-lymphatic awareness

Lymphedema is a progressive disease whose stage must be precisely identified by an expert.

Suggested pertinent extra readings

- a) Lee E, Biko DM, Sherk W, Masch WR, Ladino-Torres M, Agarwal PP. Understanding Lymphatic Anatomy and Abnormalities at Imaging. Radiographics 2022;42:487-505.
- b) Cirocchi R, Amabile MI, De Luca A, Frusone F, Tripodi D, Gentile P, et al. New classifications of axillary

lymph nodes and their anatomical-clinical correlations in breast surgery. World J Surg Oncol 2021;19:93.

c) Gordon K, Varney R, Keeley V, Riches K, Jeffery S, Van Zanten M, *et al.* Update and audit of the St George's classification algorithm of primary lymphatic anomalies: a clinical and molecular approach to diagnosis. J Med Genet 2020;57:653-9.

3. Lymphedema signs, symptoms and diagnostic work-up

Query used for the literature search

(lymphedema[MeSH Terms]) AND ((signs[MeSH Terms]) OR (symptoms[MeSH Terms]))

Main findings

Lymphedema diagnosis starts from a careful assessment of the patient history, signs and symptoms. Family predisposition, previous trauma, inflammatory or infective conditions affecting the lymphatic system must be promptly reported. Chronic swelling, skin infections and progressive trophic changes suggest the diagnosis.344 The Kaposi-Stemmer sign (impossibility to pinch the skin on the foot or hand) has a good sensitivity for lymphedema prediction. Yet, its specificity is moderate, therefore instrumental diagnostic is recommended to make an objective diagnosis.345 The limb volume can be measured by tape, water displacement (gold-standard) or perometry. The fibrosis degree can be assessed by a tonometer, while bioimpedance can detect the tissue texture. Ultrasound scanning can detect the fluid and fibrotic components both at the dermal and subdermal levels, in a simple and cost-effective modality. Ultrasound elastography represents a valuable improvement in moderate-to-advanced lymphedema stages characterization.83 Lymphoscintigraphy remains a fundamental diagnostic tool in lymphatic drainage evaluation, yet associated with radiation exposure.343 CT and MRI are indicated for high imaging sensitivity and specificity. Moreover, CT offers the advantage of identifying also possible causes of secondary lymphedema, while MRI lymphangiography provides details of the lymphatic system. The detailed function of the lymphangions can be depitected by Near Infra-Red Fluoresence using indocyanine green, which is limited in its tissue penetration depth though.346 A careful evaluation of clinical and instrumental data by an expert lymphologist is then needed for a proper diagnostic work-up.

Analyzed literature possible biases

Lack of signs and symtpoms objective quantification tools.

GIANESINI

Suggested next research lines

Diagnostic options cost-effectiveness analysis.

Related statement in layman's term for public vein-lymphatic awareness

Lymphedema can manifest as swelling, redness, skin infections, abnormal tissue proliferation. At least ultrasound scanning must be performed, eventually together with more advanced techniques based on the specific case.

Suggested pertinent extra readings

- a) Lee E, Biko DM, Sherk W, Masch WR, Ladino-Torres M, Agarwal PP. Understanding Lymphatic Anatomy and Abnormalities at Imaging. Radiographics 2022;42:487-505.
- b) Goss JA, Greene AK. Sensitivity and Specificity of the Stemmer Sign for Lymphedema: A Clinical Lymphoscintigraphic Study. Plast Reconstr Surg Glob Open 2019:7:e2295.
- c) Keo HH, Gretener SB, Staub D. Clinical and diagnostic aspects of lymphedema. Vasa 2017;46:255-61.

4. Lymphedema treatment protocol

Query used for the literature search

(lymphedema[MeSH Terms]) AND (treatment[MeSH Terms])

Main findings

A recent review pointed out the lack of solid guidelines in lymphedema management, due to the lack of properly conducted studies.⁷⁹ Enhanced self-care protocols, including self-massage, deep breathing, proper hygiene, weight management, exercise and graduated compression demonstrated their pivotal importance in both primary and secondary lymphedema.347 Nevertheless, proper standardization is needed to make the outcome reproducible and therefore evidence-based. A typical example can be found in the Complex Decongestive Physiotherapy, whose quality is empirically globally recognized, but whose lack of standardization hampers strong recommendations in its support, particularly concerning the manual drainage.348 A fundamental concept is the chronic nature of the disease, for which patient education on awareness, self-management and compliance is mandatory. Based on the limb volume variation and the edema fluidity switch toward fibrosis, different compression and followup protocols have to be applied. The involvement of an interdisciplinary working group must include the physician specialized in lymphatic treatment, properly nursing staff, nutrition and exercise experts. The psychological component must not be underestimated, for which proper consulting is not to be forgotten. Objective evaluation of the lower limb lymphedema impact on quality of life is feasible by the dedicated LymphQOL questionnaire. Immediate surgical approach is universally discouraged as first line treatment and, whenever indicated, is not considered definitive for the resolution of the chronic lymphedema condition, which requires a permanent life-style adaptation.³⁴⁹

Analyzed literature possible biases

Lack of standardization in complex decongestive therapy report.

Suggested next research lines

Publication of a globally recognized lymphedema management protocol best on grading system or at least on best practice.

Related statement in layman's term for public vein-lymphatic awareness

Lymphedema management includes conservative multispecialty expert assessment, validated protocols of patients education, skin hygiene, compression, mechanical lymphatic drainage, specific physical exercises. Mesotherapy is not a validated option. No drug has been currently validated to increase lymphatic drainage, including diuretics.

- a) Walker J, Tanna S, Roake J, Lyons O. A systematic review of pharmacologic and cell-based therapies for treatment of lymphedema (2010-2021). J Vasc Surg Venous Lymphat Disord 2022;10:966-975.e1.
- b) Lafuente H, Jaunarena I, Ansuategui E, Lekuona A, Izeta A. Cell therapy as a treatment of secondary lymphedema: a systematic review and meta-analysis. Stem Cell Res Ther 2021;12:578.
- c) Russo S, Walker JL, Carlson JW, Carter J, Ward LC, Covens A, *et al.* Standardization of lower extremity quantitative lymphedema measurements and associated patient-reported outcomes in gynecologic cancers. Gynecol Oncol 2021;160:625-32.
- d) Ramachandran S, Chew KY, Tan BK, Kuo YR. Current operative management and therapeutic algorithm of lymphedema in the lower extremities. Asian J Surg 2021;44:46-53.

GIANESINI FAKE-NEWS-ERFE PHLEBOLOGY COMMUNICATION

5. Lymphedema surgical indications and technical options

Query used for the literature search

(lymphedema[MeSH Terms]) AND (treatment[MeSH Terms])

Main findings

Modern lymphatic management offers valuable surgical options for lymphedema, including lymphaticovenular anastomosis and vascularized lymph node transfer. While lymphatic-vein anastomosis is aimed to re-directed the lymphatic drainage int the venous system, vascularized lymph node transfer replaces the damaged or excised lymph nodes, favoring lymph absorption and lymphoangiogenesis. A significant improvement in quality of life has been demonstrated following both lymphatic-vein anastomosis and vascularized lymph node transfer, regardless of lymphedema etiology, stage, or time since diagnosis. Further research is needed to include both objective measurements in the comparison of the two techniques. 338, 350 Differently from vascularized lymph node transfer. lymphatic vein anastomosis is usually reserved to less severe lymphedema stages, therefore making a proper randomized comparative analysis currently not feasible because of the patient selection bias. Another major issue in the comparison is the lymphatic-vein anastomosis patency in the medium-long term. Indeed, more than 50% of lymphatic-vein anastomosis have been reported to be occluded at 12 months: a finding suggesting the importance of referring the patient only to highly specialized centers. Both vascularized lymph node transfer and lymphatic vein anastomosis present also technical matters of debate. While the vascularized lymph node transfer optimal recipient site location is still debated, the number of needed lymphatic-vein anastomosis remains an object of discussion.351 Apart the procedures aimed to restore a lymphatic drainage. lymphedema can lead to an indication also to reductive surgical techniques such as direct excision, suction assisted protein lipectomy or radical reduction with perforator preservation. Reductive procedures are indicated in the most advanced stages of the disease. As per the lymphatic-vein anastomosis and vascularized lymph node transfer, only highly specialized centers should perform reductive surgery as this demonstrated to lead to potentially satisfactory results, but not without a significant risk of complications such as infection, lymphatic fistulas, wound breakdown, hyperkeratosis, ulceration, and the aggravation of the same lymphedema.352

Analyzed literature possible biases

Lack of properly designed randomized comparative trials on the different surgical techniques.

Suggested next research lines

Properly conducted randomized investigations on proper indication and timing to lymphatic surgery.

Related statement in layman's term for public vein-lymphatic awareness

Lymphedema surgical treatment must be performed only in highly experienced centers and once the conservative approach have demonstrated to be insufficient.

Suggested pertinent extra readings

- a) Fallahian F, Tadisina KK, Xu KY. Efficacy of Microsurgical Treatment of Primary Lymphedema: A Systematic Review. Ann Plast Surg 2022;88:195-9.
- b) Spörlein A, Will PA, Kilian K, Gazyakan E, Sacks JM, Kneser U, *et al.* Lymphatic Tissue Engineering: A Further Step for Successful Lymphedema Treatment. J Reconstr Microsurg 2021;37:465-74.
- c) Hanson SE, Chang EI, Schaverien MV, Chu C, Selber JC, Hanasono MM, *et al.* Controversies in Surgical Management of Lymphedema. Plast Reconstr Surg Glob Open 2020;8:e2671.
- d) Schaverien MV, Coroneos CJ. Surgical Treatment of Lymphedema. Plast Reconstr Surg 2019;144:738-58.

6. Lymphedema prevention

Query used for the literature search

(lymphedema[MeSH Terms]) AND prevention

Main findings

Lymphedema has been found reciprocally associated with obesity.353 The prevention of one influences the other. This concept leads to the importance of the activation of the lower limb muscle pumps, together with the thoracoabdominal ones, by means of properly conducted physical exercise protocols.³⁵⁴ In this context, the aquatic environment can offer a significant benefit based on the buoyancy and on the natural graduated compression generated by the water, facilitating movements impeded in the dryland, particularly in obese and elderly patients. Lymphedema can be secondary to trauma. In case it is surgical, preoperative mapping and minimization of the tissue insult can reduce the lymphatic damage risk. This has been demonstrated also in the lower limb venous surgery context: a finding that is paving the way for further investigations dedicated to identifying the less aggressive approach to chronic ve-

overlay, obscure, block, or

FAKE-NEWS-FREE PHLEBOLOGY COMMUNICATION

GIANESINI

nous disease in terms of lymphatic damage. Indeed, together with the surgical insult, the inflammatory consequences of thermal or chemical treatments should be properly assessed in patients potentially affected by both a venous and lymphatic component. 355 Graduated compression demonstrated a role in reducing the risk of lower limb lymphedema, but further wider studies are needed to come to a statistically significant conclusion regarding its preventive role. Considering the recurrent and chronic lymphedema nature, proper patient education, skincare and surveillance programs are mandatory in the disease prevention. 356

Analyzed literature possible biases

Potentially heterogeneous study populations in terms of life-style habits.

Suggested next research lines

Prospective investigations on life-style factors influencing lymphedema prevention.

Related statement in layman's term for public vein-lymphatic awareness

Prevention of lymphedema is crucial and possible by appropriate skin hygiene, healthy lifestyle, compression tools use and adequate follow-up visits, always supervised by expert health-professionals.

Suggested pertinent extra readings

- a) Wu X, Liu Y, Zhu D, Wang F, Ji J, Yan H. Early prevention of complex decongestive therapy and rehabilitation exercise for prevention of lower extremity lymphedema after operation of gynecologic cancer. Asian J Surg 2021;44:111-5.
- b) Wang X, Ding Y, Cai HY, You J, Fan FO, Cai ZF, et al. Effectiveness of modified complex decongestive physiotherapy for preventing lower extremity lymphedema after radical surgery for cervical cancer: a randomized controlled trial. Int J Gynecol Cancer 2020;30:757-63.
- c) Spörlein A, Will PA, Kilian K, Gazyakan E, Sacks JM, Kneser U, et al. Lymphatic Tissue Engineering: A Further Step for Successful Lymphedema Treatment. J Reconstr Microsurg 2021;37:465-74.
- d) Johansson K. Haves S. A historical account of the role of exercise in the prevention and treatment of cancerrelated lymphedema. Lymphology 2020;53:55-62.

7. Lymphedema differential diagnosis

Query used for the literature search

(lymphedema[MeSH Terms]) AND (differential diagnosis [MeSH Terms])

(lymphedema[MeSH Terms]) AND (diagnosis[MeSH Terms])

Main findings

In order to perform a proper differential diagnosis first of all a proper lymphedema definition is needed: it can be identified as a chronic disease characterized by increased lymphatic fluid accumulation lasting for more than three months, causing swelling, leading to progressive tissue fibrosis and damage. Histology is not providing any pathognomonic finding, but it may include dermal infiltration, hyperkeratosis, epidermal papillomatosis, dermal vessel walls hypertrophy, fibroblasts hyperplasia.357 A detailed history and physical examination are mandatory for properly guiding the diagnosis. Laboratory exams can identify eventual renal or hepatic causes of lymphedema, together with eventual infections. Ultrasound scanning can detect a venous origin of the edema (chronic venous disease and/or thrombosis), while also depicting the subcutaneous fluid infiltration and the eventual lymphnodes involvement.³⁵⁸ Lymphoscintigarphy can confirm the diagnosis, while computed tomography and magnetic resonance can also identify causes of secondary lymphedema origin (masses) while investigating the soft tissue compromission. Bioimpedance represents a valuable opportunity to measure in an objective way the fluid shift in the edema differential diagnosis.³⁵⁹ Systemic causes of lower limb edema include idiopathic cyclic edema, heart/liver/renal failure and malnutrition states. Venous system insufficiency is tightly interconnected with the lymphatic system function and can mutually influence the limb drainage. Infections, inflammatory states (for example arthritis), ischemia, lipedema, vascular malformations, tumors and trauma can lead to leg edema.³⁶⁰ The heterogeneity of the above-described clinical scenario clearly indicates the need of a multi-specialty approach.

Analyzed literature possible biases

Lack of precise methodology to discriminate between purely venous and lymphatic edema.

Suggested next research lines

Identification of pathognomonic findings of venous vs. lymphatic edema.

Related statement in layman's term for public vein-lymphatic awareness

In the diagnosis of lymphedema always exclude heart and renal conditions, malnutrition, malformations, tumors, lipedema, arterial and venous disease and post-traumatic swelling.

GIANESINI FAKE-NEWS-FREE PHLEBOLOGY COMMUNICATION

Suggested pertinent extra readings

- a) Rockson SG. Bioimpedance Analysis of Lower Extremity Lymphedema. Lymphat Res Biol 2020;18:98.
- b) Steele ML, Janda M, Vagenas D, Ward LC, Cornish BH, Box R, *et al.* A Bioimpedance Spectroscopy-Based Method for Diagnosis of Lower-Limb Lymphedema. Lymphat Res Biol 2020;18:101-9.
- c) Greene AK, Goss JA. Diagnosis and Staging of Lymphedema. Semin Plast Surg 2018;32:12-6.

8. Lipedema signs, symptoms and diagnostic work-up

Query used for the literature search

(lipedema[MeSH Terms]) AND ((signs[MeSH Terms]) OR (symptoms[MeSH Terms]))

Main findings

Lipedema is a chronic soft tissue disease affecting mainly, but not only, women. Its progressive nature is not yet fully confirmed by scientific evidence. The condition is characterized by a bilateral disproportion in fat distribution, accumulating on the extremities, sparing the trunk, hands and feet. Three clinical stages of progressive severity are identified:

- thickened soft subcutis, with small palpable nodules and a smooth skin surface:
- thickened soft subcutis, with larger nodules and an uneven skin surface;
- thickened hard subcutis, with large nodules and disfiguring fat deposition.

Another classification is defined by the topographical fat anomaly distribution:

- buttock;
- · thigh;
- entire lower limb;
- arm:
- below knee.

Despite lipedema was first described in 1940, its detection and proper management remains globally suboptimal.³⁶¹ A genetic predisposition is supposed following the reported familial clusters. It usually appears during puberty, suggesting a estrogen-mediated component. The anomaly leads to adipocytes hyperplasia and/or hypertrophy. The inflammatory condition is also associated with a micro-angiopathy of the blood and lymphatic vessel, therefore potentially overlapping a lymphedema condition. The related endothelial inflammation and capillary damage can explain the hematoma tendency of this condition. The same inflammation is considered responsible of the neural

hypersensitivity to nociceptive stimuli, typical of lipedema. The quality of life is potentially severely affected by the condition.³⁶² The diagnosis is mainly clinical: bilateral, symmetrical, disproportionate fatty tissue hypertrophy, not involving hands and feet, associated with hypersensitivity to pressure pain and hematoma tendency. Stemmer sign is usually negative, but it can become positive if associated with a lymphedema condition.³⁴⁰ Hepatic and renal function should always be assessed, together with all the causes of hormonal distress potentially mimicking lipedema. Diagnostic exams such as ultrasound, computed tomography, magnetic resonance, bioimpedance, lymphography can be of help in the differential diagnosis, but they present no pathognomonic outcome for lipedema.³⁶³

Analyzed literature possible biases

Lack of homogenous populations for lipedema pathognomonic diagnostic findings.

Suggested next research lines

Blind investigations on pure lipedema patients.

Related statement in layman's term for public vein-lymphatic awareness

Leg swelling leg can be caused by fat tissue alteration (lipedema). The condition affects both limbs, it spares the feet and hands and it is associated with pain at pressure on the skin.

Suggested pertinent extra readings

- a) Herbst KL, Kahn LA, Iker E, Ehrlich C, Wright T, McHutchison L, *et al.* Standard of care for lipedema in the United States. Phlebology 2021;36:779-96.
- b) Bertlich M, Jakob M, Bertlich I, Schift R, Bertlich R. Lipedema in a male patient: report of a rare case management and review of the literature. GMS Interdiscip Plast Reconstr Surg DGPW 2021;10:Doc11.
- c) Angst F, Benz T, Lehmann S, Sandor P, Wagner S. Common and Contrasting Characteristics of the Chronic Soft-Tissue Pain Conditions Fibromyalgia and Lipedema. J Pain Res 2021;14:2931-41.
- d) Torre YS, Wadeea R, Rosas V, Herbst KL. Lipedema: friend and foe. Horm Mol Biol Clin Investig. 2018;33:/j/hmbci.2018.33.issue-1/hmbci-2017-0076/hmbci-2017-0076.xml.

9. Lipedema treatment

Query used for the literature search

(lipedema[MeSH Terms]) AND ((signs[MeSH Terms]) OR (symptoms[MeSH Terms]))

GIANESINI FAKE-NEWS-FREE PHLEBOLOGY COMMUNICATION

Main findings

Lipedema is a chronic condition requiring life-style adaptation. Diet and exercise are part of the conservative management of the disease. Nevertheless, no specific nutritional regimen or physical exercise protocol have been already validated scientifically. Considering obesity is often associated with lipedema, weight control is indicated among the first treatment measures. Preliminary evidence suggest ketogenic diet can help in lipolysis, therefore in lipedema management.³⁶⁴ Exercises activating the leg muscle pump and consequently facilitating the lymphatic drainage might be of help in reducing the inflammatory lipedema state, nevertheless properly designed standardized physical activities have not been reported yet in the literature. The aquatic environment could represent an advantage for this kind of patients, considering the graduated compression effect associated with the immersion. The same graduated compression can be applied to facilitate fluids drainage and inflammation control. In case of significant limb shape asymmetry, a flat knit must be taken into consideration.³⁶³ The impact of lipedema on healthrelated quality of life and on the psychological status must not be underestimated: data show a significant deterioration in these patients and further studies are encouraged to identify validated and adapted measures related to the topic.³⁶⁵ In case of failure of the conservative treatment, liposuction can be taken into consideration, after careful evaluation of the specialist. Pain, cramps, itching, edema and bruising demonstrated to potentially improve after liposuction, but large randomized comparative trial with mid-long term follow-up are needed before giving high grade recommendation and clear indication to the procedure.³⁶⁶ To our knowledge, no specific drugs or topicals demonstrated an evidence-based benefit in the management of lipedema.

Analyzed literature possible biases

Lack of homogeneity in lipedema stages inclusion in the study populations.

Suggested next research lines

Randomized comparative trials on lipedema treatment options.

Related statement in layman's term for public vein-lymphatic awareness

Lipedema conservative management is similar to lymphedema one and require highly specialized health-professionals. Specifically dedicated liposuction techniques can be taken into consideration if conservative measurement alone failed and must be performed by expert professionals.

Suggested pertinent extra readings

- a) Schmidt J, Kruppa P, Georgiou I, Ghods M. Management of large volume liposuction in lipedema patients with von Willebrand disease: A systematic review and treatment algorithm. Clin Hemorheol Microcirc 2021;78:311-24.
- b) Esmer M, Schingale FJ, Unal D, Yazıcı MV, Güzel NA. Physiotherapy and rehabilitation applications in lipedema management: A literature review. Lymphology 2020;53:88-95.
- c) Aksoy H, Karadag AS, Wollina U. Cause and management of lipedema-associated pain. Dermatol Ther 2021;34:e14364.
- d) Dudek JE, Białaszek W, Ostaszewski P, Smidt T. Depression and appearance-related distress in functioning with lipedema. Psychol Health Med 2018;23:846-53.

10. Lymphedema-lipedema follow-up protocol

Query used for the literature search

(lymphedema) AND (follow up studies) (lipedema) AND (follow up studies)

Main findings

Differently from the upper limb post-mastectomy lymphedema, detailed surveillance protocols are missing for the lower limb, as well as for the lipedema.³⁶⁷ Apart for the secondary lymphedema related to a specific removable cause, both conditions are currently considered incurable in a definitive way and associated with a permanent lifestyle adaptation. This must include skincare, dedicated exercise protocols, compression and infection prevention. A constant relationship with the specialist must be developed in order to detect recurrences or aggravations of the clinical condition. Self-management has a pivotal role in these patients, therefore proper awareness of the disease must be delivered to them by a multi-disciplinary pool of experts. including also the psychological component.³⁶⁸ While there is no evidence-based data recommending a specific timeline for monitoring, it is this expert panel opinion at least yearly if not twice per year visits with the specialist should be encouraged to promptly detect recurrences, complications and aggravations. Patient compliance to disease management should be monitored for both eventual compression prescription and correct life-style acquisition. Compression garment should be renewed after the

GIANESINI

FAKE-NEWS-FREE PHLEBOLOGY COMMUNICATION

10. LYMPHEDEMA - LIPEDEMA

Leg lymphatic drainage alteration (lymphedema) is so frequent and so often under-diagnosed to be called "the hidden epidemic". Leg fat alteration (lipedema) is often confused with lymphedema. Evidencebased facts are reported below and at the dedicated website

www.vwinfoundation.com/fake-news-free-project/

LYMPHEDEMA - LIPEDEMA

- Lymphedema is a chronic fluids accumulation. Lipedema is an inflammation of the leg fat tissue, possibly associated with lymphedema.
- Lymphedema is a progressive disease whose stage must be precisely identified by an expert
- Lymphedema can manifest as swelling, redness, skin infections, abnormal tissue proliferation. At least ultrasound scanning must be performed. eventually together with more advanced techniques based on the specific
- Lymphedema management includes conservative multi-specialty expert assessment, validated protocols of patients education, skin hygiene, compression, mechanical lymphatic drainage, specific physical exercises Mesotherapy is not a validated option. No drug has been currently validated to increase lymphatic drainage, including diuretics.
- Lymphedema surgical treatment must be performed only in highly experienced centers and once the conservative approach have demonstrated to be insufficient.
- Prevention of lymphedema is crucial and possible by appropriate skin hygiene, healthy lifestyle, compression tools use and adequate follow-up visits, always supervised by expert health-professionals.
- In the diagnosis of lymphedema always exclude heart and renal conditions, malnutrion, malformations, tumors, lipedema, arterial and venous disease and post-traumatic swelling.
- Leg swelling leg can be caused by fat tissue alteration (lipedema). The condition affects both limbs, it spares the feet and hands and it's associated with pain at pressure on the skin
- Lipedema conservative management is similar to lymphedema one and require highly specialized health-professionals. Specifically dedicated liposuction techniques can be taken into consideration if conservative measurement alone failed and must be performed by expert professionals.
- Lymphedema-lipedema most often become chronic: they generally require lifelong care and proper support by expert health-professionals.

Figure 10.—Public vein-lymphatic awareness evidence-based statements in layman's terms regarding lymphedema and lipedema.

specific time recommended by the producer in order not to lose its efficacy.³⁶⁹ Considering the tight interconnection between lymphatic and venous system and the potential implications in the adipose tissue, a detailed visit should be accompanied by a vascular ultrasound scanning whenever considered appropriate by the assessing specialist. Future research lines should be addressed to identify the proper timing for the lower limb lymphedema and lipedema clinical and instrumental surveillance (Figure 10).

Analyzed literature possible biases

Lack of investigations on different surveillance protocols for both lymphedema and lipedema.

Suggested next research lines

cover.

Identification of best follow-up and surveillance protocols for both lymphedema and lipedema.

Related statement in layman's term for public vein-lymphatic

Lymphedema-lipedema most often become chronic: they generally require lifelong care and proper support by expert health-professionals.

Suggested pertinent extra readings

- a) Dalal A, Eskin-Schwartz M, Mimouni D, Ray S, Days W, Hodak E, et al. Interventions for the prevention of recurrent erysipelas and cellulitis. Cochrane Database Syst Rev 2017;6:CD009758.
- b) Carl HM, Walia G, Bello R, Clarke-Pearson E, Hassanein AH, Cho B, et al. Systematic Review of the Surgical Treatment of Extremity Lymphedema. J Reconstr Microsurg 2017;33:412-25.
- c) Scaglioni MF, Arvanitakis M, Chen YC, Giovanoli P, Chia-Shen Yang J, Chang EI. Comprehensive review of vascularized lymph node transfers for lymphedema: Outcomes and complications. Microsurgery 2018;38:222-9.

11. Sclerotherapy and esthetic phlebology

1. Sclerotherapy safety

Query used for the literature search

(sclerotherapy) AND (safety)

Main findings

Following the use of properly validated drugs and injection method, sclerotherapy is safe, vet complications can arise in not expert hands. Proper training of the professionals practicing sclerotherapy is mandatory to guarantee safety and efficacy of the procedure. ³⁷⁰ Polidocanol and sodium-tetradecyl-sulfate are the most investigated and used sclerotherapy agents. A systematic review reported a significantly higher complication rate following the use of absolute ethanol in sclerotherapy of vascular malformations. 151 An analysis of the World Health Organization pharmacovigilance database reported different safety profiles for different sclerosing agents: polidocanol is associated with more reporting of venous embolic/thrombotic events, ethanolamine with cardiac arrhythmias and sodium tetradecyl sulfate with allergic reactions. Further properly collected clinical data are needed to confirm these findings.³⁷¹ A 2021 Cochrane analysis on 28 randomized controlled trials, involving 4278 participants, pointed out the need of producing homogenous data, using standardized sclerosant doses, focusing on objective outcomes. No significant differences in the safety of the different sclerosant agents concentrations has been reported.³⁷²

GIANESINI

FAKE-NEWS-FREE PHLEBOLOGY COMMUNICATION

Analyzed literature possible biases

Heterogenous final drug concentration in the blood stream due to not specified hemodynamics and number of injections.

Suggested next research lines

Safety assessment in different drug concentrations, vessel calibers and related hemodynamics.

Related statement in layman's term for public vein-lymphatic

Sclerotherapy is a safe effective therapy for leg veins affected by chronic venous disease, provided it is performed by experts professionals.

Suggested pertinent extra readings

- a) Davies HO, Watkins M, Oliver R, Berhane S, Bradbury AW. Adverse neurological events after sodium tetradecyl sulfate foam sclerotherapy - A prospective, observational study of 8056 treatments. Phlebology 2022;37:97-104.
- b) Marcoux S. Théorêt Y. Dubois J. Essouri S. Pincivy A, Coulombe J, et al. Systemic, local, and sclerotherapy drugs: What do we know about drug prescribing in vascular anomalies? Pediatr Blood Cancer 2021;68:e29364.
- c) Li N, Li J, Huang M, Zhang X. Efficacy and safety of polidocanol in the treatment of varicose veins of lower extremities: A protocol for systematic review and metaanalysis. Medicine (Baltimore) 2021;100:e24500.
- d) Lim SY, Tan JX, D'Cruz RT, Syn N, Chong TT, Tang TY. Catheter-directed foam sclerotherapy, an alternative to ultrasound-guided foam sclerotherapy for varicose vein treatment: A systematic review and meta-analysis. Phlebology 2020;35:369-83.

2. Foam sclerotherapy production validated method

Query used for the literature search

((foam) AND (sclerotherapy)) AND (production)

Main findings

overlay, obscure, block,

Foam sclerotherapy represents a pillar in chronic venous disease treatment. Its production method is of paramount importance to guarantee safety, efficacy, standardization and reproducibility of the result. The two main sclerosing agents for foam production are polidocanol and sodium tetradecyl sulfate. Foam can be produced by physician compounded or by automatic methods. Foam physical properties can vary based on the syringe and needle features, as well as liquid/air ratio and production method. The cur-

rently most commonly used method is the Tessari one, whose standardization and reproducibility has been demonstrated by Watkins et al. 373 Automated foam production methods have been reported in the literature but, up to our knowledge, not in a head to head comparison with physician compounded production, therefore the clinical benefit cannot be determined.^{374, 375} A recent large study on 8056 patients treated by foam sclerotherapy confirmed the procedure safety with a very low incidence of neurological adverse events. Migraine history, physiological gas use and foam volume increased the risk of these complications.³⁷⁶

Analyzed literature possible biases

Materials (syringes, needles, etc) not always specified in the related papers.

Suggested next research lines

Head to head comparison between compounded and not compounded foam.

Related statement in layman's term for public vein-lymphatic awareness

Foam produced by expert hands, using proper syringes and method is standardized, reproducible, safe and effective.

Suggested pertinent extra readings

- a) Meghdadi A, Jones SA, Patel VA, Lewis AL, Millar TM, Carugo D. Foam-in-vein: A review of rheological properties and characterization methods for optimization of sclerosing foams. J Biomed Mater Res B Appl Biomater 2021:109:69-91.
- b) Bottaro E, Paterson J, Zhang X, Hill M, Patel VA, Jones SA, et al. Physical Vein Models to Quantify the Flow Performance of Sclerosing Foams. Front Bioeng Biotechnol 2019;7:109.
- c) Tan L, Wong K, Connor D, Fakhim B, Behnia M, Parsi K. Generation of sclerosant foams by mechanical methods increases the foam temperature. Phlebology 2017:32:501-5.
- d) Cameron E, Chen T, Connor DE, Behnia M, Parsi K. Sclerosant foam structure and stability is strongly influenced by liquid air fraction. Eur J Vasc Endovasc Surg 2013;46:488-94.

3. Sclerotherapy indications and contraindications in chronic venous disease

Query used for the literature search

((sclerotherapy) AND (indication)) OR ((sclerotherapy) AND (contraindication))

GIANESINI FAKE-NEWS-FREE PHLEBOLOGY COMMUNICATION

Main findings

International guidelines present a general agreement in the indications of lower limb varicose veins treatment by sclerotherapy, extending it to the whole spectrum of the disease, from CEAP clinical class 1 to 6, even if with differences in the grades of recommendation and in the maximum volume allowed. While all the international documents agree in the allergy to the sclerosing agent as a contraindication, discrepancies are identified for the other possible factors. While no clear evidence-based data has been produced on the topic, expert opinion suggests particular post-procedural care in avoiding immediate mobilization of the patient and sudden Valsalva maneuver as this could facilitate vasospasm-related complication onset.⁷ Recent guidelines included also the sclerotherapy indication for the treatment of pelvic venous escape points. Nevertheless, no clear indications are available regarding neither the hemodynamic features of the targeted vessels nor the related drug concentration and volume. 120 A review reported sclerotherapy safety during pregnancy, but it must be avoided during the first trimester and the last 4 weeks of pregnancy. Further data are needed to provide a proper recommendation in this context.³⁷⁷ Apart lower limb varicose veins, sclerotherapy use has been suggested for treatment of the face, hand and chest region. Particular care should be used in these districts, especially on the face, as severe complications might arise and a lack of supporting literature is present up to the authors knowledge.378

Analyzed literature possible biases

Outcome measures mainly focused on anatomical recurrence rather than also patient reported outcome and cost-effectiveness.

Suggested next research lines

Homogeneous international indication and contraindication delivery.

Related statement in layman's term for public vein-lymphatic awareness

Sclerotherapy is indicated in all stages of leg chronic venous disease. It is absolutely contraindicated in case of known allergy to the sclerosant drug, acute deep venous thrombosis and pulmonary embolism, local infection in the injection area or systemic infection, long-lasting immobility, known symptomatic right to left shunt in case of foam formulation. An expert physician must assess the single case for eligibility to sclerotherapy.

Suggested pertinent extra readings

- a) de Ávila Oliveira R, Riera R, Baptista-Silva JC. Injection sclerotherapy for varicose veins. Cochrane Database Syst Rev 2021;12:CD001732.
- b) Nakano LC, Cacione DG, Baptista-Silva JC, Flumignan RL. Treatment for telangiectasias and reticular veins. Cochrane Database Syst Rev 2021;10:CD012723.
- c) Chwała M, Szczeklik W, Szczeklik M, Aleksiejew-Kleszczyński T, Jagielska-Chwała M. Varicose veins of lower extremities, hemodynamics and treatment methods. Adv Clin Exp Med 2015;24:5-14.
- d) Rabe E, Breu FX, Cavezzi A, Coleridge Smith P, Frullini A, Gillet JL, *et al.*; Guideline Group. European guidelines for sclerotherapy in chronic venous disorders. Phlebology 2014;29:338-54.

4. Sclerotherapy induced hyperpigmentation management

Query used for the literature search

(sclerotherapy) AND (hyperpigmentation)

Main findings

Hyperpigmentation after sclerotherapy for lower limb chronic venous disease has been reported in over 20% of cases and considered transient in the majority of cases.³⁷⁹ While an expert vein center should not experience such high incidence, the issue exists and requires proper management. Already in the nineties Thibault et al. described the patho-physiology of the phenomenon as related to the serum ferritin and the possibility of resolution by means of copper vapor laser.³⁸⁰ Skin iron deposition has been known in vein pathophysiology for a long time and topical iron chelation proposed consequently.³⁸¹ Nevertheless, despite topical products claims, an evidence based potential benefit in their use is still missing properly collected data and scientific publications, up to the knowledge of the author. Both MPFF³⁸² and Sulodexide,²⁷⁴ two venous active oral drugs, reported an associated lower incidence of post-sclerotherapy hyperpigmentation, suggesting a multifactorial component triggering the same hyperpigmentation phenomenon. Future investigations on the topic are needed and, in order to move forward in a scientifically validated way, providing an objective assessment of the hyperpigmentation is mandatory. Indeed, the assessment can be currently influenced by the skin type and lack of properly validated scores. A preliminary proposal has been recently done by means of a dedicated software and related "hyperpigmentation index".383

GIANESINI FAKE-NEWS-FREE PHLEBOLOGY COMMUNICATION

Analyzed literature possible biases

Lack of objective hyperpigmentation assessment tools.

Suggested next research lines

Validation of an internationally recognized hyperpigmentation score.

Related statement in layman's term for public vein-lymphatic awareness

Up to 20% of cases can present post-injection hyperpigmentation. The phenomenon is usually transient.

Suggested pertinent extra readings

- a) Nakano LC, Cacione DG, Baptista-Silva JC, Flumignan RL. Treatment for telangiectasias and reticular veins. Cochrane Database Syst Rev 2021;10:CD012723.
- b) Bi M, Li D, Chen Z, Wang Y, Ren J, Zhang W. Foam sclerotherapy compared with liquid sclerotherapy for the treatment of lower extremity varicose veins: A protocol for systematic review and meta analysis. Medicine (Baltimore) 2020;99:e20332.
- c) Yiannakopoulou E. Safety Concerns for Sclerotherapy of Telangiectases, Reticular and Varicose Veins. Pharmacology 2016;98:62-9.
- d) Hamdan A. Management of varicose veins and venous insufficiency. JAMA 2012;308:2612-21.

5. Sclerotherapy periprocedural management

Query used for the literature search

(periprocedural) AND (sclerotherapy)

Main findings

overlay, obscure, block,

cover.

to the Article.

Allergic reactions following sclerotherapy of the lower limb varicose veins are extremely rare, therefore no fasting need is usually recommended before an injection.311After the procedure graduated compression is recommended in a heterogeneous way in the different guidelines. A recent review reported that post-sclerotherapy compression may bring clinical benefits at short-term follow-up. Nevertheless, more data are needed to identify proper type, class, length, and duration of compression.³⁸⁴ As for all varicose vein procedures, a careful thrombotic risk assessment must be performed in all patients. Compared to other procedures, sclerotherapy did not show an increased risk of thrombosis and it actually demonstrated a lower incidence of deep venous thrombosis in the first 30 days.³⁸⁵ No strong evidence-based data can be found by the authors regarding the real need of avoiding ultra-violet exposure after sclerotherapy. Yet, caution should be applied,

particularly in the high melanin content skin types. The authors were not able to identify literature specifying in an evidence-based way both the physical activity and the flying restrictions following sclerotherapy injection. On an empirical basis, Valsalva maneuver should be avoided right after the injection, while a normal physical activity can be restored few hours later, having care in avoiding direct leg trauma or forced limb position that might hamper a physiological drainage. Flying after the procedure should be associated with the awareness of the related dehydration and blood viscosity risk increase, leading to proper patient hydration, eventual compression stockings use and physical activity on board. Further data are needed on this topic before releasing significant recommendations.

Analyzed literature possible biases

- Heterogeneous investigations in compression use.
- Lack of data on periprocedural life-style.

Suggested next research lines

Post-sclerotherapy sun exposure, long distance flights and lifestyle.

Related statement in layman's term for public vein-lymphatic awareness

Sclerotherapy injection must be accompanied by proper patient thrombotic risk assessment and life-style adaptation as per the evaluation of the expert physician.

Suggested pertinent extra readings

- a) De Maeseneer MG, Kakkos SK, Aherne T, Baekgaard N. Black S. Blomgren L. et al. European Society for Vascular Surgery (ESVS) 2022 Clinical Practice Guidelines on the Management of Chronic Venous Disease of the Lower Limbs. Eur J Vasc Endovasc Surg 2022;63:184-267.
- b) Bayer A, Kuznik N, Langan EA, Recke A, Recke AL, Faerber G, et al. Clinical outcome of short-term compression after sclerotherapy for telangiectatic varicose veins. J Vasc Surg Venous Lymphat Disord 2021;9:435-43.
- c) Campos Gomes CV, Prado Nunes MA, Navarro TP, Dardik A. Elastic compression after ultrasound-guided foam sclerotherapy in overweight patients does not improve primary venous hemodynamics outcomes. J Vasc Surg Venous Lymphat Disord 2020;8:110-7.
- d) Zubac D, Buoite Stella A, Morrison SA. Up in the Air: Evidence of Dehydration Risk and Long-Haul Flight on Athletic Performance. Nutrients 2020;12:2574.

FAKE-NEWS-FREE PHLEBOLOGY COMMUNICATION

6. Sclerotherapy and laser for C1 patients: indications and technical notes

Query used for the literature search

((indications)) AND (teleangectasia)) AND ((laser) OR (sclerotherapy))

Main findings

GIANESINI

International guidelines generally agree in considering sclerotherapy as the first line indication for CEAP C1 patients treatment, even if heterogeneity exists in the recommendation grade. A general agreement is found in the need of proper pre-treatment history and ultrasound scanning performance. Transdermal laser can be taken into consideration in case of allergy to the sclerosant, previous sclerotherapy side effects, needle-phobia. The skin type, the size and depth of the vessel is guiding the choice of the wavelength, of the spot size and of the radiant exposure. Laser treatment can be effective but no solid data demonstrate a superiority to sclerotherapy injection. while its performance is associated with potential significant periprocedural pain.7 A new trend toward multiwavelengths combination showed preliminary valuable outcomes to be confirmed in long follow-up and properly randomized studies. 386 A synergy between laser and sclerotherapy has been standardized under the method Crio Laser Crio Sclerotherapy with preliminary excellent aesthetic outcomes, to be validated in properly conducted randomized comparative trials.³⁸⁷ A recent Cochrane revision reported no superiority of any sclerosant compared to another or to laser. Low evidence suggest polidocanol might cause less pain, sodium tetradecyl sulfate more hyperpigmentation and matting.²⁰ Properly designed studies are needed to obtain a more evidence-based and reliable conclusion.

Analyzed literature possible biases

Heterogeneous data collection in terms of sclerotherapy and laser methology and objective outcome measures.

Suggested next research lines

Different sclerosants and lasers head to head comparison in homogeneous study populations.

Related statement in layman's term for public vein-lymphatic awareness

Sclerotherapy is the first-line treatment for leg anti-aesthetic veins. Specific lasers use can be taken into consideration for vessel smaller than 1 mm.

Suggested pertinent extra readings

- a) De Maeseneer MG, Kakkos SK, Aherne T, Baekgaard N, Black S, Blomgren L, *et al.* Editor's Choice European Society for Vascular Surgery (ESVS) 2022 Clinical Practice Guidelines on the Management of Chronic Venous Disease of the Lower Limbs . Eur J Vasc Endovasc Surg 2022;63:184-267.
- b) Gibson K, Gunderson K. Liquid and Foam Sclerotherapy for Spider and Varicose Veins. Surg Clin North Am 2018;98:415-29.
- c) Watson JJ, Mansour MA. Cosmetic sclerotherapy. J Vasc Surg Venous Lymphat Disord 2017;5:437-45.
- d) Meesters AA, Pitassi LH, Campos V, Wolkerstorfer A, Dierickx CC. Transcutaneous laser treatment of leg veins. Lasers Med Sci 2014;29:481-92.

7. C1 laser treatment complications management

Query used for the literature search

(laser) AND (transdermal) AND (complication)

Main findings

Transdermal lasers for lower limb teleangectasias and reticular veins treatment require proper deep knowledge of the device, setting, clinical and hemodynamic scenario. Appropriate device type and patient selection is fundamental to avoid complications. Most common complications are burns, scarring, dyspigmentation, ocular injury, and infection. Burns can be the consequence of wrong setting leading to an excessive energy delivery. Another cause can be found in the improper use of cooling devices. A procedural sudden graying of the treated area suggests an overheating for which energy delivery should be stopped immediately. Crusts and ulcerations can appear days after the procedure and can represent a preliminary sign of further scarring and dyspigmentation. Careful balance in distancing the spots of energy delivery is important to avoid over heating as well as discontinuous treatment areas. Emollients and topical steroids can help the healing process.³⁸⁸ The eventual damage of the skin protective layer can favor infections: a related drug therapy is to be initiated promptly.³⁸⁹ Dyspigmentation in laser treatment can be characterized hypopigmentation and hyperpigmentation. The risk is higher in dark skinned and/or intensely tanned patients. Hypopigmentation can be covered by makeup or treated by melanin release stimulation by means of fractionated CO2 laser or narrow-band ultraviolet light treatments.390 Ultraviolet exposition for at least 2 weeks after the treatment is suggested. Superficial chemical peels and

GIANESINI

FAKE-NEWS-FREE PHLEBOLOGY COMMUNICATION

hydroquinone can favor the hyperpigmentation resolution. Accidental exposure of health professionals and patients to the laser emission must be taken into consideration as well. Use of a certified room and protective glasses is mandatory.³⁹¹

Analyzed literature possible biases

Unspecified operator expertise. Heterogeneous device settings.

Suggested next research lines

RCT on laser complications treatment options.

Related statement in layman's term for public vein-lymphatic awareness

Laser treatment of leg anti-aesthetic veins must be performed by highly expert physicians limiting possible complications such as skin burns and pigmentations.

Suggested pertinent extra readings

- a) Isedeh P, Kohli I, Al-Jamal M, Agbai ON, Chaffins M, Devpura S, *et al.* An in vivo model for postinflammatory hyperpigmentation: an analysis of histological, spectroscopic, colorimetric and clinical traits. Br J Dermatol 2016;174:862-8.
- b) Adamič M, Palmetun-Ekbäck M, Boixeda P. Guidelines of care for vascular lasers and intense pulse light sources from the European Society for Laser Dermatology. J Eur Acad Dermatol Venereol 2015;29:1661-78.
- c) Alam M, Warycha M. Complications of lasers and light treatments. Dermatol Ther. 2011;24:571-80.
- d) Metelitsa AI, Alster TS. Fractionated laser skin resurfacing treatment complications: a review. Dermatol Surg 2010;36:299-306.

8. Carboxytherapy / ozone therapy evidence in venouslymphatic disease management

Query used for the literature search

carboxytherapy / (ozone therapy) AND ((vein) OR (venous))

Main findings

Nowadays, carboxytherapy and ozone therapy for lower limb aesthetic treatments are on fashion in a progressively increasing number of countries and many commercials are found claiming a benefit in the early stages of lower limb venous and lymphatic disease. In reality, both carboxytherapy and ozone therapy have been in the market for decades, yet no solid evidence based data have been found

in support of this use. Our literature search reports just a limited literature for both carboxytherapy³⁹² and ozone therapy potential benefit and just for wound healing.³⁹³ Also in the ulcer context, more data and randomized comparative trials are needed before recommending the use of both carboxytherapy and ozone therapy. More research is also needed to explain and prove the mechanism of action of both carboxytherapy and ozone therapy in the context of aesthetic phlebology. While generally considered safe, these therapeutic approaches should be properly tested and monitored, as potential serious complications have been also reported.³⁹⁴ Both health and non-health professionals should be adequately informed about the lack of evidence in support of both carboxytherapy and ozone therapy for venous-lymphatic disorders.

Analyzed literature possible biases

No significant literature available.

Suggested next research lines

Properly conducted clinical trials in vein-lymphatic patients

Related statement in layman's term for public vein-lymphatic awareness

Up to the knowledge of this experts consensus, carboxytherapy and ozone therapy have not demonstrated to improve venous-lymphatic function and appearance.

Suggested pertinent extra readings

- a) Zhou YT, Zhao XD, Jiang JW, Li XS, Wu ZH. Ozone Gas Bath Combined with Endovenous Laser Therapy for Lower Limb Venous Ulcers: A Randomized Clinical Trial. J Invest Surg 2016;29:254-9.
- b) Solovăstru LG, Stîncanu A, De Ascentii A, Capparé G, Mattana P, Vâță D. Randomized, controlled study of innovative spray formulation containing ozonated oil and α-bisabolol in the topical treatment of chronic venous leg ulcers. Adv Skin Wound Care 2015;28:406-9.

9. Radiofrequency evidence in venous-lymphatic disease management

Query used for the literature search

(radiofrequency) AND ((teleangectasia) OR (spider veins) OR (reticular veins))

Main findings

Low energy percutaneous radiofrequency thermocoagulation has been used for many years now among the lower is document is protected by international copyright laws. No additional reproduction is authorized. It is permitted for personal use to download and save only one file and print only one copy of this Article. It is not permitted to distribute the electronic copy of the article through online internet and/or intranet file sharing systems, electronic mailing or any other means which may allow access The production of reprints for personal or commercial The creation of derivative works from the Article is not ublisher may post on the Article. It is not permitted to f part of the Article for any Commercial Use is not permitted. the Article.

limb teleangectasias available treatment options.³⁹⁵ The gold standard remains sclerotherapy, but radiofrequency was compared also to transdermal laser, showing a possible valuable alternative in specific cases characterized by small and superficial vessels.³⁹⁶ The literature is lacking properly conducted double-blind controlled clinical trials comparing the different laser modalities, therefore high grade recommendations cannot be done in favor of a specific laser or radiofrequency type, still leaving the gold standard role to sclerotherapy.³⁸⁸ Recently, radiofrequency has shown a potential role in synergy with sclerotherapy. but further investigations are needed.³⁹⁷

Analyzed literature possible biases

No significant literature available.

Suggested next research lines

Properly conducted clinical trials in vein-lymphatic pa-

Related statement in layman's term for public vein-lymphatic

Thermal coagulation of the vein can be an option in aesthetic leg vein treatment, but further data are needed before recommending it over sclerotherapy.

Suggested pertinent extra readings

a) Nakano LCU, Cacione DG, Baptista-Silva JC, Flumignan RL. Treatment for telangiectasias and reticular veins. Cochrane Database Syst Rev 2017;2017:CD012723.

10. False claims in aesthetic phlebology

Query used for the literature search

fake claims medicine

Main findings

In modern times, the culture of youth and beauty prevails. An "infodemic" is generated by commercials on products and treatments dedicated to improve the aesthetics, including leg veins appearance, delivering false claims.² Health and non health professionals should be informed that, according to the scientific literature, sclerotherapy remains the gold standard for lower limb aesthetic vein treatment and that laser and/or radiofrequency are not superior it. Potential synergy is developed by the combination of sclerotherapy and laser/radiofrequency, but solid scientific data are missing on the topic.²⁰ It is of paramount importance to rely only on expert physicians for the treatment, particularly considering teleangectasias and

11. SCLEROTHERAPY + AESTHETIC PHLEBOLOGY

Sclerotherapy is a safe and effective technique for therapeutic and aesthetic management of the leg veins. It remains the most frequently practiced approach around the world. Proper expertise is mandatory in its practice: indeed, poking a vein is an easy act many people can perform, while knowing where and how to poke and what to inject is a medical gesture requiring top knowledge. Similar consideration can be done for laser use in aesthetic phlebology: a growing practice, requiring proper expertise. Validated info are reported below and at the website

www.vwinfoundation.com/fake-news-free-project/

SCLEROTHERAPY and AESTHETIC PHLEBOLOGY

- Sclerotherapy is a safe effective therapy for leg veins affected by chronic venous disease, provided it is performed by experts professionals.
- Foam produced by expert hands, using proper syringes and method is standardized, reproducible, safe and effective.
- Sclerotherapy is indicated in all stages of leg chronic venous disease. It is absolutely contraindicated in case of known allergy to the sclerosant drug, acute deep venous thrombosis and pulmonary embolism, local infection in the injection area or systemic infection, long-lasting immobility, symptomatic right to left shunt in case of foam formulation. An expert physician must assess the single case for eligibility to sclerotherapy
- Up to 20% of cases can present post-injection hyperpigmentation. The phenomenon is usually transient.
- Sclerotherapy injection must be accompanied by proper patient thrombotic risk assessment and life-style adaptation as per the evaluation of the expert
- Sclerotherapy is the first-line treatment for leg anti-aesthetic veins. Specific lasers use can be taken into consideration for vessel smaller than 1 mm
- Laser treatment of leg anti-aesthetic veins must be performed by highly expert
- physicians limiting possible complications such as skin burns and pigmentations. Up to the knowledge of this experts consensus, carboxytherapy and ozone therapy have not demonstrated to improve venous-lymphatic function and appearance.
- Thermal coagulation of the vein can be an option in aesthetic leg vein treatment, but further data are needed before recommending it over sclerotherapy.
- No aesthetic vein treatment can be considered definitive since venous disease can present recurrence. A proper ultrasound scanning should always precede an aesthetic vein treatment

Figure 11.—Public vein-lymphatic awareness evidence-based statements in layman's terms regarding sclerotherapy and aesthetic phlebology.

reticular veins were found to be associated with deeper truncal varicosities in 26% of cases versus 14% in subjects without superficial hypertension signs.²¹ Also for this reason, a detailed clinical visit and venous ultrasound scanning must always precede the aesthetic treatment, in order to avoid undertreatment of the underlying venous disease. A false claim to be avoided is the one reporting a permanent resolution of the aesthetic complaint. Venous hypertension recurrence was reported in more than 60% of cases and it must be considered para-physiological in bipeds constantly overwhelmed by the force of gravity and by the aging process.³⁹⁸ Certainly, a proper aesthetic treatment should not be associated with a recurrence on the same or nearby anatomical districts in the short terms of few years. Proper lifestyle and follow-up visits with an expert physician are suggested to optimize the result and its perdurance (Figure 11).

Analyzed literature possible biases

Not applicable.

GIANESINI

Suggested next research lines

Real world data on misinformation in venous-lymphatic

Related statement in layman's term for public vein-lymphatic awareness

No aesthetic vein treatment can be considered definitive since venous disease can present recurrence. A proper ultrasound scanning should always precede an aesthetic vein treatment

Suggested pertinent extra readings

- a) Robledo I, Jankovic J. Media hype: Patient and scientific perspectives on misleading medical news. Mov Disord 2017;32:1319-23.
- b) Koblenzer CS. Psychosocial aspects of beauty: how and why to look good. Clin Dermatol 2003;21:473-5.

12. Lifestyle, sport, nutrition

1. Obesity, postural defects, physical inactivity impact on venous-lymphatic disease

Query used for the literature search

((obesity) AND (risk factor)) AND ((venous) OR (lym-

((weight bearing) AND (risk factor)) AND ((venous) OR (lymphatic))

((physical activity) AND (risk factor)) AND ((venous) OR (lymphatic))

Main findings

overlay, obscure,

Obesity might impact venous and lymphatic lower limb drainage to have led to the term "Phlebesity." Considering venous disorders affect potentially more than half of the population and obesity more than one quarter of it, the proper management of the condition is of paramount importance. A 2017 review demonstrated how obesity is an important risk factor for venous disease, and how obese patients affected by venous disease are more likely to be symptomatic. Moreover, obesity per se can represent a direct cause of venous hypertension.³⁹⁹ Unfortunately, many investigations are including obesity in the exclusion criteria for enrollment, therefore important data on the topic are still missing and should be encouraged in their collection.⁴⁰⁰ The way the weight is delivered on the feet is important as well in venous return pathophysiology. Indeed, a static foot dis-

order has been identified as a risk factor for chronic venous disease and vein-lymphatic experts are requested to assess also this aspect in their patient evaluation. 401 Activation of the lower limb muscular pump is of great importance as well. Perceived exertion, and quality of life is positively impacted by physical activity in venous disease patients. Yet, properly standardized and reproducible exercise protocols are still missing. 402 The importance of standardized exercise is seen also in the opposite effect of physical activity as a potential thrombo-embolic risk factor. 403

FAKE-NEWS-FREE PHLEBOLOGY COMMUNICATION

Analyzed literature possible biases

- Exclusion of obese patients from many venous-lymphatic investigations.
 - Not inclusion of static foot disorders as possible bias.
 - Lack of standardization in physical activity.

Suggested next research lines

Investigations taking into consideration the above mentioned bias.

Related statement in layman's term for public vein-lymphatic awareness

Obesity, postural defects, physical inactivity are risk factors for leg chronic venous disease.

Suggested pertinent extra readings

- a) Erdal ES, Demirgüç A, Kabalcı M, Demirtas H. Evaluation of physical activity level and exercise capacity in patients with varicose veins and chronic venous insufficiency. Phlebology 2021;36:636-43.
- b) Hall G, Laddu DR, Phillips SA, Lavie CJ, Arena R. A tale of two pandemics: How will COVID-19 and global trends in physical inactivity and sedentary behavior affect one another? Prog Cardiovasc Dis 2021;64:108-10.
- c) Lerebourg L, L'Hermette M, Menez C, Coquart J. The effects of shoe type on lower limb venous status during gait or exercise: A systematic review. PLoS One 2020;15:e0239787.
- d) Deol ZK, Lakhanpal S, Franzon G, Pappas PJ. Effect of obesity on chronic venous insufficiency treatment outcomes. J Vasc Surg Venous Lymphat Disord 2020;8:617-28.e.

2. Hormone replacement therapy impact on venouslymphatic disease

Query used for the literature search

(hormonal therapy) AND (vein)

(hormonal therapy) AND ((lymphedema) OR (lipedema))

GIANESINI

FAKE-NEWS-FREE PHLEBOLOGY COMMUNICATION

Main findings

Sex hormones have an effect on both the vein and lymphatic wall and in their venous and lymph content, therefore potentially leading to inflammation, reflux, oedema and thrombosis. Despite the popular belief, strong evidence-based data on the real risk of contraception and substitution hormonal therapy on venous and lymphatic disease are still missing according to these authors search. Two studies suggest increased risk of venous thromboembolism in oral contraceptive users who were already affected by chronic venous disease. Nevertheless, several biases limit the value of this conclusion. 404 The hormonal role has been pointed out by a recent review showing how venous thromboembolism remains one of the leading causes of maternal mortality, with a pregnancy and postpartum thrombotic incidence that has not decreased over the past two decades. 405 Recent data suggest transdermal hormonal administration can reduce the venous thrombo-embolic risk in menopausal women. Yet, risk/benefit analysis should be always performed carefully for each and every specific case. 406 The effect of estrogen on the lymphatic vessel remain unexplored up to our knowledge, vet, in a parallelism with the hormonal role in the arterial and venous system, the same hormones variation could significantly influence edema formation and lymphatic function.407 In a similar way, preliminary data suggest a hormonal role also in the lipedema pain context, yet without solid data defining the impact of an eventual hormonal therapy on the disease evolution. Further studies on this clinically impacting topic are encouraged. 408

Analyzed literature possible biases

Different drugs and regimens in heterogeneous popula-

Suggested next research lines

Clinical and lab assessment of different hormonal protocols in homogeneous study populations.

Related statement in layman's term for public vein-lymphatic awareness

Oral and injectable hormone use can increase the risk of venous thrombo-embolism. Transdermal administration can reduce the thrombo-embolic risk but more investigations are needed for a final recommendation.

Suggested pertinent extra readings

a) Badreddine J, Lee MH, Mishra K, Pope R, Kim JY, Hong SH, *et al.* Continuing perioperative estrogen therapy

does not increase venous thromboembolic events in transgender patients: a systematic review and meta-analysis. Eur Rev Med Pharmacol Sci 2022;26:2511-7.

b) Kaemmle LM, Stadler A, Janka H, von Wolff M, Stute P. The impact of micronized progesterone on cardiovascular events - a systematic review. Climacteric 2022;25:327-36.

3. Supplements for venous-lymphatic disease patients

Query used for the literature search

(supplement) AND (venous) (supplement) AND (lymphatic)

Main findings

The health market is flooded by nutritional supplements claiming benefits too often not properly demonstrated and moreover from products not properly validated. Differently from medications, supplements are regulated post-market with no regulatory body assessing the contents and safety before the selling to the consumer. The typical example is offered in the United States by the Dietary Supplement Health and Education Act for which the Food and Drug Administration consider the supplements as food. The Food and Drug administration gets involved in supplements only in case a supplement has already caused an health issue (https://www.fda.gov/ food/dietary-supplements). The topic is of significant importance considering over 70% of the United States population take some supplement regularly and that potential serious side effects have been already reported. 409 Properly produced and tested nutrients with antioxidant properties have recently demonstrated potentials in improving ulcer healing. Among these ones, omega-3 fatty acids, magnesium, zinc, vitamins A, C, D, probiotics and resveratrol. The benefit has been reported to be more evident in case of an initial deficiency. Nevertheless, because of several investigations biases, further studies are needed before recommending their use in the clinical practice.²⁹⁵ Preliminary data are suggesting potential effects of an anti-oxidant, anti-bacterial and anti-inflammatory supplement (hydroxytyrosol) on lymphedema, but also in this case more robust literature is needed to counteract inappropriate prescriptions. 410 "Nutravigilance" is a term indicating "the science and activities relating to the detection, assessment, understanding and prevention of adverse effects related to the use of a food, dietary supplement, or medical food": it is practice is of pivotal importance in all medical specialties and related scientific societies.411

April 2023

GIANESINI

FAKE-NEWS-FREE PHLEBOLOGY COMMUNICATION

Analyzed literature possible biases

Lack of properly conducted large studies on the different supplements.

Suggested next research lines

RCT including objective validated outcome measures.

Related statement in layman's term for public vein-lymphatic awareness

Up to the knowledge of this experts panel, no food, drink or supplement has scientifically demonstrated to improve venous-lymphatic circulation. Relying to the expert physician is of paramount importance before using whatever supplement.

Suggested pertinent extra readings

- a) Raposo A, Saraiva A, Ramos F, Carrascosa C, Raheem D, Bárbara R, et al. The Role of Food Supplementation in Microcirculation-A Comprehensive Review. Biology (Basel) 2021;10:616.
- b) Olas B, Urbańska K, Bryś M. Saponins as Modulators of the Blood Coagulation System and Perspectives Regarding Their Use in the Prevention of Venous Thromboembolic Incidents. Molecules 2020;25:5171.
- c) Sato Y. [Study of Formulation Development Based on the Pharmacokinetic Properties of Functional Food Components]. Yakugaku Zasshi 2019;139:341-7. [Japa-
- d) Olas B. Dietary Supplements with Antiplatelet Activity: A Solution for Everyone? Adv Nutr 2018;9:51-7.

4. Diet regimens for venous-lymphatic disease patients

Query used for the literature search

(diet) AND ((venous) OR (lymphedema) OR (lipedema))

Main findings

overlay, obscure, block,

to the Article.

Obesity is a recognized risk factor for lower limb venous disease, 181 while preliminary data are suggested that a low body mass index is associated with pelvic venous disorders. 400 In this context, body weight control by appropriate diet is of paramount importance, moreover considering that the inclusion of specific elements such as vitamin D and folic acid might even improve venous ulcer healing.⁴¹² Moreover, diet-induced obesity was recently find associated with lymphedema development, suggesting the body weight impact on both the venous and lymphatic drainage. 413 Proper nutrition demonstrated a possible role also in thrombosis management, particularly in COVID-19 time.414 Nevertheless, specific regimen diets have not been

compared head to head in homogenous study populations. limiting the possible recommendations on the topic. Empirically, a diet favoring proper hydration and low levels of oxidants could favor drainage fluidity and anti-inflammatory conditions, yet proper evidence is still needed and encouraged. Recent literature focused on a modified Mediterranean diet for favoring a body composition counteracting lipedema alterations and leading to an improvement in patients quality of life. Further investigations are needed also on this topic, focusing on specific nutritional regimens.⁴¹⁵

Analyzed literature possible biases

Lack of investigations on standardized nutritional regimen for specific venous and lymphatic drainage impairment conditions.

Suggested next research lines

Single component diet variation in homogeneous study populations in terms of vein/lymphatic drainage compromission.

Related statement in layman's term for public vein-lymphatic awareness

Up to the knowledge of this experts panel, no specific diet has been scientifically validated for venous-lymphatic improvement. A diet aimed to avoid obesity, oxidative stress and excessive venous-lymphatic dilation should be preferred and customized on the specific subject case.

Suggested pertinent extra readings

- a) Cooper ID, Crofts CAP, DiNicolantonio JJ, Malhotra A, Elliott B, Kyriakidou Y, et al. Relationships between hyperinsulinaemia, magnesium, vitamin D, thrombosis and COVID-19: rationale for clinical management. Open Heart 2020;7:e001356.
- b) Barber GA, Weller CD, Gibson SJ. Effects and associations of nutrition in patients with venous leg ulcers: A systematic review. J Adv Nurs 2018;74:774-87.
- c) Olas B. Dietary Supplements with Antiplatelet Activity: A Solution for Everyone? Adv Nutr 2018;9:51-7.
- d) Morelli VM, Lijfering WM, Bos MH, Rosendaal FR, Cannegieter SC. Lipid levels and risk of venous thrombosis: results from the MEGA-study. Eur J Epidemiol 2017;32:669-81.

5. Physical activity for venous-lymphatic disease patients

Query used for the literature search

(physical activity) AND (chronic venous disease) (physical activity) AND (lymphedema)

GIANESINI FAKE-NEWS-FREE PHLEBOLOGY COMMUNICATION

Main findings

Activation of the lower limb muscle masses is pivotal for venous-lymphatic drainage. The same activation of the thoraco-abdominal pump can influence venous-lymphatic return. Appropriate physical exercise activity demonstrated potentials in both subjective⁴¹⁶ and objective measures of leg drainage. Physical activity demonstrated to be a meaningful addition to compression in lower limb lymphedema patients, even in advanced stage.417 The need of an exercise regimen is included also in the latest indications for lipedema management. 418 Despite the potentials of physical exercise, the literature is still lacking properly collected data supporting the recommendation of a specific protocol for the different vein-lymphatic conditions and related stages. Future research should take into consideration standardization and reproducibility, in particular concerning intensity, frequency and time of the exercise. Sample size, blinding and disease severity homogeneity must also be taken into consideration.⁴¹⁹ Indeed, a recent publication focused on the importance of increasing adherence to methodological quality for physical activity report in order not to downgrade the results of available studies on the important topic of the physical exercise as health tool.420

Analyzed literature possible biases

Lack of standardization and reproducibility in the assessed exercise types.

Suggested next research lines

Validation of specific exercise protocols.

Related statement in layman's term for public vein-lymphatic awareness

Physical activity requiring progressive, gentle activation of leg calf muscle can facilitate venous drainage. Physical activity requiring sudden activation of the calf muscle, possible leg constriction or trauma can harm venous drainage. A specialist consult can help identifying the correct exercise type.

Suggested pertinent extra readings

- a) Schmidt AC, Gomes LP, Marinelli CM, Gomes RZ. Effects of strengthening the surae triceps muscle on venous pump function in chronic venous insufficiency. J Vasc Bras 2021;20:e20200197.
- b) Espeit L, Rimaud D, Le Mat F, Cudel C, Micol I, Bertoletti L, *et al.* Fatigue, physical activity and quality of life in people self-reporting symptoms of chronic

venous disease. J Vasc Surg Venous Lymphat Disord 2022;10:1147-1154.e1.

- c) Kiloatar H, Aras O, Korkmaz M, *et al.* An evaluation of quality of life, physical activity level and symptoms in patients with early stages of chronic venous disease. J Vasc Nurs 2021;39:108-13.
- d) Padberg FT Jr, Johnston MV, Sisto SA. Structured exercise improves calf muscle pump function in chronic venous insufficiency: a randomized trial. J Vasc Surg 2004;39:79-87.

6. Graduated compression in occupational and sport settings

Query used for the literature search

(compression stockings) AND (occupational) (compression stockings) AND (sport)

Main findings

Occupational activities characterize by prolonged standing up or sitting can lead to swelling and discomfort also in subjects not affected by venous insufficiency. Certified graduated compression stockings have demonstrated to potentially counteract both the related oedema and symptomatology. 421 Large studies are needed to assess the possibility of reducing the risk of developing chronic venous insufficiency in this population, together with the costefficacy of an appropriate compression prescription.⁴²² A recent randomized comparative trial demonstrated how 18-21 mmHg graduated compression stockings might be effective in occupational swelling and symptomatology control, yet further studies are needed to compare the effect of different compression types (graduated vs. progressive) and doses.⁴²³ Further investigations are needed also to define the objective benefit brought by certified graduated compression into the sport world. Heterogeneous outcomes have been reported on the topic also by the most recent reviews, with data showing no benefit⁴²⁴ while others demonstrated a positive impact on muscle performance and symptomatology.⁴²⁵ Specific research was done also on not athletic subjects reporting potential benefit of graduated compression on exercise performance also in this kind of population. 426 A strong focus on the type of compression used and of related physical activity should be developed in order to avoid reviewing data coming from too heterogeneous settings.

Analyzed literature possible biases

• Lack of standardization of «long standing up workers» definition.

logo, or other

rame or use framing techniques

post on the Article. It is not permitted to

terms of use which the Publisher

overlay, obscure,

• Heterogeneous sport activity and related compression type and dose.

Suggested next research lines

- Multicenter occupational studies in homogeneous study populations.
- Specific sport activities data review and implementa-

Related statement in layman's term for public vein-lymphatic awareness

Certified properly prescribed graduated compression can improve perceived exertion after walking and subjective comfort after prolonged sitting. Prescription by a healthprofessional is recommended.

Suggested pertinent extra readings

- a) Guedes PM, Saldanha NA, Matos PM, Carvalho FS, Veiga G, Norton P. Occupational leg edema-use of compression stockings. Porto Biomed J 2020;5:e093.
- b) Al Bimani SA, Gates LS, Warner M, Bowen C. Factors influencing return to play following conservatively treated ankle sprain: a systematic review. Phys Sportsmed 2019;47:31-46.
- c) Won YH, Ko MH, Kim DH. Intermittent pneumatic compression for prolonged standing workers with leg edema and pain. Medicine (Baltimore) 2021;100:e26639.
- d) Gianesini S, Raffetto JD, Mosti G, Maietti E, Sibilla MG, Zamboni P, et al. Volume control of the lower limb with graduated compression during different muscle pump activation conditions and the relation to limb circumference variation. J Vasc Surg Venous Lymphat Disord 2020;8:814-20.

7. Graduated compression during prolonged travels

Query used for the literature search

(graduated compression) AND (travel)

Main findings

Air travel longer than 4 hours has been recently confirmed to be a risk factor for venous thrombo-embolism, increasing proportionally with the same travel time. Patients with pre-existing venous disease and or other thrombotic risk factors might benefit from certified graduated compression use.427 The air travel is associate with an increased thromboembolism risk not only for the prolonged sitting position, but also for the pressurized cabin atmosphere characteristics leading to possible traveler hypoxia and dehydration.⁴²⁸ A recent review demonstrated that also after just 3 hours a benefit in edema and thrombotic risk management can be observed following the use of proper graduated compression. While high quality evidence supported the advantage in edema control, low quality data supported the compression use for thrombo-prophylaxis. Further studies are needed to clarify the objective benefit.⁴²⁹ Frequently, the topic of the long-travel potential impact on the venous system is contextualized only in the airline sector. Nevertheless, recent literature has brought attention to the possible impact also of long road travels and future investigations on the topic are encouraged to clarify the role of the sitting position versus the locomotion type. 430 Future investigations on long distance travel effects on venous-lymphatic circulation should be as standardized as possible in the data collection and includes same patients re-assessment considering the vast majority of investigations on this field enrolled the study population for only one trip, moreover with the assessment performed in different timings.431

Analyzed literature possible biases

Heterogenous timing in data collection.

Suggested next research lines

Multicenter data collection on homogenous study populations traveling not only by plane.

Related statement in layman's term for public vein-lymphatic awareness

Certified properly prescribed graduated compression stockings can reduce leg swelling after 4 hours flight. Patients at risk of venous-thromboembolism should wear certified compression stockings prescribed by an expert health-professional.

Suggested pertinent extra readings

- a) Clarke MJ, Broderick C, Hopewell S, Juszczak E, Eisinga A. Compression stockings for preventing deep vein thrombosis in airline passengers. Cochrane Database Syst Rev 2021;4:CD004002.
- b) Sachdeva A, Dalton M, Lees T. Graduated compression stockings for prevention of deep vein thrombosis. Cochrane Database Syst Rev 2018;11:CD001484.

8. Neuromuscular electrical stimulation evidence in venous-lymphatic disease management

Query used for the literature search

(electrical stimulation) AND (calf)

cover.

COPYRIGHT[©] 2023 EDIZIONI MINERVA MEDICA

GIANESINI FAKE-NEWS-FREE PHLEBOLOGY COMMUNICATION

Main findings

The medical market is offering several neuro-electrical stimulation devices aimed to improve venous drainage and decrease the thrombotic risk. Among these devices, too many are not validated by proper scientific investigations. A 2017 Cochrane analysis concluded that neuro-electrical stimulation showed no significant benefit in venous thrombo-prophylaxis compared to the traditional methods, but might bring some advantage versus no prophylaxis. Data in support of this statement are of low medium quality, therefore further investigations have been recommended.432 Different modalities of electrical stimulation are available and unidirectional high voltage pulsed current type demonstrated superiority in wounds healing.⁴³³ A recent randomized comparative trial involving 76 chronic venous disease patients, showed electrical stimulation benefits on femoral vein Time Averaged Mean Velocity, on Aberdeen Varicose Veins Ouestionnaire Score and on Venous Clinical Severity Score. 434 Similar data were reported in an observational study in the same year, using the device for 4-6 hours per day, for 6 weeks. 435 Future multi-center investigations should focus on specific different protocols and devices, while addressing also the minimum required time to obtain an effect. considering a multiple hours per day use could limit the patient compliance.

Analyzed literature possible biases

Devices and protocols heterogeneity.

Suggested next research lines

Multicenter different protocols and devices testing.

Related statement in layman's term for public vein-lymphatic awareness

Neuromuscular electrical stimulation has shown preliminary evidence of potential benefit in leg venous drainage. More data are needed to validate its use, for which an indication of the expert physician is suggested.

Suggested pertinent extra readings

- a) Palmieri B, Vadalà M, Laurino C. Electromedical devices in wound healing management: a narrative review. J Wound Care 2020;29:408-18.
- b) Vena D, Rubianto J, Popovic MR, Fernie GR, Yadollahi A. The Effect of Electrical Stimulation of the Calf Muscle on Leg Fluid Accumulation over a Long Period of Sitting. Sci Rep 2017;7:6055.

9. Aquatic activity evidence in venous-lymphatic disease management

Query used for the literature search

((hydrotherapy)) OR (balneotherapy)) AND ((venous) OR (lymphatic))

Main findings

The potential benefit brought by aquatic immersion for lower limb venous-lymphatic disorders have been known since the ancient times. The physical, thermal and chemical properties of the aquatic environment can all be involved in this process. vet proper data collection is needed to move from empiricism toward evidence-based science. This concept has been clearly underlined by two recent reviews focusing on the venous and on the lymphatic context, respectively. In particular, for the venous aspects, moderate- to low-certainty evidence showed balneotherapy may result in a moderate improvement in pain, quality of life and skin pigmentation, while no clear effect on disease severity signs and symptoms score. adverse effects, leg ulcers and oedema were reported. 436 The analysis focusing on the lymphatic system showed the lack of clear evidence favoring aquatic vs. land-based exercises. yet with a clear lack of properly performed investigations on lower limb lymphedema. 437 A standardized and reproducible protocol of aquatic exercise for lower limb venous-lymphatic patients was presented in 2017, demonstrating benefits in lower limb volume, symptomatology and ankle range of motion improvement. 438 The same exercise protocol was tested inside and outside the aquatic environment, demonstrating the advantage of the water immersion context. 439 Another recent randomized trial showed the benefit of balneotherapy in advanced chronic venous disease patients in terms of clinical status improvement and quality of life, pointing out the rapidly occurring benefit within the 3 months of activity initiation, with a slower improvement rate from 3 months to 2 years.⁴⁴⁰ Further investigations are needed to standardize at best the type of aquatic activity favoring the most the venous and/or lymphatic system, based also on the different disease stages.

Analyzed literature possible biases

Lack of standardization in the aquatic protocols.

Suggested next research lines

Multicenter trials involving the same standardized protocol.

Related statement in layman's term for public vein-lymphatic awareness

Specifically standardized aquatic exercises demonstrated to be beneficial for leg venous-lymphatic drainage. SPA/

is document is protected by international copyright laws. No additional reproduction is authorized. It is permitted for personal use to download and save only one file and print only one copy of this Article for any purpose. It is not permitted to distribute the electronic copy of the article through online internet and/or intranet file sharing systems, electronic mailing or any other means which may allow access the Article. The creation of derivative works from the Article. The creation of derivative works from the Article for any Commercial Use is not permitted. The creation of derivative works from the Article for any Commercial Use is not permitted. The creation of derivative works from the Article is not ublisher may post on the Article. It is not permitted to f

aquatic not specific walks are still needing proper scientific validation.

Suggested pertinent extra readings

- a) Thibert A, Briche N, Vernizeau BD, Mougin-Guillaume F, Béliard S; Therapeutic Patient Education Working Group of the French Society of Vascular Medicine. Systematic review of adapted physical activity and therapeutic education of patients with chronic venous disease. J Vasc Surg Venous Lymphat Disord 2022;10:1385-400.
- b) Stier-Jarmer M, Throner V, Kirschneck M, Frisch D, Schuh A. [Effects of Kneipp Therapy: A Systematic Review of Current Scientific Evidence (2000-2019)]. Complement Med Res 2021;28(2):146-59. [German].
- c) Badtieva VA, Trukhacheva NV, Savin EA. [The modern trends in the treatment and prevention of lymphedema of the lower extremities]. Vopr Kurortol Fizioter Lech Fiz Kult 2018;95:54-61. [Russian].
- d) Carpentier PH, Satger B. Randomized trial of balneotherapy associated with patient education in patients with advanced chronic venous insufficiency. J Vasc Surg 2009;49:163-70.

10. False claims on lifestyle for potential venous-lymphatic benefit

Query used for the literature search

(life-style) AND ((venous) OR (lymphatic)); (false claims) AND ((venous) OR (lymphatic))

(disinformation) AND ((venous) OR (lymphatic))

Main findings

Health misinformation can be defined as a "health-related claim that is based on anecdotal evidence, false, or misleading owing to the lack of existing scientific knowledge" and it has been representing an exponentially growing issue in the digital and social network era.441 Lower limb venous and lymphatic disease is affected by this "infodemic" phenomenon, with many potentially false claims also regarding the related life-style, such as high-heel use, crossing leg habit, sun and warm exposure, and so much more. Concerning the high-heel use, preliminary evidence suggest a potential impairment of the venous valvular-calf pump function indeed. Yet, more studies are needed for a final recommendation on the exact shoe type and disease stage contraindication.⁴⁴² Crossing legs demonstrated showed an impact on arterial share stress, but data are still needed regarding venous hemodynamics.⁴⁴³ A not excessive sun exposure actually demonstrated a possible protective role against venous thromboembolism,444 while im-

12. LIFE-STYLE, SPORT, NUTRITION

Life-style, sport & nutrition can all be considered like drugs: harmful or helpful based on how they are practiced. Evidence-based statements on the related venous-lymphatic field are reported. Insights available here: www.wwinfoundation.com/fake-news-free-project/.



LIFE-STYLE, SPORT, NUTRITION

- Obesity, postural defects, physical inactivity are risk factors for leg chronic venous disease.
- Oral and injectable hormone use can increase the risk of venous thromboembolism. Transdermal administration can reduce the thrombo-embolic risk but more investigations are needed for a final recommendation.
- Up to the knowledge of this experts panel, no food, drink or supplement has
 scientifically demonstrated to improve venous-lymphatic circulation. Relying
 to the expert physician is of paramount importance before using whatever
 supplement.
- 4. Up to the knowledge of this experts panel, no specific diet has been scientifically validated for venous-lymphatic improvement. A diet aimed to avoid obesity, oxidative stress and excessive venous-lymphatic dilation should be preferred and customized on the specific subject case.
- 5. Physical activity requiring progressive, gentle activation of leg calf muscle can facilitate venous drainage. Physical activity requiring sudden activation of the calf muscle, possible leg constriction or trauma can harm venous drainage. A specialist consult can help identifying the correct exercise type.
- Certified properly prescribed graduated compression can improve perceived exertion after walking and subjective comfort after prolonged sitting. Prescription by a health-professional is recommended.
- Certified properly prescribed graduated compression stockings can reduce leg swelling after 4 hours flight. Patients at risk of venous-thromboembolism should wear certified compression stockings prescribed by an expert healthprofessional.
- Neuromuscular electrical stimulation has shown preliminary evidence of potential benefit in leg venous drainage. More data are needed to validate its use, for which an indication of the expert physician is suggested.
- Specifically standardized aquatic exercises demonstrated to be beneficial for leg venous-lymphatic drainage. SPA/aquatic not specific walks are still needing proper scientific validation.
- Medical information is heavily subjected to fake news: relying always on validated scientific papers and experts health professionals is crucial.

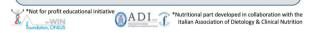

Figure 12.—Public vein-lymphatic awareness evidence-based statements in layman's terms regarding life-style, sport and nutrition for vein-lymphatic patients.

mersion in hot water confirmed the venous dilation, but actually showed an increase in the flow velocity. 445 A recent investigation identified seven modifiable independent predictors of lower limb varicosities development; frequent lifting of heavy objects, drinking <5 cups of water/day, infrequent/no consumption of fiber-rich food, standing more than 4 h/day, irregular defecation habit, sleeping less than 8 h/day, and smoking. 446 All these data needs further larger investigations before coming to a strong recommendation in terms of life-style and, so far, not much has changed from the Edimburgh Vein Study showing no consistent relationship with any lifestyle factor.447 It is the hope of the all the authors of the present work that this document will stimulate colleagues from all around the world to keep moving from not validated claims to scientific facts, from empiricism to evidence based data (Figure 12).

GIANESINI

FAKE-NEWS-FREE PHLEBOLOGY COMMUNICATION

Analyzed literature possible biases

Lack of multicenter analysis on false claims and life-style topics for venous-lymphatic disease management.

Suggested next research lines

Detection of the most common false claims and evidence based analysis.

Related statement in layman's term for public vein-lymphatic awareness

Medical information is heavily subjected to fake news: relying always on validated scientific papers and experts health professionals is crucial.

Suggested pertinent extra readings

- a) Ogoh S, Nagaoka R, Mizuno T, Kimura S, Shidahara Y, Ishii T, *et al.* Acute vascular effects of carbonated warm water lower leg immersion in healthy young adults. Physiol Rep 2016;4:e13046.
- b) Soot LC, Moneta GL, Edwards JM. Vascular surgery and the Internet: a poor source of patient-oriented information. J Vasc Surg 1999;30:84-91.

References

- 1. Schmidt AL, Zollo F, Del Vicario M, Bessi A, Scala A, Caldarelli G, *et al.* Anatomy of news consumption on Facebook. Proc Natl Acad Sci USA 2017:114:2035
- **2.** Waszak P, Kasprzycka-Waszak W, Kubanek A. The spread of medical fake news in social media The pilot quantitative study. Health Policy Technol 2018;7:115-8.
- **3.** Brashier NM, Schacter DL. Aging in an Era of Fake News. Curr Dir Psychol Sci 2020;29:316-23.
- **4.** Naeem SB, Bhatti R, Khan A. An exploration of how fake news is taking over social media and putting public health at risk. Health Info Libr J 2021;38:143-9.
- **5.** Wang Y, McKee M, Torbica A, Stuckler D. Systematic Literature Review on the Spread of Health-related Misinformation on Social Media. Soc Sci Med 2019;240:112552.
- **6.** Carrion-Alvarez D, Tijerina-Salina PX. Fake news in COVID-19: A perspective. Health Promot Perspect 2020;10:290-1.
- 7. Gianesini S, Obi A, Onida S, Baccellieri D, Bissacco D, Borsuk D, *et al.* Global guidelines trends and controversies in lower limb venous and lymphatic disease: narrative literature revision and experts' opinions following the vWINter international meeting in Phlebology, Lymphology & Aesthetics, 23-25 January 2019. Phlebology 2019;34(Suppl):4-66.
- **8.** Alsaigh T, Fukaya E. Varicose Veins and Chronic Venous Disease. Cardiol Clin 2021;39:567-81.
- 9. Dua A, Desai SS, Heller JA. The Impact of Race on Advanced Chronic Venous Insufficiency. Ann Vasc Surg 2016;34:152-6.
- **10.** Salim S, Machin M, Patterson BO, Onida S, Davies AH. Global Epidemiology of Chronic Venous Disease: A Systematic Review With Pooled Prevalence Analysis. Ann Surg 2021;274:971-6.
- 11. Moffatt C, Keeley V, Quere I. The Concept of Chronic Edema-A Neglected Public Health Issue and an International Response: the LIM-PRINT Study. Lymphat Res Biol 2019;17:121-6.

- 12. Mortimer PS. Evaluation of lymphatic function: abnormal lymph drainage in venous disease. Int Angiol 1995;14(Suppl 1):32-5.
- **13.** Partsch H, Lee B. Phlebology and lymphology—a family affair. Phlebology 2014;29:645-7.
- **14.** Scherer K, Khilnani N. Evaluation and Management of Patients with Leg Swelling: Therapeutic Options for Venous Disease and Lymphedema. Semin Intervent Radiol 2021;38:189-93.
- **15.** Gasparis AP, Kim PS, Dean SM, Khilnani NM, Labropoulos N. Diagnostic approach to lower limb edema. Phlebology 2020;35:650-5.
- **16.** Dean SM, Valenti E, Hock K, Leffler J, Compston A, Abraham WT. The clinical characteristics of lower extremity lymphedema in 440 patients. J Vasc Surg Venous Lymphat Disord 2020;8:851-9.
- 17. Farrow W. Phlebolymphedema-a common underdiagnosed and undertreated problem in the wound care clinic. J Am Col Certif Wound Spec 2010:2:14-23.
- 18. Van Bellen B, Gross WS, Verta MJ Jr, Yao JS, Bergan JJ. Lymphatic disruption in varicose vein surgery. Surgery 1977;82:257-9.
- **19.** Suzuki M, Unno N, Yamamoto N, Nishiyama M, Sagara D, Tanaka H, *et al.* Impaired lymphatic function recovered after great saphenous vein stripping in patients with varicose vein: venodynamic and lymphodynamic results. J Vasc Surg 2009;50:1085-91.
- **20.** Nakano LC, Cacione DG, Baptista-Silva JC, Flumignan RL. Treatment for telangiectasias and reticular veins. Cochrane Database Syst Rev 2021;10:CD012723.
- **21.** Ruckley CV, Evans CJ, Allan PL, Lee AJ, Fowkes FG. Telangiectasia in the Edinburgh Vein Study: epidemiology and association with trunk varices and symptoms. Eur J Vasc Endovasc Surg 2008;36:719-24.
- **22.** Criqui MH, Jamosmos M, Fronek A, Denenberg JO, Langer RD, Bergan J, *et al.* Chronic venous disease in an ethnically diverse population: the San Diego Population Study. Am J Epidemiol 2003;158:448-56.
- **23.** Alavi A, Sibbald RG, Phillips TJ, Miller OF, Margolis DJ, Marston W, *et al.* What's new: Management of venous leg ulcers: Treating venous leg ulcers. J Am Acad Dermatol 2016;74:643-64, quiz 665-6.
- **24.** Kolluri R, Lugli M, Villalba L, Varcoe R, Maleti O, Gallardo F, *et al.* An estimate of the economic burden of venous leg ulcers associated with deep venous disease. Vasc Med 2022;27:63-72.
- **25.** Phillips CJ, Humphreys I, Thayer D, Elmessary M, Collins H, Roberts C, *et al.* Cost of managing patients with venous leg ulcers. Int Wound J 2020;17:1074-82.
- **26.** Pruszczyk P, Skowrońska M, Ciurzyński M, Kurnicka K, Lankei M, Konstantinides S. Assessment of pulmonary embolism severity and the risk of early death. Pol Arch Intern Med 2021;131:16134.
- 27. Gómez-Outes A, Terleira-Fernández AI, Lecumberri R, Suárez-Gea ML, Calvo-Rojas G, Vargas-Castrillón E. Causes of Death in Patients with Venous Thromboembolism Anticoagulated with Direct Oral Anticoagulants: A Systematic Review and Meta-Analysis. Semin Thromb Hemost 2018;44:377-87.
- **28.** Gabbai-Armelin PR, de Oliveira AB, Ferrisse TM, Sales LS, Barbosa ER, Miranda ML, *et al.* COVID-19 (SARS-CoV-2) infection and thrombotic conditions: A systematic review and meta-analysis. Eur J Clin Invest 2021;51:e13559.
- **29.** Yoo HH. Thrombolysis in Pulmonary Embolism: Octagenarians Deserve More Attention! Arq Bras Cardiol 2022;118:75-6.
- **30.** The Lancet Haematology. Thromboembolism: an under appreciated cause of death. Lancet Haematol 2015;2:e393.
- **31.** Montagnana M, Favaloro EJ, Franchini M, Guidi GC, Lippi G. The role of ethnicity, age and gender in venous thromboembolism. J Thromb Thrombolysis 2010;29:489-96.
- **32.** Tzoran I, Hoffman R, Monreal M. Hemostasis and Thrombosis in the Oldest Old. Semin Thromb Hemost 2018;44:624-31.
- **33.** Engbers MJ, van Hylckama Vlieg A, Rosendaal FR. Venous thrombosis in the elderly: incidence, risk factors and risk groups. J Thromb Haemost 2010;8:2105-12.

GIANESINI

COPYRIGHT[©] 2023 EDIZIONI MINERVA MEDICA

FAKE-NEWS-FREE PHLEBOLOGY COMMUNICATION

- **34.** Yuan X, Tong X, Wang Y, Wang H, Wang L, Xu X. Coagulopathy in elderly patients with coronavirus disease 2019. Aging Med (Milton) 2020;3:260-5.
- **35.** Chaitidis N, Kokkinidis DG, Papadopoulou Z, Hasemaki N, Attaran R, Bakoyiannis C. Management of Post-thrombotic Syndrome: A Comprehensive Review. Curr Pharm Des 2022;28:550-9.
- **36.** Kahn SR. The post-thrombotic syndrome. Hematology (Am Soc Hematol Educ Program) 2016:2016:413-8.
- **37.** Ashrani AA, Heit JA. Incidence and cost burden of post-thrombotic syndrome. J Thromb Thrombolysis 2009;28:465-76.
- **38.** Gautam G, Sebastian T, Klok FA. How to Differentiate Recurrent Deep Vein Thrombosis from Postthrombotic Syndrome. Hamostaseologie 2020;40:280-91.
- **39.** Stevens H, Peter K, Tran H, McFadyen J. Predicting the Risk of Recurrent Venous Thromboembolism: Current Challenges and Future Opportunities. J Clin Med 2020;9:1582.
- **40.** de Moreuil C, Le Mao R, Le Moigne E, Pan-Petesch B, Tromeur C, Hoffmann C, *et al.* Long-term recurrence risk after a first venous thromboembolism in men and women under 50 years old: A French prospective cohort. Eur J Intern Med 2021;84:24-31.
- **41.** Wiegers HM, Knijp J, van Es N, Coppens M, Moll S, Klok FA, *et al.* Risk of recurrence in women with venous thromboembolism related to estrogen-containing contraceptives: systematic review and meta-analysis. J Thromb Haemost 2022;20:1158-65.
- **42.** Seligsohn U, Lubetsky A. Genetic susceptibility to venous thrombosis. N Engl J Med 2001;344:1222-31.
- **43.** Darlow J, Mould H. Thrombophilia testing in the era of direct oral anticoagulants. Clin Med (Lond) 2021;21:e487-91.
- **44.** Roldan V, Lecumberri R, Muñoz-Torrero JF, Vicente V, Rocha E, Brenner B, *et al.*; RIETE Investigators. Thrombophilia testing in patients with venous thromboembolism. Findings from the RIETE registry. Thromb Res 2009;124:174-7.
- **45.** Carroll BJ, Piazza G. Hypercoagulable states in arterial and venous thrombosis: When, how, and who to test? Vasc Med 2018;23:388-99.
- **46.** Paschos GK, FitzGerald GA. Circadian clocks and vascular function. Circ Res 2010;106:833-41.
- **47.** García-Honduvilla N, Asúnsolo Á, Ortega MA, Sainz F, Leal J, Lopez-Hervas P, *et al.* Increase and Redistribution of Sex Hormone Receptors in Premenopausal Women Are Associated with Varicose Vein Remodelling. Oxid Med Cell Longev 2018;2018:3974026.
- **48.** Labropoulos N, Jasinski PT, Adrahtas D, Gasparis AP, Meissner MH. A standardized ultrasound approach to pelvic congestion syndrome. Phlebology 2017;32:608-19.
- **49.** Montminy ML, Thomasson JD, Tanaka GJ, Lamanilao LM, Crim W, Raju S. A comparison between intravascular ultrasound and venography in identifying key parameters essential for iliac vein stenting. J Vasc Surg Venous Lymphat Disord 2019;7:801-7.
- **50.** Masuda E, Ozsvath K, Vossler J, Woo K, Kistner R, Lurie F, *et al.* The 2020 appropriate use criteria for chronic lower extremity venous disease of the American Venous Forum, the Society for Vascular Surgery, the American Vein and Lymphatic Society, and the Society of Interventional Radiology. J Vasc Surg Venous Lymphat Disord 2020;8:505-525.e4.
- **51.** Gianesini S, Menegatti E, Sisini F, Occhionorelli S, Annoni F, Lee BB, *et al.* Comparison Between Duplex Ultrasound and Multigate Quality Doppler Profile Software in the Assessment of Lower Limb Perforating Vein Direction. Eur J Vasc Endovasc Surg 2018;55:688-93.
- **52.** Gianesini S, Sisini F, Di Domenico G, Secchiero J, Malagoni AM, Menegatti E, *et al.* Lower limbs venous kinetics and consequent impact on drainage direction. Phlebology 2018;33:107-14.
- **53.** Cappelli M, Molino Lova R, Ermini S, Zamboni P. Hemodynamics of the sapheno-femoral junction. Patterns of reflux and their clinical implications. Int Angiol 2004;23:25-8.
- **54.** Tisato V, Zauli G, Gianesini S, Menegatti E, Brunelli L, Manfredini R, *et al.* Modulation of circulating cytokine-chemokine profile in patients

- affected by chronic venous insufficiency undergoing surgical hemodynamic correction, J Immunol Res 2014;2014;473765.
- **55.** Robertson LA, Evans CJ, Lee AJ, Allan PL, Ruckley CV, Fowkes FG. Incidence and risk factors for venous reflux in the general population: Edinburgh Vein Study. Eur J Vasc Endovasc Surg 2014;48:208-14.
- **56.** Rozenblit AM, Ricci ZJ, Tuvia J, Amis ES Jr. Incompetent and dilated ovarian veins: a common CT finding in asymptomatic parous women. AJR Am J Roentgenol 2001;176:119-22.
- **57.** Geersing GJ, Cazemier S, Rutten F, Fitzmaurice DA, Hoes AW. Incidence of superficial venous thrombosis in primary care and risk of subsequent venous thromboembolic sequelae: a retrospective cohort study performed with routine healthcare data from the Netherlands. BMJ Open 2018;8:e019967.
- **58.** Quéré I, Leizorovicz A, Galanaud JP, Presles E, Barrellier MT, Becker F, *et al.*; Prospective Observational Superficial Thrombophlebitis (POST) Study Investigators. Superficial venous thrombosis and compression ultrasound imaging. J Vasc Surg 2012;56:1032-8.e1.
- **59.** Smith ZT, Bagley AR, Guy D, Preston L, Ali NS. Ultrasound Imaging of Superficial Venous Thrombosis in the Upper and Lower Extremities: Closing the Gap Between Clinical Management Guidelines and Ultrasound Practice Parameters. J Ultrasound Med 2022;41:535-42.
- **60.** Needleman L, Cronan JJ, Lilly MP, Merli GJ, Adhikari S, Hertzberg BS, *et al.* Ultrasound for Lower Extremity Deep Venous Thrombosis: Multidisciplinary Recommendations From the Society of Radiologists in Ultrasound Consensus Conference. Circulation 2018;137:1505-15.
- **61.** Beller E, Becher M, Meinel FG, Kröger JC, Rajagopal R, Höft R, *et al.* Prevalence and predictors of alternative diagnoses on whole-leg ultrasound negative for acute deep venous thrombosis. BMC Med Imaging 2020;20:127.
- **62.** Heller T, Becher M, Kröger JC, Beller E, Heller S, Höft R, *et al.* Isolated calf deep venous thrombosis: frequency on venous ultrasound and clinical characteristics. BMC Emerg Med 2021;21:126.
- **63.** Goodacre S, Sampson F, Thomas S, van Beek E, Sutton A. Systematic review and meta-analysis of the diagnostic accuracy of ultrasonography for deep vein thrombosis. BMC Med Imaging 2005;5:6.
- **64.** Barleben A, Bandyk DF. Interpretation of peripheral venous duplex testing. Semin Vasc Surg 2013;26:111-9.
- **65.** Selis JE, Kadakia S. Venous Doppler sonography of the extremities: a window to pathology of the thorax, abdomen, and pelvis. AJR Am J Roentgenol 2009;193:1446-51.
- **66.** Abu-Yousef MM, Mufid M, Woods KT, Brown BP, Barloon TJ. Normal lower limb venous Doppler flow phasicity: is it cardiac or respiratory? AJR Am J Roentgenol 1997;169:1721-5.
- **67.** Metzger PB, Rossi FH, Kambara AM, Izukawa NM, Saleh MH, Pinto IM, *et al.* Criteria for detecting significant chronic iliac venous obstructions with duplex ultrasound. J Vasc Surg Venous Lymphat Disord 2016:4:18-27.
- **68.** Denault AY, Aldred MP, Hammoud A, Zeng YH, Beaubien-Souligny W, Couture EJ, *et al.* Doppler Interrogation of the Femoral Vein in the Critically Ill Patient: The Fastest Potential Acoustic Window to Diagnose Right Ventricular Dysfunction? Crit Care Explor 2020;2:e0209.
- **69.** Kakish ME, Abu-Yousef MM, Brown PB, Warnock NG, Barloon TJ, Pelsang RE. Pulsatile lower limb venous Doppler flow: prevalence and value in cardiac disease diagnosis. J Ultrasound Med 1996;15:747-53.
- **70.** McClure MJ, Kelly BE, Campbell NS, Blair PH. Duplex Doppler ultrasonography of lower limb veins: detection of cardiac abnormalities. Clin Radiol 2000;55:533-6.
- **71.** Michiels JJ, Moosdorff W, Maasland H, Michiels JM, Lao MU, Neumann HA, *et al.* Duplex ultrasound, clinical score, thrombotic risk, and D-dimer testing for evidence based diagnosis and management of deep vein thrombosis and alternative diagnoses in the primary care setting and outpatient ward. Int Angiol 2014;33:1-19.
- **72.** Meissner MH. Duplex follow-up of patients with DVT: does it have clinical significance? Semin Vasc Surg 2001;14:215-21.

GIANESINI FAKE-NEWS-FREE PHLEBOLOGY COMMUNICATION

- **73.** Righini M, Van Es J, Den Exter PL, Roy PM, Verschuren F, Ghuysen A, *et al.* Age-adjusted D-dimer cutoff levels to rule out pulmonary embolism: the ADJUST-PE study. JAMA 2014;311:1117-24.
- **74.** Pieralli F, Pomero F, Giampieri M, Marcucci R, Prisco D, Luise F, *et al.* Incidence of deep vein thrombosis through an ultrasound surveillance protocol in patients with COVID-19 pneumonia in non-ICU setting: A multicenter prospective study. PLoS One 2021;16:e0251966.
- **75.** Radaideh Q, Patel NM, Shammas NW. Iliac vein compression: epidemiology, diagnosis and treatment. Vasc Health Risk Manag 2019;15:115-22.
- **76.** Gagne PJ, Tahara RW, Fastabend CP, Dzieciuchowicz L, Marston W, Vedantham S, *et al.* Venography versus intravascular ultrasound for diagnosing and treating iliofemoral vein obstruction. J Vasc Surg Venous Lymphat Disord 2017;5:678-87.
- 77. Lorenção de Almeida B, Rossi FH, Guerra de Moraes Rego Sousa A, Kambara AM, Izukawa NM, Beteli CB, *et al.* Correlation between venous pressure gradients and intravascular ultrasound in the diagnosis of iliac vein compression syndrome. J Vasc Surg Venous Lymphat Disord 2018:6:492-9.
- **78.** Toh MR, Tang TY, Lim HH, Venkatanarasimha N, Damodharan K. Review of imaging and endovascular intervention of iliocaval venous compression syndrome. World J Radiol 2020;12:18-28.
- **79.** O'Donnell TF Jr, Allison GM, Iafrati MD. A systematic review of guidelines for lymphedema and the need for contemporary intersocietal guidelines for the management of lymphedema. J Vasc Surg Venous Lymphat Disord 2020;8:676-84.
- **80.** Amato AC, Saucedo DZ, Santos KD, Benitti DA. Ultrasound criteria for lipedema diagnosis. Phlebology 2021;36:651-8.
- **81.** Iker E, Mayfield CK, Gould DJ, Patel KM. Characterizing Lower Extremity Lymphedema and Lipedema with Cutaneous Ultrasonography and an Objective Computer-Assisted Measurement of Dermal Echogenicity. Lymphat Res Biol 2019;17:525-30.
- **82.** Mander A, Venosi S, Menegatti E, Byung-Boong L, Neuhardt D, Maietti E, *et al.* Upper limb secondary lymphedema ultrasound mapping and characterization. Int Angiol 2019;38:334-42.
- **83.** Forte AJ, Huayllani MT, Boczar D, Cinotto G, McLaughlin SA. Ultrasound Elastography Use in Lower Extremity Lymphedema: A Systematic Review of the Literature. Cureus 2019;11:e5578.
- **84.** Jones JW, McCullough LB. Discovering overtreatment: second-opinion dilemma. J Vasc Surg 2014;60:1690-2.
- **85.** Davies HO, Popplewell M, Darvall K, Bate G, Bradbury AW. A review of randomised controlled trials comparing ultrasound-guided foam sclerotherapy with endothermal ablation for the treatment of great saphenous varicose veins. Phlebology 2016;31:234-40.
- **86.** Bellmunt-Montoya S, Escribano JM, Pantoja Bustillos PE, Tello-Díaz C, Martinez-Zapata MJ. CHIVA method for the treatment of chronic venous insufficiency. Cochrane Database Syst Rev 2021;9:CD009648.
- **87.** Farah MH, Nayfeh T, Urtecho M, Hasan B, Amin M, Sen I, *et al.* A systematic review supporting the Society for Vascular Surgery, the American Venous Forum, and the American Vein and Lymphatic Society guidelines on the management of varicose veins. J Vasc Surg Venous Lymphat Disord 2022;10:1155-71.
- **88.** Whing J, Nandhra S, Nesbitt C, Stansby G. Interventions for great saphenous vein incompetence. Cochrane Database Syst Rev 2021;8:CD005624.
- **89.** Tan MK, Sutanto SA, Onida S, Davies AH. The Relationship Between Vein Diameters, Clinical Severity, and Quality of Life: A Systematic Review. Eur J Vasc Endovasc Surg 2019;57:851-7.
- **90.** Sutzko DC, Andraska EA, Obi AT, Sadek M, Kabnick LS, Wakefield TW, *et al.* Age is not a barrier to good outcomes after varicose vein procedures. J Vasc Surg Venous Lymphat Disord 2017;5:647-657.e1.
- **91.** Uhl JF, Gillot C. Anatomy and embryology of the small saphenous vein: nerve relationships and implications for treatment. Phlebology 2013;28:4-15.

- **92.** Boersma D, Kornmann VN, van Eekeren RR, Tromp E, Ünlü Ç, Reijnen MM, *et al.* Treatment Modalities for Small Saphenous Vein Insufficiency: Systematic Review and Meta-analysis. J Endovasc Ther 2016;23:199-211.
- **93.** Kibrik P, Chait J, Arustamyan M, Alsheekh A, Kenney K, Marks N, *et al.* Success rate and factors predictive of redo endothermal ablation of small saphenous veins. J Vasc Surg Venous Lymphat Disord 2022;10:395-401.
- **94.** Gianesini S, Menegatti E, Sibilla MG, Neuhardt D, Maietti E, Tessari M, *et al.* Mini-invasive foam sclerotherapy-assisted ligation versus surgical flush ligation for incompetent sapheno-popliteal junction treatment. Phlebology 2019;34:604-10.
- **95.** Epstein D, Bootun R, Diop M, Ortega-Ortega M, Lane TR, Davies AH. Cost-effectiveness analysis of current varicose veins treatments. J Vasc Surg Venous Lymphat Disord 2022;10:504-513.e7.
- **96.** Gasior SA, O'Donnell JP, Aherne TM, Jalali A, Tang T, Ryan ÉJ, *et al.* Outcomes of Saphenous Vein Intervention in the Management of Superficial Venous Incompetence: A Systematic Review and Network Meta-analysis. Ann Surg 2022;275:e324-33.
- **97.** Mohamed AH, Leung C, Wallace T, Smith G, Carradice D, Chetter I. A Randomized Controlled Trial of Endovenous Laser Ablation Versus Mechanochemical Ablation With ClariVein in the Management of Superficial Venous Incompetence (LAMA Trial). Ann Surg 2021;273:e188-95.
- **98.** Alozai T, Huizing E, Schreve M, Mooij MC, van Vlijmen CJ, Wisselink W, *et al.* A systematic review and meta-analysis of mechanochemical endovenous ablation using Flebogrif for varicose veins. J Vasc Surg Venous Lymphat Disord 2022;10:248-257.e2.
- **99.** Lim SY, Tan JX, D'Cruz RT, Syn N, Chong TT, Tang TY. Catheter-directed foam sclerotherapy, an alternative to ultrasound-guided foam sclerotherapy for varicose vein treatment: A systematic review and meta-analysis. Phlebology 2020;35:369-83.
- **100.** van den Bos RR, Malskat WS, De Maeseneer MG, de Roos KP, Groeneweg DA, Kockaert MA, *et al.* Randomized clinical trial of endovenous laser ablation versus steam ablation (LAST trial) for great saphenous varicose veins. Br J Surg 2014;101:1077-83.
- **101.** Konschake W, Tembulatow M, Lutze S, Arnold A, Jünger M, Riebe H. Improvement of dynamic venous function after thermal ablation with steam vein occlusion 6-weeks and 1-year follow-up after 167 treatments. Clin Hemorheol Microcirc 2022;80:291-305.
- **102.** van den Bos RR, Malskat WS. [Steam ablation of varicose veins 5 years later]. Ned Tijdschr Geneeskd 2020;164:5105. [Dutch]
- 103. Næs AL, Halsteinli V, Seternes A. Steam ablation versus stripping of great saphenous varicose veins. Tidsskr Nor Laegeforen 2019;139:139.
- **104.** Guo J, Zhang F, Guo J, Guo L, Gu Y, Huang Y. A systematic review and meta-analysis comparing the efficacy of cyanoacrylate ablation over endovenous thermal ablation for treating incompetent saphenous veins. Phlebology 2021;36:597-608.
- 105. Morrison N, Gibson K, Vasquez M, Weiss R, Jones A. Five-year extension study of patients from a randomized clinical trial (VeClose) comparing cyanoacrylate closure versus radiofrequency ablation for the treatment of incompetent great saphenous veins. J Vasc Surg Venous Lymphat Disord 2020;8:978-89.
- **106.** Kolluri R, Chung J, Kim S, Nath N, Bhalla BB, Jain T, *et al.* Network meta-analysis to compare VenaSeal with other superficial venous therapies for chronic venous insufficiency. J Vasc Surg Venous Lymphat Disord 2020;8:472-481.e3.
- **107.** Aydin E, Kocaaslan C, Bademci MS, Oztekin A, Yalvac ES. The role of glue ablation in patients with venous ulcer. Vascular 2019;27:456.
- **108.** Sermsathanasawadi N, Pruekprasert K, Chinsakchai K, Wongwanit C, Ruangsetakit C. Cyanoacrylate Granuloma After Cyanoacrylate Closure of Incompetent Saphenous Veins. Dermatol Surg 2021;47:1372-5.
- **109.** Franceschi C, Cappelli M, Ermini S, Gianesini S, Mendoza E, Passariello F, *et al.* CHIVA: hemodynamic concept, strategy and results. Int Angiol 2016;35:8-30.
- 110. Richards T, Anwar M, Beshr M, Davies AH, Onida S. Systematic

GIANESINI

COPYRIGHT[©] 2023 EDIZIONI MINERVA MEDICA

FAKE-NEWS-FREE PHLEBOLOGY COMMUNICATION

review of ambulatory selective variceal ablation under local anesthetic technique for the treatment of symptomatic varicose veins. J Vasc Surg Venous Lymphat Disord 2021;9:525-35.

- **111.** Guo L, Huang R, Zhao D, Xu G, Liu H, Yang J, *et al.* Long-term efficacy of different procedures for treatment of varicose veins: A network meta-analysis. Medicine (Baltimore) 2019;98:e14495.
- **112.** Gianesini S, Menegatti E, Occhionorelli S, Grazia Sibilla M, Mucignat M, Zamboni P. Segmental saphenous ablation for chronic venous disease treatment. Phlebology 2021;36:63-9.
- 113. Milone M, Salvatore G, Maietta P, Sosa Fernandez LM, Milone F. Recurrent varicose veins of the lower limbs after surgery. Role of surgical technique (stripping vs. CHIVA) and surgeon's experience. G Chir 2011;32:460-3.
- **114.** Kochubey MS, Siada SS, Tenet M, Kiguchi MM, Dirks RC, O'Banion LA. Thrombotic complications of superficial endovenous ablation: a contemporary review of thermal and non-thermal techniques. J Cardiovasc Surg (Torino) 2021;62:420-6.
- **115.** Hingorani AP, Ascher E, Markevich N, Schutzer RW, Kallakuri S, Hou A, *et al.* Deep venous thrombosis after radiofrequency ablation of greater saphenous vein: a word of caution. J Vasc Surg 2004;40:500-4.
- **116.** Alameer A, Aherne T, Naughton P, Aly S, McHugh S, Moneley D, *et al.* Peri-procedural thromboprophylaxis in the prevention of DVT in varicose vein interventions: A systematic review and meta-analysis. Surgeon 2022;20:e392-404.
- 117. Nemoto H, Mo M, Ito T, Inoue Y, Obitsu Y, Kichikawa K, et al.; Japanese Endovenous Ablation Committee for Varicose Veins. Venous thromboembolism complications after endovenous laser ablation for varicose veins and role of duplex ultrasound scan. J Vasc Surg Venous Lymphat Disord 2019;7:817-23.
- 118. Suarez L, Tangney E, O'Donnell TF, Iafrati MD. Cost analysis and implications of routine deep venous thrombosis duplex ultrasound scanning after endovenous ablation. J Vasc Surg Venous Lymphat Disord 2017;5:126-33.
- 119. Lurie F, Lal BK, Antignani PL, Blebea J, Bush R, Caprini J, et al. Compression therapy after invasive treatment of superficial veins of the lower extremities: Clinical practice guidelines of the American Venous Forum, Society for Vascular Surgery, American College of Phlebology, Society for Vascular Medicine, and International Union of Phlebology. J Vasc Surg Venous Lymphat Disord 2019;7:17-28.
- **120.** De Maeseneer MG, Kakkos SK, Aherne T, Baekgaard N, Black S, Blomgren L, *et al.*; Esvs Guidelines Committee. Editor's Choice European Society for Vascular Surgery (ESVS) 2022 Clinical Practice Guidelines on the Management of Chronic Venous Disease of the Lower Limbs. Eur J Vasc Endovasc Surg 2022;63:184-267.
- **121.** Khatri A, Machin M, Vijay A, Salim S, Shalhoub J, Davies AH. A Review of Current and Future Antithrombotic Strategies in Surgical Patients-Leaving the Graduated Compression Stockings Behind? J Clin Med 2021;10:4294.
- **122.** Bootun R, Belramman A, Bolton-Saghdaoui L, Lane TR, Riga C, Davies AH. Randomized Controlled Trial of Compression After Endovenous Thermal Ablation of Varicose Veins (COMETA Trial). Ann Surg 2021;273:232-9.
- **123.** Lane TR, Moore HM, Franklin IJ, Davies AH. Retrograde inversion stripping as a complication of the ClariVein mechanochemical venous ablation procedure. Ann R Coll Surg Engl 2015;97:e18-20.
- **124.** Hassanin A, Aherne TM, Greene G, Boyle E, Egan B, Tierney S, *et al.* A systematic review and meta-analysis of comparative studies comparing nonthermal versus thermal endovenous ablation in superficial venous incompetence. J Vasc Surg Venous Lymphat Disord 2019;7:902-913.e3.
- **125.** Marston W, Fish D, Unger J, Keagy B. Incidence of and risk factors for iliocaval venous obstruction in patients with active or healed venous leg ulcers. J Vasc Surg 2011;53:1303-8.
- **126.** Musil D, Herman J. [Prevalence and causes of reflux in deep venous system of the leg in patients with insufficiency of superficial veins]. Vnitr Lek 2006;52:596-601. [Czech]

- **127.** Labropoulos N, Tassiopoulos AK, Kang SS, Mansour MA, Littooy FN, Baker WH. Prevalence of deep venous reflux in patients with primary superficial vein incompetence. J Vasc Surg 2000;32:663-8.
- **128.** Jibiki M, Inoue Y, Terasaki H, Igari K, Uchiyama H, Miyai M, *et al.* The effect of short saphenous vein stripping in patients with deep venous reflux. Ann Vasc Dis 2013:6:612-6.
- **129.** Puggioni A, Lurie F, Kistner RL, Eklof B. How often is deep venous reflux eliminated after saphenous vein ablation? J Vasc Surg 2003;38:517-21.
- **130.** Marston WA, Brabham VW, Mendes R, Berndt D, Weiner M, Keagy B. The importance of deep venous reflux velocity as a determinant of outcome in patients with combined superficial and deep venous reflux treated with endovenous saphenous ablation. J Vasc Surg 2008;48:400-5, discussion 405-6.
- **131.** Brown CS, Osborne NH, Kim GY, Sutzko DC, Wakefield TW, Obi AT, *et al.* Effect of concomitant deep venous reflux on truncal endovenous ablation outcomes in the Vascular Quality Initiative. J Vasc Surg Venous Lymphat Disord 2021;9:361-368.e3.
- **132.** Benfor B, Peden EK. A systematic review of management of superficial venous reflux in the setting of deep venous obstruction. J Vasc Surg Venous Lymphat Disord 2022;10:945-954.e2.
- **133.** Rossi FH, Rodrigues TO, Izukawa NM, Kambara AM. Best practices in diagnosis and treatment of chronic iliac vein obstruction. J Vasc Bras 2020;19:e20190134.
- **134.** Gagne PJ, Gasparis A, Black S, Thorpe P, Passman M, Vedantham S, *et al.* Analysis of threshold stenosis by multiplanar venogram and intravascular ultrasound examination for predicting clinical improvement after iliofemoral vein stenting in the VIDIO trial. J Vasc Surg Venous Lymphat Disord 2018;6:48-56.e1.
- **135.** Kurstjens RL, Catarinella FS, Lam YL, de Wolf MA, Toonder IM, Wittens CH. The inability of venous occlusion air plethysmography to identify patients who will benefit from stenting of deep venous obstruction. Phlebology 2018;33:483-91.
- **136.** Esposito A, Charisis N, Kantarovsky A, Uhl JF, Labropoulos N. A Comprehensive Review of the Pathophysiology and Clinical Importance of Iliac Vein Obstruction. Eur J Vasc Endovasc Surg 2020;60:118-25.
- **137.** Rizvi SA, Ascher E, Hingorani A, Marks N. Stent patients with advanced chronic venous disease and nonthrombotic iliac vein lesions. J Vasc Surg Venous Lymphat Disord 2018;6:457-63.
- **138.** van Vuuren TM, Doganci S, Wittens CH. Patency rates and clinical outcomes in a cohort of 200 patients treated with a dedicated venous stent. J Vasc Surg Venous Lymphat Disord 2018;6:321-9.
- **139.** Lim KH, Hill G, Tarr G, van Rij A. Deep venous reflux definitions and associated clinical and physiological significance. J Vasc Surg Venous Lymphat Disord 2013;1:325-32.
- **140.** Garcia R, Labropoulos N, Gasparis AP, Elias S. Present and future options for treatment of infrainguinal deep vein disease. J Vasc Surg Venous Lymphat Disord 2018;6:664-71.
- **141.** Cornwall JV, Doré CJ, Lewis JD. Graduated compression and its relation to venous refilling time. Br Med J (Clin Res Ed) 1987;295:1087-90.
- **142.** Teter KA, Maldonado TM, Adelman MA. A systematic review of venous aneurysms by anatomic location. J Vasc Surg Venous Lymphat Disord 2018;6:408-13.
- **143.** Maldonado-Fernandez N, Lopez-Espada C, Martinez-Gamez FJ, Galan-Zafra M, Sanchez-Maestre ML, Herrero-Martinez E, *et al.* Popliteal venous aneurysms: results of surgical treatment. Ann Vasc Surg 2013;27:501-9.
- **144.** Gaudry M, Al-Osail EM, Barral PA, Piquet P. Pulmonary embolism secondary to popliteal vein aneurysm: case report and literature review. Future Cardiol 2022;18:309-14.
- **145.** Vikkula M, Boon LM, Mulliken JB. Molecular genetics of vascular malformations. Matrix Biol 2001;20:327-35.
- **146.** Cox JA, Bartlett E, Lee EI. Vascular malformations: a review. Semin Plast Surg 2014;28:58-63.

GIANESINI FAKE-NEWS-FREE PHLEBOLOGY COMMUNICATION

- **147.** Legiehn GM, Heran MK. Venous malformations: classification, development, diagnosis, and interventional radiologic management. Radiol Clin North Am 2008;46:545-97, vi.]
- **148.** Lee BB, Baumgartner I, Berlien P, Bianchini G, Burrows P, Gloviczki P, *et al.*; International Union of Phlebology. Diagnosis and Treatment of Venous Malformations. Consensus Document of the International Union of Phlebology (IUP): updated 2013. Int Angiol 2015;34:97-149.
- **149.** van Rijswijk CS, van der Linden E, van der Woude HJ, van Baalen JM, Bloem JL. Value of dynamic contrast-enhanced MR imaging in diagnosing and classifying peripheral vascular malformations. AJR Am J Roentgenol 2002;178:1181-7.
- **150.** Behravesh S, Yakes W, Gupta N, Naidu S, Chong BW, Khademhosseini A, *et al.* Venous malformations: clinical diagnosis and treatment. Cardiovasc Diagn Ther 2016;6:557-69.
- **151.** Horbach SE, Lokhorst MM, Saeed P, de Goüyon Matignon de Pontouraude CM, Rothová A, van der Horst CM. Sclerotherapy for low-flow vascular malformations of the head and neck: A systematic review of sclerosing agents. J Plast Reconstr Aesthet Surg 2016;69:295-304.
- **152.** Sicard GA. Rutherford's Vascular Surgery and Endovascular Therapy. New York, NY: Elsevier; 2018.
- **153.** Lee BB, Do YS, Yakes W, Kim DI, Mattassi R, Hyon WS. Management of arteriovenous malformations: a multidisciplinary approach. J Vasc Surg 2004;39:590-600.
- **154.** Lee BB, Bergan JJ. Advanced management of congenital vascular malformations: a multidisciplinary approach. Cardiovasc Surg 2002;10:523-33.
- **155.** Soulez G, Gilbert Md Frepe P, Giroux Md Frepe MF, Racicot Md Frepe JN, Dubois J. Interventional Management of Arteriovenous Malformations. Tech Vasc Interv Radiol 2019;22:100633.
- **156.** Yakes W, Huguenot M, Yakes A, Continenza A, Kammer R, Baumgartner I. Percutaneous embolization of arteriovenous malformations at the plantar aspect of the foot. J Vasc Surg 2016;64:1478-82.
- **157.** Mattassi R, Vaghi M. Management of the marginal vein: current issues. Phlebology 2007;22:283-6.
- **158.** Lee BB. Marginal vein is not a varicose vein; it is a venous malformation. Veins and Lymphatics. 2014;3:64-70.
- **159.** Kim YW, Lee BB, Cho JH, Do YS, Kim DI, Kim ES. Haemodynamic and clinical assessment of lateral marginal vein excision in patients with a predominantly venous malformation of the lower extremity. Eur J Vasc Endovasc Surg 2007;33:122-7.
- **160.** Stephen E, Kota A, Agarwal S. Lateral marginal vein: have we understood its significance? Indian Journal of Vascular and Endovascular Surgery. 2017;4:43-5.
- **161.** Markovic JN, Shortell CE. Multidisciplinary treatment of extremity arteriovenous malformations. J Vasc Surg Venous Lymphat Disord 2015;3:209-18.
- **162.** Lidsky ME, Markovic JN, Miller MJ Jr, Shortell CK. Analysis of the treatment of congenital vascular malformations using a multidisciplinary approach. J Vasc Surg 2012;56:1355-62, discussion 1362.
- **163.** Lee BB, Baumgartner I, Berlien HP, Bianchini G, Burrows P, Do YS, *et al.*; International Union of Angiology. Consensus Document of the International Union of Angiology (IUA)-2013. Current concept on the management of arterio-venous management. Int Angiol 2013;32:9-36.
- **164.** Langbroek GB, Horbach SE, van der Vleuten CJ, Ubbink DT, van der Horst CM. Compression therapy for congenital low-flow vascular malformations of the extremities: A systematic review. Phlebology 2018:33:5-13.
- **165.** Bałabuszek K, Toborek M, Pietura R. Comprehensive overview of the venous disorder known as pelvic congestion syndrome. Ann Med 2022;54:22-36.
- **166.** Gianesini S, Antignani PL, Tessari L. Pelvic congestion syndrome: does one name fit all? Phlebolymphology 2016;23.
- 167. Yu JH, Fang HH, Liu SY, Chang WC, Liu CC, Lin CM. Dual effects of a gonadotropin-releasing hormone agonist on an adolescent girl with

- pelvic congestion syndrome and precocious puberty: a case report. J Int Med Res 2020;48:300060520954694.
- **168.** Gavrilov SG, Moskalenko YP, Karalkin AV. Effectiveness and safety of micronized purified flavonoid fraction for the treatment of concomitant varicose veins of the pelvis and lower extremities. Curr Med Res Opin 2019;35:1019-26.
- **169.** Lee RJ, O'Neill DC, Brassil M, Alderson J, Lee MJ. Pelvic vein embolization: an assessment of the readability and quality of online information for patients. CVIR Endovasc 2020;3:52.
- **170.** Ahangari A. Prevalence of chronic pelvic pain among women: an updated review. Pain Physician 2014;17:E141-7.
- **171.** Kaufman C, Little NA. Pelvic Congestion Syndrome: A Missed Opportunity. Indian J Radiol Imaging 2021;31:539-44.
- 172. Howard FM. Chronic pelvic pain. Obstet Gynecol 2003;101:594-611.
- **173.** Meissner MH, Khilnani NM, Labropoulos N, Gasparis AP, Gibson K, Greiner M, *et al.* The Symptoms-Varices-Pathophysiology (SVP) classification of pelvic venous disorders a report of the American Vein & Lymphatic Society International Working Group on pelvic venous disorders. J Vasc Surg Venous Lymphat Disord 2021;9:568-84.
- **174.** Sulakvelidze L, Tran M, Kennedy R, Lakhanpal S, Pappas PJ. Presentation patterns in women with pelvic venous disorders differ based on age of presentation. Phlebology 2021;36:135-44.
- 175. Nicholson T, Basile A. Pelvic congestion syndrome, who should we treat and how? Tech Vasc Interv Radiol 2006;9:19-23.
- **176.** Kim AS, Greyling LA, Davis LS. Vulvar varicosities: a review. Dermatol Surg 2017;43:351-6.
- 177. Placke JM, Jockenhöfer F, Benson S, Dissemond J. Venous ulcerations occur more frequently in women on the left lower leg. Can pelvic congestion syndrome be an often undetected cause? Int Wound J 2020;17:230-1.
- **178.** Liu J, Han L, Han X. The effect of a subsequent pregnancy after ovarian vein embolization in patients with infertility caused by pelvic congestion syndrome. Acad Radiol 2019;26:1373-7.
- **179.** Phillips D, Deipolyi AR, Hesketh RL, Midia M, Oklu R. Pelvic congestion syndrome: etiology of pain, diagnosis, and clinical management. J Vasc Interv Radiol 2014;25:725-33.
- **180.** Wozniak S. Chronic pelvic pain. Ann Agric Environ Med 2016;23:223-6.
- **181.** Nanavati R, Jasinski P, Adrahtas D, Gasparis A, Labropoulos N. Correlation between pelvic congestion syndrome and body mass index. J Vasc Surg 2018;67:536-41.
- **182.** Baz AA. Role of trans-abdominal and trans-perineal venous duplex ultrasound in cases of pelvic congestion syndrome. Egypt J Radiol Nucl Med 2019;50:1-11.
- **183.** Dos Santos SJ, Holdstock JM, Harrison CC, Lopez AJ, Whiteley MS. Ovarian vein diameter cannot be used as an indicator of ovarian venous Reflux. Eur J Vasc Endovasc Surg 2015;49:90-4.
- **184.** Herrera-Betancourt AL, Villegas-Echeverri JD, López-Jaramillo JD, López-Isanoa JD, Estrada-Alvarez JM. Sensitivity and specificity of clinical findings for the diagnosis of pelvic congestion syndrome in women with chronic pelvic pain. Phlebology 2018;33:303-8.
- **185.** Tiralongo F, Distefano G, Palermo M, Granata A, Giurazza F, Vacirca F, *et al.* Liquid and solid embolic agents in gonadal veins. J Clin Med 2021;10:1596.
- **186.** Almeida GR, Silvinato A, Simões RS, Buzzini RF, Bernardo WM. Pelvic congestion syndrome treatment with pelvic varicose veins embolization. Rev Assoc Med Bras 2019;65:518-23.
- **187.** Gavrilov SG, Vasilyev AV, Krasavin GV, Moskalenko YP, Mishakina NY. Endovascular interventions in the treatment of pelvic congestion syndrome caused by May-Thurner syndrome. J Vasc Surg Venous Lymphat Disord 2020;8:1049-57.
- **188.** Avgerinos ED, Saadeddin Z, Humar R. Outcomes of left renal vein stenting in patients with nutcracker syndrome. Proc J Vasc Surg Venous Lymphat Disord 2019;7:853-9.

GIANESINI FAKE-NEWS-FREE PHLEBOLOGY COMMUNICATION

- **189.** Soysal ME, Soysal S, Vicdan K, Ozer S. A randomized controlled trial of goserelin and medroxyprogesterone acetate in the treatment of pelvic congestion. Hum Reprod 2001;16:931-9.
- **190.** O'Brien MT, Gillespie DL. Diagnosis and treatment of the pelvic congestion syndrome. J Vasc Surg Venous Lymphat Disord 2015;3:96-106.
- **191.** Sutanto SA, Tan M, Onida S, Davies AH. A systematic review on isolated coil embolization for pelvic venous reflux. J Vasc Surg Venous Lymphat Disord 2022;10:224-232.e9.
- **192.** Orczyk K, Wysiadecki G, Majos A, Stefańczyk L, Topol M, Polguj M. What Each Clinical Anatomist Has to Know about Left Renal Vein Entrapment Syndrome (Nutcracker Syndrome): A Review of the Most Important Findings. BioMed Res Int 2017;2017:1746570.
- **193.** Barge TF, Uberoi R. Symptomatic pelvic venous insufficiency: a review of the current controversies in pathophysiology, diagnosis, and management. Clin Radiol 2022;77:409-17.
- **194.** Chait J, Sen I, Kalra M. Nutcracker Syndrome: How to Diagnose It and When/How Should It Be Treated in the Pelvic Venous Disease Population. Tech Vasc Interv Radiol 2021;24:100734.
- **195.** Kolber MK, Cui Z, Chen CK, Habibollahi P, Kalva SP. Nutcracker syndrome: diagnosis and therapy. Cardiovasc Diagn Ther 2021;11:1140-9.
- **196.** Hasjim BJ, Fujitani RM, Kuo IJ, Donayre CE, Maithel S, Sheehan B, *et al.* Unique Case of Recurrent Pelvic Congestion Syndrome Treated with Median Sacral Vein Embolization. Ann Vasc Surg 2020;68:569.e1-7.
- **197.** Laborda A, Medrano J, de Blas I, Urtiaga I, Carnevale FC, de Gregorio MA. Endovascular treatment of pelvic congestion syndrome: visual analog scale (VAS) long-term follow-up clinical evaluation in 202 patients. Cardiovasc Intervent Radiol 2013;36:1006-14.
- **198.** Darzi AJ, Repp AB, Spencer FA, Morsi RZ, Charide R, Etxeandia-Ikobaltzeta I, *et al.* Risk-assessment models for VTE and bleeding in hospitalized medical patients: an overview of systematic reviews. Blood Adv 2020:4:4929-44
- **199.** Stuck AK, Spirk D, Schaudt J, Kucher N. Risk assessment models for venous thromboembolism in acutely ill medical patients. A systematic review. Thromb Haemost 2017;117:801-8.
- **200.** Golemi I, Salazar Adum JP, Tafur A, Caprini J. Venous thromboembolism prophylaxis using the Caprini score. Dis Mon 2019;65:249-98.
- **201.** Pandor A, Tonkins M, Goodacre S, Sworn K, Clowes M, Griffin XL, *et al.* Risk assessment models for venous thromboembolism in hospitalised adult patients: a systematic review. BMJ Open 2021;11:e045672.
- **202.** Chopard R, Albertsen IE, Piazza G. Diagnosis and treatment of lower extremity venous thromboembolism: a review. JAMA 2020;324:1765-76.
- **203.** Manganelli D, Palla A, Donnamaria V, Giuntini C. Clinical features of pulmonary embolism. Doubts and certainties. Chest 1995;107(Suppl):25S-32S.
- **204.** Bhatt M, Braun C, Patel P, Patel P, Begum H, Wiercioch W, *et al.* Diagnosis of deep vein thrombosis of the lower extremity: a systematic review and meta-analysis of test accuracy. Blood Adv 2020;4:1250-64.
- **205.** Lim W, Le Gal G, Bates SM, Righini M, Haramati LB, Lang E, *et al.* American Society of Hematology 2018 guidelines for management of venous thromboembolism: diagnosis of venous thromboembolism. Blood Adv 2018;2:3226-56.
- **206.** Rahmani J, Haghighian Roudsari A, Bawadi H, Thompson J, Khalooei Fard R, Clark C, *et al.* Relationship between body mass index, risk of venous thromboembolism and pulmonary embolism: A systematic review and dose-response meta-analysis of cohort studies among four million participants. Thromb Res 2020;192:64-72.
- **207.** Cushman M, O'Meara ES, Heckbert SR, Zakai NA, Rosamond W, Folsom AR. Body size measures, hemostatic and inflammatory markers and risk of venous thrombosis: The Longitudinal Investigation of Thromboembolism Etiology. Thromb Res 2016;144:127-32.
- **208.** Ceccato D, Di Vincenzo A, Pagano C, Pesavento R, Prandoni P, Vettor R. Weight-adjusted versus fixed dose heparin thromboprophylaxis in hospitalized obese patients: A systematic review and meta-analysis. Eur J Intern Med 2021;88:73-80.

- **209.** Colucci G, Tsakiris DA. Thrombophilia screening: universal, selected, or neither? Clin Appl Thromb Hemost 2017;23:893-9.
- **210.** Stevens SM, Woller SC, Bauer KA, Kasthuri R, Cushman M, Streiff M, *et al.* Guidance for the evaluation and treatment of hereditary and acquired thrombophilia. J Thromb Thrombolysis 2016;41:154-64.
- **211.** Connors JM. Thrombophilia testing and venous thrombosis. N Engl J Med 2017:377:1177-87.
- **212.** Lyman GH, Carrier M, Ay C, Di Nisio M, Hicks LK, Khorana AA, *et al.* American Society of Hematology 2021 guidelines for management of venous thromboembolism: prevention and treatment in patients with cancer. Blood Adv 2021;5:927-74.
- **213.** Kakkos SK, Gohel M, Baekgaard N, Bauersachs R, Bellmunt-Montoya S, Black SA, *et al.*; Esvs Guidelines Committee. Editor's Choice European Society for Vascular Surgery (ESVS) 2021 Clinical Practice Guidelines on the Management of Venous Thrombosis. Eur J Vasc Endovasc Surg 2021;61:9-82.
- **214.** Stevens SM, Woller SC, Kreuziger LB, Bounameaux H, Doerschug K, Geersing GJ, *et al.* Antithrombotic therapy for VTE disease: second update of the CHEST guideline and expert panel report. Chest 2021;160:e545-608.
- **215.** Ferreira F, Pereira J, Lynce A, Nunes Marques J, Martins A. Cancer Screening in Patients with Unprovoked Thromboembolism: How to do it and Who Benefits? Cureus 2020;12:e6934.
- **216.** Raffetto JD, Eberhardt RT. Benefit of anticoagulation for the treatment of lower extremity superficial venous thrombosis. J Vasc Surg Venous Lymphat Disord 2015;3:236-41.
- **217.** Duffett L, Kearon C, Rodger M, Carrier M. Treatment of Superficial Vein Thrombosis: A Systematic Review and Meta-Analysis. Thromb Haemost 2019;119:479-89.
- **218.** Di Nisio M, Wichers IM, Middeldorp S. Treatment for superficial thrombophlebitis of the leg. Cochrane Database Syst Rev 2018;2:CD004982.
- **219.** Liu D, Peterson E, Dooner J, Baerlocher M, Zypchen L, Gagnon J, *et al.*; Interdisciplinary Expert Panel on Iliofemoral Deep Vein Thrombosis (InterEPID). Diagnosis and management of iliofemoral deep vein thrombosis: clinical practice guideline. CMAJ 2015;187:1288-96.
- **220.** Goldhaber SZ, Magnuson EA, Chinnakondepalli KM, Cohen DJ, Vedantham S. Catheter-directed thrombolysis for deep vein thrombosis: 2021 update. Vasc Med 2021;26:662-9.
- **221.** Broderick C, Watson L, Armon MP. Thrombolytic strategies versus standard anticoagulation for acute deep vein thrombosis of the lower limb. Cochrane Database Syst Rev 2021;1:CD002783.
- **222.** Vedantham S. Thrombectomy and thrombolysis for the prevention and treatment of postthrombotic syndrome. Hematology (Am Soc Hematol Educ Program) 2017;2017;681-5.
- **223.** Tang T, Chen L, Chen J, Mei T, Lu Y. Pharmacomechanical Thrombectomy Versus Catheter-Directed Thrombolysis for Iliofemoral Deep Vein Thrombosis: A Meta-Analysis of Clinical Trials. Clin Appl Thromb Hemost 2019;25:1076029618821190.
- **224.** Kearon C, Akl EA, Ornelas J, Blaivas A, Jimenez D, Bounameaux H, *et al.* Bet al. Antithrombotic therapy for VTE disease: CHEST guideline and expert panel report. Chest 2016;149:315-52.
- **225.** Brenner B, Hull R, Arya R, Beyer-Westendorf J, Douketis J, Elalamy I, *et al.* Evaluation of unmet clinical needs in prophylaxis and treatment of venous thromboembolism in high-risk patient groups: cancer and critically ill. Thromb J 2019;17:6.
- **226.** Raffetto JD. Inflammation in chronic venous ulcers. Phlebology 2013;28(Suppl 1):61-7.
- **227.** Araki CT, Back TL, Padberg FT, Thompson PN, Jamil Z, Lee BC, *et al.* The significance of calf muscle pump function in venous ulceration. J Vasc Surg 1994;20:872-7, discussion 878-9.
- **228.** Raffetto JD, Ligi D, Maniscalco R, Khalil RA, Mannello F. Why Venous Leg Ulcers Have Difficulty Healing: Overview on Pathophysiology, Clinical Consequences, and Treatment. J Clin Med 2020;10:29.

GIANESINI FAKE-NEWS-EREE PHLEBOLOGY COMMUNICATION

- **229.** Comerota A, Lurie F. Pathogenesis of venous ulcer. Semin Vasc Surg 2015;28:6-14.
- **230.** Marston W. Evaluation and treatment of leg ulcers associated with chronic venous insufficiency. Clin Plast Surg 2007;34:717-30.
- **231.** Singer AJ, Tassiopoulos A, Kirsner RS. Evaluation and Management of Lower-Extremity Ulcers. N Engl J Med 2017;377:1559-67.
- **232.** Bowers S, Franco E. Chronic Wounds: evaluation and Management. Am Fam Physician 2020;101:159-66.
- 233. Bonkemeyer Millan S, Gan R, Townsend PE. Venous Ulcers: diagnosis and Treatment. Am Fam Physician 2019;100:298-305.
- **234.** Westby MJ, Dumville JC, Stubbs N, Norman G, Wong JK, Cullum N, *et al.* Protease activity as a prognostic factor for wound healing in venous leg ulcers. Cochrane Database Syst Rev 2018;9:CD012841.
- **235.** Salvo P, Calisi N, Melai B, Dini V, Paoletti C, Lomonaco T, *et al.* Temperature- and pH-sensitive wearable materials for monitoring foot ulcers. Int J Nanomedicine 2017;12:949-54.
- **236.** Yim E, Richmond NA, Baquerizo K, Van Driessche F, Slade HB, Pieper B, *et al.* The effect of ankle range of motion on venous ulcer healing rates. Wound Repair Regen 2014;22:492-6.
- **237.** Jones J, Barr W, Robinson J, Carlisle C. Depression in patients with chronic venous ulceration. Br J Nurs 2006;15:S17-23.
- **238.** O'Meara S, Al-Kurdi D, Ologun Y, Ovington LG, Martyn-St James M, Richardson R. Antibiotics and antiseptics for venous leg ulcers. Cochrane Database Syst Rev 2014;(1):CD003557.
- **239.** Norman G, Westby MJ, Rithalia AD, Stubbs N, Soares MO, Dumville JC. Dressings and topical agents for treating venous leg ulcers. Cochrane Database Syst Rev 2018;6:CD012583
- **240.** Abdulhamid AK, Khalaf RJ, Sarker SJ. What Is the Best Option for Treating Venous Leg Ulcer Infection? Is It Systemic or Local Antimicrobials or a Combination of Both? A Retrospective Cohort Study. Int J Low Extrem Wounds 2021;20:236-43.
- **241.** Kruszewska K, Wesolowska-Gorniak K, Czarkowska-Paczek B. Venous leg ulcer healing time is increased with each subsequent bacterial strain identified in the ulcer. A retrospective study. Phlebology 2021;36:275-82.
- **242.** No authors listed. Evidence-based (S3) guidelines for diagnostics and treatment of venous leg ulcers. J Eur Acad Dermatol Venereol 2016;30:1843-75.
- **243.** Stansal A, Khayat K, Duchatelle V, Tella E, Gautier V, Sfeir D, *et al.* [When to ask for a skin biopsy in a patient with leg ulcer? Retrospective study of 143 consecutive biopsies]. J Med Vasc 2018;43:4-9. [French]
- **244.** Baraldi C, Sacchelli L, Dika E, Lambertini M, Misciali C, Bianchi T, *et al.* Safety profile of chronic leg ulcer biopsy: a monocentric retrospective series. G Ital Dermatol Venereol 2020;155:332-4.
- **245.** Ramsay S, Cowan L, Davidson JM, Nanney L, Schultz G. Wound samples: moving towards a standardised method of collection and analysis. Int Wound J 2016;13:880-91.
- **246.** Shi C, Dumville JC, Cullum N, Connaughton E, Norman G. Compression bandages or stockings versus no compression for treating venous leg ulcers. Cochrane Database Syst Rev 2021;7:CD013397.
- **247.** Mościcka P, Szewczyk MT, Cwajda-Białasik J, Jawień A. The role of compression therapy in the treatment of venous leg ulcers. Adv Clin Exp Med 2019;28:847-52.
- **248.** Mosti G, Mancini S, Bruni S, Serantoni S, Gazzabin L, Bucalossi M, *et al.*; MIRACLE Trial investigators. Adjustable compression wrap devices are cheaper and more effective than inelastic bandages for venous leg ulcer healing. A Multicentric Italian Randomized Clinical Experience. Phlebology 2020;35:124-33.
- **249.** Ning J, Ma W, Fish J, Abbas J, Seiwert A, Russell T, *et al.* Interface pressure changes under compression bandages during period of wearing. J Vasc Surg Venous Lymphat Disord 2021;9:971-6.
- **250.** Nelson EA, Hillman A, Thomas K. Intermittent pneumatic compression for treating venous leg ulcers. Cochrane Database Syst Rev 2014;(5):CD001899.

- **251.** Gohel MS, Mora MSc J, Szigeti M, Epstein DM, Heatley F, Bradbury A, *et al.*; Early Venous Reflux Ablation Trial Group. Long-term Clinical and Cost-effectiveness of Early Endovenous Ablation in Venous Ulceration: A Randomized Clinical Trial. JAMA Surg 2020;155:1113-21.
- **252.** Sermsathanasawadi N, Jieamprasertbun J, Pruekprasert K, Chinsakchai K, Wongwanit C, Ruangsetakit C, *et al.* Factors that influence venous leg ulcer healing and recurrence rate after endovenous radiofrequency ablation of incompetent saphenous vein. J Vasc Surg Venous Lymphat Disord 2020;8:452-7.
- **253.** Lawrence PF, Hager ES, Harlander-Locke MP, Pace N, Jayaraj A, Yohann A, *et al.* Treatment of superficial and perforator reflux and deep venous stenosis improves healing of chronic venous leg ulcers. J Vasc Surg Venous Lymphat Disord 2020;8:601-9.
- **254.** Chan SS, Yap CJ, Tan SG, Choke ET, Chong TT, Tang TY. The utility of endovenous cyanoacrylate glue ablation for incompetent saphenous veins in the setting of venous leg ulcers. J Vasc Surg Venous Lymphat Disord 2020;8:1041-8.
- **255.** Heatley F, Onida S, Davies AH. The global management of leg ulceration: pre early venous reflux ablation trial. Phlebology 2020;35:576-82.
- **256.** Massand S, Lewcun JA, LaRosa CA. Clinical and cost efficacy of advanced wound care matrices in the treatment of venous leg ulcers: a systematic review. J Wound Care 2021;30:553-61.
- **257.** Shaydakov ME, Ting W, Sadek M, Aziz F, Diaz JA, Raffetto JD, *et al.*; American Venous Forum Research Committee. Review of the current evidence for topical treatment for venous leg ulcers. J Vasc Surg Venous Lymphat Disord 2022;10:241-247.e15.
- **258.** McLain NE, Moore ZE, Avsar P. Wound cleansing for treating venous leg ulcers. Cochrane Database Syst Rev 2021;3:CD011675.
- **259.** Ren SY, Liu YS, Zhu GJ, Liu M, Shi SH, Ren XD, *et al.* Strategies and challenges in the treatment of chronic venous leg ulcers. World J Clin Cases 2020;8:5070-85.
- **260.** Dearman BL, Boyce ST, Greenwood JE. Advances in Skin Tissue Bioengineering and the Challenges of Clinical Translation. Front Surg 2021:8:640879.
- **261.** Aleksandrowicz H, Owczarczyk-Saczonek A, Placek W. Venous Leg Ulcers: Advanced Therapies and New Technologies. Biomedicines 2021:9:1569.
- **262.** Elsharkawi M, Ghoneim B, Westby D, Jones D, Tawfick W, Walsh SR. Adipose-derived stem cells in patients with venous ulcers: systematic review. Vascular 2022;17085381221098279.
- **263.** Dumville JC, Land L, Evans D, Peinemann F. Negative pressure wound therapy for treating leg ulcers. Cochrane Database Syst Rev 2015;2015;CD011354.
- **264.** Rocha MN, Serna Gonzalez CV, Borges EL, Santos VL, Rabeh SA, Nogueira PC. Incidence of Recurrent Venous Ulcer in Patients Treated at an Outpatient Clinic: historical Cohort. Int J Low Extrem Wounds 2022;15347346211065929.
- **265.** Qiu Y, Osadnik CR, Team V, Weller CD. Effects of physical activity as an adjunct treatment on healing outcomes and recurrence of venous leg ulcers: A scoping review. Wound Repair Regen 2022;30:172-85.
- **266.** Goldschmidt E, Schafer K, Lurie F. A systematic review on the treatment of nonhealing venous ulcers following successful elimination of superficial venous reflux. J Vasc Surg Venous Lymphat Disord 2021;9:1071-1076.e1.
- **267.** Shanley E, Moore Z, Patton D, O'Connor T, Nugent L, Budri AM, *et al.* Patient education for preventing recurrence of venous leg ulcers: a systematic review. J Wound Care 2020;29:79-91.
- 268. Pray WS. Ethical, scientific, and educational concerns with unproven medications. Am J Pharm Educ 2006;70:141.
- **269.** Cacciatore MA. Misinformation and public opinion of science and health: Approaches, findings, and future directions. Proc Natl Acad Sci USA 2021;118:e1912437117.
- 270. Mansilha A, Sousa J. Pathophysiological Mechanisms of Chronic

GIANESINI FAKE-NEWS-FREE PHLEBOLOGY COMMUNICATION

Venous Disease and Implications for Venoactive Drug Therapy. Int J Mol Sci 2018;19:1669.

- **271.** Nicolaides AN. The Benefits of Micronized Purified Flavonoid Fraction (MPFF) Throughout the Progression of Chronic Venous Disease. Adv Ther 2020;37(Suppl 1):1-5.
- **272.** Bignamini AA, Matuška J. Sulodexide for the Symptoms and Signs of Chronic Venous Disease: A Systematic Review and Meta-analysis. Adv Ther 2020;37:1013-33.
- **273.** Pompilio G, Nicolaides A, Kakkos SK, Integlia D. Systematic literature review and network Meta-analysis of sulodexide and other drugs in chronic venous disease. Phlebology 2021;36:695-709.
- **274.** Gonzalez Ochoa AJ, Carrillo J, Manríquez D, Manrique F, Vazquez AN. Reducing hyperpigmentation after sclerotherapy: A randomized clinical trial. J Vasc Surg Venous Lymphat Disord 2021;9:154-62.
- **275.** Gonzalez-Ochoa AJ, Raffetto JD, Hernández AG, Zavala N, Gutiérrez O, Vargas A, *et al.* Sulodexide in the Treatment of Patients with Early Stages of COVID-19: A Randomized Controlled Trial. Thromb Haemost 2021;121:944-54.
- **276.** de Souza MD, Cyrino FZ, Sicuro FL, Bouskela E. Effects of Ruscus extract on muscarinic receptors: is there a role for endothelium derived relaxing factors on macromolecular permeability protection and microvascular diameter changes? Clin Hemorheol Microcirc 2021;77:443-59.
- 277. Kakkos SK, Allaert FA. Efficacy of Ruscus extract, HMC and vitamin C, constituents of Cyclo 3 fort®, on improving individual venous symptoms and edema: a systematic review and meta-analysis of randomized double-blind placebo-controlled trials. Int Angiol 2017;36:93-106.
- **278.** Nicolaides A, Kakkos S, Baekgaard N, Comerota A, de Maeseneer M, Eklof B, *et al.* Management of chronic venous disorders of the lower limbs. Guidelines According to Scientific Evidence. Part I. Int Angiol 2018;37:181-254.
- **279.** Kakkos SK, Guex JJ, Lugli M, Nicolaides AN. CEAP clinical classes COS-C4: differences, similarities and role of Ruscus + HMC + vitamin C in patients with chronic venous disease. Int Angiol 2020;39:118-24.
- **280.** Kitchens BP, Snyder RJ, Cuffy CA. A Literature Review of Pharmacological Agents to Improve Venous Leg Ulcer Healing. Wounds 2020;32:195-207.
- **281.** Morling JR, Yeoh SE, Kolbach DN. Rutosides for prevention of post-thrombotic syndrome. Cochrane Database Syst Rev 2018;11:CD005626.
- **282.** Martinez-Zapata MJ, Vernooij RW, Simancas-Racines D, Uriona Tuma SM, Stein AT, Moreno Carriles RM, *et al.* Phlebotonics for venous insufficiency. Cochrane Database Syst Rev 2020;11:CD003229.
- **283.** Alda O, Valero MS, Pereboom D, Serrano P, Azcona JM, Garay RP. In vitro effect of calcium dobesilate on oxidative/inflammatory stress in human varicose veins. Phlebology 2011;26:332-7.
- **284.** Orhurhu V, Chu R, Xie K, Kamanyi GN, Salisu B, Salisu-Orhurhu M, *et al.* Management of Lower Extremity Pain from Chronic Venous Insufficiency: A Comprehensive Review. Cardiol Ther 2021;10:111-40.
- **285.** Zhang M, Xu YJ, Mengi SA, Arneja AS, Dhalla NS. Therapeutic potentials of pentoxifylline for treatment of cardiovascular diseases. Exp Clin Cardiol 2004;9:103-11.
- **286.** Sun SY, Li Y, Gao YY, Ran XW. Efficacy and Safety of Pentoxifylline for Venous Leg Ulcers: An Updated Meta-Analysis. Int J Low Extrem Wounds 2021;15347346211050769.
- **287.** Nolan KA, Marmur ES. Over-the-counter topical skincare products: a review of the literature. J Drugs Dermatol 2012;11:220-4.
- **288.** Molan PC. Potential of honey in the treatment of wounds and burns. Am J Clin Dermatol 2001;2:13-9.
- **289.** Tashkandi H. Honey in wound healing: an updated review. Open Life Sci 2021;16:1091-100.
- **290.** Hermanns R, Mateescu C, Thrasyvoulou A, *et al.* Defining the standards for medical grade honey. J Apic Res 2020;59:125-35.
- **291.** Jull AB, Cullum N, Dumville JC, Westby MJ, Deshpande S, Walker N. Honey as a topical treatment for wounds. Cochrane Database Syst Rev 2015;2015:CD005083.

- **292.** Muela-Molina C, Perelló-Oliver S, García-Arranz A. False and misleading health-related claims in food supplements on Spanish radio: an analysis from a European Regulatory Framework. Public Health Nutr 2021;24:5156-65.
- **293.** Cancio A, Eliason MJ, Mercer J, Tran T, Deuster PA, Stephens MB. Third-party certification of dietary supplements: prevalence and concerns. Mil Med 2012;177:1460-3.
- **294.** Huang HY, Caballero B, Chang S, Alberg A, Semba R, Schneyer C, *et al.* Multivitamin/mineral supplements and prevention of chronic disease. Evid Rep Technol Assess (Full Rep) 2006;(139):1-117.
- **295.** de Souza T, Monteiro JD, Curioni CC, Cople-Rodrigues C, Citelli M. Nutrients with Antioxidant Properties and Their Effects on Lower-Limb Ulcers: A Systematic Review. Int J Low Extrem Wounds 2022:15347346221074861
- **296.** Gavrilov SG, Karalkin AV, Moskalenko YP, Grishenkova AS. Efficacy of two micronized purified flavonoid fraction dosing regimens in the pelvic venous pain relief. Int Angiol 2021;40:180-6.
- **297.** Amiel M, Barbe R, Revel D. Etude de la relation dose/effect de Daflon 500 mg par pléthysmographie chez l'homme [in French]. J Intern Med 1987;88:19-21.
- **298.** Saviano M, Maleti O, Liguori L. Double-blind, double-dummy, randomized, multi-centre clinical assessment of the efficacy, tolerability and dose-effect relationship of sulodexide in chronic venous insufficiency. Curr Med Res Opin 1993;13:96-108.
- **299.** Rehn D, Brunnauer H, Diebschlag W, Lehmacher W. Investigation of the therapeutic equivalence of different galenical preparations of O-(beta-hydroxyethyl)-rutosides following multiple dose peroral administration. Arzneimittelforschung 1996;46:488-92.
- **300.** Ciapponi A, Laffaire E, Roqué M. Calcium dobesilate for chronic venous insufficiency: a systematic review. Angiology 2004;55:147-54.
- **301.** Falanga V, Fujitani RM, Diaz C, Hunter G, Jorizzo J, Lawrence PF, *et al.* Systemic treatment of venous leg ulcers with high doses of pentoxifylline: efficacy in a randomized, placebo-controlled trial. Wound Repair Regen 1999;7:208-13.
- **302.** Bovenschen HJ, Booij MT, van der Vleuten CJ. Graduated compression stockings for runners: friend, foe, or fake? J Athl Train 2013;48:226-32.
- **303.** Neumann HA, Partsch H, Mosti G, Flour M. Classification of compression stockings: report of the meeting of the International Compression Club, Copenhagen. Int Angiol 2016;35:122-8.
- **304.** Berszakiewicz A, Sieroń A, Krasiński Z, Cholewka A, Stanek A. Compression therapy in venous diseases: current forms of compression materials and techniques. Postepy Dermatol Alergol 2020;37:836-41.
- **305.** Raju S, Hollis K, Neglen P. Use of compression stockings in chronic venous disease: patient compliance and efficacy. Ann Vasc Surg 2007;21:790-5.
- **306.** Kankam HK, Lim CS, Fiorentino F, Davies AH, Gohel MS. A Summation Analysis of Compliance and Complications of Compression Hosiery for Patients with Chronic Venous Disease or Post-thrombotic Syndrome. Eur J Vasc Endovasc Surg 2018;55:406-16.
- **307.** Gong JM, Du JS, Han DM, Wang XY, Qi SL. Reasons for patient non-compliance with compression stockings as a treatment for varicose veins in the lower limbs: A qualitative study. PLoS One 2020;15:e0231218.
- **308.** Xu Y, Wang W, Zhao J, Wang J, Zhao T. Knowledge, attitude, and practice of healthcare professionals toward clinically applying graduated compression stockings: results of a Chinese web-based survey. J Thromb Thrombolysis 2019;47:102-8.
- **309.** Uhl JF, Benigni JP, Chahim M, Fréderic D. Prospective randomized controlled study of patient compliance in using a compression stocking: importance of recommendations of the practitioner as a factor for better compliance. Phlebology 2018;33:36-43.
- **310.** Aronson JK, Heneghan C, Ferner RE. Medical Devices: Definition, Classification, and Regulatory Implications. Drug Saf 2020;43:83-93.
- 311. Rabe E, Partsch H, Hafner J, Lattimer C, Mosti G, Neumann M,

GIANESINI FAKE-NEWS-FREE PHLEBOLOGY COMMUNICATION

et al. Indications for medical compression stockings in venous and lymphatic disorders: an evidence-based consensus statement. Phlebology 2018;33:163-84.

- **312.** Horiuchi M, Takiguchi C, Kirihara Y, Horiuchi Y. Impact of Wearing Graduated Compression Stockings on Psychological and Physiological Responses during Prolonged Sitting. Int J Environ Res Public Health 2018:15:1710.
- **313.** Gianesini S, Raffetto JD, Mosti G, Maietti E, Sibilla MG, Zamboni P, *et al.* Volume control of the lower limb with graduated compression during different muscle pump activation conditions and the relation to limb circumference variation. J Vasc Surg Venous Lymphat Disord 2020:8:14-20
- **314.** Flore R, Gerardino L, Santoliquido A, Catananti C, Pola P, Tondi P. Reduction of oxidative stress by compression stockings in standing workers. Occup Med (Lond) 2007;57:337-41.
- **315.** Gianesini S, Tessari M, Menegatti E, Spath P, Vannini ME, Occhionorelli S, *et al.* Comparison between the effects of 18- and 23-mmHg elastic stockings on leg volume and fatigue in golfers. Int Angiol 2017;36:129-35.
- **316.** Olsen JH, Öberg S, Rosenberg J. The effect of compression stocking on leg edema and discomfort during a 3-hour flight: A randomized controlled trial. Eur J Intern Med 2019;62:54-7.
- **317.** Saliba-Júnior OA, Rollo HA, Saliba O, Sobreira ML. Positive perception and efficacy of compression stockings for prevention of lower limb edema in pregnant women. J Vasc Bras 2022;21:e20210101.
- **318.** Knight Nee Shingler SL, Robertson L, Stewart M. Graduated compression stockings for the initial treatment of varicose veins in people without venous ulceration. Cochrane Database Syst Rev 2021;7:CD008819.
- **319.** Health Quality Ontario. Compression Stockings for the Prevention of Venous Leg Ulcer Recurrence: A Health Technology Assessment. Ont Health Technol Assess Ser 2019;19:1-86.
- **320.** Kostas TI, Ioannou CV, Drygiannakis I, Georgakarakos E, Kounos C, Tsetis D, *et al.* Chronic venous disease progression and modification of predisposing factors. J Vasc Surg 2010;51:900-7.
- **321.** Machin M, Younan HC, Smith S, Salim S, Davies AH, Shalhoub J. Systematic review on the benefit of graduated compression stockings in the prevention of venous thromboembolism in low-risk surgical patients. Phlebology 2021;36:184-93.
- **322.** Al Shakarchi J, Wall M, Newman J, Pathak R, Rehman A, Garnham A, *et al.* The role of compression after endovenous ablation of varicose veins. J Vasc Surg Venous Lymphat Disord 2018;6:546-50.
- **323.** Ma F, Xu H, Zhang J, Premaratne S, Gao H, Guo X, *et al.* Compression Therapy Following Endovenous Thermal Ablation of Varicose Veins: A Systematic Review and Meta-Analysis. Ann Vasc Surg 2022;80:302-12.
- **324.** Mosti G, Cavezzi A. Compression therapy in lymphedema: between past and recent scientific data. Phlebology 2019;34:515-22.
- **325.** Badger CM, Peacock JL, Mortimer PS. A randomized, controlled, parallel-group clinical trial comparing multilayer bandaging followed by hosiery versus hosiery alone in the treatment of patients with lymphedema of the limb. Cancer 2000;88:2832-7.
- **326.** Moffatt C. Variability of pressure provided by sustained compression. Int Wound J 2008;5:259-65.
- **327.** Stather PW, Petty C, Howard AQ. Review of adjustable velcro wrap devices for venous ulceration. Int Wound J 2019;16:903-8.
- **328.** Mosti G, Cavezzi A, Partsch H, Urso S, Campana F. Adjustable Velcro Compression Devices are More Effective than Inelastic Bandages in Reducing Venous Edema in the Initial Treatment Phase: A Randomized Controlled Trial. Eur J Vasc Endovasc Surg 2015;50:368-74.
- **329.** Borman P, Koyuncu EG, Yaman A, Calp E, Koç F, Sargut R, *et al.* The Comparative Efficacy of Conventional Short-Stretch Multilayer Bandages and Velcro Adjustable Compression Wraps in Active Treatment Phase of Patients with Lower Limb Lymphedema. Lymphat Res Biol 2021;19:286-94.
- 330. Alvarez OM, Markowitz L, Parker R, Wendelken ME. Faster Heal-

ing and a Lower Rate of Recurrence of Venous Ulcers Treated With Intermittent Pneumatic Compression: Results of a Randomized Controlled Trial. Eplasty 2020;20:e6.

- **331.** Kakkos S, Kirkilesis G, Caprini JA, Geroulakos G, Nicolaides A, Stansby G, *et al.* Combined intermittent pneumatic leg compression and pharmacological prophylaxis for prevention of venous thromboembolism. Cochrane Database Syst Rev 2022;1:CD005258.
- **332.** Phillips JJ, Gordon SJ. Intermittent Pneumatic Compression Dosage for Adults and Children with Lymphedema: A Systematic Review. Lymphat Res Biol 2019;17:2-18.
- **333.** Lurie F, Malgor RD, Carman T, Dean SM, Iafrati MD, Khilnani NM, *et al.* The American Venous Forum, American Vein and Lymphatic Society and the Society for Vascular Medicine expert opinion consensus on lymphedema diagnosis and treatment. Phlebology 2022;37:252-66.
- **334.** Rabe E, Partsch H, Morrison N, Meissner MH, Mosti G, Lattimer CR, *et al.* Risks and contraindications of medical compression treatment A critical reappraisal. An international consensus statement. Phlebology 2020;35:447-60.
- **335.** Rother U, Grussler A, Griesbach C, Almasi-Sperling V, Lang W, Meyer A. Safety of medical compression stockings in patients with diabetes mellitus or peripheral arterial disease. BMJ Open Diabetes Res Care 2020;8:e001316.
- **336.** Andriessen A, Apelqvist J, Mosti G, Partsch H, Gonska C, Abel M. Compression therapy for venous leg ulcers: risk factors for adverse events and complications, contraindications a review of present guidelines. J Eur Acad Dermatol Venereol 2017;31:1562-8.
- **337.** Liu NF, Zhang LR. Changes of tissue fluid hyaluronan (hyaluronic acid) in peripheral lymphedema. Lymphology 1998;31:173-9.
- 338. Rockson SG. Advances in Lymphedema. Circ Res 2021;128:2003-16.
- **339.** Brix B, Sery O, Onorato A, Ure C, Roessler A, Goswami N. Biology of Lymphedema. Biology (Basel) 2021;10:261.
- **340.** Shavit E, Wollina U, Alavi A. Lipoedema is not lymphoedema: A review of current literature. Int Wound J 2018;15:921-8.
- **341.** Douglass J, Kelly-Hope L. Comparison of Staging Systems to Assess Lymphedema Caused by Cancer Therapies, Lymphatic Filariasis, and Podoconiosis. Lymphat Res Biol 2019;17:550-6.
- **342.** Greene AK, Goss JA. Diagnosis and Staging of Lymphedema. Semin Plast Surg 2018;32:12-6.
- **343.** Executive Committee of the International Society of Lymphology. The diagnosis and treatment of peripheral lymphedema: 2020 Consensus Document of the ISL. Lymphology 2020;53:3-19.
- **344.** O'Donnell TF Jr, Rasmussen JC, Sevick-Muraca EM. New diagnostic modalities in the evaluation of lymphedema. J Vasc Surg Venous Lymphat Disord 2017;5:261-73.
- **345.** Jayaraj A, Raju S, May C, Pace N. The diagnostic unreliability of classic physical signs of lymphedema. J Vasc Surg Venous Lymphat Disord 2019;7:890-7.
- **346.** Shinaoka A, Kamiyama K, Yamada K, Kimata Y. A new severity classification of lower limb secondary lymphedema based on lymphatic pathway defects in an indocyanine green fluorescent lymphography study. Sci Rep 2022;12:309.
- **347.** Douglass J, Mableson H, Martindale S, Jhara ST, Karim MJ, Rahman MM, *et al.* Effect of an Enhanced Self-Care Protocol on Lymphedema Status among People Affected by Moderate to Severe Lower-Limb Lymphedema in Bangladesh, a Cluster Randomized Controlled Trial. J Clin Med 2020;9:2444.
- **348.** Thompson B, Gaitatzis K, Janse de Jonge X, Blackwell R, Koelmeyer LA. Manual lymphatic drainage treatment for lymphedema: a systematic review of the literature. J Cancer Surviv 2021;15:244-58.
- **349.** Damstra RJ, Halk AB; Dutch Working Group on Lymphedema. The Dutch lymphedema guidelines based on the International Classification of Functioning, Disability, and Health and the chronic care model. J Vasc Surg Venous Lymphat Disord 2017;5:756-65.
- 350. Grünherz L, Hulla H, Uyulmaz S, Giovanoli P, Lindenblatt N. Pa-

GIANESINI FAKE-NEWS-FREE PHLEBOLOGY COMMUNICATION

tient-reported outcomes following lymph reconstructive surgery in lower limb lymphedema: A systematic review of literature. J Vasc Surg Venous Lymphat Disord 2021;9:811-819.e2.

- **351.** Hanson SE, Chang EI, Schaverien MV, Chu C, Selber JC, Hanasono MM. Controversies in Surgical Management of Lymphedema. Plast Reconstr Surg Glob Open 2020;8:e2671.
- **352.** Ramachandran S, Chew KY, Tan BK, Kuo YR. Current operative management and therapeutic algorithm of lymphedema in the lower extremities. Asian J Surg 2021;44:46-53.
- **353.** Mehrara BJ, Greene AK. Lymphedema and obesity: is there a link? Plast Reconstr Surg 2014;134:154e-60e.
- **354.** Wu X, Liu Y, Zhu D, Wang F, Ji J, Yan H. Early prevention of complex decongestive therapy and rehabilitation exercise for prevention of lower extremity lymphedema after operation of gynecologic cancer. Asian J Surg 2021;44:111-5.
- **355.** Dessalvi S, Villa G, Campisi CC, Campisi C, Boccardo F. Decreasing and preventing lymphatic-injury-related complications in patients undergoing venous surgery: A new diagnostic and therapeutic protocol. Lymphology 2018;51:57-65.
- **356.** McLaughlin SA, Stout NL, Schaverien MV. Avoiding the Swell: Advances in Lymphedema Prevention, Detection, and Management. Am Soc Clin Oncol Educ Book 2020;40:1-10.
- **357.** Li CY, Kataru RP, Mehrara BJ. Histopathologic Features of Lymphedema: A Molecular Review. Int J Mol Sci 2020;21:2546.
- **358.** Todd M. Best practice: doppler assessment in lymphoedema. Br J Community Nurs 2016;21:612-3.
- **359.** Polomska AK, Proulx ST. Imaging technology of the lymphatic system. Adv Drug Deliv Rev 2021;170:294-311.
- **360.** Moffatt C, Franks P, Keeley V, Murray S, Mercier G, Quere I. The Development and Validation of the LIMPRINT Methodology. Lymphat Res Biol 2019:17:127-34
- **361.** Buso G, Depairon M, Tomson D, Raffoul W, Vettor R, Mazzolai L. Lipedema: A Call to Action! Obesity (Silver Spring) 2019;27:1567-76.
- **362.** Okhovat JP, Alavi A. Lipedema: A Review of the Literature. Int J Low Extrem Wounds 2015;14:262-7.
- **363.** Kruppa P, Georgiou I, Biermann N, Prantl L, Klein-Weigel P, Ghods M. Lipedema-Pathogenesis, Diagnosis, and Treatment Options. Dtsch Arztebl Int 2020;117:396-403.
- **364.** Keith L, Seo CA, Rowsemitt C, Pfeffer M, Wahi M, Staggs M, *et al.* Ketogenic diet as a potential intervention for lipedema. Med Hypotheses 2021;146:110435.
- **365.** Alwardat N, Di Renzo L, Alwardat M, Romano L, De Santis GL, Gualtieri P, *et al.* The effect of lipedema on health-related quality of life and psychological status: a narrative review of the literature. Eat Weight Disord 2020;25:851-6.
- **366.** Dadras M, Mallinger PJ, Corterier CC, Theodosiadi S, Ghods M. Liposuction in the Treatment of Lipedema: A Longitudinal Study. Arch Plast Surg 2017;44:324-31.
- **367.** Borman P. Lymphedema diagnosis, treatment, and follow-up from the view point of physical medicine and rehabilitation specialists. Turk J Phys Med Rehabil 2018;64:179-97.
- **368.** Ahn S, Port ER. Lymphedema Precautions: Time to Abandon Old Practices? J Clin Oncol 2016;34:655-8.
- **369.** Cansiz G, Arikan Dönmez A, Kapucu S, Borman P. The effect of a self-management lymphedema education program on lymphedema, lymphedema-related symptoms, patient compliance, daily living activities and patient activation in patients with breast cancer-related lymphedema: A quasi-experimental study. Eur J Oncol Nurs 2022;56:102081.
- **370.** Yiannakopoulou E. Safety Concerns for Sclerotherapy of Telangiectases, Reticular and Varicose Veins. Pharmacology 2016;98:62-9.
- **371.** Roselli A, Khouri C, Roustit M, Blaise S, Cracowski JL. Safety Profile of Sclerosing Agents: An Analysis From the World Health Organization Pharmacovigilance Database VigiBase. Dermatol Surg 2019;45:1517-28.

- **372.** de Ávila Oliveira R, Riera R, Vasconcelos V, Baptista-Silva JC. Injection sclerotherapy for varicose veins. Cochrane Database Syst Rev 2021;12;CD001732.
- **373.** Watkins MR, Oliver RJ. Physiochemical properties and reproducibility of air-based sodium tetradecyl sulphate foam using the Tessari method. Phlebology 2017;32:390-6.
- **374.** Star P, Connor DE, Parsi K. Novel developments in foam sclerotherapy: focus on Varithena® (polidocanol endovenous microfoam) in the management of varicose veins. Phlebology 2018;33:150-62.
- **375.** Roche E, Pons R, Roche O, Puig A. A new automated system for the preparation of sclerosant foam: A study of the physical characteristics produced and the device settings required. Phlebology 2020;35:724-33.
- **376.** Davies HO, Watkins M, Oliver R, Berhane S, Bradbury AW. Adverse neurological events after sodium tetradecyl sulfate foam sclerotherapy A prospective, observational study of 8056 treatments. Phlebology 2022;37:97-104.
- **377.** Trivedi MK, Kroumpouzos G, Murase JE. A review of the safety of cosmetic procedures during pregnancy and lactation. Int J Womens Dermatol 2017;3:6-10.
- **378.** Bowes LE, Goldman MP. Sclerotherapy of reticular and telangiectatic veins of the face, hands, and chest. Dermatol Surg 2002;28:46-51.
- **379.** Mlosek RK, Woźniak W, Malinowska S, Migda B, Serafin-Król M, Miłek T. The removal of post-sclerotherapy pigmentation following sclerotherapy alone or in combination with crossectomy. Eur J Vasc Endovasc Surg 2012;43:100-5.
- **380.** Thibault P, Wlodarczyk J. Postsclerotherapy hyperpigmentation. The role of serum ferritin levels and the effectiveness of treatment with the copper vapor laser. J Dermatol Surg Oncol 1992;18:47-52.
- **381.** Myers HL. Topical chelation therapy for varicose pigmentation. Angiology 1966;17:66-8.
- **382.** Bogachev VY, Boldin BV, Turkin PY. Administration of Micronized Purified Flavonoid Fraction During Sclerotherapy of Reticular Veins and Telangiectasias: Results of the National, Multicenter, Observational Program VEIN ACT PROLONGED-C1. Adv Ther 2018;35:1001-8.
- **383.** Bossart S, Willenberg T, Ramelet AA, Cazzaniga S, Hunger RE, Seyed Jafari SM. The skin hyperpigmentation index: an objective method of measuring the intensity of hyperpigmentation after sclerotherapy. Phlebology 2020;35:833-5.
- **384.** Tan MK, Salim S, Onida S, Davies AH. Postsclerotherapy compression: A systematic review. J Vasc Surg Venous Lymphat Disord 2021;9:264-74.
- **385.** Barker T, Evison F, Benson R, Tiwari A. Risk of venous thromboembolism following surgical treatment of superficial venous incompetence. Vasa 2017;46:484-9.
- **386.** Crippa A, Menegatti E, Zini F, Tessari L, Taibi A, Maietti E, *et al.* Safety and short-term efficacy of telangiectasia treatment by means of an innovative combination of 532 and 808 nm transdermal diode laser. Phlebology 2019;34:715-20.
- **387.** Miyake RK, Chi YW, Franklin IJ, Gianesini S. State of the art on cryo-laser cryo-sclerotherapy in lower limb venous aesthetic treatment. J Vasc Surg Venous Lymphat Disord 2020;8:893-5.
- **388.** Meesters AA, Pitassi LH, Campos V, Wolkerstorfer A, Dierickx CC. Transcutaneous laser treatment of leg veins. Lasers Med Sci 2014;29:481-92.
- **389.** Alster TS, Khoury RR. Treatment of laser complications. Facial Plast Surg 2009;25:316-23.
- **390.** Mysore V, Anitha B, Hosthota A. Successful treatment of laser induced hypopigmentation with narrowband ultraviolet B targeted phototherapy. J Cutan Aesthet Surg 2013;6:117-9.
- **391.** Alster TS, Li MK. Dermatologic Laser Side Effects and Complications: prevention and Management. Am J Clin Dermatol 2020;21:711-23.
- **392.** Brochado TM, de Carvalho Schweich L, Di Pietro Simões N, Oliveira RJ, Antoniolli-Silva AC. Carboxytherapy: controls the inflammation

GIANESINI FAKE-NEWS-FREE PHLEBOLOGY COMMUNICATION

and enhances the production of fibronectin on wound healing under venous insufficiency. Int Wound J 2019;16:316-24.

- **393.** Bomfim TL, Gomes IA, Meneses DV, Araujo AA. Effectiveness of Ozone Therapy as an Adjunct Treatment for Lower-Limb Ulcers: A Systematic Review. Adv Skin Wound Care 2021;34:1-9.
- **394.** Chirchiglia D, Chirchiglia P, Stroscio C, Volpentesta G, Lavano A. Suspected Pulmonary Embolism after Oxygen-Ozone Therapy for Low Back Pain. J Neurol Surg A Cent Eur Neurosurg 2019;80:503-6.
- **395.** Prieto V, Zhang P, Sadick NS. Comparison of a combination diode laser and radiofrequency device (Polaris) and a long-pulsed 1064-nm Nd:YAG laser (Lyra) on leg telangiectases. Histologic and immunohistochemical analysis. J Cosmet Laser Ther 2006;8:191-5.
- **396.** Tepavcevic B, Matic P, Radak D. Comparison of sclerotherapy, laser, and radiowave coagulation in treatment of lower extremity telangiectasias. J Cosmet Laser Ther 2012;14:239-42.
- **397.** Diken Aİ, Alemdaroğlu U, Özyalçın S, Hafez İ, Tünel HA, Yalçınkaya A, *et al.* Adjuvant radiofrequency thermocoagulation improves the outcome of liquid sclerotherapy in the treatment of spider veins of the leg: A pilot study. Phlebology 2021;36:620-6.
- **398.** Brake M, Lim CS, Shepherd AC, Shalhoub J, Davies AH. Pathogenesis and etiology of recurrent varicose veins. J Vasc Surg 2013;57:860-8.
- **399.** Willenberg T, Schumacher A, Amann-Vesti B, Jacomella V, Thalhammer C, Diehm N, *et al.* Impact of obesity on venous hemodynamics of the lower limbs. J Vasc Surg 2010;52:664-8.
- **400.** Davies HO, Popplewell M, Singhal R, Smith N, Bradbury AW. Obesity and lower limb venous disease The epidemic of phlebesity. Phlebology 2017;32:227-33.
- **401.** Uhl JF, Chahim M, Allaert FA. Static foot disorders: a major risk factor for chronic venous disease? Phlebology 2012;27:13-8.
- **402.** Espeit L, Rimaud D, Le Mat F, Cudel C, Micol I, Bertoletti L, *et al.* Fatigue, physical activity, and quality of life in people self-reporting symptoms of chronic venous disease. J Vasc Surg Venous Lymphat Disord 2022:10:1147-1154.e1.
- **403.** Danin-Mankowitz H, Ugarph-Morawski A, Braunschweig F, Wändell P. The risk of venous thromboembolism and physical activity level, especially high level: a systematic review. J Thromb Thrombolysis 2021;52:508-16.
- **404.** Tepper NK, Marchbanks PA, Curtis KM. Superficial venous disease and combined hormonal contraceptives: a systematic review. Contraception 2016;94:275-9.
- **405.** Bukhari S, Fatima S, Barakat AF, Fogerty AE, Weinberg I, Elgendy IY. Venous thromboembolism during pregnancy and postpartum period. Eur J Intern Med 2022;97:8-17.
- **406.** Sobel TH, Shen W. Transdermal estrogen therapy in menopausal women at increased risk for thrombotic events: a scoping review. Menopause 2022;29:483-90.
- **407.** Morfoisse F, Zamora A, Marchaud E, Nougue M, Diallo LH, David F, *et al.* Sex Hormones in Lymphedema. Cancers (Basel) 2021;13:530.
- **408.** Aksoy H, Karadag AS, Wollina U. Cause and management of lipedema-associated pain. Dermatol Ther 2021;34:e14364.
- **409.** Ronis MJ, Pedersen KB, Watt J. Adverse Effects of Nutraceuticals and Dietary Supplements. Annu Rev Pharmacol Toxicol 2018;58:583-601.
- **410.** Michelini S, Cestari M, Michelini S, Camilleri G, De Antoni L, Sonna WN, *et al.* Study of a supplement and a genetic test for lymphedema management. Acta Biomed 2020;91(13-S):e2020013.
- **411.** Schmitz SM, Lopez HL, MacKay D. Nutravigilance: principles and practices to enhance adverse event reporting in the dietary supplement and natural products industry. Int J Food Sci Nutr 2014;65:129-34.
- **412.** Haughey L, Barbul A. Nutrition and Lower Extremity Ulcers: causality and/or Treatment. Int J Low Extrem Wounds 2017;16:238-43.
- **413.** Khan N, Huayllani MT, Lu X, Boczar D, Cinotto G, Avila FR, *et al.* Effects of diet-induced obesity in the development of lymphedema in the animal model: A literature review. Obes Res Clin Pract 2022;16:197-205.

- **414.** Tsoupras A, Lordan R, Zabetakis I. Thrombosis and COVID-19: The Potential Role of Nutrition. Front Nutr 2020;7:583080.
- **415.** Di Renzo L, Cinelli G, Romano L, Zomparelli S, Lou De Santis G, Nocerino P, *et al.* Potential Effects of a Modified Mediterranean Diet on Body Composition in Lipoedema. Nutrients 2021;13:358.
- **416.** da Silva JL, Lima AG, Diniz NR, Leite JC. Effectiveness of therapeutic exercises for improving the quality of life of patients with chronic venous insufficiency: a systematic review. J Vasc Bras 2021;20:e20200248.
- **417.** Fukushima T, Tsuji T, Sano Y, Miyata C, Kamisako M, Hohri H, *et al.* Immediate effects of active exercise with compression therapy on lower-limb lymphedema. Support Care Cancer 2017;25:2603-10.
- **418.** Forner-Cordero I, Forner-Cordero A, Szolnoky G. Update in the management of lipedema. Int Angiol 2021;40:345-57.
- **419.** Araujo DN, Ribeiro CT, Maciel AC, Bruno SS, Fregonezi GA, Dias FA. Physical exercise for the treatment of non-ulcerated chronic venous insufficiency. Cochrane Database Syst Rev 2016;12:CD010637.
- **420.** Oliveira NL, Botton CE, De Nardi AT, Umpierre D. Methodological quality and reporting standards in systematic reviews with meta-analysis of physical activity studies: a report from the Strengthening the Evidence in Exercise Sciences Initiative (SEES Initiative). Syst Rev 2021;10:304.
- **421.** Guedes PM, Saldanha NA, Matos PM, Carvalho FS, Veiga G, Norton P. Occupational leg edema-use of compression stockings. Porto Biomed J 2020;5:e093.
- **422.** Robertson L, Yeoh SE, Kolbach DN. Non-pharmacological interventions for preventing venous insufficiency in a standing worker population. Cochrane Database Syst Rev 2013;2013:CD006345.
- **423.** Hecko S, Lutze S, Arnold A, Haase H, Jünger M, Riebe H. Improvement of occupational leg edema and discomforts (RCT). Clin Hemorheol Microcirc 2022;82:125-39.
- **424.** Négyesi J, Hortobágyi T, Hill J, Granacher U, Nagatomi R. Can Compression Garments Reduce the Deleterious Effects of Physical Exercise on Muscle Strength? A Systematic Review and Meta-Analyses. Sports Med 2022;52:2159-75.
- **425.** Mota GR, Simim MA, Dos Santos IA, Sasaki JE, Marocolo M. Effects of Wearing Compression Stockings on Exercise Performance and Associated Indicators: A Systematic Review. Open Access J Sports Med 2020;11:29-42.
- **426.** Montoye AH, Mithen AA, Westra HL, Besteman SS, Rider BC. The Effect of Compression Socks on Maximal Exercise Performance and Recovery in Insufficiently Active Adults. Int J Exerc Sci 2021;14:1036-51.
- **427.** McKerrow Johnson I, Shatzel J, Olson S, Kohl T, Hamilton A, De-Loughery TG. Travel-Associated Venous Thromboembolism. Wilderness Environ Med 2022;33:169-78.
- **428.** Gavish I, Brenner B. Air travel and the risk of thromboembolism. Intern Emerg Med 2011;6:113-6.
- **429.** da Silva LF, Porto MS, de Sousa AB, Avena KM. Graduated compression stockings as a prophylactic measure in venous thromboembolism and edema of lower limbs triggered by air travel: a systematic review of clinical trials. J Vasc Bras 2021;20:e20200164.
- **430.** Lippi G, Favaloro EJ. Car Travel-Related Thrombosis: fact or Fiction? Semin Thromb Hemost 2018;44:327-33.
- **431.** Gianesini S, Mosti G, Raffetto JD, Maietti E, Chi YW, Tangerini L, *et al.* Case-control evaluation of the impact of below 20 mmHg elastic compression stockings on lower limb volume serial variations in standardized flights. Phlebology 2020;35:199-206.
- **432.** Hajibandeh S, Hajibandeh S, Antoniou GA, Scurr JR, Torella F. Neuromuscular electrical stimulation for the prevention of venous thromboembolism. Cochrane Database Syst Rev 2017;11:CD011764.
- **433.** Khouri C, Kotzki S, Roustit M, Blaise S, Gueyffier F, Cracowski JL. Hierarchical evaluation of electrical stimulation protocols for chronic wound healing: an effect size meta-analysis. Wound Repair Regen 2017;25:883-91.
- 434. Ravikumar R, Lane TR, Babber A, Onida S, Davies AH. A randomised controlled trial of neuromuscular stimulation in non-operative

GIANESINI

FAKE-NEWS-FREE PHLEBOLOGY COMMUNICATION

venous disease improves clinical and symptomatic status. Phlebology 2021;36:290-302.

- **435.** Williams KJ, Moore HM, Ellis M, Davies AH. Pilot Trial of Neuromuscular Stimulation in Human Subjects with Chronic Venous Disease. Vasc Health Risk Manag 2021;17:771-8.
- **436.** de Moraes Silva MA, Nakano LC, Cisneros LL, Miranda F Jr. Balneotherapy for chronic venous insufficiency. Cochrane Database Syst Rev 2019:8:CD013085.
- **437.** Yeung W, Semciw AI. Aquatic Therapy for People with Lymphedema: A Systematic Review and Meta-analysis. Lymphat Res Biol 2018:16:9-19.
- **438.** Gianesini S, Tessari M, Bacciglieri P, Malagoni AM, Menegatti E, Occhionorelli S, *et al.* A specifically designed aquatic exercise protocol to reduce chronic lower limb edema. Phlebology 2017;32:594-600.
- **439.** Menegatti E, Masiero S, Zamboni P, Avruscio G, Tessari M, Pagani A, *et al.* Randomized controlled trial on Dryland And Thermal Aquatic standardized exercise protocol for chronic venous disease (DATA study). J Vasc Surg Venous Lymphat Disord 2021;9:1226-1234.e2.
- **440.** Sharifi M, Bay RC, Karandish K, Emrani F, Snyder R, D'Silva S; ATLANTIS Trial. The randomized, controlled ATLANTIS trial of aquatic therapy for chronic venous insufficiency. J Vasc Surg Venous Lymphat Disord 2021;9:961-70.

- **441.** Suarez-Lledo V, Alvarez-Galvez J. Prevalence of Health Misinformation on Social Media: systematic Review. J Med Internet Res 2021;23:e17187.
- **442.** Tedeschi Filho W, Dezzotti NR, Joviliano EE, Moriya T, Piccinato CE. Influence of high-heeled shoes on venous function in young women. J Vasc Surg 2012;56:1039-44.
- **443.** Tremblay JC, Stimpson TV, Murray KM, Pyke KE. Sitting crosslegged for 30 min alters lower limb shear stress pattern but not flow-mediated dilation or arterial stiffness. Appl Physiol Nutr Metab 2019;44:221-4.
- **444.** Lindqvist PG, Epstein E, Olsson H. Does an active sun exposure habit lower the risk of venous thrombotic events? A D-lightful hypothesis. J Thromb Haemost 2009;7:605-10.
- **445.** Abraham P, Leftheriotis G, Desvaux B, Saumet M, Saumet JL. Diameter and blood velocity changes in the saphenous vein during thermal stress. Eur J Appl Physiol Occup Physiol 1994;69:305-8.
- **446.** Elamrawy S, Darwish I, Moustafa S, Elshaer N, Ahmed N. Epidemiological, life style, and occupational factors associated with lower limb varicose veins: a case control study. J Egypt Public Health Assoc 2021:96:19
- **447.** Lee AJ, Evans CJ, Allan PL, Ruckley CV, Fowkes FG. Lifestyle factors and the risk of varicose veins: Edinburgh Vein Study. J Clin Epidemiol 2003;56:171-9.

Conflicts of interest.—The authors certify that there is no conflict of interest with any financial organization regarding the material discussed in the manuscript.

Authors' contributions.—All authors read and approved the final version of the manuscript.

Congresses.—Scientific results of the official project presented during the Universal EXPO (World Fair) DUBAI on Feb 5 2022, endorsed by 71 vascular scientific societies, recognized by the Communication Coordination Committee for the United Nations.

Acknowledgements.—We would like to deeply thank all the Scientific Societies and Institutions who officially endorsed this initiative, together with all the non-health professionals who took part in the verification of the document parts in layman's terms dedicated to public vein-lymphatic awareness: American Vein & Lymphatic Society; American Venous Forum; Argentina College of Vascular and Lymphatic Surgery; Asian Venous Forum; Association of Brazilian Phlebo-Lymphology; Association of Vascular Surgeons of Ukraine; Australian & New Zeland Phlebology Society; Austrian Society of Phlebology; Balkan Venous Forum; Baltic Society of Phlebology; Bangladesh Vascular Society; Benelux Association of Phlebology; Bolivian Society of Phlebology; Bulgarian Society of Vascular Surgery; Canadian Society of Phlebology; Central America Vascular Surgery Society; Chile Foundation of Phlebology; Lymphology; Chile Phlebo-Lymphology; Chinese Society of Phlebology; Cinna Society of Vascular Surgery Society; Crech Society of Phlebology; Dominican Society of Vascular Surgery; Dubai Health Authority; Egypt Africa Venous Lymphatic Association; Egyptian Venous Forum; El Salvador Vascular Surgery Society; French Society of Phlebology; Georgian Association of Vascular Surgery; Hellenic Society of Phlebology; Hungarian Venous Forum; Indonesia Venous Forum; International Compression Club; International Society of Lymphology; International Union of Angiology; International Vascular Endovascular Research Consortium; Italian Association of Medical Boards; Italian Association of Phlebology; Italian Chapter of the International Society of Lymphology; Italian National Federation of Medical Boards; Italian Association of Phlebology; Italian Chapter of the International Society of Vascular Surgery; Mexican Venous Forum; National College of Phlebology Russia; Near East North Africa venous-lymphatic forum; Paraguay Association of Phlebology; Perù Society of Phlebology; Russian Phlebology Spanish Chapter; Polish Society of Phlebology; Sociedad Panameri

History.—Article first published online: March 17, 2023. - Manuscript accepted: February 28, 2023. - Manuscript received: February 21, 2023.